Noha Mohammed Dawoud, Maha Bedair El Badawy¹, Hala Subhi Al Eid², Moataz M Abdel Fattah³

Department of Dermatology, Andrology and STDs, Faculty of Medicine, Menoufia University, Al Minufiyah, Egypt, Departments of ¹Dermatology, ²Clinical Pharmacy, ³Research Administration, Al Hada Armed Forces Hospital, Taif, Saudi Arabia

Corresponding author:

Ass. Prof. Dr. Noha Mohammed Dawoud, Department of Dermatology, Andrology and STDs, Faculty of Medicine, Menoufia University, Al Minufiyah, Egypt. dr_ndawoud@yahoo.com

References

- 1. Ruiz-Villaverde R, Ayén-Rodriguez A, Llamas-Molina JM, Ruiz-Carrascosa JC. Risankizumab as a promising therapeutic approach in obese patients. Dermatol Ther 2020;33:e13323.
- Reich K, Gooderham M, Thaçi D, Crowley JJ, Ryan C, Krueger JG, et al. Risankizumab compared with adalimumab in patients with moderate-to-severe plaque psoriasis (IMMvent): A randomised, double-blind, active-comparator-controlled phase 3 trial. Lancet 2019;394:576-86.
- Warren RB, Blauvelt A, Poulin Y, Beeck S, Kelly M, Wu T, *et al.* Efficacy and safety of risankizumab vs. secukinumab in patients with moderate-to-severe plaque psoriasis (IMMerge): Results from a phase III, randomized, open-label, efficacy-assessor-blinded clinical trial. Br J Dermatol 2021;184:50-9.
- 4. Ruiz-Villaverde R, Ruiz-Carrascosa JC, Galán-Gutierrez M, Armario-Hita JC. Risankizumab: A pilot study of short-term effectiveness and safety in real clinical practice. Dermatol Ther 2021;34:e14711.

- Hansel K, Zangrilli A, Bianchi L, Peris K, Chiricozzi A, Offidani A, et al. A multicenter study on effectiveness and safety of risankizumab in psoriasis: An Italian 16-week real-life experience during the COVID-19 pandemic. J Eur Acad Dermatol Venereol 2021;35:e169-70.
- Singh S, Singh S, Thangaswamy A, Thangaraju P, Varthya SB. Efficacy and safety of Risankizumab in moderate to severe psoriasis: A systematic review and meta-analysis. Dermatol Ther 2021;34:e14487.
- Mostafa NM, Nader AM, Noertersheuser P, Okun M, Awni WM. Impact of immunogenicity on pharmacokinetics, efficacy and safety of adalimumab in adult patients with moderate to severe chronic plaque psoriasis. J Eur Acad Dermatol Venereol2017;31:490-7.
- Singh S, Facciorusso A, Singh AG, Casteele NV, Zarrinpar A, Prokop LJ, *et al*. Obesity and response to anti-tumor necrosis factor-α agents in patients with select immune-mediated inflammatory diseases: A systematic review and meta-analysis. PLoS One 2018;13:e0195123.
- Khatri A, Suleiman AA, Polepally AR, Othman AA. Exposure/ Response Relationships for Efficacy and Safety of Risankizumab in Patients with Moderate to Severe Plaque Psoriasis: Integrated Analyses of Phase 2 and 3 Clinical Trials. Poster Presented at: The American Academy of Dermatology Annual Meeting, Washington, DC; 2019.
- Wang WM, Jin HZ. Biologics in the treatment of pustular psoriasis. Expert Opin Drug Saf2020;19:969-80.
- Puig L. Paradoxical reactions: Anti-tumor necrosis factor alpha agents, ustekinumab, secukinumab, ixekizumab, and others. CurrProbl Dermatol 2018;53:49-63.
- 12. McKeage K, Duggan S. Risankizumab: First global approval. Drugs 2019;79:893-900.
- Dattola A, Silvestri M, Tamburi F, Amoruso GF, Bennardo L, Nisticò SP. Emerging role of anti-IL23 in the treatment of psoriasis: When humanized is very promising. Dermatol Ther 2020;33:e14504.

Transungual penetration of fractional CO_2 laser: A histopathological evaluation

Sir,

Lasers are one of the most promising device-based adjunctive therapies for onychomycosis.¹ Despite many lasers being used, there is a lack of clarity regarding their mechanism of action or expected outcomes, especially regarding their extent of penetration in the nail plate, or optimum energy to be used. Ablative lasers work by increasing permeability of an otherwise impervious nail plate to topical drugs.² However, the extent of penetration is unclear. Regarding their clinical efficacy, there are mostly uncontrolled data.² As of now, lasers are approved for 'cosmetic improvement in affected nails', whereas, for cure, more rigorous trials are required, aided by microscopically visualising laser effects on the nail plate. We attempted histopathological correlation of energy delivered and the depth of penetration achieved in toenail specimens obtained from patients operated for ingrown nail. We used a 40 watts fractional carbon dioxide (CO₂) laser, (REX CO₂ Model from AMI Laser Company), to assess the microscopic effects of fractional CO₂ laser on the nail plate. Nails, with a water content of 15–18%, should ideally respond to the wavelength of fractional CO₂ laser (10,600 nm). Fresh slivers of lateral nail plate removed during ingrown nail surgery were cleaned of surrounding tissue and irradiated with two passes of one of the four energy levels (50 mJ, 100 mJ, 150 mJ or 200 mJ) [Figures 1a and 1b]. Only one energy was delivered on one nail sliver. Two passes were given to increase the depth

How to cite this article: Grover C, Nanda S, Bansal S, Sharma S. Transungual penetration of fractional CO₂ laser: A histopathological evaluation. Indian J Dermatol Venereol Leprol 2022;88:240-2.

Received: March, 2021 Accepted: September, 2021 EPub Ahead of Print: December, 2021 Published: February, 2022

DOI: 10.25259/IJDVL_241_2021 PMID: 35138061

This is an open-access article distributed under the terms of the Creative Commons Attribution-Non Commercial-Share Alike 4.0 License, which allows others to remix, tweak, and build upon the work non-commercially, as long as the author is credited and the new creations are licensed under the identical terms.

of penetration without causing damage to the surrounding nail tissue. A spot size of 2 x 2 millimeters, pulse duration of 2-10 milliseconds, pulse interval in the range of 100-300 milliseconds and ultra-pulse beam were used. A small spot

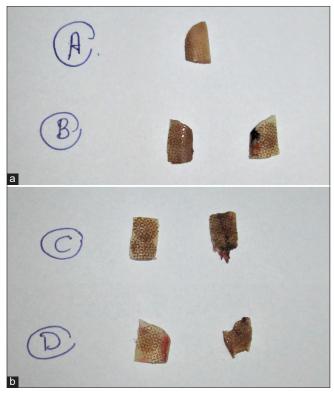

Figure 1a and b: Ingrown nail slivers removed from patients undergoing surgery were lased with different levels of energy using 40 watts fractional carbon dioxide laser

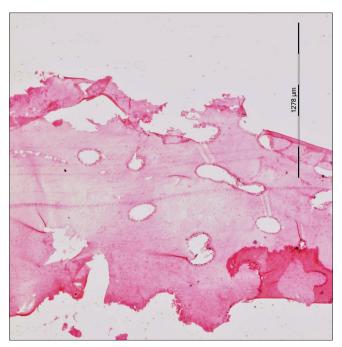

Figure 2a: Horizontal sectioning of the samples lased at 50 mJ showing fenestrations produced reflecting the microthermal zones of the laser beam (hematoxylin and eosin, $\times 400$). The fenestrations are lined by a zone of necrosis

size was used keeping in mind the curvature of the nail plate and the width of the slivered nail plates. The lased specimens were then formalin fixed, softened and sectioned vertically and horizontally followed by staining with hematoxylin and eosin.

It was observed that the laser beam created uniformly sized and shaped fenestrations representing microthermal zones (MTZ) in the nail plate, ranging in diameter from 200 to 400 microns [Figures 2a and 2b]. The depth of penetration increased with the energy delivered (150–450 microns), although these could not be reliably correlated because of inadvertent oblique sectioning in some specimens. These fenestrations were lined by charred onychocytes [Figures 3a and 3b].

The ventral nail plate and subungual keratin are mostly infected by fungi and most topical drugs show a little diffusion till here. Drug concentration may reduce up to 1000 times preventing attainment of minimum inhibitory concentration. Fractional CO_2 laser creates microthermal zones that enhance penetration of topical agents into nail bed and matrix. Our work provides objective evidence for the same. A recent study bolstered the argument that nail fenestration improves drug delivery 3-4 fold after 42 days and should be used as pre-treatment for onychomycosis.³ Fractional CO_2 laser offers a simple means to achieve this as visualised in our study. Fractional CO_2 laser alone versus a combination with topical antifungals has improved response rate from 50% to 71% indicating that besides the proposed fungicidal effect of laser, its role in increasing penetration of topical drugs is also at work.¹

Neev et al. had evaluated four ablative lasers (solid-state erbium: yttrium-aluminium garnet (Er:YAG) [2.94 mm, 250

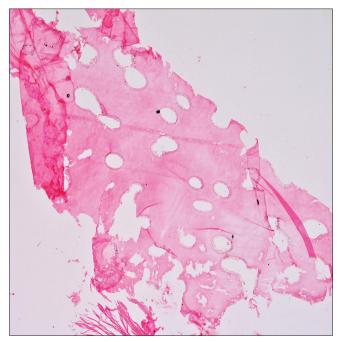

Figure 2b: Horizontal sectioning of the samples lased at 150 mJ showing fenestrations produced reflecting the microthermal zones of the laser beam (hematoxylin and eosin, ×400). The fenestrations are lined by a zone of necrosis

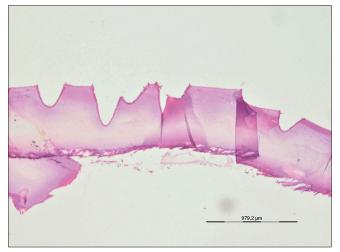

Figure 3a: Vertical section of a sample lased at 100 mJ showing craters reflecting the microthermal zones of the laser beam (hematoxylin and eosin, $\times 400$)

ms], a holmium: yttrium-scandium-gallium garnet (Ho:YSGG) [2.08 mm, 250 ms], a xenon monochloride (XeCl) excimer [308 nm, 15 ns] and a solid-state ultrashort pulse laser [1.05 mm, 350 fs]),⁴ comparing their 'ablation rates' by measuring the number of pulses needed to produce a complete perforation of the cadaver nail plate.⁴ In our series, we used fresh specimens from patients with ingrown nail. We also kept the number of passes uniform, while varying the energies used. The aim was not to perforate the nail plate visibly (which will be painful in vivo), but to estimate the depth of penetration and histological effects produced. Neev et al. reported best ablation efficiency with ultrashort pulsed laser (1 mm/mJ) with minimal cracks, whereas Er:YAG laser (80 mm/pulse) achieved maximum material removal per pulse. Cracking damage was appreciated to a higher extent with both Ho:YSGG and Er:YAG. For XeC1, however, evaluation was done with a scanning electron microscope. We used light microscopy which demonstrated thermal damage confined to the areas surrounding microthermal zones, reflecting the vastly improved laser systems of today. There were no areas of cracking or denaturation except for the walls of the craters. The 2940 nm Er:YAG laser for in vivo fractional ablation to increase topical amorolfine lacquer delivery has also been reported to increase nail plate free of disease with negligible collateral damage.5

To conclude, our study provides objective evidence of fractional CO_2 laser penetration through nail plate with deeper fenestrations seen with higher energies. Thus, use of lower energies could help avoid nail bed damage. Even though higher energies could destroy fungus by thermal effect, this would require histopathological studies involving infected nails. Augmented drug penetration may be of use not only in onychomycosis but also in other conditions with thickened nails. These *in vitro* results can be useful for planning *in vivo* trials focussing on patient comfort and protection of underlying nail bed.

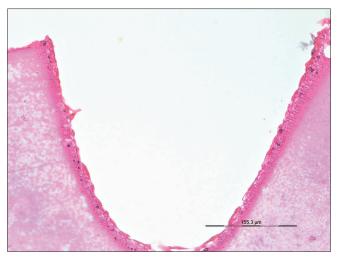

Figure 3b: Vertical section of a sample lased at 100 mJ showing craters reflecting the microthermal zones of the laser beam (hematoxylin and eosin, $\times 400$)

Declaration of patient consent

The authors certify that they have obtained all appropriate patient consent.

Financial support and sponsorship

Nil.

Conflicts of interest

There are no conflicts of interest.

Chander Grover, Soni Nanda¹, Shikha Bansal², Sonal Sharma³

Department of Dermatology and STD, University College of Medical Sciences and GTB Hospital, ¹Department of Dermatology, Shine and Smile Clinic, ²Department of Dermatology and STD, VMMC and Safdarjung Hospital, ³Department of Pathology, University College of Medical Sciences and GTB Hospital, Delhi, India

Corresponding author:

Prof. Chander Grover, Department of Dermatology and STD, University College of Medical Sciences and GTB Hospital, New Delhi, India. chandergroverkubba76@gmail.com

References

- Ma W, Si C, Carrero LM, Liu HF, Yin XF, Liu J, *et al.* Laser treatment for onychomycosis: A systematic review and meta-analysis. Medicine (Baltimore) 2019;98:e17948.
- El-Tatawy RA, Aliweh HA, Hegab DS, Talaat RA, Eldeen MA. Fractional carbon dioxide laser and topical tioconazole in the treatment of fingernail onychomycosis. Lasers Med Sci 2019;34:1873-80.
- Díaz DC, Iglesias ME, de Bengoa Vallejo RB, Diaz MC. Transungual delivery of ciclopirox is increased 3-4-fold by mechanical fenestration of human nail plate in an *in vitro* model. Pharmaceutics 2019;11:29.
- Neev J, Nelson JS, Critelli M, McCullough JL, Cheung E, Carrasco WA, *et al.* Ablation of human nail by pulsed lasers. Lasers Surg Med 1997;21:186-92.
- Morais OO, Costa IM, Gomes CM, Shinzato DH, Ayres GM, Cardoso RM. The use of the Er: YAG 2940nm laser associated with amorolfine lacquer in the treatment of onychomycosis. An Bras Dermatol 2013;88:847-9.