## Pediatric tuberous xanthomas

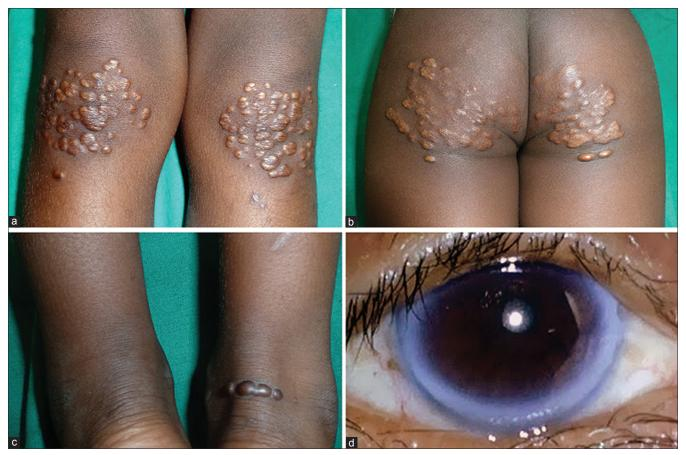

Figure 1: Yellowish-brown, clustered, smooth surfaced, nodules over (a) knees, (b) buttocks, and (c) right ankle (d) arcus juvenilis

A 7-year-old boy, developed, asymptomatic, gradually progressive smooth, mobile, yellowish, soft, and elevated nodules over knees, buttocks, and right ankle since the last three years [Figure 1a-c]. Slit lamp examination revealed arcus juvenilis [Figure 1d]; lipid profile revealed markedly elevated low density lipoproteins indicating severe primary type II homozygous familial hypercholestrolemia. These findings exclude other differential diagnoses of pediatric xanthomas such as phytosterolemia, cerebrotendinous xanthomatosis, and Alagille syndrome.

Due to high risk of development of early coronary artery disease despite statin therapy, strict adherence to lifestyle modifications is warranted. Family members should be screened and appropriately treated. Specialist management includes ezetimibe-induced diminished cholesterol absorption and its "emergency" removal by plasmapheresis.

## Yugal K Sharma, Aayush Gupta, Nitin D Chaudhari

Department of Dermatology, Dr. D. Y. Patil Medical College and Hospital, Pimpri, Pune, Maharashtra, India

Address for correspondence: Dr Aayush Gupta, B -1102, The Metropolitan, Near Darshan Hall, Chichwad, Pune, Maharashtra - 411 033, India. E-mail: aayushggupta@gmail.com

Access this article online	
Quick Response Code:	Website:
	www.ijdvl.com
	<b>DOI:</b> 10.4103/0378-6323.136904

How to cite this article: Sharma YK, Gupta A, Chaudhari ND. Pediatric tuberous xanthomas. Indian J Dermatol Venereol Leprol 2014;80:335.

Received: Apr, 2014. Accepted: May, 2014. Source of Support: Nil. Conflict of Interest: None declared.