

Borderline tuberculoid leprosy with scrofuloderma: An uncommon association

Sir

The incidence of pulmonary tuberculosis with leprosy varies from 2.5-7.7% in India to 13.4% in South America.^[1] However, the simultaneous occurrence of leprosy and cutaneous tuberculosis is uncommon.

A 70-year-old male presented to us with complaints of pain and limitation of movement of the right shoulder joint for two years. A few months ago, he noticed a single non-healing sinus with yellowish colored discharge in the middle of the right arm.

On dermatological examination, a single sinus with puckered scarring overlying a hypoaesthetic macule of size 5×7 cm was noted on the lateral aspect of the right midarm [Figure 1a]. No regional lymphadenopathy was observed. On further examination, multiple well- to ill-defined hypopigmented macules were observed on the trunk and extremities [Figure 1b] with ill-defined borders, dry surface and sparseness of hair. The sensations of temperature, pin prick and superficial touch were impaired over these lesions. Movement of the right shoulder joint was limited beyond 30 degrees of abduction. The ulnar nerves were firm, non-tender and enlarged on both sides.

a

Figure 1: (a) Single non-healing sinus present over a hypopigmented macule, (b) Multiple hypopigmented macules on the limb

All hematological and biochemical investigations were within normal limits except the erythrocyte sedimentation rate which was 26 mm at the end of the first hour. Slit skin smear from the hypopigmented, hypoesthetic macules did not show any acid-fast bacilli. Mantoux test reading was 26 mm induration after 48 hours. Radiological examination of chest was normal, whereas X-ray of the right shoulder joint showed a lytic lesion in the head of humerus with an overlying cortical breach [Figure 2a]. Sinogram obtained by injecting radio opaque dye through the opening of the cutaneous sinus delineated a communicating path between the skin lesion and the underlying bone [Figure 2b].

Histopathological examination from the lesion hypopigmented below the discharging sinus revealed an epithelioid cell granuloma with lymphocytic infiltrate [Figure 3a]. Fite Faraco stain did not show acid-fast bacilli. Histopathological evaluation from the wall of the sinus tract revealed a granuloma in the mid-dermis composed of epithelioid giant cells, lymphocytes and plasma cells with evidence of suppuration [Figure 3b]. However, tissue polymerase chain reaction and culture for Mycobacterium tuberculosis were negative. Bone biopsy from the lytic

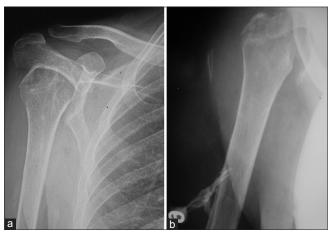

Figure 2: (a) X-ray PA view of the right shoulder showing a lytic lesion in the head of humerus, (b) Sinogram delineating the communicating path between the sinus and the underlying bone

How to cite this article: Ghunawat S, Bansal S, Sahoo B, Garg VK. Borderline tuberculoid leprosy with scrofuloderma: An uncommon association. Indian J Dermatol Venereol Leprol 2014;80:381.

Received: July, 2013. Accepted: February, 2014. Source of Support: Nil. Conflict of Interest: None declared.

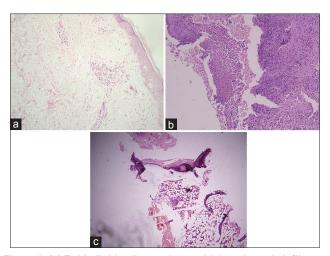

Figure 3: (a) Epithelioid cell granuloma with lymphocytic infiltrate. (H and E, \times 100), (b) Biopsy from the sinus tract wall showing epithelioid granuloma located in the mid dermis. (H and E, \times 100), (c) Well-defined granuloma with caseous necrosis seen in the bone marrow (H and E, \times 100)

lesion in the humerus revealed a tuberculoid granuloma with caseous necrosis [Figure 3c]. No acid-fast bacilli were found in the wall of the sinus on Ziehl Neelsen staining.

Based on the clinical and histopathological findings, a diagnosis of borderline tuberculoid leprosy with scrofuloderma was made. World Health Organisation Directly Observed Therapy- Short course (DOTS) Category I anti-tubercular therapy along with multibacillary multidrug therapy (MB-MDT) for leprosy (except the monthly supervised dose of rifampicin) was prescribed for a duration of one year.

The relationship of leprosy and tuberculosis is enigmatic. The simultaneous occurrence of the two infections has been argued against due to a number of reasons. Firstly, both the diseases share many similarities in that both are caused by gram positive, acid fast mycobacteria and are characterized histopathologically by a granulomatous inflammatory response. The 65 kilodalton antigens of M. leprae, M. tuberculosis and M. bovis display greater than 95% homology in amino acid sequence as evidenced by conversion of both lepromin and tuberculin intradermal test after injection of bacillus Calmette-Guerin (BCG).[2] Lastly, the higher reproductive rate of the tubercular bacilli as compared to lepra bacilli does not allow both infections to occur simultaneously.[3] However, a few case reports [Table 1][4-7] including the present one clearly illustrate that if at all there exists cross immunity between the two bacilli, it is only partial and the two

Table 1: Reports of concurrent occurrence of cutaneous tuberculosis with leprosy

References	Patient profile	Type of leprosy	Type of tuberculosis	Site
Patki <i>et al.</i> , 1990 ^[4]	35y/F	Boderline lepromatous	Lupus vulgaris	Face
Pinto <i>et al.</i> , 1991 ^[5]	36y/M	Boderline tuberculoid	Tuberculosis verrucosa cutis	Foot
Dixit <i>et al.</i> , 1991 ^[6]	65y/F	Lepromatous leprosy	Scrofuloderma overlying lymph node	Lymph node
Ravindra et al., 2010 ^[3]	10y/M	Boderline tuberculoid	Tuberculosis verrucosa cutis	Foot
Rao <i>et al.</i> , ^[7]	17y/M	Boderline tuberculoid	Lupus vulgaris	Foot
Present case	70y/M	Boderline tuberculoid	Scrofuloderma overlying humerus	Arm

bacilli can co-exist by eliciting specific cell mediated immunity mediated by different sub-populations of CD4/CD8 cells.^[7]

Dixit et al., [6] reported a 65-year-old woman with borderline lepromatous leprosy who developed multiple discharging tubercular sinuses while on steroid therapy for type 1 reaction. This case emphasizes the need to recognize both infections because steroid therapy for reaction in leprosy may exacerbate underlying tuberculosis. In addition, monthly dosing of rifampicin in leprosy may contribute to acquired drug resistance and reduced effectiveness if there is concurrent tuberculosis.

Our case of dual infection with *M. leprae* and *M. tuberculosis* is of particular interest because the lesion of one disease presented directly over the lesion of the other.

Sneha Ghunawat, Shivani Bansal, Bijaylaxmi Sahoo, Vijay Kumar Garg

Department of Dermatology, Maulana Azad Medical College, New Delhi, India

> Address for correspondence: Dr. Sneha Ghunawat, C-3 Tower 10, New Moti Bagh, New Delhi - 110 023, India. E-mail: sneha.ghunawat@gmail.com

REFERENCES

- Singh M, Kaur S, Kumar B, Kaur I, Sharma VK. The associated diseases with leprosy. Indian J Lept 1987;59:315-21.
- Kumaran MS, Dogra S, Kaur I, Kumar B. Lichen scrofulosorum in a patient with lepromatous leprosy after BCG immunotherapy. Lepr Rev 2005;76:170-4.
- Ravindra K, Sugareddy, Ramachander T. Coexistance of borderline tuberculoid Hansen's disease with tuberculosis verrucosa cutis in a child-a rare case. Indian J Lepr 2010;82:91-3.

- Patki AH, Jadhav VH, Mehta JM. Leprosy and multicentric
- lupus vulgaris. Indian J Lepr 1990;62:368-70.
 Pinto J, Pal GS, Kamnath N. Cutaneous tuberculosis with Leprosy. Indian J Dermatol Venereol Leprol 1991;57:303-4.
- Dixit VB, Pahwa US, Sen J, Jain VK, Sen R. Cold abscesses and scrofuloderma in patient with lepromatous leprosy. Indian J Lepr 1991;63:101-2.
- Rao GR, Sandhya S, Sridevi M, Amareswar A, Narayana BL, Shantisri. Lupus vulgaris and borderline tuberculoid leprosy: An interesting co-occurrence. Indian J Dermatol Venereol Leprol 2011;77:111.

Access this article online			
Quick Response Code:	Website: www.ijdvl.com		
	DOI: 10.4103/0378-6323.136995		