Wonder drug for worms: A review of three decades of ivermectin use in dermatology

Saravanan Gowtham, Kaliaperumal Karthikeyan

Introduction

Ivermectin has evolved over the last three decades from being a veterinary "blockbuster" drug to a panacea for nematodal infestation and ectoparasitic diseases in humans.¹ This oral drug has breathed fresh life in the management of ectoparasitic infections which was conventionally based only on topical medications. In this review, we discuss the intriguing journey of this drug in dermatology.

History of Ivermectin

In early 1970, Omura and William Campbell identified a soil bacterium which was named *Streptomyces avermectinius*. The active component produced by the bacterium was termed as avermectin.² Ivermectin is a synthetic derivative of avermectin with a structural similarity to macrolide antibiotics.³ It was first used in veterinary treatment in 1981, and now is being used to treat billions of livestock and pets around the world for varied nematodal infestations.² It was first used in humans after 1981 as a treatment against *Onchocerca volvulus*.³ The role of ivermectin in dermatology was a serendipitous discovery which catapulted ivermectin to the zenith of anti-parasitic remedies.

Structure of Ivermectin

The structure of ivermectin is shown in Figure 1. The molecular formula of ivermectin is $C_{48}H_{74}O_{14}$.⁴

Pharmacokinetics

In humans, the oral route is the only approved route for administration of ivermectin, and it is usually recommended

Department of Dermatology Venereology and Leprosy, Sri Manakula Vinayagar Medical College and Hospital, Puducherry, India

Correspondence: Dr. Saravanan Gowtham,

Department of Dermatology Venereology and Leprosy, Sri Manakula Vinayagar Medical College and Hospital, Puducherry, India. E-mail: gowthamderm@gmail.com

Access this article online	
Quick Response Code:	Website:
in the state	www.ijdvl.com
	DOI: 10.4103/ijdvl.IJDVL_840_18

to be taken on an empty stomach with water. In the skin, the peak concentration of the drug was noted 8 h after a 12-mg oral dose, whereas the peak serum level is reached in 4 h after administration.³ Between 6 and 12 h after the dose, a second peak occurs due to enterohepatic recycling of the drug.⁵ It is extensively metabolized by cytochrome P450 and is excreted almost exclusively in feces.³ The half-life of the drug is around 18 h, and the anti-parasitic activity lasts for several months after a single dose.⁵

Mechanism of Action

Ivermectin is an endectocide, which selectively binds to glutamate-gated chloride channels in invertebrates. This causes hyperpolarization of parasite neurons and muscles by increasing chloride ion influx, ultimately resulting in death of the parasite. It acts on endoparasites and ectoparasites by suppressing the nerve impulse conduction in intermediary neurons or in nerve-muscle synapses, respectively.^{6,7} Due to the localization of these channels in the central nervous system and inability of ivermectin to cross the blood–brain barrier, humans are not affected except those with a history of undergoing shunt surgeries.⁶

Indications in Dermatology

The indications for ivermectin use in dermatology are summarized in Table 1.

Scabies

Ivermectin is the only recommended oral medication for scabies.⁸ Two doses of oral ivermectin are given 7 days apart, to act on newly hatched scabietic nymph. In severe or resistant cases, it is often combined with topical medications like permethrin.⁹ Two doses of topical ivermectin were also found to be as effective as two applications of permethrin.¹⁰

This is an open access journal, and articles are distributed under the terms of the Creative Commons Attribution-NonCommercial-ShareAlike 4.0 License, which allows others to remix, tweak, and build upon the work non-commercially, as long as appropriate credit is given and the new creations are licensed under the identical terms.

For reprints contact: reprints@medknow.com

How to cite this article: Gowtham S, Karthikeyan K. Wonder drug for worms: A review of three decades of ivermectin use in dermatology. Indian J Dermatol Venereol Leprol 2019;85:674-8. Received: November, 2018. Accepted: May, 2019. In case of crusted scabies, multiple doses of oral ivermectin are given as shown in Table 2.¹¹

Pediculosis

Ivermectin lotion (0.5%) is US Food and Drug Administration (FDA)–approved for the treatment of pediculosis capitis. A single application on dry hair without nit combing is recommended. Oral doses of ivermectin are preferred in difficult-to-treat cases of head lice.^{12,13}

In phthiriasis palpebrarum infestation, oral ivermectin is found to be effective. The adult lice are eradicated in 2 days, but nits disappear gradually.¹²

In phthiris pubis, it is given as $250-400 \ \mu g/kg$ tablets 7 days apart depending on the severity. Topical ivermectin is also effective and a reapplication is recommended every 7–10 days until no live lice is identified for atleast 1 week after treatment.¹⁴

Demodicosis

Both oral and topical ivermectin are effective in cases of demodicosis.³ In HIV-associated cases, oral ivermectin is the preferred option.¹⁵

Rosacea

Ivermectin 1% cream is now approved by US FDA for inflammatory rosacea. Ivermectin not only targets *Demodex folliculorum*, but also reduces the inflammation associated with the condition.¹⁶

Cheyletiella dermatitis

Ivermectin is effective in controlling infestations by *Cheyletiella* species in households having many cats. The dermatitis induced in humans regresses spontaneously within 3 weeks of elimination of the mites. Oral ivermectin can be given to prevent recurrence of the disease in humans.³

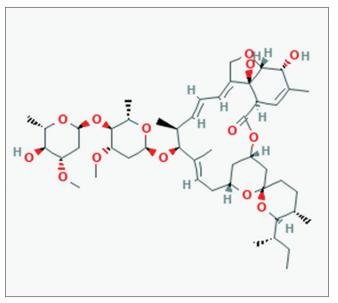

Figure 1: Structure of ivermectin

In case of furuncular myiasis, the treatment goal is complete removal of larva from the skin. It includes the usage of topical ivermectin followed by manual removal. Oral treatment is not recommended as an inflammatory reaction can develop to the dead larva in the skin. In case of migratory myiasis, oral ivermectin will mobilize the parasite to the body surface. Wound myiasis requires manual removal of the larva and debridement of necrotic tissues. Usage of short-contact topical ivermectin can cause reduction of pain in 15 min and death of a majority of the larvae. A single oral dose of ivermectin can facilitate removal of maggots of *Hypoderma lineatum* by causing spontaneous migration of maggots.¹⁷

Filariasis

Individuals with filariasis with a positive immunochromatographic test or those with microfilaremia, should be treated with an antifilarial drug. Ivermectin causes rapid disappearance of microfilaria but not the adult worm. The World Health Organization recommends the combination of both albendazole and ivermectin for effective management. Combination with diethylcarbamazine was found to be superior than the individual drugs.¹⁸

Onchocerciasis

Ivermectin is used to control endemic onchocerciasis. However, it kills only the larva and not the adult. It is given every 6 months as long as there is evidence of skin or eye infection. In case of recurrence, pruritus, rash, or eosinophilia, further doses should be given at 6-12 monthly intervals.⁶

Cutaneous larva migrans

A single oral dose of ivermectin ensures a 77%–100% cure rate. The cure rate increases to 97%–100% after one or two supplementary doses. The progression of tract formation stops in 2 days.¹⁹ A single dose of ivermectin is less effective in case of hookworm folliculitis.²⁰

Strongyloidosis

The first-line treatment for both acute and chronic strongyloidosis is oral ivermectin. Two consecutive days of oral ivermectin therapy is found to be more effective in cutaneous larva currens. In case of hyperinfection syndrome,

Table 1: Indications of ivermectin in dermatology	
Scabies	
Pediculosis	
Onchocerciasis	
Demodicosis	
Rosacea	
Filariasis	
Myiasis	
Cutaneous larva migrans	
Strongyloidosis	
Loasis	
Cheyletiella dermatitis	

Table 2: Ivermectin dosage in dermatology		
Diseases	Recommended treatment regimens	
Scabies	 Classical scabies Oral ivermectin - two doses of 200 μg/kg, 7 days apart (not FDA-approved, used when FDA-approved treatment has failed or could not be tolerated) Crusted scabies: three regimens depending on severity Days 1, 2, and 8 (or) Days 1, 2, 8, 9, and 15 (or) Days 1, 2, 8, 9, 15, 22, and 29 	
Pediculosis	 Pediculosis capitis Topical ivermectin 0.5% lotion Oral ivermectin - two doses of 400 μg/kg, 7 day: apart Phthirus pubis Oral ivermectin - two doses of 250 μg/kg, 7 day: apart Severe cases: oral ivermectin - two doses of 400 μg/kg 7 days apart Phthiriasis palpebrarum Oral ivermectin - two doses of 200 μg/kg, 7 days apart 	
Onchocerciasis	Oral ivermectin 200 µg/kg - every 6 months as long as the infected person has evidence of skin or eye infection	
Demodicosis	Oral ivermectin 250 µg/kg (single dose)	
Rosacea	Topical 1% ivermectin cream QD for 3 months	
Filariasis	Albendazole 400 mg (single dose) with 150-200 µg/kg of ivermectin (single dose)	
Myiasis	Furuncular myiasis: 1% ivermectin cream for 2 h followed by manual removal of larva Migratory myiasis: oral ivermectin 200 µg/kg (three doses)	

Wound myiasis - 1% ivermectin in propylene glycol solution for 2 h followed by washing with

Oral ivermectin 200 µg/kg (single dose)

Oral ivermectin 200 µg/kg for 1-2 days

Microfilaremia: <1000-2000 mf/mL - oral

microfilaremia levels are <2000 mf/mL Microfilaremia: 8000-30,000 mf/mL - oral ivermectin 150 µg/kg (single dose), under close

Hyperinfection syndrome: oral ivermectin 200

µg/kg/day until stool and/or sputum examinations

are negative for 2 weeks along with stoppage of

Cutaneous larva currens: oral ivermectin 200 µg/kg

ivermectin 150 µg/kg (single dose), If co-infection

with Onchocerca volvulus; treatment repeated every

Microfilaremia: 2000-8000 mf/mL - oral ivermectin

150 µg/kg (single dose), repeated monthly until

Microfilaremia: >30,000 mf/mL - oral ivermectin

150 µg/kg for 5 days under supervision in a

Second dose - during relapse

immunosuppressive therapy

for 2 consecutive days

3 months

monitoring

hospital

saline solution

Cutaneous larva

Strongyloidosis

migrans

Loasis

Loasis

Ivermectin is used to reduce microfilaremia before the administration of DEC. However, administration of ivermectin may trigger encephalopathy in patients with *Loa loa* microfilaremia >30,000/mL. It is the preferred treatment when there is possible or confirmed co-infection with *Onchocerca volvulus*. It not only treats onchocerciasis, but also reduces pruritus and frequency of calabar swelling. DEC is the preferred drug and it is started after reducing the microfilaremia levels to <2000 mf/mL.²² The treatment for *Loa loa* depends on the microfilaremia levels as given in Table 2.

The dosing schedule of ivermectin for various dermatological conditions is summarized in Table 2.

Contraindications

Pregnancy and lactation

The safety of ivermectin in pregnancy and lactation has not been established in humans. It is a pregnancy category C drug.²³

Children

The safety and efficacy for use in children <15 kg has not been established; hence, it is not recommended for children under 15 kg and less than 5 years of age.²⁴

Other Conditions

Ivermectin has to be avoided in those who have a history of seizure disorders and those who have had shunt surgeries in the past.²⁵

Combination Therapy and Drug Interactions

Anti-parasitic agents are used in combination in view of increasing incidence of drug resistance. In case of onchocerciasis, the combination of ivermectin and doxycycline is highly effective in reducing microfilaremia levels more than ivermectin monotherapy.⁶ In cases of filariasis, albendazole and ivermectin are preferred as they do not modify each other's kinetic behavior.⁵

Antibiotics like doxycycline, erythromycin, or azithromycin have a synergistic effect with ivermectin by increasing its intracellular concentration.²⁶ Alcohol can increase the plasma levels of ivermectin, whereas orange juice decreases the concentration of ivermectin by inhibiting certain drug transporters.⁶

Adverse Effects

Ivermectin is well-tolerated with minimal adverse reactions, and the degree of adverse events is independent of its concentration.^{26,27} Common adverse events such as constitutional symptoms, pruritus and rash resolve spontaneously or might require symptomatic treatment.^{3,6,28} A patient can also develop facial edema, headache, and abdominal pain. Rarely, encephalopathy and Steven–Johnson syndrome can develop.^{3,6,28}

immunosuppressive therapy should be stopped or reduced along with initiation of daily oral ivermectin, until stool and/or sputum examinations are negative for 2 weeks.^{6,21}

Mazzotti's Reaction

Mazzotti's reaction is an intense inflammatory response to the dead microfilaria, which occurs within 7 days of treatment with oral ivermectin, manifesting as fever and pruritus. The other manifestations may include urticaria, hypotension, tachycardia, tender lymphadenopathy, arthralgia, myalgia, and abdominal pain. This can be greatly reduced by adding low-dose corticosteroids at the initiation of treatment, without affecting the microfilaricidal activity.^{29,30} A 6-week course of doxycycline preceding ivermectin, reduces the risk of Mazzotti's reaction by causing sterilization of female adult onchocerca.^{30,31}

Toxicity

Ivermectin is considered to be relatively safe with no genotoxicity; but at a very high dose, it has been shown to cause embryotoxicity in animals.³ The toxicity though rare, can be due to acute or chronic drug over-dose. It can occur at therapeutic dosage only when there is a defect in the ABCA1 gene which causes defect in P-glycoprotein.³² Ivermectin toxicity manifests as increased salivation, diarrhoea, breathing difficulty, muscle fasciculation, drooping of lips, bilateral mydriasis, depression, ataxia, recumbency, reduced pupillary reflex, absent menace reflex and rarely encephalopathy and death.^{30,33} Clinical signs usually progress during the first 36 h after administration.³³

Resistance

Resistance to ivermectin has been reported in nematodes of horses, sheep, and other animals after 20 years of use.³ An increasing trend of tolerance of scabies mite to ivermectin has been noted in endemic areas recently. Resistance is also noted in patients with crusted scabies who require repeated doses of ivermectin. The possible reasons could be the following:

- 1. Mutation in GluCl channel receptors which reduces the sensivity of ivermectin³
- Mutation of ABCA1 gene resulting in alteration of P-glycoprotein³
- 3. Reduced efficacy of single-dose ivermectin, due to lack of ovicidal action.³

Future Perspective

Moxidectin is a macrolide lactone belonging to the Milbemycin subfamily produced by fermentation of *Streptomyces cyanogriseus*. Its affinity for P-glycoprotein is inferior to ivermectin. The half-life of moxidectin is more than 20 days with higher bioavailability because of its high lipophilicity and better penetration into the hyperkeratotic skin. Moxidectin also has a good safety profile with low resistance.³⁴

Conclusion

Ivermectin has revolutionized the management of nematodal and ectoparasitic infection. The drug which spelt the death knell for onchocerciasis also had its impact on the treatment of many ectoparasitic infestations and will continue to do so in the future.

Financial support and sponsorship

Nil.

Conflicts of interest

There are no conflicts of interest.

References

- 1. Crump A, Ōmura S. Ivermectin, 'wonder drug' from Japan: The human use perspective. Proc Jpn Acad Ser B Phys Biol Sci 2011;87:13-28.
- Discovery of Ivermectin Mectizan American Chemical Society. Available from: https://www.acs.org/content/acs/en/education/ whatischemistry/landmarks/ivermectin-mectizan.html. [Last accessed on 2018 Sep 3].
- Dourmishev AL, Dourmishev LA, Schwartz RA. Ivermectin: Pharmacology and application in dermatology. Int J Dermatol 2005;44:981-8.
- Ivermectin. Pubchem. Available from: https://pubchem.ncbi.nlm.nih. gov/compound/6321424. [Last accessed on 2018 Aug 17]
- González Canga A, Sahagún Prieto AM, Diez Liébana MJ, Fernández Martínez N, Sierra Vega M, García Vieitez JJ. The pharmacokinetics and interactions of ivermectin in humans – A mini-review. AAPS J 2008;10:42-6.
- Chhaiya SB, Mehta DS, Kataria BC. Ivermectin: Pharmacology and therapeutic applications. Int J Basic Clin Pharmacol 2012;1:132-9.
- Chen IS, Kubo Y. Ivermectin and its target molecules: Shared and unique modulation mechanisms of ion channels and receptors by ivermectin. J Physiol 2018;596:1833-45.
- Gunning K, Pippitt K, Kiraly B, Sayler M. Pediculosis and scabies: A treatment update. Int J Clin Pract 2013;24:211-6.
- 9. Panahi Y, Poursaleh Z, Goldust M. The efficacy of topical and oral ivermectin in the treatment of human scabies. Ann Parasitol 2015;61:11-6.
- Chhaiya SB, Patel VJ, Dave JN, Mehta DS, Shah HA. Comparative efficacy and safety of topical permethrin, topical ivermectin, and oral ivermectin in patients of uncomplicated scabies. Indian J Dermatol Venereol Leprol 2012;78:605-10.
- Karthikeyan K. Crusted scabies. Indian J Dermatol Venereol Leprol 2009;75:340-7.
- Sangaré AK, Doumbo OK, Raoult D. Management and treatment of human lice. Biomed Res Int 2016;2016:8962685.
- Chosidow O, Giraudeau B, Cottrell J, Izri A, Hofmann R, Mann SG, et al. Oral ivermectin versus malathion lotion for difficult-to-treat head lice. N Engl J Med 2010;362:896-905.
- Salavastru CM, Chosidow O, Janier M, Tiplica GS. European guideline for the management of pediculosis pubis. J Eur Acad Dermatol Venereol 2017;31:1425-8.
- 15. Rather PA, Hassan I. Human demodex mite: The versatile mite of dermatological importance. Indian J Dermatol 2014;59:60-6.
- 16. Siddiqui K, Stein Gold L, Gill J. The efficacy, safety, and tolerability of ivermectin compared with current topical treatments for the inflammatory lesions of rosacea: A network meta-analysis. Springerplus 2016;5:1151.
- 17. Francesconi F, Lupi O. Myiasis. Clin Microbiol Rev 2012;25:79-105.
- Prevention C-C for DC and. CDC Lymphatic Filariasis Treatment; 2017. Available from: https://www.cdc.gov/parasites/ lymphaticfilariasis/treatment.html. [Last accessed on 2018 Mar 16]
- Karthikeyan K, Thappa DM. Cutaneous larva migrans. Indian J Dermatol Venereol Leprol 2002;68:252-8.
- Van den Enden E, Stevens A, Van Gompel A. Treatment of cutaneous larva migrans. N Engl J Med 1998;339:1246-7.
- Shorman M, Al-Tawfiq JA. Strongyloides stercoralis hyperinfection presenting as acute respiratory failure and gram-negative sepsis in a patient with astrocytoma. Int J Infect Dis 2009;13:e288-91.
- 22. Boussinesq M. Loiasis: New epidemiologic insights and proposed treatment strategy. J Travel Med 2012;19:140-3.

- Ivermectin.pdf. Available from: http://news.nursesfornurses.com.au/ test/wp-content/uploads/2015/02/ivermectin.pdf. [Last accessed on 2018 Aug 17].
- 24. Wilkins AL, Steer AC, Cranswick N, Gwee A. Question 1: Is it safe to use ivermectin in children less than five years of age and weighing less than 15 kg? Arch Dis Child 2018;103:514-9.
- Dang K, Tribble AC. Strategies in infectious disease prevention and management among US-bound refugee children. Curr Probl Pediatr Adolesc Health Care 2014;44:196-207.
- Sangaré AK, Rolain JM, Gaudart J, Weber P, Raoult D. Synergistic activity of antibiotics combined with ivermectin to kill body lice. Int J Antimicrob Agents 2016;47:217-23.
- Boussinesq M, Gardon J, Gardon-Wendel N, Chippaux JP. Clinical picture, epidemiology and outcome of loa-associated serious adverse events related to mass ivermectin treatment of onchocerciasis in Cameroon. Filaria J 2003;2(Suppl. 1):S4.
- 28. Oyibo WA, Fagbenro-Beyioku AF. Adverse reactions following annual ivermectin treatment of onchocerciasis in Nigeria. Int J Infect

Dis 2003;7:156-9.

- 29. Stingl P, Pierce PF, Connor DH, Gibson DW, Straessle T, Ross MA, *et al.* Does dexamethasone suppress the Mazzotti reaction in patients with onchocerciasis? Acta Trop 1988;45:77-85.
- Henson PM, Mackenzie CD, Spector WG. Inflammatory reactions in onchocerciasis: A report on current knowledge and recommendations for further study. Bull World Health Organ 1979;57:667-82.
- Tamarozzi F, Halliday A, Gentil K, Hoerauf A, Pearlman E, Taylor MJ. Onchocerciasis: The role of wolbachia bacterial endosymbionts in parasite biology, disease pathogenesis, and treatment. Clin Microbiol Rev 2011;24:459-68.
- 32. Edwards G. Ivermectin: Does P-glycoprotein play a role in neurotoxicity? Filaria J 2003;2 Suppl 1:S8.
- Chandler RE. Serious neurological adverse events after ivermectin-do they occur beyond the indication of onchocerciasis? Am J Trop Med Hyg 2018;98:382-8.
- 34. Gopinath H, Aishwarya M, Karthikeyan K. Tackling scabies: Novel agents for a neglected disease. Int J Dermatol 2018;57:1293-8.