# Calcified dyspigmented plaques, discharging sinuses and guttate hypopigmentation: An unusual clinical presentation of clinically amyopathic dermatomyositis

Sir,

A 30-year-old male presented with mildly painful gradually increasing erythematous plaques on the lower back and right buttock for the last four years. The plaque on the right buttock developed sinuses 1½ years back, with a history of watery discharge and occasional whitish material from the sinuses. There were no systemic complaints. He had been previously treated elsewhere with antitubercular treatment, based on a skin biopsy showing granulomatous inflammation, for one month without much improvement. Examination revealed erythematous-to-dyspigmented, tender depressed indurated plaques, of size ranging from  $15 \times 10$  cm to  $30 \times 20$  cm, over the left lower back, right buttock extending to the postero-lateral thigh, and right medial thigh [Figure 1a]. There were two active sinuses overlying the plaque on the right buttock [Figure 1b]. Similar, but smaller (3 × 4 cm), plaques were also noted on the chest and right upper arm. Additionally, there were clustered guttate hypopigmented atrophic papules, coalescing to form plaques on the trunk and bilateral arms and thighs [Figure 1c and d]. The rest of the mucocutaneous and systemic examination was unremarkable. The patient was investigated with the differential diagnosis of cutaneous tuberculosis, atypical mycobacterial infection and deep mycoses. Complete haemogram and serum biochemistry were within normal limits, except for an elevated erythrocyte sedimentation rate (115 mm/hour) and C-reactive protein (1.6 mg/L, upper limit <0.5 mg/L). Mantoux test was negative. Enzyme linked immunosorbent assay for HIV-1 and -2 was negative. Skin biopsy from the edge of the sinus on the right buttock plaque showed a granulomatous tissue reaction, with small calcium deposits [Figure 2a and 2b]. Special stains and tissue culture for bacteria, mycobacteria and fungi were negative. Another biopsy from the buttock plaque showed features of hyalinising lobular panniculitis [Figure 2c], while those from the plaques on the right thigh and chest, as well as the hypopigmented papules, showed features of atrophic vacuolar interface

dermatitis with dermal mucin deposition [Figures 3a and b]. An X-ray of the right hip joint and thigh showed soft tissue calcification, while a contrast-enhanced computerised tomography of chest, abdomen and pelvis also showed skin and subcutaneous tissue calcification in the upper anterior chest, lower back and around bilateral hip joints [Figure 4]. In light of these findings, the diagnostic possibility was revised to a connective tissue disease. Indirect immunofluorescence for antinuclear antibodies was negative; serum creatinine phosphokinase (80 U/L, range 39-308 U/L) was normal, while lactate dehydrogenase (337 U/L, range 135–225U/L) was slightly elevated, and the electromyographic study showed an inflammatory myopathic pattern. Evaluation for extractable nuclear antigen antibody profile was not carried out in view of a negative antinuclear antibodies test. A final diagnosis of autoimmune connective tissue disease, possibly hypomyopathic dermatomyositis was made. The patient was initiated on oral prednisolone 1 mg/kg/day, methotrexate 15 mg/week, and hydroxychloroquine 300 mg/day, along with oral diltiazem 240 mg/day for calcinosis. The guttate hypopigmented papules disappeared completely within two months. There was not much improvement in the right buttock plaque and sinuses over the next six months, while the other plaques on the lower back, chest and right upper arm showed significant improvement. At this time, the patient developed persistent transaminitis, and methotrexate was stopped. Monthly corticosteroid pulses (dexamethasone 100 mg × 3 days) were added in view of the lack of response of the right buttock plaque. Until the last follow-up, the patient has received six dexamethasone pulses, and prednisolone has been tapered and stopped with significant softening of the right buttock plaque and healing of sinuses [Figure 5].

Our patient had several unusual features. The clinical presentation of inflammatory plaques with discharging sinuses coupled with granulomatous tissue reaction on histopathology made us initially suspect a chronic infectious aetiology. However, subsequent

How to cite this article: Kharghoria G, Ahuja R, Arava S, Jana M, Gupta V. Calci ied dyspigmented plaques, discharging sinuses and guttate hypopigmentation: An unusual clinical presentation of clinically amyopathic dermatomyositis. Indian J Dermatol Venereol Leprol 2023;89:90-4.

Received: October, 2021 Accepted: July, 2022 EPub Ahead of Print: October, 2022 Published: January, 2023

**DOI**: 10.25259/IJDVL\_997\_2021 **PMID**: 36332085

This is an open-access article distributed under the terms of the Creative Commons Attribution-Non Commercial-Share Alike 4.0 License, which allows others to remix, transform, and build upon the work non-commercially, as long as the author is credited and the new creations are licensed under the identical terms.

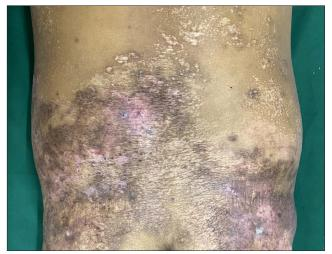

**Figure 1a:** Ill-defined depressed dyspigmented plaques over the lower back extending to the buttocks. Note the multiple guttate hypopigmented papules and plaques on the back

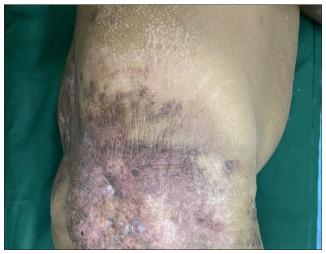

Figure 1b: Lateral view shows active sinuses over the plaque on right buttock.

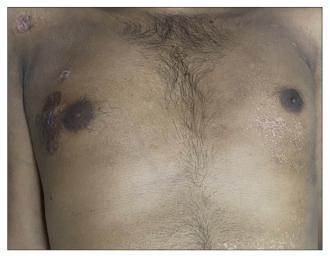

**Figure 1c:** Dyspigmented plaques on the right chest and shoulder, and guttate hypopigmented papules on the left chest

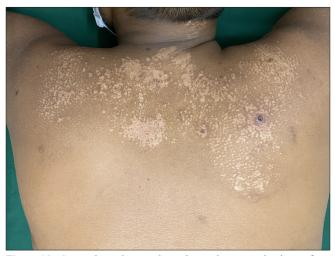

Figure 1d: Guttate hypopigmented papules, and some coalescing to form plaques, on the upper back

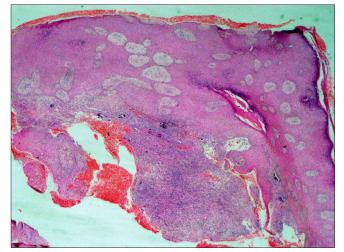

**Figure 2a:** Histopathology from the edge of sinus showing irregular epidermal acanthosis and dense upper dermal inflammatory infiltrate (H&E, ×40)

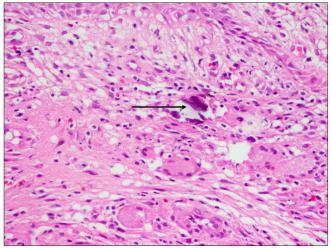

**Figure 2b:** Histopathology from the edge of sinus showing a granulomatous tissue reaction with epithelioid cells, Langhans giant cells and calcium deposits (arrow) in the dermis (H&E,  $\times 400$ )

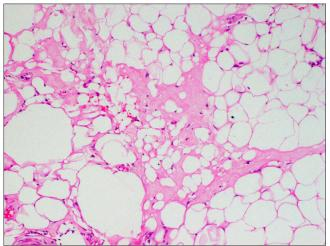

Figure 2c: Histopathology from the buttock plaque showing lobular panniculitis with hyaline necrosis, and macrocyst and microcyst formation (H&E, ×400)

investigations revealed subcutaneous calcification underneath these plaques and repeated biopsies showed vacuolar interface dermatitis, which prompted us to reconsider our diagnosis. The dyspigmented indurated plaques, their location on fat-bearing sites such as buttocks, thighs and arms, along with hyalinizing lobular panniculitis on histopathology, and dystrophic calcification were consistent with autoimmune connective tissue disease-associated panniculitis.<sup>1-3</sup> The dyspigmentation lacked the typical reticulate character of poikiloderma but did have the individual elements of hypo-and hyperpigmentation, along with erythema and atrophy. The sinuses and the granulomatous response could be explained by ruptured calcinosis. Panniculitis can rarely be the sole initial presentation of dermatomyositis.<sup>4</sup> Calcinosis complicated with discharging sinuses has been previously reported in dermatomyositis.<sup>5</sup>

Apart from these features, our patient also had guttate hypopigmented atrophic papules and plaques on the trunk

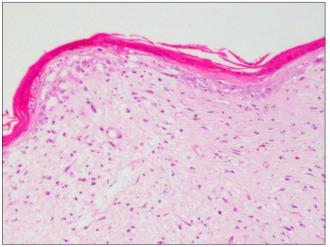

**Figure 3a:** Histopathology from the hypopigmented papule showing an atrophic epidermis, necrotic keratinocytes with vacuolar interface dermatitis (H&E, ×100)

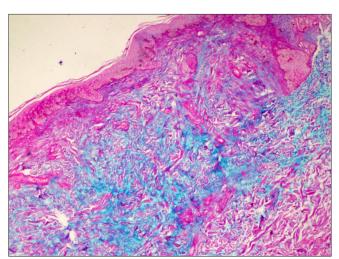

Figure 3b: Prominent dermal mucin deposition (Alcian blue, ×100)

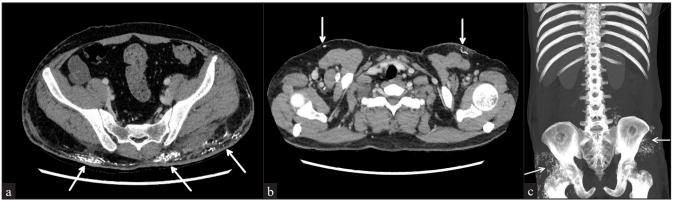

Figure 4a to c: CECT of chest, abdomen and pelvis showing multiple areas of soft tissue calcification (arrows) over (a) upper anterior chest, (b) lower back and (c) around bilateral hip joints

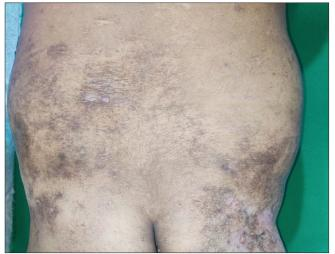

**Figure 5a:** Resolution of the dyspigmented plaques over lower back and right buttock. Guttate hypopigmented papules over the lower back have completely resolved

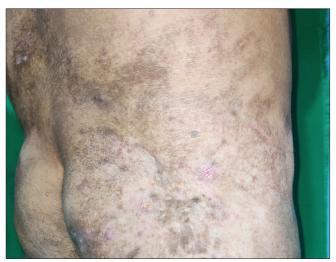

Figure 5b: Lateral view showing healed sinuses over the plaque on right buttock

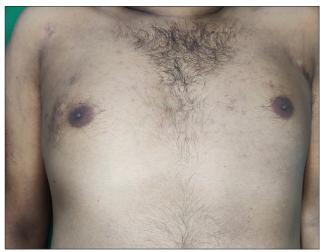

Figure 5c: Residual post-inflammatory hyperpigmentation after healing of dyspigmented plaque on right chest.

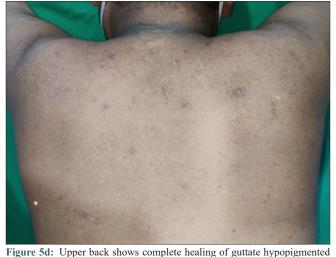

papules and plaques

and proximal extremities which raised several differential diagnoses. Such hypopigmented lesions, in the setting of an autoimmune connective tissue disease, could represent the cutaneous vasculopathic sequelae (atrophie blanche') of Degos disease,6 however the absence of preceding ulcerations and absence of suggestive histopathology and systemic manifestations, coupled with a striking response to treatment excluded this possibility. Lichen sclerosus was excluded by the lack of papillary dermal sclerosis on histopathology, while the clinical pattern did not fit well with salt-and-pepper pigmentation. Given the histological features of atrophic vacuolar interface dermatitis and dermal mucin deposition, along with an excellent response to oral corticosteroids, these lesions could represent a specific cutaneous manifestation of autoimmune connective tissue disease. However, these have not been described in dermatomyositis or other autoimmune connective tissue disease, to the best of our knowledge.

Though our patient had sub-clinical inflammatory myopathy and panniculitis with dystrophic calcification, he lacked the pathognomonic or characteristic cutaneous manifestations of dermatomyositis.<sup>7</sup> It remains to be seen if he develops the more typical skin lesions later.

We report this case for its atypical clinical presentation. Panniculitis is an infrequent cutaneous manifestation of dermatomyositis; the overlying sinuses and the initial granulomatous histopathology initially mislead us, while the guttate hypopigmentation further added to the diagnostic challenge.

## Declaration of patient consent

The authors certify that they have obtained all appropriate patient consent.

Financial support and sponsorship

#### Conflict of interest

There are no conflicts of interest.

# Geetali Kharghoria, Rhea Ahuja, Sudheer Arava<sup>1</sup>, Manisha Jana<sup>2</sup>, Vishal Gupta

Departments of Dermatology & Venereology, ¹Pathology, ²Radio Diagnosis, All India Institute of Medical Sciences, New Delhi, India.

### Corresponding author:

Dr. Vishal Gupta,
Assistant Professor, Department of
Dermatology and Venereology,
All India Institute of Medical Sciences, New Delhi, India.
doctor.vishalgupta@gmail.com

#### References

- Gutierrez Jr A, Wetter DA. Calcinosis cutis in autoimmune connective tissue diseases. Dermatol Ther 2012;25:195–206.
- Santos-Briz A, Calle A, Linos K, Semans B, Carlson A, Sangüeza OP, et al. Dermatomyositis panniculitis: Aclinicopathological and immunohistochemical study of 18 cases. J Eur Acad Dermatol Venereol 2018;32:1352–59.
- 3. Braunstein I, Werth VP. Update on management of connective tissue panniculitides. Dermatol Ther 2012;25:173–82.
- Castillo RL, Femia AN. Covert clues: The non-hallmark cutaneous manifestations of dermatomyositis. Ann Transl Med 2021;9:436.
- Xu XQ, Li GH, Wu H, Li F, Yang Y, Wang H. Calcinosis with sinuses caused by dermatomyositis. Orthop Surg 2010;2:316–8.
- High WA, Aranda J, Patel SB, Cockerell CJ, Costner MI. Is Degos' disease a clinical and histological end point rather than a specific disease? J Am Acad Dermatol 2004;50:895

  –9.
- Bohan A, Peter JB. Polymyositis and dermatomyositis (first of two parts). N Engl J Med 1975;292:344

  –7.

# Chronic active Epstein-Barr virus infection mimicking dermatomyositis

Sir,

Chronic active Epstein-Barr virus (EBV) infection is a rare lymphoproliferative disorder that presents with prolonged infectious mononucleosis-like symptoms and a sustained EBV deoxyribonucleic acid (DNA) load in the peripheral blood. It is a type of progressive disease that presents with benign, borderline or malignant histologic morphology and varied biological behaviour. Patients with chronic active Epstein-Barr virus often presents with fever, hepatosplenomegaly, lymphadenopathy, gastrointestinal damage, pancytopenia, interstitial pneumonia, a variety of rashes, etc. However, chronic active Epstein-Barr virus mimicking dermatomyositis is rare. We herein report such a case report.

A 27-year-old male complained of swelling and redness of the face along with weakness of limbs for two months. High fever was also present during the course of the disease. Physical examination revealed oedema of face including both eyelids, dark erythema, papules, hyperpigmentation and crusting on the limbs and trunk [Figure 1 (a-c)]. Two peanut-size lymph nodes were palpable, one each in the left supraclavicular and left inguinal region. The power of the muscles in the proximal extremities was grade IV.

Laboratory examinations showed the alanine aminotransferase level to be 102 IU/L (Normal <50 IU/L) and the creatine phosphokinase level to be 2342 IU/L (19~226 IU/L). Electromyography revealed myogenic damage of deltoid muscle, biceps brachii muscle and vastus medialis muscle, with spontaneous potential and shortened duration of light force contraction. Correlating the clinical and laboratory findings, a diagnosis of dermatomyositis was made. However, immunologic testing was negative. Biopsy of the necrotic papules on the forearm showed dense lymphoid cell infiltration in the dermis and subcutaneous layer of fat. The infiltrating cells were most positive for Epstein-Barr virus-encoded RNA (EBER)1/2, minority positive for CD3, CD5 and T-cell intracellular antigen (TIA)-1, weakly positive for cluster of differentiation (CD)56 and granzyme B (GrB), but negative for CD2, CD4, CD7, CD8, CD20 and CD30. The Ki-67 proliferative index was approximately 20% [Figure 2 (a-i)]. Biopsy specimens from the right deltoid muscle showed a large amount of focal infiltration of medium-sized atypical lymphocytes with irregularly shaped nuclei, around the muscle fibre. Immunophenotype analysis showed atypical lymphocytes were most positive for CD3 and EBER1/2, partially positive for CD2, CD4, CD5, CD7, CD8 and TIA-1, minority positive for CD20, CD30 and

**How to cite this article:** Du D, Li X, Wang L, Hao D, Yan W, Wang L. Chronic active Epstein-Barr virus infection mimicking dermatomyositis. Indian J Dermatol Venereol Leprol 2023;89:94-99.

Received: May, 2021 Accepted: June, 2022 EPub Ahead of Print: October, 2022 Published: January, 2023

**DOI**: 10.25259/IJDVL\_485\_2021 **PMID**: 36331832

This is an open-access article distributed under the terms of the Creative Commons Attribution-Non Commercial-Share Alike 4.0 License, which allows others to remix, transform, and build upon the work non-commercially, as long as the author is credited and the new creations are licensed under the identical terms.