Entomodermoscopy: A tool for hunting bed bug

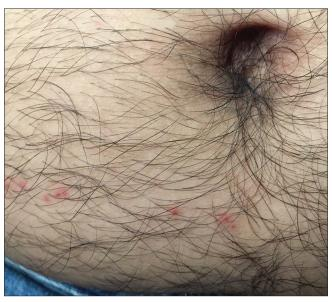

Figure 1: Erythematous papules over the abdomen arranged in groups in a characteristic "breakfast, lunch, dinner" pattern

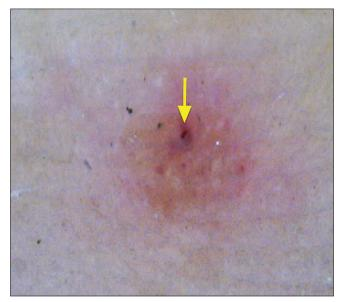

Figure 2a: Polarizing dermoscopy showing diffuse erythema with a central hemorrhagic punctum. (×50; Polarizing; Dino-Lite AM413ZT)

An old destitute man, brought on a wheel chair, presented with multiple red itchy lesions all over the body for the past 3 months. On examination, multiple erythematous papules with and without excoriations were present all over the body, predominantly involving the trunk [Figure 1]. Palms, soles and mucosae were spared. Dermoscopy of the cutaneous lesions revealed presence of a diffuse erythema with a central hemorrhagic punctum [Figure 2a]. *Ex-vivo* dermoscopy of the wooden handle of the wheel chair revealed a number of bed bugs and their eggs hiding among the wooden crevices [Figure 2b and c].

Declaration of patient consent

The authors certify that they have obtained all appropriate patient consent forms. In the form, the patient has given his consent for his images and other clinical information to be reported in the journal. The patient understands that name and initials will not be published and due efforts will be made to conceal identity, but anonymity cannot be guaranteed.

Financial support and sponsorship

Nil.

Access this article online	
Quick Response Code:	Website: www.ijdvl.com
	DOI: 10.4103/ijdvl.IJDVL_791_17

This is an open access journal, and articles are distributed under the terms of the Creative Commons Attribution-NonCommercial-ShareAlike 4.0 License, which allows others to remix, tweak, and build upon the work non-commercially, as long as appropriate credit is given and the new creations are licensed under the identical terms.

For reprints contact: reprints@medknow.com

How to cite this article: Jakhar D, Kaur I. Entomodermoscopy: A tool for hunting bed bug. Indian J Dermatol Venereol Leprol 2019;85:615-6.

Received: December, 2017. Accepted: May, 2018.

Jakhar and Kaur Dermoscopy of bed bug



Figure 2b: Ex vivo dermoscopy of wooden crevices showing multiple bed bugs and their empty eggs (×200; Polarizing; Dino-Lite AM413ZT). Note that an empty egg appears white and translucent, while a viable egg is more opaque and has an red eye



Figure 2c: Close-up dermoscopy of an empty egg of bed bug firmly attached to the surface (×200; Polarizing; Dino-Lite AM413ZT)

Conflicts of interest

There are no conflicts of interest.

Deepak Jakhar, Ishmeet Kaur¹

Department of Dermatology, Sanjay Gandhi Memorial Hospital, ¹Department of Dermatology and STD, University College of Medical Sciences and GTB Hospital (University of Delhi), New Delhi, India

> Correspondence: Dr. Deepak Jakhar, H. No.: 82, V.P.O. Goyla Khurd, New Delhi - 110 071, India. E-mail: dr.deepakjakhar@yahoo.in