

Leser-Trelat sign in a man with breast cancer

Dear Editor,

Men with invasive ductal carcinoma [Infiltrative ductal carcinoma (IDC)] of the breast constitute a rare subset of cancer patients, accounting for about 0.2% of total cancers. Hormonal, environmental, and genetic factors are implicated in its pathogenesis. The risk factors particularly associated with male breast cancer (MBC) include hyperestrogenism, gynaecomastia, Klinefelter's syndrome, and hormone therapy for prostate cancer. Many of these patients are also found to have hormone receptor positivity and underlying BRCA2 germline mutations. ^{2,3} Clinical, dermoscopic, and histopathological examination (HPE) can aid in reaching the correct diagnosis of this rare condition.

A 60-year-old male with no known comorbidities presented to our outpatient department with a reddish swelling over the right nipple for 2 months. There was no history of preceding trauma, itching, or discharge from the lesion. He also reported a sudden generalised eruption of small brownish skin lesions appearing one month before the aforesaid lesion. These started over the trunk and progressed over two months to involve other body parts. On examination, we noted a solitary, pinkish-red, firm, non-tender nodule, measuring 1.8 \times 1.1 \times 1.1 cm over the right nipple area [Figure 1]. There

was no associated lymphadenopathy. There were multiple small brown papules and plaques with a flat rough surface distributed over the trunk [Figure 2]. Clinical differentials of pyogenic granuloma (PG), eccrine poroma (EP), and apocrine hidrocystoma (AH) were considered for the nipple lesion.

Dermoscopy of the nodule revealed branching vessels of variable diameter against a pink background with white areas interspersed in between [Figure 3]. Dermoscopy of the brown plaques revealed milia-like cysts, motheaten borders and pigment network [Figure 4] which were suggestive of seborrheic keratoses (SK) presenting as a sign of 'Leser-Trelat', thereby giving a clue to the presence of an underlying malignancy. The patient was subjected to routine laboratory investigations and fine-needle aspiration cytology (FNAC) of the lesion which showed clusters of polymorphous cells forming vague acini, indicative of infiltrative ductal carcinoma (IDC) of the breast. A lesional biopsy revealed tumour cells scattered individually with focal acini formation, moderate pleomorphism, and scanty mitosis [Figure 5]. A thorough radiological examination, including contrast-enhanced computed tomography (CECT) of the chest, abdomen, and pelvis, indicated no abnormalities. The patient underwent a radical mastectomy and axillary lymph

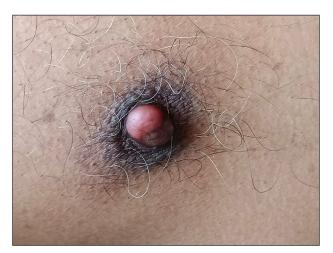

Figure 1: Solitary, pinkish-red nodule over the right nipple area.

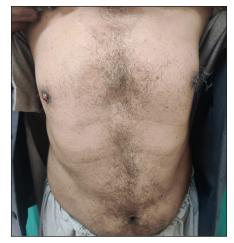

Figure 2: Multiple seborrheic keratoses present over the trunk.

How to cite this article: UI Islam SM, Trumboo T, Bashir Y, Sultan SJ,. Leser-Trelat sign in a man with breast cancer. Indian J Dermatol Venereol Leprol. doi: 10.25259/IJDVL 491 2023

Received: May, 2023 Accepted: December, 2023 EPub Ahead of Print: April, 2024

DOI: 10.25259/IJDVL 491 2023

This is an open-access article distributed under the terms of the Creative Commons Attribution-Non Commercial-Share Alike 4.0 License, which allows others to remix, tweak, and build upon the work non-commercially, as long as the author is credited and the new creations are licensed under the identical terms.

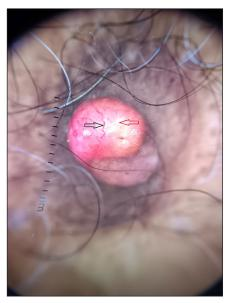

Figure 3: Dermoscopy showing branching arborising vessels (black arrow) of variable diameter against a pink background with interspersed white structureless areas (red arrow). (Dermlite DL4, polarised mode,10x)

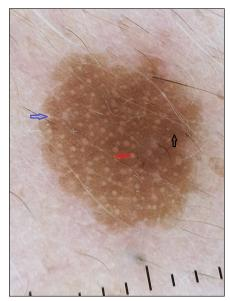

Figure 4:Dermoscopy showing milia-like cysts (red arrow) and moth-eaten borders (blue arrow) and pigment network (black arrow). (Dermlite DL4, polarised mode, 10x)

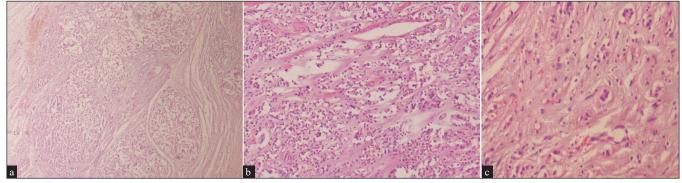

Figure 5: Histopathological examination showing cells scattered individually. High-power view showing pleomorphic cells in sheets with increased nuclear-cytoplasmic ratio (N/C ratio), irregular nuclear contours, prominent nucleoli, and scant mitosis (Haematoxylin & Eosin; (a) 40x, (b) 100x and (c) 400x).

node dissection. Histological analysis of the 12 × 9 × 1 cm mastectomy specimen was consistent with Scarff–Bloom–Richardson (SBR) Grade II IDC with no evidence of tumour invasion in level I and level II lymph nodes and American Joint Committee on Cancer (AJCC) stage IIIB (pT4bN0M0). Estrogen, progesterone, Ki-6(MIB-1) receptor positivity, and HER/2 negativity were noted. Subsequently, the patient underwent chemotherapy and later was lost to follow-up.

Male breast cancer (MBC) is an underdiagnosed entity. The age at presentation is often advanced in men as compared to women due to the delay in diagnosis and the low index of suspicion.^{3,4} It presents as an asymptomatic palpable lump behind the areola and, in many cases, may be associated with spotting or bleeding from the nipple.¹ The Leser Trelat sign, a paraneoplastic syndrome has been linked to a variety of cancers, most commonly adenocarcinoma of the colon, breast, and stomach. These lesions are well-defined

pigmented lesions that range in colour from skin coloured to tan to brown-black. They have a 'stuck-on' appearance and a waxy or velvety texture.⁵

IDC can mimic other dermatological conditions that can be differentiated on dermoscopy. [Table 1]⁶ Akay *et al.*⁷ in 2019 have reported a unique case of a pigmented primary MBC mimicking melanoma. The dermoscopy revealed features like peppering, collarette of scales, ulceration with haemorrhages, central white structureless areas, white lines, and polymorphic vascular structures.

Due to its rarity and close clinical resemblance to various appendageal tumours, diagnosis of MBC becomes challenging. Dermoscopy can serve as a valuable bedside tool in differentiating these conditions with confirmation by histology. This case report describes the dermoscopic features of IDC which have not been reported in the literature so far.

Table 1: Differential diagnosis & their observed dermoscopic features		
S.no.	Disease	Dermoscopic features observed
1.	Pyogenic granuloma	Reddish homogenous areas, white collarette at the periphery, white rail lines, and a polymorphic vascular pattern.
2.	Eccrine poroma	Branched vessels with rounded endings, yellow structureless areas, and milky-red globules.
3.	Apocrine hidrocystoma	Pink, blue, or yellow homogenous areas with arborising vessels and brown pigment lobules.
4.	Our case	Arborising branching vessels of variable diameter against a pink background with interspersed white structureless areas.

Declaration of patient consent

The authors certify that they have obtained all appropriate patient consent.

Financial support and sponsorship

Conflicts of interest

There are no conflicts of interest

Use of artificial intelligence (AI)-assisted technology for manuscript preparation

The authors confirm that there was no use of artificial intelligence (AI)-assisted technology for assisting in the writing or editing of the manuscript and no images were manipulated using AI.

Mohd Shurjeel Ul Islam, Taiba Trumboo, Yaqzata Bashir, Sheikh Javeed Sultan

Department of Dermatology, Venereology & Leprosy, Government Medical College Srinagar, India.

Corresponding author:

Dr. Sheikh Javeed Sultan,
Department of Dermatology, Venereology & Leprosy,
Government Medical College Srinagar, India.
sisultan@gmail.com

References

- Fiala L, Coufal O, Fait V, Foretová L. Karcminom prsu u muzunase zkusenosti [Male breast cancer--our experience]. Rozhl Chir 2010;89:612-8.
- Anderson WF, Jatoi I, Tse J, Rosenberg PS. Male breast cancer: A population-based comparison with female breast cancer. J Clin Oncol 2010;28:232–9.
- Weiss JR, Moysich KB, Swede H. Epidemiology of male breast cancer. Cancer Epidemiol Biomarkers Prev 2005;14:20–6.
- Hill TD, Khamis HJ, Tyczynski JE, Berkel HJ. Comparison of male and female breast cancer incidence trends, tumor characteristics, and survival. Ann Epidemiol 2005;15:773

 –80.
- Bernett CN, Schmieder GJ. Leser-trelat sign. 2022 Sep 12. In: StatPearls. Treasure Island (FL): StatPearls Publishing; 2023 Jan.
- Zaballos P, Gómez-Martín I, Martin JM, Bañuls J. Dermoscopy of adnexal tumors. Dermatol Clin 2018;36:397–412.
- Akay BN, Yildizhan IK, Kirmizi A, Ozakinci H, Bostanci S. Pigmented primary carcinoma of the breast in a man: A dermoscopic challenge. Dermatol Pract Concept 2019;10:e2020021.