Original Article

Lichenoid pseudovesicular papular eruption on nose: A papular facial dermatosis probably related to actinic lichen nitidus or micropapular polymorphous light eruption

Saurabh Singh, Ashok Singh¹, Saumyaranjan Mallick¹, Sudheer Arava¹, M. Ramam²

Department of Dermatology, All India Institute of Medical Sciences, Jodhpur, Rajasthan, Departments of ¹Pathology and ²Dermatology, All India Institute of Medical Sciences, New Delhi, India

Abstract

Background: Facial papules are a feature of several clinical conditions and may present both diagnostic and therapeutic challenges.

Aim: To describe a grouped papular eruption on the nose and adjoining cheeks that has not been well characterized previously.

Materials and Methods: A series of consecutive patients with a papular eruption predominantly involving nose and cheeks were evaluated, treated and followed up prospectively at tertiary care centers. Demographic details, clinical features, histopathology and response to treatment were recorded.

Results: There were five men and six women (mean age 29.9 ± 6.9 years) who had disease for a mean duration of 17.3 ± 11.1 months. All patients presented with a predominantly asymptomatic eruption of monomorphic, pseudovesicular, grouped, skin colored to slightly erythematous papules prominently involving the tip of nose, nasal alae, philtrum and the adjoining cheeks. A total of 15 biopsies from 11 patients were analyzed and the predominant finding was a dense, focal lymphoid infiltrate restricted to the upper dermis with basal cell damage and atrophy of the overlying epidermis. The eruption ran a chronic course from several months to years.

Limitations: Direct immunofluorescence could not be performed except in one case. Immunohistochemical stains for CD4 and CD8 could not be done owing to nonavailability. Phototesting was undertaken in one patient only.

Conclusion: Small grouped papules on the nose and adjoining skin with a lichenoid histopathology appear to represent a distinct clinicopathological entity. It may be related to actinic lichen nitidus/micropapular variant of polymorphous light eruption.

Key words: Granulosis rubra nasi, lichen nitidus, lichenoid eruption, nasal pseudovesicular eruption, polymorphous light eruption

Access this article online				
Quick Response Code:	Website:			
(S) (M) (S) (S) (S) (S) (S) (S) (S) (S) (S) (S	www.ijdvl.com			
	DOI: 10.4103/ijdvl.IJDVL_347_18			

Correspondence:

Dr. Saurabh Singh, Dermatology OPD, Main OPD Block, All India Institute of Medical Sciences, Basni Phase-2nd, Jodhpur - 342 005, Rajasthan, India. E-mail: saurabhdoc@yahoo.co.in

This is an open access journal, and articles are distributed under the terms of the Creative Commons Attribution-NonCommercial-ShareAlike 4.0 License, which allows others to remix, tweak, and build upon the work non-commercially, as long as appropriate credit is given and the new creations are licensed under the identical terms.

For reprints contact: reprints@medknow.com

How to cite this article: Singh S, Singh A, Mallick S, Arava S, Ramam M. Lichenoid pseudovesicular papular eruption on nose: A papular facial dermatosis probably related to actinic lichen nitidus or micropapular polymorphous light eruption. Indian J Dermatol Venereol Leprol 2019;85:597-604.

Received: June, 2018. Accepted: September, 2018.

Introduction

Facial papules may be the presenting feature of several conditions, including inflammatory, photosensitive, infective and granulomatous disorders as well as benign and malignant neoplasms. Lichenoid skin eruptions consist of a clinically heterogeneous group, which is more or less unified by histopathological similarities. Some of the papular lichenoid eruptions that affect face include lichen planus, actinic lichen planus, lichen nitidus and rarely, lichenoid drug eruption and discoid lupus erythematosus. These entities may be confused with other papular facial disorders such as rosacea, discoid lupus erythematosus, granulosis rubra nasi, granulomatous perioral and facial dermatitis, acne agminata, sarcoidosis, Jessner's lymphocytic infiltrate, papular solar elastosis and rarely, polymorphous light eruption. The differentiation between these entities requires clinical, histopathological and laboratory evaluation. Over the past few years, we have recorded a series of patients presenting with a relatively asymptomatic tiny pseudovesicular papular eruption involving the nose and adjoining areas that predominantly showed a lichenoid infiltrate on biopsy. This condition does not fit well into the previously described facial papular disorders or another clinicopathological entity. We present our observations in a series of 11 patients.

Materials and Methods

The first case of this distinctive nasal and facial eruption was seen by the lead author (SS) at AIIMS, Delhi in February 2012. Consecutive patients seen in subsequent years matching the clinical profile were evaluated and followed up at different centers wherever SS worked (AIIMS-Delhi, ESICMCH-Faridabad and AIIMS-Jodhpur). Clinical profiling of the cases was done by SS and/or MR, whereas histopathology findings were noted by all authors. A standard 4 mm punch biopsy was performed on all patients and stained with hematoxylin-eosin, special stains (Alcian blue, periodic acid-Schiff) and immunohistochemical stains (CD3, CD20), as appropriate. The blood investigations performed included complete blood count and peripheral smear, erythrocyte sedimentation rate, serum biochemistry, antinuclear antibody (Hep2 immunofluorescence) and thyroid stimulating hormone (whenever suspected clinically). Other investigations were performed if deemed clinically relevant.

Results

There were six women and five men, and the mean age at presentation was 29.9 ± 6.9 years (21–40 years) and the mean duration of disease was 17.4 ± 11.1 months (3–40 months). All patients had skin type IV and belonged to Northern India (Delhi-NCR, Haryana, Uttar Pradesh and Bihar).The lesions were asymptomatic in eight patients, while three patients complained of increased erythema, sweating and pruritus on exposure to sunlight. There was no history of rosacea or

collagen vascular disease or aggravation to food or emotional stimuli. There was no history of hyperhidrosis on nose, insect bite, facial flushing or burning. Drug history and occupation were noncontributory. Four females were homemakers and one was a student. All the males were predominantly indoor office workers.

Barring minor differences, the clinical and histopathological findings in all our cases were strikingly similar [Table 1]. In summary, the lesions started gradually over a few weeks from skin colored micropapular eruption to varying hues of skin colored, erythematous or hyperpigmented grouped papules predominantly involving the nose and adjoining centro-facial region. The representative lesions were 1-2 mm sized, skin colored to erythematous, pseudovesicular papules uniformly involving the nose tip [Figure 1(a)-(c)]. The other common sites were nasal alae (eight patients), bridge of nose (three patients), cheeks (three patients), below the ala (two patients) and forehead (two patients). Case 1 showed the most extensive eruption with marked involvement of the nose, a diffuse papular infiltration on the cheeks and papules on the forehead [Figure 1(c)]. Mild background erythema was noticed in four patients. Papules showed predominant hyperpigmentation in three patients. Other associated findings were presence of asymptomatic hypopigmented, grouped, nonkoebnerizing plane-topped papules on the dorsae of hands [Case 1 – Figure 2a and Case 9 – Figure 2b] and forearms [two patients, Cases 4 and 6].

Diascopy did not reveal apple jelly nodules. The clinical differential diagnoses considered were granulosis rubra nasi, eccrine hidrocystoma, rosacea, papular sarcoidosis, discoid lupus erythematosus, idiopathic photodermatoses (actinic lichen nitidus/micropapular polymorphous light eruption), pseudolymphoma and papular elastosis.

A total of 15 punch biopsies from 11 patients (including four biopsies from patient 1 and two biopsies from patient 4, done at different times) were evaluated. The typical findings were a focal nodular lymphoid aggregate in the papillary/upper dermis (11 biopsies), epidermal basal cell degeneration (13 biopsies, predominantly necrotic in eight and vacuolar in five) and focal epidermal atrophy (seven biopsies). All three findings were seen in seven biopsies. Basal cell degeneration was focal in eight and confluent in five biopsies. Other findings included follicular plugging (12 biopsies), moderate to marked pigment incontinence (11 biopsies) and ill-defined aggregates of epithelioid cells within the infiltrates (six biopsies). Histopathologic findings are summarized in Figure 3[(a) to (c)]--. Special stains, including Ziehl-Neelsen, Alcian blue and periodic acid-Schiff, were done in all cases and were noncontributory. Immunohistochemistry showed nearly equal numbers of lymphocytes stained with anti-CD3 and anti-CD20 antibodies. Direct immunofluorescence was

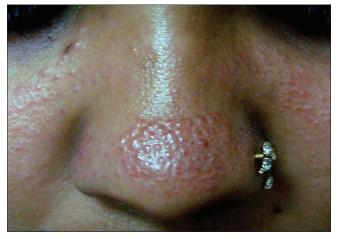

Figure 1a: Clinical images of the patients. Case 2 (front): grouped, erythematous to skin colored, 1–2 mm sized, pseudovesicular papules prominently involving the nose tip, side of nose and medial cheeks

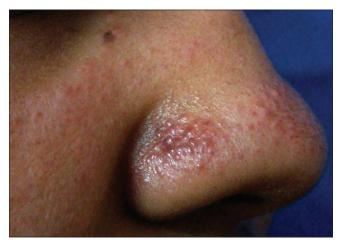

Figure 1b: Case 2 (side profile): grouped, erythematous to skin colored, 1–2 mm sized, pseudovesicular papules prominently involving the nasal ala (right)

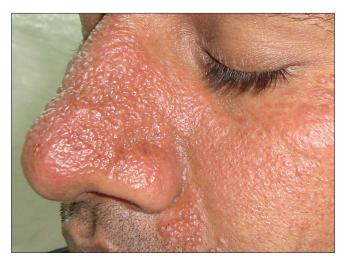

Figure 1c: Case 1 (side profile): grouped, erythematous to skin colored, 1–2 mm sized, pseudovesicular papules which are diffusely involving the nose tip, nasal bridge and medial cheeks and more discrete over the alae and area below the nasal alae

performed only on one biopsy (patient 4) and did not reveal deposits of any immunoreactants. The papules on the dorsae of hand in two patients were biopsied, and in both patients they revealed features suggestive of lichen nitidus. All blood investigations were within the normal range. In view of the extensive involvement, Case 1 received a diagnosis of chronic actinic dermatitis and underwent phototesting with ultraviolet A (maximum 20 J/cm²) and narrowband UVB (maximum 1 J/cm²) but showed lack of photosensitivity to these wavelengths. Other patients were not phototested.

Treatment and follow-up of all patients are summarized in Table 1. Overall, nine patients followed up for a mean period of 31.2 ± 21.8 months (1.5–54 months) and two patients were lost to follow-up (patients 2 and 9). In total, five patients showed a tendency for partial/complete spontaneous remission. Case 1 was initially treated with photoprotection, sunscreens and oral hydroxychloroquine 400 mg per day for 3 months without improvement. Topical tacrolimus 0.1% ointment once at night was then added and the patient showed significant improvement after 2 months with complete resolution of erythema, significant flattening of papules on the cheek and forehead, and partial improvement in papules on the nose and adjoining skin [Figure 4(a) and (b)]. Case 3 was initially treated with oral doxycycline 100 mg twice daily along with topical tacrolimus 0.1% and sunscreens for 2 weeks with a mild response. She had 30 to 40% improvement over the next 3 weeks but was then lost to follow-up. She claimed to be significantly better without treatment, when contacted telephonically 7 years later. Case 4 was initially treated with oral hydroxychloroquine 400 mg/day which he took for a year and with mild improvement. On switching to topical tacrolimus 0.1% ointment once at night, he reported near-complete resolution in 3 weeks. He continues to use topical tacrolimus intermittently for mild flares.

Discussion

The eruption in our patients appears distinct from other facial dermatoses which were considered in the differential diagnosis [Table 2], including granulosis rubra nasi and papular variants of rosacea, sarcoidosis and pseudolymphomas.

Granulosis rubra nasi is characterized by tiny papules/vesicles and erythema prominently on the nose and hence closely resembles the eruption in our patients. It has a peak incidence in younger children and usually resolves at puberty, but this was not the case in our series. However, none of our patients reported nasal hyperhidrosis which is uniformly associated with granulosis rubra nasi.¹ Besides, biopsy of granulosis rubra nasi shows a minimal inflammatory infiltrate, unlike the dense lichenoid infiltrates in our cases. Granulomatous and papular variants of rosacea have overlapping clinical features in the form of small papules on the facial convexities, often accompanied by erythema and telangiectasias. Some patients have predominant nasal involvement. However, rosacea

Table 1: Summary of clinical and histopathological characteristics and response to treatment								ment
Patient number	Age/ sex	Duration	Symptoms	Color	Morphology	Site	Histopathology	Treatment and course
1	28/ male	6 months	Asymptomatic	Skin colored to mildly erythematous	Grouped pseudovesicular papules and papular infiltration. Mild background erythema	Nose, cheeks, area below the nasal alae and forehead	Four biopsies over 3 years. Infiltrated area: Pan-dermal dense diffuse band-like lymphocytic infiltrate with multifocal basal cell degeneration. Mild epidermal atrophy noted. Three biopsies from papules - focal nodular lymphocytic infiltrate in all but with basal degeneration in 1. Ill-defined histiocytic aggregates seen in three biopsies	Chronic course, most responsive to topical tacrolimus 0.1% Follow-up: 42 months
2	21/ female	6 months	Asymptomatic	Skin colored	Grouped shiny pseudovesicular papules	Nose tip, alae, extending also to cheeks	Nodular lymphoid aggregate in papillary dermis along with localized vacuolar degeneration of overlying epidermis	Lost to follow-up
3	35/ female	18 months	Increased erythema and mild cranio-facial hyperhidrosis on sun exposure	Skin colored to mildly erythematous	Grouped shiny pseudovesicular papules. Mild background erythema	Nose, area below the nasal alae, adjoining cheeks, forehead	Focal, nodular lymphoid aggregate in papillary dermis with overlying epidermal atrophy and localized vacuolar (more than necrotic) basal cell degeneration	Chronic course, moderate response to topical tacrolimus 0.1%. Spontaneous partial winter resolution Follow-up: 54 months, spontaneously better, currently off treatment
4	27/ male	18 months	Mild pruritus and increased erythema on sun exposure	Erythematous to skin colored	Pseudovesicular papules	Nose tip, alae and some extension onto bridge	Biopsied two times, 2 years apart. Focal lymphoid aggregate in a dermal papilla with overlying epidermal atrophy and a few necrotic keratinocytes in the basal layer with marked pigment incontinence. The second biopsy was similar but showed focal vacuolar basal cell degeneration and minimal pigment incontinence	Chronic course. Responded dramatically to topical tacrolimus 0.1%. Spontaneous partial winter resolution Follow-up: 48 months, using tacrolimus on and off for mild recurrences
5	40/ female	3 months	Asymptomatic	Hyperpigmented to violaceous	Grouped pseudovesicular papules	Nose tip	Dense diffuse band-like lymphocytic infiltrate with multifocal basal cell necrotic degeneration, marked pigment incontinence	Papules resolved completely and pigmentation reduced with topical tacrolimus 0.1%. Follow-up: 1.5 months
6	37/ female	3 months	Asymptomatic	Reddish brown	Grouped pseudovesicular papules	Tip of nose, both alae	Focal, nodular lymphoid aggregate in papillary dermis. Epidermal basal cell necrotic degeneration present both adjoining the infiltrate as well as beyond, marked pigment incontinence	Chronic course, partial spontaneous remission in 1 month. Progressed to nasal alae and persistent. Follow-up: 54 months
7	24/ female	12 months	Asymptomatic	Skin colored	Grouped pseudovesicular papules with mild background erythema and pigmentation	Nose tip, alae, extending upwards to bridge and adjoining cheeks	Nodular lymphoid aggregate in the papillary dermis beneath a focally atrophic epidermis, with localized vacuolar and necrotic basal cell damage. Few epitheloid histiocytes in upper dermis	Significant (>75%) spontaneous resolution over 1 month. Reported relapse after 4 months but was lost to follow-up thereafter. Follow-up: 5 months

Contd...

Table 1: Contd								
Patient number	Age/ sex	Duration	Symptoms	Color	Morphology	Site	Histopathology	Treatment and course
8	27/ male	18 months	Asymptomatic	Skin colored to erythematous	Grouped pseudovesicular papules with mild background erythema	Tip of nose with slight extension to alae	Dense diffuse lymphocytic infiltrate underneath an atrophic epidermis, with confluent basal cell necrotic degeneration	Chronic course, spontaneously remitting and relapsing over 3 years, was advised topical clindamycin but did not use it. Follow-up: 36 months
9	28/ male	22 months	Asymptomatic	Skin colored to hyperpigmented	Grouped pseudovesicular papules	Nose tip, alae	Dense nodular lymphocytic infiltrate with confluent necrotic basal cell degeneration, moderate to marked pigment incontinence	Lost to follow-up
10	22/ male	24 months	Asymptomatic	Skin colored to erythematous	Grouped pseudovesicular papules	Nose tip, alae	Focal nodular lymphoid aggregate in papillary dermis under a focally atrophic epidermis with scant necrotic basal cell damage	remitting and relapsing
11	40/ female		Pruritus on excessive sun exposure	Skin colored to slightly erythematous	Grouped pseudovesicular papules	Nose tip mainly, few on alae	Focal nodular lymphoid aggregate in papillary dermis with confluent epidermal atrophy and a few scattered vacuolated epidermal basal cells. Moderate pigment incontinence	Chronic course. Doxycycline for 4 weeks, tacrolimus 0.1% topically for 3 months with 90% improvement. Follow-up: 4 months

shows a moderate, follicle-centered infiltrate of lymphocytes and histiocytes and/or small epithelioid granulomas and granulomatous rosacea is primarily a histological variant.² Lichenoid infiltrates, as seen in our patients, are not a feature of any form of rosacea. The recently described miliarial-type perifollicular B-cell pseudolymphoma presents with tiny papules but these are scattered on the face and do not have a preference for the nose or central face. Biopsy reveals perifollicular germinal centers without epidermal changes.³ Jessner's lymphocytic infiltrate also shows a facial papular eruption but is often asymmetric and is characterized more commonly by plaque-type lesions situated away from the nose.⁴ Histopathology shows a predominant perivascular lymphoid infiltrate without epidermal changes, unlike the findings in our patients.⁴ Sarcoidosis, eccrine hidrocystoma, discoid lupus erythematosus and papular solar elastosis were easily excluded on histopathology.

Other authors appear to have seen similar cases. One previous report described a 16-year-old boy with a diffuse papular infiltration on the nose and cheeks and hyperhidrosis of the nose tip for 5 years. The accompanying high-power photomicrograph shows a moderately dense lymphocytic infiltrate in the dermis. A diagnosis of granulosis rubra nasi was made but there was no comment on the histopathological finding, which is unlike that seen in this condition.¹ Two other reports appear to be of the same woman, described at different ages by different authors from the same city.^{5,6} These articles describe a young woman with a longstanding,

photosensitive eruption composed of erythematous vesicles on the cheeks, nose and forehead. Biopsy revealed a moderate to dense nodular lymphoid aggregate mainly in the upper dermis. The first report labeled the condition granulosis rubra nasi, whereas the second report labeled it as a T-cell predominant cutaneous lymphoid hyperplasia. The clinical and histopathological appearance in all these three reports is similar to those noted in our patients and we believe they may represent the eruption we have described in this paper.

A micropapular variant of polymorphous light eruption has been described in darker skin types and has been reported under different names.7-12 The histopathological spectrum of this eruption includes a lichenoid dermatitis resembling lichen nitidus, a spongiotic dermatitis and a psoriasiform dermatitis. Although it uniformly spares the face, the clinical and histopathological appearance and the skin phototype of affected patients resembles that in our patients. Actinic lichen nitidus is characterized by classic lesions of lichen nitidus developing predominantly on photo-exposed sites and may show koebnerization as in classic lichen nitidus. Histologically, there is a focal lichenoid infiltrate with admixture of histiocytes and giant cells indistinguishable from lichen nitidus.¹³ Some authors believe actinic lichen nitidus is a variant of micropapular polymorphous light eruption described as summertime actinic lichenoid eruption,^{7,14} while others believe that it is an independent entity.9

Some clinical and histopathological resemblance to actinic lichen nitidus was evident in our patients though histiocytes

were not prominent in the infiltrate and the pseudovesicular nature of eruption was striking. These features would be

Table 2: Comparison of clinical and histopathological findings of the various differential diagnoses of lichenoid pseudovesicular
papular eruption on nose

Differential	Characteristics							
diagnosis	Clinica	al	Histopathological					
	Classic findings	Our series	Classic findings	Our series				
Granulosis rubra nasi	Erythema, hyperhidrosis, papules/vesicles	No background erythema/ hyperhidrosis/vesicles	Dilated eccrine ducts	No dilation. Dense inflammation				
Micropapular polymorphous light eruption	Photo-localized micropapules/ papules sparing face	Only face involved (nose, adjoining cheeks/ forehead)	Different patterns resembling spongiotic dermatitis, psoriasiform dermatitis, lichenoid dermatitis and lichen nitidus	Only lichenoid interface dermatitis but prominently focal and dense lymphocytic infiltrate in papilla				
Rosacea	Erythema, telangiectasias, papules and pustules, flushing, burning	No telangiectasias/ pustules/flushing/burning	Perivascular and perifollicular lymphocytic/mixed infiltrate, perifollicular granuloma in some	Localization of dense infiltrate only in dermal papilla or upper dermis				
Actinic lichen nitidus	Photo-localized plane topped skin colored to hypopigmented papules, koebnerization may be present	Not plane-topped. No hypopigmentation/ koebnerization	Histiocyte predominant focal nodular infiltrate expanding the dermal papilla with epidermal basal cell damage. Downward extension of rete ridges at sides of the infiltrate	Features overlap but there was a paucity of histiocytes				
Pseudolymphoma	Erythematous papules/plaques/ nodules	Only faint erythema. No plaques/nodules	Nodular lymphocytic infiltrates	Combination of nodular papillary infiltrate with interface change				
Other photodermatoses (chronic actinic dermatitis)	Photo-localized infiltrated plaques/nodules. Lichenification	No plaques/nodules/ lichenification	Dermal edema, perivascular lymphocytic infiltrate	No edema or perivascular localization				
Papular sarcoidosis	Discrete dome-shaped, skin colored to erythematous, papules	Not dome-shaped	Compact dermal epithelioid cell granulomas	No granulomas				
Lupus erythematosus	Discoid plaques, photo-localized scaly erythematous/depigmented plaques	No plaques. Nonscaly. No depigmentation	Basal cell damage, follicular plugging, superficial and deep lymphocytic infiltrates, basement membrane thickening, dermal mucin	No follicular plugging/ basement membrane thickening/deep infiltrates/ dermal mucin				
Eccrine hidrocystoma	Vesicles, may worsen with heat	No vesicles	Unilocular cysts with cuboidal/ flat lining	No cyst				
Papular solar elastosis	Papules, shiny, of varying colors, 1-10 mm in size	Mainly skin colored	Prominent solar elastosis in the papillary dermis, mild to minimal infiltrates	No solar elastosis noted, dense papillary dermal infiltrates				

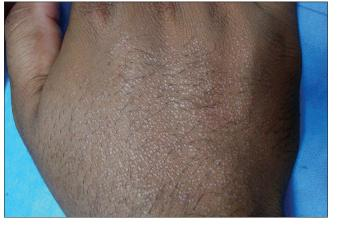

Figure 2a: Clinical images of extra-facial lesions. Grouped skin colored to hypopigmented tiny plane-topped papules on dorsum of right hand (Case 1)

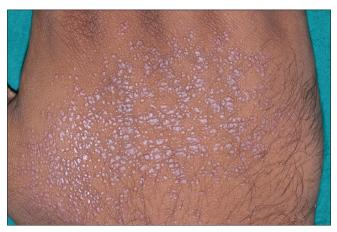

Figure 2b: Grouped violaceous plane-topped papules over the dorsum of right hand (Case 9)

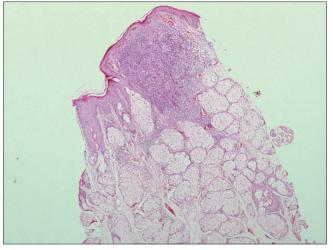

Figure 3a: Histopathologic findings on punch biopsies. Case 4 (papule): single nodular aggregate of lymphomononuclear infiltrate in the upper dermis, expanding the dermal papilla with atrophy and basal damage of overlying epidermis [hematoxylin and eosin (H and E), x40]

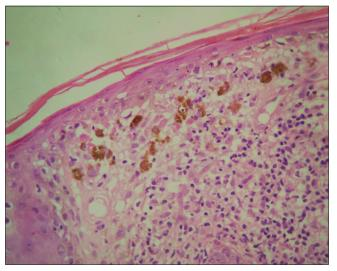

Figure 3c: Case 1 (infiltrated area). Marked epidermal atrophy and confluent necrosis of the basal layer. There is basal cell necrosis, multiple colloid bodies along with lymphocytic infiltrate and pigment incontinence in papillary dermis (H and E, \times 400)

unusual for actinic lichen nitidus. Despite this, we wonder if the eruption in our patients represents a pseudovesicular variant of either actinic lichen nitidus or facial micropapular polymorphous light eruption in view of the grouped shiny photolocalized papular eruption. Further studies may resolve this dilemma but a descriptive term such as lichenoid pseudovesicular papular eruption of the nose may help to categorize this group of patients and facilitate their recognition and study by other workers till its nosological position is settled.

The exact etiopathogenesis of the eruption remains obscure. The reason for the pseudovesicular appearance of the lesions is unclear but may be possibly because of the overlying epidermal atrophy, which is a feature of other translucent

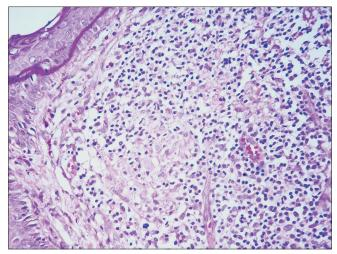

Figure 3b: Case 7 (papule): nodular dense aggregate of lymphomononuclear infiltrate in the papillary dermis, expanding the dermal papilla with atrophy of overlying epidermis and focal basal cell vacuolization. Mild papillary dermal edema is also noted in the area of the infiltrate with few histiocytes (H and E, \times 400)

lesions such as sarcoidosis and eccrine hidrocystoma. Sunlight seemed to play a role in some of our patients: three patients had photosensitive erythema and pruritus, two patients had spontaneous partial remission in winters, whereas two patients had asymptomatic lichen nitidus-like lesions on the dorsae of both hands. Geographical location or occupation did not appear to play a role in our patients and there was no association with drug intake.

Our report has some limitations. The length of follow-up was relatively short in some patients. Direct immunofluorescence to look for immunoreactant deposition was performed in only one patient and phototesting was also undertaken in one patient only. Immunohistochemical stains for CD4 and CD8 could not be done owing to nonavailability.

Conclusion

We describe a distinctive pseudovesicular, monomorphic micropapular eruption predominantly involving the nose and adjoining cheeks that affects young to middle-aged people with no gender predilection and may be photoaggravated in some cases. It runs a chronic course and responds moderately well to topical tacrolimus. We propose the term lichenoid pseudovesicular papular eruption of the nose for this condition.

Acknowledgment

Dr. Sudhir Singh (ex-senior resident) and Dr. Suman Patra (senior resident), Department of Dermatology, AIIMS, Delhi and Dr. Shanta Passi, Dermatologist at ESIC Medical College and Hospital, Faridabad for helping with collection of cases.

Declaration of patient consent

The authors certify that they have obtained all appropriate patient consent forms. In the form, the patients have given their consent for their images and other clinical information

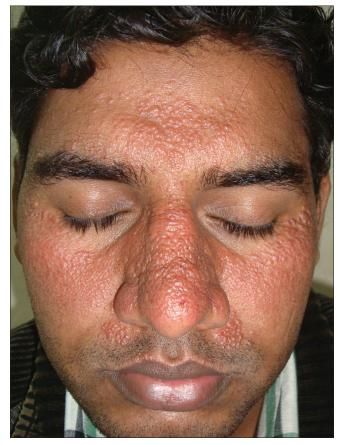

Figure 4a: Effect of topical tacrolimus 0.1% ointment. Case 1, Pre-treatment: Skin colored to erythematous grouped translucent papules involving the nose and adjoining area, a diffuse papular infiltration on the cheeks and forehead

to be reported in the journal. The patients understand that name and initials will not be published and due efforts will be made to conceal identity, but anonymity cannot be guaranteed.

Financial support and sponsorship

Nil.

Conflicts of interest

There are no conflicts of interest.

References

- Sonthalia S, Singal A, Sharma R. Hyperhidrosis, vesicles, and papules over the nose: Granulosis rubra nasi. Indian J Dermatol Venereol Leprol 2012;78:97-8.
- 2. Sanchez JL, Berlingeri-Ramos AC, Dueno DV. Granulomatous Rosacea. Am J Dermatopathol 2008;30:6-9.
- Moulonguet I, Ghnassia M, Molina T, Fraitag S. Miliarial-type perifollicular B-cell pseudolymphoma (lymphocytoma cutis): A misleading eruption in two women. J Cutan Pathol 2012;39:1016-21.
- Engin B, Songür A, Kutlubay Z, Serdaroğlu S. Lymphocytic infiltrations of face. Clin Dermatol 2014;32:101-8.
- 5. Kumar P, Gosai A, Mondal AK, Lal NR, Gharami RC. Granulosis rubra

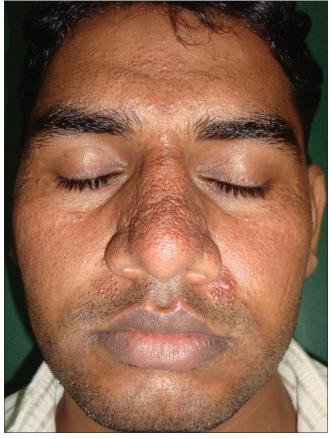

Figure 4b: Case 1, Post-treatment: Two months after application of topical tacrolimus 0.1% ointment, there is complete resolution of erythema, significant flattening of papules on the cheek and forehead and partial improvement in papules on the nose and adjoining skin

nasi: A rare condition treated successfully with topical tacrolimus. Dermatol Reports 2012;4:e5.

- Jain A, Majumdar B, Sen D, Sen S, Mishra P, Samanta A. Asymptomatic papules over central and pericentral areas of the face. Indian Dermatol Online J 2015;6:198-200.
- Bedi TR. Summertime actinic lichenoid eruption. Dermatologica 1978;157:115-25.
- 8. Horio T, Danno K, Furukawa F, Okamoto H. Micropapular light eruption. Nihon Hifuka Gakkai Zasshi 1986;96:519-22.
- Hussain K. Summertime actinic lichenoid eruption, a distinct entity, should be termed actinic lichen nitidus. Arch Dermatol 1998;134:1302-3.
- Kontos AP, Cusack CA, Chaffins M, Lim HW. Polymorphous light eruption in African Americans: Pinpoint papular variant. Photodermatol Photoimmunol Photomed 2002;18:303-6.
- Chiam LY, Chong WS. Pinpoint papular polymorphous light eruption in Asian skin: A variant in darker-skinned individuals. Photodermatol Photoimmunol Photomed 2009;25:71-4.
- Shah N, Khaitan BK, Ramam M, Sharma VK, Singh MK. Photosensitive spongiotic/lichenoid eruption of micropapules and plaques: A morphologically distinct entity. Indian J Dermatol Venereol Leprol 2013;79:497-505.
- Glorioso S, Jackson SC, Kopel AJ, Lewis V, Nicotri T Jr. Actinic lichen nitidus in 3 African American patients. J Am Acad Dermatol 2006;54:S48-9.
- Isaacson D, Turner ML, Elgart ML. Summertime actinic lichenoid eruption (lichen planus actinicus). J Am Acad Dermatol 1981;4:404-11.