A verrucous plaque on the intergluteal cleft

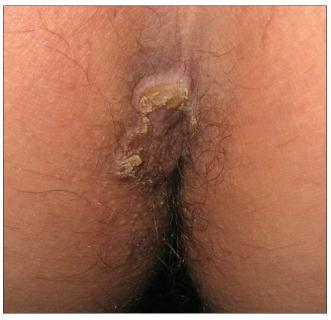

Figure 1: Verrucous plaque with a prominent ridge-like border on the natal cleft

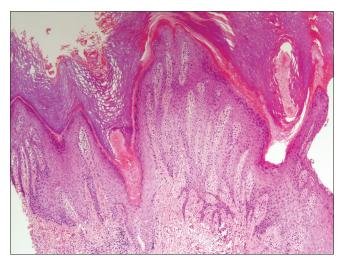

Figure 2a: A digitate epidermis with three parakeratotic columns, focal hypogranulosis and dyskeratotic and vacuolated keratinocytes. Lymphocytic and neutrophilic infiltrate was observed in the upper dermis (H and E, \times 100)

Access this article online	
Quick Response Code:	Website: www.ijdvl.com
	DOI: 10.4103/ijdvl.IJDVL_805_16

We present a case of a 48-year-old man with no relevant personal or family history, who reported a pruriginous lesion in the gluteal cleft of 14 months duration. Physical examination showed a brownish-pink, verruciform plaque with a raised, hyperkeratotic border, 2 cm in diameter, located in the upper region of the gluteal cleft [Figure 1].

Abiopsy was taken with the differential diagnosis of squamous cell carcinoma versus condyloma acuminata. Histological study of the lesion revealed moderate hyperkeratosis associated with verruciform epidermal hyperplasia with significant elongation of the crests [Figure 2], as well as a column of parakeratosis, the lower vertex of which was situated on a reduced granular layer and dyskeratotic, vacuolated keratinocytes.

No amyloid deposition was observed.

What is Your Diagnosis?

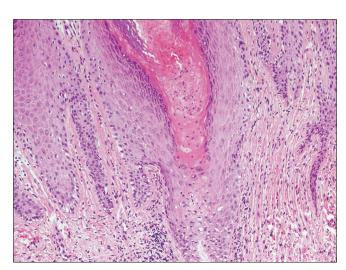

Figure 2b: A column of parakeratosis, the lower vertex of which was situated on a reduced granular layer and dyskeratotic, vacuolated keratinocytes (H and E, ×400)

This is an open access journal, and articles are distributed under the terms of the Creative Commons Attribution-NonCommercial-ShareAlike 4.0 License, which allows others to remix, tweak, and build upon the work non-commercially, as long as appropriate credit is given and the new creations are licensed under the identical terms.

For reprints contact: reprints@medknow.com

How to cite this article: Fernández Ballesteros MD, Gómez Moyano E, Ayala Blanca M, Simonsen S. A verrucous plaque on the intergluteal cleft. Indian J Dermatol Venereol Leprol 2018:84:641-2

Received: September, 2016. Accepted: March, 2017.

Answer

Verrucous porokeratosis.

Discussion

Treatment with a retinoid cream at 0.05% daily for 2 months was started without improvement. Cryosurgery was performed, but the lesion remained. Surgical removal is planned.

Porokeratosis is a primary disorder of epidermal keratinization. Classically, there are five variants: punctate porokeratosis, porokeratosis of Mibelli, linear porokeratosis, disseminated superficial actinic porokeratosis and porokeratosis palmaris et plantaris disseminata. However, verrucous porokeratosis of the gluteal cleft is unknown and we can postulate its probable underdiagnosis due to confusion with other entities. ²

The first reported case was presented by Lucher in 1995, who named it ptychotropic porokeratosis, using two Greek terms, ptythe (cleft) and trope (change or alteration);³ the next case was published by Stone in 1999.⁴ Other descriptions include "hyperkeratotic variant of porokeratosis," "verrucous porokeratosis of Mibelli on the buttocks," "follicular porokeratosis of Mibelli on the buttocks," "hypertrophic perianal porokeratosis" and "genitogluteal porokeratosis." The unifying term "verrucous porokeratosis" is proposed.²

Till now, 35 cases have been described with a clear male predominance (32 men, 3 women).¹⁻⁵ The etiology is unknown, but there appears to be a genetic susceptibility with triggering factors such as repeated trauma to the area.⁵

This variant is characterized by a series of clinical and histological peculiarities. Clinically, it starts as small hyperkeratotic papules with a tendency to join and extend symmetrically on both buttocks, forming a pink verrucous plaque in the shape of butterfly wings with peripheral satellite lesions, accompanied by intense pruritus. ¹⁻⁴ Unlike other variants of porokeratosis, malignant transformation has not been described so far, but it cannot be ruled out completely in porokeratosis. ^{2,5}

In the histological study, there is typically a marked epidermal hyperplasia and multiple concentric cornoid lamellae. 1,5 We found only two cases of a hyperkeratotic variant of porokeratosis with dermal amyloid deposits. 5

The relationship between dermal amyloid deposits and porokeratosis remains unclear, however it seems that the deposits are secondary to the epidermal defect.⁵

This form of porokeratosis may lead to diagnostic doubts with condyloma acuminata, inverted psoriasis, candidiasis of the cleft, lichen sclerosus or tinea corporis.^{1,2}

Different treatments have been attempted, both ablative (surgical removal, cryosurgery and CO₂ laser) and nonablative (topical imiquimod, topical and systemic retinoids and 5-fluorouracil), but none has yet shown acceptable effectiveness.²

In conclusion, verrucous porokeratosis of the gluteal cleft is a nonvenereal diagnosis to consider when evaluating anogenital lesions in men. Recognition of this rare disease is important due to the prognostic and therapeutic implications associated with a correct diagnosis.

Financial support and sponsorship

Nil

Conflicts of interest

There are no conflicts of interest.

M. D. Fernández Ballesteros, E. Gómez Moyano, M. Ayala Blanca¹, S. Simonsen

Departments of Dermatology and ¹Pathology, Hospital Regional Universitario de Malaga, Malaga, Spain

> Correspondence: Dr. E. Gómez Moyano, Department of Dermatology, Plaza Hospital Civil s/n, 29010 Malaga, Spain. E-mail: eligm80@hotmail.com

References

- Tallon B, Blumental G, Bhawan J. Porokeratosis ptychotropica: A lesser-known variant. Clin Exp Dermatol 2009;34:895-7.
- Takiguchi R, White K, White C, Simpson E. Verrucous porokeratosis of the gluteal cleft (porokeratosis ptychotropica): A rare disorder easily misdiagnosed. J of Pathol 2010;37:802-7.
- Lucker GP, Happle R, Steijlen PM. An unusual case of porokeratosis involving the natal cleft: Porokeratosis ptychotropica? Br J Dermatol 1995;132:150.
- McGuigan K, Shurman D, Campanelli C, Lee J. Porokeratosis ptychotropica: A clinically distinct variant of porokeratosis. J Am Acad Dermatol 2008;60:501-3.
- Uenishi T, Teramura K, Kitamura M, Fujii N, Nakanishi G, Tanaka T, et al. Hyperkeratotic variant of porokeratosis Mibelli with dermal amyloid deposits. Journal of Dermatology 2010;37:475-9.