

# Nevoid acanthosis nigricans: Report of four cases localized to the umbilicus

Sonia E. Reyes-Meza, Elizabeth Guevara-Gutiérrez, Guadalupe Villanueva-Quintero, Socorro Hernández-Arana, Alberto Tlacuilo-Parra<sup>1</sup>

Clinical Dermatology Department, Dermatology Institute of Jalisco, "Dr. José Barba Rubio," Secretary of Health of Jalisco, Zapopan, Jalisco, 'Medical Research Division, UMAE Pediatric Hospital, CMNO, IMSS, Guadalajara, Mexico

### Abstract

Nevoid acanthosis nigricans is a rare, benign form of acanthosis nigricans. Of the 24 cases documented in the literature, only two are exclusively localized to the umbilicus. We present four cases of nevoid acanthosis nigricans localized to the umbilicus; in patients less than 25 years of age, with no known co-morbidities, three of whom were females. Two of the cases received, with good response, treatment based on topical calcipotriol, a medication not previously reported to be used for this indication. Contrary to other types of acanthosis nigricans, the nevoid acanthosis nigricans is not associated with any syndrome, endocrinopathy, obesity, medication, or neoplasia and it can be confused with other pathologies such as epidermal nevus or dermatosis neglecta.

Key words: Acanthosis nigricans, nevoid, umbilicus, vitamin D analogs

#### Introduction

Acanthosis nigricans is a mucocutaneous disorder of keratinization that presents as hyperpigmented plaques with a keratotic surface and velvety appearance. Generally, it is distributed symmetrically in the folds of the neck, axillae, and/or groins and is considered a common dermatological manifestation of systemic illnesses or a reaction to certain medications. On the other hand, nevoid acanthosis nigricans is a rare and benign form of acanthosis nigricans with only 24 cases documented in indexed literature. Of these, only 2 are localized exclusively to the umbilicus.

# **Case Reports**

Four patients attended the Dermatology Institute of Jalisco, "Dr. José Barba Rubio." Three of them were females, with a median age of 19 years. The condition was present a while before presentation, with a median evolution time of 2.5 years [Table 1]. All the patients presented with the characteristic features of well-defined hyperpigmented-brownish plaques with verrucous, scaly surface, localized to the umbilicus [Figures 1a, 1b, 1c, 1d]

(×40)]. In all cases, the lesions were vigorously rubbed with alcohol swab, to test if they could be removed by doing so, and none could be removed. Thereafter, skin biopsies were performed. The histopathology studies in all the four cases showed similar features characterized by the presence of hyperkeratosis, mild and irregular acanthosis and papillomatosis [Figures 2a, 2b, 2c, 2d]. None had any associated symptoms or had received previous treatments. There was no family history of similar dermatosis or other disturbances of keratinization. They were not overweight or obese, and did not have similar lesions elsewhere. A diagnosis of nevoid acanthosis nigricans was established through clinical and histopathological data. Two patients, whose fasting insulin and glucose levels were within normal limits, received treatment with calcipotriol cream (50 µg/g) two times per day for 3 weeks, with remission of the lesions and without relapse at 3 years of follow-up. The other two patients did not agree to having diagnostic tests performed and declined treatment when they were informed about the benign nature of their condition. Figures 3a and 3b illustrates the improvement observed in patient number 2.

**How to cite this article:** Reyes-Meza SE, Guevara-Gutiérrez E, Villanueva-Quintero G, Hernández-Arana S, Tlacuilo-Parra A. Nevoid acanthosis nigricans: Report of four cases localized to the umbilicus. Indian J Dermatol Venereol Leprol 2021;87:660-5.

Corresponding author: Dr. Elizabeth Guevara-Gutiérrez, Monte Olimpo 1413, Colonia Independencia, CP 44340, Guadalajara, Jalisco, México. albtlacuilo@yahoo.com

Received: January, 2019 Accepted: September, 2019 EPub Ahead of Print: February, 2021 Published: August, 2021

**DOI:** 10.4103/ijdvl.IJDVL\_1016\_18 **PMID:** 32719198

This is an open-access article distributed under the terms of the Creative Commons Attribution-Non Commercial-Share Alike 4.0 License, which allows others to remix, tweak, and build upon the work non-commercially, as long as the author is credited and the new creations are licensed under the identical terms.

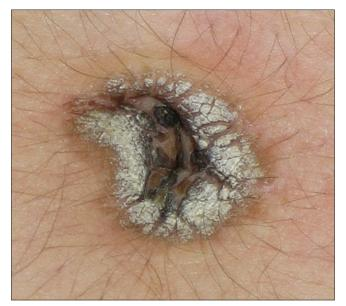

Figure 1a: Patient 1 showing a well defined hyperpigmented brownish plaque with verrucous, scaly surface

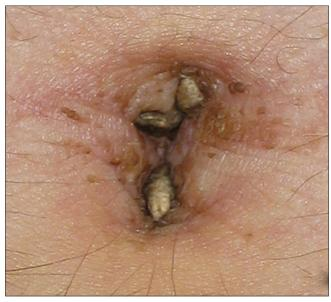

**Figure 1b:** Patient 2 showing a well defined brownish plaque with hyperkeratosis areas and exophytic appearance

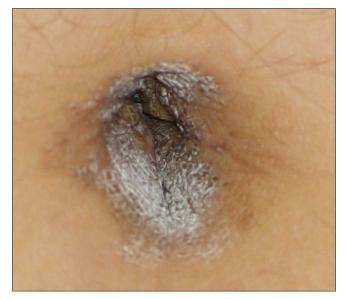

Figure 1c: Patient 3 showing a verrucous brownish plaque with scaly surface and precise borders

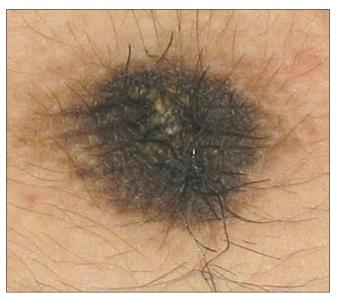

Figure 1d: Patient 4 showing a verrucous brownish plaque with velvety appearance and precise borders

# **Discussion**

Nevoid acanthosis nigricans is a rare and benign form of acanthosis nigricans that can present during infancy or puberty.<sup>3-21</sup> It was first described in 1976 by Curth.<sup>3</sup> Since that description, there have been 23 cases published.<sup>4-21</sup>

Nevoid acanthosis nigricans presents slightly more often in males, is localized to bodily areas that differ from the classic acanthosis nigricans, is generally unilateral, and is distributed in segmental form or follow Blaschko's lines. In published cases, the most frequent localization reported is in the trunk, in 79% cases, followed by extremities in 13%, and the head in 8% cases. 3-21 Only two (8%) of the reported cases are localized exclusively to the umbilicus<sup>6,8</sup> [Table 2].

From the morphological point of view, though it presents as a hyperpigmented and well-defined velvety-surfaced plaque, its distribution is nevoid.<sup>8</sup> The other names that it has been given are -rounded and velvety epidermal nevus,<sup>7,18,19</sup> linear acanthosis nigricans,<sup>16</sup> unilateral nevoid acanthosis nigricans,<sup>4,11,14,17,20,21</sup> or acanthosis nigricans similar to epidermal nevus.<sup>3,12</sup>

Its clinical course is unpredictable as it can have a short period of activity, to later maintain stability, or it can regress.<sup>3,5</sup> Contrary to classical acanthosis nigricans,<sup>1,2</sup> nevoid acanthosis nigricans is not associated with insulin resistance, diabetes mellitus type 2, obesity; internal malignant neoplasia, or endocrine diseases.<sup>4-10,13-21</sup> In 2006, Ersoy-Evans *et al.* published four cases of nevoid acanthosis nigricans where

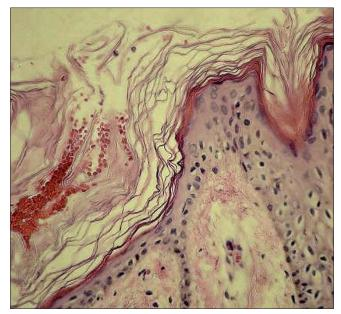

Figure 2a: Histopathology of patient 1 showing hyperkeratosis and papillomatosis (H and E, ×400)

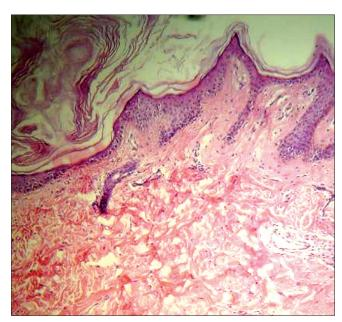

**Figure 2b:** Histopathology of patient 2 showing hyperkeratosis, mild and irregular acanthosis with papillomatosis (H and E, ×400)

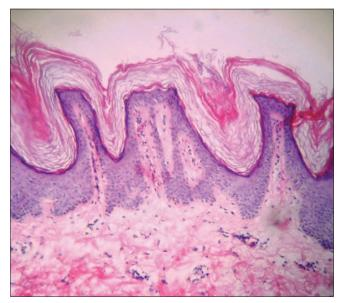

**Figure 2c:** Histopathology of patient 3 showing hyperkeratosis and papillomatosis alternating with moderate acanthosis, interpapillary valley filled with keratine (H and E, ×400)

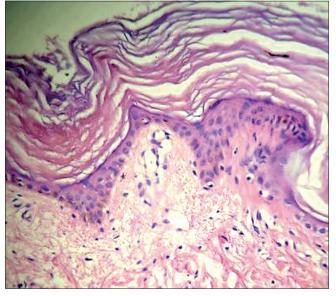

**Figure 2d:** Histopathology of patient 4 showing hyperkeratosis and mild papillomatosis of the epidermis with scarce lymphocytic infiltrate on the dermis (H and E, ×400)

Table 1: Epidemiological characteristics of the patients with nevoid acanthosis nigricans of the umbilicus

Patient	Sex	Age (years)	Evolution (years)	Treatment
1	Female	20	5	None
2	Female	22	1	Calcipotriol
3	Female	17	3	Calcipotriol
4	Male	18	2	None

one was associated with obesity and amenorrhea, but since the patient also had classical and bilateral acanthosis nigricans lesions; we consider that the said associations were not related to nevoid acanthosis nigricans but rather to the classical acanthosis nigricans. <sup>12</sup> Other associations include epidermal nevus, <sup>3</sup> neurofibromatosis, <sup>11</sup> and Hashimoto thyroiditis, <sup>12</sup> although a causal relationship has not been demonstrated between them, and the majority of the published casesdo not refer to any association with systemic illnesses. <sup>4-10,13-21</sup>

The histopathological features of nevoid acanthosis nigricans do not vary from the classical form; characterized by hyperkeratosis, papillomatosis, mild and irregular acanthosis in the epidermis, with mild perivascular mononuclear inflammatory infiltrate in the superior dermis.<sup>3-21</sup> In some

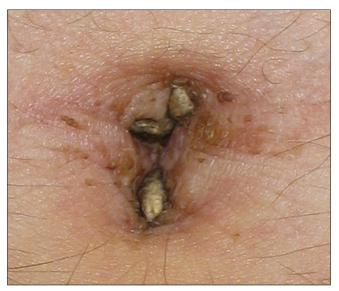

Figure 3a: Brownish hyperkeratotic and exophytic plaque localized to the umbilicus of patient 2 ( $\times 40$ )

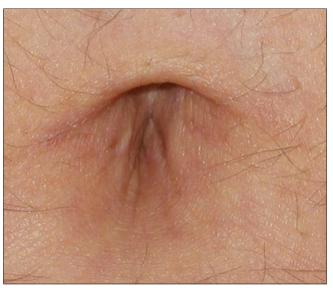

Figure 3b: Clinical image showing clearance of the lesion after three weeks of treatment with topical calcipotriol ( $\times40$ )

Case	Years	Sex age	<b>Evolution (years)</b>	Localization	Associations	Treatment	Result
1	1976³	Male 32	Puberty	Abdomen	Epidermal nevus Parotid cancer	Not specified	Not specified
2	$1991^{14}$	Male 17	4	Abdomen and umbilicus	None	Not specified	Not specified
3	20039	Female 18	4	Abdomen and umbilicus	None	Not specified	Not specified
4	$2005^{8}$	Female 18	2	Umbilicus	None	Tretinoin 0.1%	Excellent
5	20066	Female 16	4	Umbilicus	None	Minocycline and adapalene 0.1%	Improvement
6	200612	Female 18	12	Clavicular region	Hashimoto thyroiditis	Topical tretinoin 0.025%	No improvement
7	200612	Female 16	Childhood	Thigh	Amenorrhea, obesity, classical acanthosis nigricans	Not specified	Not specified
8	200612	Male 7	4	Back	None	Not specified	Not specified
9	200612	Male 28	2	Pectoral region	None	Not specified	Not specified
10	200810	Female 18	7	Nape, retroauricular region	None	Not specified	Not specified
11	200815	Male 8	6	Axillary region	None	Ammonium lactate 12%	Mild improvement
12	$2010^{11}$	Male 28	6	Sternal and pectoral region	Neurofibromatosis	Not specified	Not specified
13	20114	Female 19	3	Sternal and submammary region	None	Tretinoin 0.025%	Improvement
14	20127	Female 29	14	Shoulder and arm	None	Tretinoin, corticosteroids, hydroquinone	No improvement
15	$2012^{7}$	Male 18	1.5	Scapular region	None	Not specified	Not specified
16	$2012^{7}$	Male 6	2	Auricular tragus	None	Not specified	Not specified
17	201316	Female 40	25	Leg	None	Not specified	Not specified
18	$2014^{17}$	Male 25	8	Pectoral region	None	Retinoids	Not specified
19	201418	Male 40	25	Axillary and pectoral region	None	Keratolitic, retinoid, corticosteroid	No improvement
20	201419	Female 23	9	Axillary region	None	Laser CO <sub>2</sub>	Improvement
21	201413	Male 12	6	Scapular region	None	Tretinoin	No improvement
22	201520	Male 18	3	Axillary and pectoral region	None	Tretinoin 0.05%	Not specified
23	20155	Male 17	0.25	Abdomen	None	Tretinoin 0.05%	Improvement
24	$2016^{21}$	Female 9	4	Scapular region	None	Laser CO,	Very satisfactory

	Table 3:	Differential diagnose	s of nevoid acanth	osis nigricans and their primary char	acteristics
Diagnosis	Age	Localization	Morphology	Histopathology	Associations
Epidermal nevus <sup>22</sup>	Birth or infancy	Any site including oral mucosa and ocular conjunctiva	Linear plaque yellow-brown velvety or verrucous, well-defined	Hyperkeratosis, acanthosis, papillomatosis. Can observe nests of nevoid cells. Increase in keratohyalin granules in the corneal stratum. Hyperpigmentation of the basal membrane.	One-third have involvement of other organ systems
Confluent and reticulated papillomatosis <sup>23</sup>	8-32 years	Bilateral superior trunk (primarily the submammary and intermammary region)	Hyperpigmented reticulated plaques, brown-colored, velvety appearance	Hyperkeratosis in wavy, web form, papillomatosis, focal acanthosis, increased melanin in the basal layer	None
Dowling-Degos disease <sup>24</sup>	Adult onset (<24 years) but can occur in infancy	Areas of flexion: axillae, groin, submammary folds, and neck	Mottled and reticular pigmentation, lesions similar to comedones and pointed scars	Elongation of the interpapillary crests, thinning of the suprapapillary epithelium, hyperpigmentation of the basal layer in filiform pattern. In dermis, lymphohistocytic perivascular infiltrate.	Hydradenitis suppurativa; multiple keratoacanthomas, epidermal, cysts and seborrheic keratosis; and perianal squamous cell carcinoma
Seborrheic keratosis <sup>25</sup>	Adults (>50 years)	Usually in areas exposed to sunlight (63.1%)	Brownish plaques slightly elevated, well-demarcated with follicular plugs	Hyperkeratosis, acanthosis, papillomatosis, corneo pseudocysts	Premalignant and malignant lesions (24.2%), primarily of seborrheic keratosis in light-exposed areas
Dermatosis neglecta <sup>26</sup>	Any age (patients with some disability or chronic illness)	Any area, above all where there was hyperesthesia, previous trauma, pain, or immobility	Unique plaque, hyperpigmented, verrucous that disappears after cleaning or scrubbing the skin	Does not require histopathological study, but when performed can present yeast periodic acid-Schiff positives	None
Nevoid acanthosis nigricans <sup>3-21</sup>	Infancy or puberty	Any localization, primarily trunk (79%)	Plaque nevoid in appearance, hyperpigmented, velvety surface	Hyperkeratosis, papillomatosis, mild acanthosis. In dermis, mild perivascular mononuclear inflammatory infiltrate.	None in the majority of cases (87.5%)

cases, hyperpigmentation of the basal layer has been reported. 10,13-15,17-19

The differential diagnoses that have been mentioned in published cases include the epidermal nevus, 5.6,11,12,16-20 confluent and reticulated papillomatosis, 6,12,17 Dowling—Degos disease, 6 and seborrheic keratosis. 17,18 To this list, we would add dermatosis neglecta and psoriasis [Table 3]. 22-26

Clinically, psoriasis could be ruled out on the basis of the following features: 1) patients do not present with lesions in other areas and 2) the lesions are not erythematous plaques with desquamation on the surface. It is well-known that the umbilicus is a habitual localization for psoriasis, but, being a cutaneous fold, the lesions tend to be more erythematous and less desquamative, or in fact do not present scales.<sup>27</sup> In a Medline search using the key words "psoriasis," "localised," "nevoid," and "special localisation," we did not find descriptions of psoriasis with exclusive localization to the umbilicus.

Histological features, especially the lack of granular layer and regular papillomatosis could point toward psoriasis. However, these findings are non-specific and can also be present in nevoid acanthosis nigricans and other pathologies such as confluent and reticulated papillomatosis of Gougerot and Carteaud.<sup>23</sup> Moreover, our cases lack findings that are observed in 90% of patients with psoriasis (parakeratosis, dermal perivascular lymphocytic inflammatory infiltrate) or

in more than 50% of them (Kogoj's spongiform pustules and Munro micro abscesses).<sup>28</sup>

Due to the rarity of nevoid acanthosis nigricans, there is no existing consensus for treatment and the results have been variable [Table 2]. We decided to initiate treatment with vitamin D analogs, specifically topical calcipotriol (22-ene-26,27-dehydro1α,25(OH) 2D3), for two reasons: a) for its mechanism of action on keratinocytes: in vitro studies have demonstrated that once vitamin D analogs bind to the intracellular receptor of vitamin D, they act as transcription factors modulating the expression of various genes involved in epidermal proliferation, inflammation, and keratinization.<sup>29</sup> In other words, calcipotriol promotes the differentiation of keratinocytes through molecules such as involucrin and transglutaminase-1 and inhibits epidermal proliferation,<sup>30</sup> b) For the favorable response observed in patients with nevoid hyperkeratosis of the nipple and areola when treated with calcipotriol31 or with another vitamin D analog, the calcitriol.<sup>32</sup> These are the characteristics of the medication explaining the favorable response to treatment in two of the cases mentioned in the present case report, although this response needs to be confirmed in a greater number of cases.

We report these four patients with nevoid acanthosis nigricans localized to the umbilicus with the aim of familiarizing dermatologists with the clinical characteristics of nevoid acanthosis nigricans, help differentiate it from classical acanthosis nigricans and from other clinical and histopathological differential diagnoses and to consider it among the dermatoses localized to the umbilicus.

## **Declaration of patient consent**

The authors certify that they have obtained all appropriate patient consent forms. In the form, the patients have given their consent for their images and other clinical information to be reported in the journal. The patient understands that name and initials will not be published and due efforts will be made to conceal identity, but anonymity cannot be guaranteed.

# Financial support and sponsorship

Nil.

#### Conflicts of interest

There are no conflicts of interest.

#### References

- Patel NU, Roach C, Alinia H, Huang WW, Feldman SR. Current treatment options for acanthosis nigricans. Clin Cosmet Investig Dermatol 2018;11:407-13.
- Kutlubay Z, Engin B, Bairamov O, Tüzün Y. Acanthosis nigricans: A fold (intertriginous) dermatosis. Clin Dermatol 2015;33:466-70.
- Curth HO. Unilateral epidermal naevus resembling acanthosis nigricans. Br J Dermatol 1976;95:433-6.
- Jeong JS, Lee JY, Yoon TY. Unilateral nevoid acanthosis nigricans with a submammary location. Ann Dermatol 2011;23:95-7.
- Gupta M, Mahajan VK, Singh S. Nevoid acanthosis nigricans: A rare case with late onset. Our Dermatol Online 2015:6:337-8.
- Kim SK, Kim YC. Nevoid acanthosis nigricans localized to the umbilicus. J Dermatol 2006;33:433-4.
- Petit A, Lemarchand-Venencie F, Pinquier L, Lebbe C, Bourrat E. Nevoid acanthosis nigricans or RAVEN (rounded and velvety epidermal nevus): Three cases. Ann Dermatol Venereol 2012;139:183-8.
- Lee JH, Kim MY, Kim HO, Park YM. Nevoid acanthosis nigricans localized to the umbilicus: Successful treatment with topical tretinoin. Ann Dermatol 2005;17:24-6.
- Kim MY, Lee JS, Kim HO, Park YM. A case of nevoid acanthosis nigricans. Acta Derm Venereol 2004;84:234-5.
- Das JK, Sengupta S, Gangopadhyay A. Nevoid acanthosis nigricans. Indian J Dermatol Venereol Leprol 2008;74:279-80.
- Krishnaram AS. Unilateral nevoid acanthosis nigricans and neurofibromatosis 1: An unusual association. Indian J Dermatol Venereol Leprol 2010;76:715-7.
- 12. Ersoy-Evans S, Sahin S, Mancini AJ, Paller AS, Guitart J. The acanthosis nigricans form of epidermal nevus. J Am Acad Dermatol

- 2006;55:696-8.
- Turan E, Yeşilova Y, Koçarslan S. Nevoid akantozis nigrikans. Turk J Dermatol 2014;3:176-7.
- Krishnaram AS. Unilateral nevoid acanthosis nigricans. Int J Dermatol 1991;30:452-3.
- Colegio OR, McNiff JM, Antaya RJ. Nevoid acanthosis nigricans with subtle melanocyte hyperplasia. J Am Acad Dermatol 2008;58:S102-3.
- Nath AK, Udayashankar C. Linear acanthosis nigricans. Egypt Dermatol Online J 2013;9:8.
- Das A, Bhattacharya S, Kumar P, Gayen T, Roy K, Das NK, et al. Unilateral nevoid acanthosis nigricans: Uncommon variant of a common disease. Indian Dermatol Online J 2014;5:S40-3.
- Cabrera H, Hermida MD. RAVEN: forma particular de nevo epidérmico. Primer caso argentino. Dermatol Argent 2014;20:268-70.
- Mestre T, Carvalho R, Amaro C. Rounded and velvety epidermal naevus, report of a verrucous form in axillary location. BMJ Case Rep 2014;2014. pii: bcr2014204611.
- Bansal M, Yadav J, Bansal A. Unilateral nevoid acanthosis nigricans. BMJ Case Rep 2015;2015. pii: bcr2015210614.
- Campos MA, Varela P, Baptista A, Ferreira EO. Unilateral nevoid acanthosis nigricans treated with CO2 laser. BMJ Case Rep 2016;2016. pii: bcr2016216073.
- 22. Arora B, Singh Khinda VI, Bajaj N, Singh Brar G. Congenital epidermal nevus. Int J Clin Pediatr Dent 2014;7:43-6.
- Lim JH, Tey HL, Chong WS. Confluent and reticulated papillomatosis: Diagnostic and treatment challenges. Clin Cosmet Investig Dermatol 2016;9:217-23.
- Georgescu EF, Stănescu L, Popescu CF, Comănescu M, Georgescu I. Dowling-degos disease. Rom J Morphol Embryol 2010;51:181-5.
- Roh NK, Hahn HJ, Lee YW, Choe YB, Ahn KJ. Clinical and histopathological investigation of seborrheic keratosis. Ann Dermatol 2016;28:152-8.
- Choudhary SV, Bisati S, Koley S. Dermatitis neglecta. Indian J Dermatol Venereol Leprol 2011;77:62-3.
- Wang G, Li C, Gao T, Liu Y. Clinical analysis of 48 cases of inverse psoriasis: A hospital-based study. Eur J Dermatol 2005;15:176-8.
- Kim BY, Choi JW, Kim BR, Youn SW. Histopathological findings are associated with the clinical types of psoriasis but not with the corresponding lesional psoriasis severity index. Ann Dermatol 2015;27:26-31.
- Leyssens C, Verlinden L, Verstuyf A. The future of Vitamin D analogs. Front Physiol 2014;5:122.
- Binderup L, Bramm E. Effects of a novel vitamin D analogue MC903 on cell proliferation and differentiation in vitro and on calcium metabolism in vivo. Biochem Pharmacol 1988;37:889-95.
- Bayramgürler D, Bilen N, Apaydin R, Erçin C. Nevoid hyperkeratosis
  of the nipple and areola: Treatment of two patients with topical
  calcipotriol. J Am Acad Dermatol 2002;46:131-3.
- Guevara-Gutiérrez E, Tarango-Martínez VM, Sandoval-Tress C, Hernández-Torres M. Unilateral nevoid hyperkeratosis of the nipple and areola treated with topical calcitriol. Actas Dermosifiliogr 2008;99:500-1.