# A painless punctured papule

#### Shyam Verma

Consultant Dermatologist, Vadodara, Gujrat, India

Address for correspondence: Dr. Shyam Verma, 18, Amee Society, Vadodara, India. E-mail: vermaderma@rediffmail.com

A 73-year-old building contractor presented to this clinic with a bleeding lesion on the face. The lesion was present since 8 months and there were 3 episodes of scanty bleeding in the past. On examination there was a skin-colored firm, non-tender, freely movable, and welldefined papule inferior to the lateral canthus of the left eye [Figure 1]. It had visibly undergone a puncture and looked as if it had been physically scooped out. Pressure did not express any fluid or solid material from it. There was no similar lesion elsewhere on the body. No regional nodes were palpable.

Findings from an excisional biopsy are show in Figures 2 and 3.

### WHAT IS YOUR DIAGNOSIS?

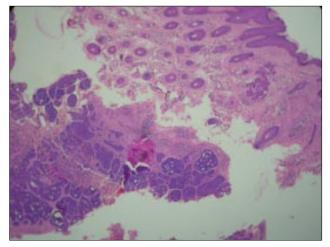

Figure 2: Epithelial neoplasm is centered in the dermis. Neoplasm has a nodular configuration (H and E, x40)

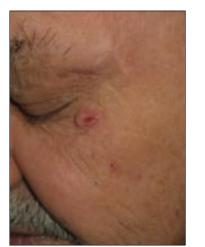

Figure 1: Bleeding painless papule on the face

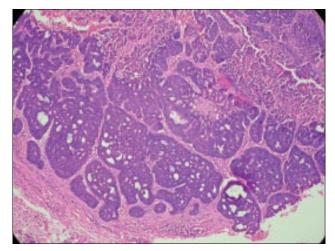

Figure 3: Neoplasm consisting of predominantly basaloid cells. There are cystic spaces lined by eosinophilic cuticle (H and E, x100)

How to cite this article: Verma S, Alpsoy E. A painless punctured papule. Indian J Dermatol Venereol Leprol 2008;74:541-2. Received: September, 2007. Accepted: February, 2008. Source of Support: Nil. Conflict of Interest: None Declared.

#### Answer

Diagnosis: Eccrine spiradenoma

The excisional biopsy showed an epithelial neoplasm in mid-dermis that was extremely well circumscribed. The neoplastic cells were basaloid and were arranged in closely crowded reticulated pattern that formed variously sized nodules. Within these nodules, several scattered ductal structures lined by eosinophilic cuticle were seen. Several darker lymphocyte-like cells dotted the neoplastic nodules. Surrounding collagen was slightly denser.

## DISCUSSION

Eccrine spiradenoma, also known as spiradenoma, is an uncommon well-differentiated benign tumor originating from the sweat gland.<sup>[1,2]</sup> It is best described as a firm dermal skin colored or bluish nodule and is usually solitary; however, occasionally multiple lesions may be present, and some occurring in linear or segmental pattern have been documented.<sup>[3,4]</sup> It is usually found on the ventral aspect of trunk and proximal limbs.

Histopathologically, eccrine spiradenoma consists of one or more large, sharply defined basophilic nodules in the dermis, also described as 'cannon balls' or 'big blue balls' in the dermis.<sup>[5]</sup> They are not attached to the overlying epidermis and sometimes extend into the subcutis. They consist of groups of cells in cords or islands or sheets.

Two types of cells are found in these nodules. There are small, dark, basaloid cells with hyperchromatic nuclei; and cells with large, pale vesicular and ovoid nuclei. Pale cells tend to be at the center of the lesions.<sup>[5]</sup>

Familial cases have been described.<sup>[6]</sup> When painful, it

can lead to a misdiagnosis of leiomyoma, glomus tumor, neuroma, or angiolipoma. Malignant transformation is uncommon but is documented especially in longstanding cases.<sup>[7,8]</sup> When it occurs, the rate of metastasis can be as high as 50% and can lead to death. Treatment is an adequate surgical excision as it may recur if not removed completely.

This case was unusual in its clinical morphology and it bled repeatedly.

## REFERENCES

- McKie RM, Calonje E. Tumors of the skin appendages. In: Burns, T, Breathnach S, Cox N, Griffiths C, editors. Rook's textbook of dermatology. 7<sup>th</sup> ed. Vol 2. Oxford: Blackwell Science; 2004. p. 37.24.
- James W, Berger T, Elston D, editors, Andrews' diseases of the skin clinical dermatology. 10<sup>th</sup> ed. Philadelphia: WB Saunders; 2006. p. 666.
- 3. Altinyazar HC, Kargi E, Ozen O, Koca R, Babucçu O. Multiple eccrine spiradenoma in zosteriform distribution. Plast Reconstr Surg 2003;112:927-8.
- 4. Gupta S, Jain VK, Singh U, Gupta S. Multiple eccrine spiradenomas in zosteriform distribution in a child. Pediatr Dermatol 2000;17:384-6.
- 5. Brenn T, McKee P. In Tumors of the Sweat Gland. In: Mckee P, Calonje E, Granter S, editors. Pathology of the skin. Vol 2. Elsevier; p. 1642.
- Ter Poorten MC, Barrett K, Cook J. Familial eccrine spiradenoma: A case report and review of literature. Dermatol Surg 2003;29:411-4.
- 7. Ishikawa M, Nakanishi Y, Yamazaki N, Yamamoto A. Malignant eccrine spiradenoma: A case report and review of the literature. Dermatol Surg 2001;27:67-70.
- 8. Fernández-Aceñero MJ, Manzarbeitia F, Mestre de Juan MJ, Requena L. Malignant spiradenoma: Report of two cases and literature review. J Am Acad Dermatol 2001;44:395-8.