Judicial precedents on medicolegal disputes arising from psoriasis treatment in South Korea

Sir

Psoriasis is a chronic and inflammatory disease with characteristic skin lesions. Various treatment modalities including systemic drugs are available for the different stages of psoriasis and are widely prescribed for moderate to severe psoriasis. Systemic medications for psoriasis have organ toxicities that could potentially lead to legal disputes. Psoriasis was reported to be as one of the most common patient conditions related to dermatology malpractice experience.

However, to date, articles about medical disputes related to psoriasis are lacking. The aim of this study was to determine and analyze medical litigation related to psoriasis.

We searched for psoriasis-related legal decisions by the Supreme Court of Korea using its written judgment management system. This system included sentences on civil proceedings in Korea. The search terms were "medical malpractice" and "psoriasis" from 1997 to 2017. After searching the related lawsuit precedents, the researchers reviewed the official copies of the written judgment to extract psoriasis-related litigated cases. Based on the description of the lawsuit judgment, information on age and sex of the patient, the disputed drugs, and complications were collected. Written data concerning trial outcome, claimed amount, and awarded amount were also collected.

Twenty-three official copies of written judgments were obtained and reviewed [Figure 1]. We excluded 18 cases for the following reasons: overlapping judgments (n = 3) and rulings in which psoriasis was not a main issue of litigation (n = 15). Five cases were selected as psoriasis-related cases, but one case was excluded due to insufficient clinical information. Finally, four psoriasis-related malpractice cases were analyzed. In the four litigated cases, various medications and complications were involved in the medical disputes. Only one case related to pregnancy was sentenced in favor of the plaintiff, and the other three cases were dismissed. The details of the four cases are summarized in Table 1.

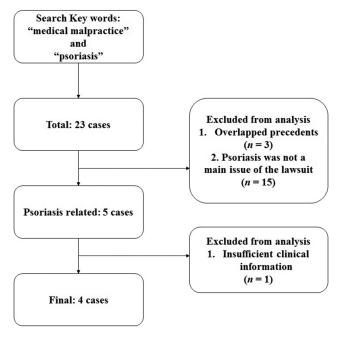

Figure 1: Flow diagram for identification of psoriasis-related judicial cases

Case	Year (clinic visit/start of lawsuit/final sentence)	Sex/age	Claimed treatment modality	Disputed issues	Claimed amount (KRW)	Trial outcome	Awarded amount (KRW)
1	1995/2000/2003 (Supreme Court)	NI/NI	Systemic steroid (betamethasone 4 mg/day, for 1 or 2 weeks, 21 prescriptions during 15 months, from September 1995 to December 1996)	Steroid-induced avascular necrosis of the femoral head (diagnosed in January 1998)	193,854,999 (172,776 USD)	Dismissal*	-
2	2005/2005/2005	Female/35 years	Acitretin, twice (February 11, 2005)	Acitretin exposure during pregnancy (confirmed the pregnancy February 24, 2005), resulted in medical abortion	62,000,000 (55,258 USD)	Partially awarded to plaintiff [†]	10,000,000 (8,909 USD)
3	2013/2013/2014	NI/NI	Terbinafine for 7 days/ itraconazole for 7 days (April 2013)	Admission due to drug eruption (from April 22 to 27, 2013)	900,000 (802 USD)	Dismissal‡	-
4	2012/2014/2016	NI/NI	Methotrexate (17.5 mg/week for 6 weeks, from July to August, 2012)	Methotrexate-induced pneumonia (the patient was admitted to a hospital in India on August 15, 2012 due to cough, fever and dyspnea. Community-acquired pneumonia was diagnosed, then the patient was discharged on September 5, 2012)	100,000,000 (89,087 USD)	Dismissal [§]	-

^{*}The Supreme Court dismissed the filed lawsuit, as there was no obvious relationship between intermittent systemic steroid and avascular necrosis of the femoral head, †The court accepted the relationship between the lack of informed consent and the abortion and awarded the plaintiff. Consolation money alone was awarded because the plaintiff herself did not know that she was pregnant (3 weeks' gestation) at the time of the prescription and the abortion was done hastily before confirming any malformation, †The court dismissed the case on the basis of the following: first, psoriasis needs to be differentiated from other skin diseases including cutaneous fungal infection and the physician had recommended that the plaintiff should undergo skin biopsy; second, itraconazole, and terbinafine rarely induce drug eruption and the drug eruption itself was not fault of the physician, §The court dismissed the case, as the methotrexate dose was adequate (17.5 mg/week) and pneumonia within a month after methotrexate administration was very short to be considered as methotrexate-induced pneumonia. KRW: Korean won (approximately 1 USD=1122 KRW based on the exchange rate on January 2, 2019), NI: Not identified

In this study, the authors analyzed lawsuit judgments associated with psoriasis over the past 20 years in Korea. Psoriasis is a common inflammatory skin disease and needs to be differentiated from other inflammatory skin diseases. Its chronic course could lead to worry about adverse reactions due to long-term treatment including topical, systemic, and phototherapy. The most commonly prescribed systemic medications are cyclosporine, methotrexate, and acitretin. All medications have known organ toxicities; thus, routine monitoring should be performed.¹ Phototherapy is regarded as a relatively safe modality, but burning is not an uncommon toxicity and may lead to legal claim. In addition, the possibility of pregnancy should be monitored during the treatment especially when prescribing methotrexate and acitretin. In this study, common side effects such as hepatotoxicity by methotrexate or renal insufficiency by cyclosporine were not reported.

Adverse outcomes written in litigation cases were rare but important for psoriasis. The first case involved avascular necrosis of the femoral head after the use of a systemic steroid. Avascular necrosis is a debilitating musculoskeletal disease, which is increased in psoriasis.³ Although systemic steroids seem to play an important role in avascular necrosis in psoriasis, underlying inflammation associated with psoriasis is also assumed to increase the risk. The second case was reported on a pregnant woman taking acitretin. Some systemic medications for psoriasis such as methotrexate and acitretin are well-known teratogens and are labeled as Food and Drug Administration pregnancy category X.1 Thus, guidelines advise baseline and monthly pregnancy testing when prescribing teratogenic medications to a woman of childbearing age. The third case involved the misdiagnosis of psoriasis as tinea corporis. Superficial fungal infection should be differentiated from psoriasis, especially in cases of tinea incognito.4 The fourth case involved community-acquired pneumonia after starting methotrexate. Pneumonia by opportunistic infection is a life-threatening condition during methotrexate treatment.⁵ In this study, case 4 was community-acquired pneumonia, although pneumonia caused by rare opportunistic infection should also be noted and monitored during methotrexate treatment.

This study has some limitations. First, we could not confirm details of the medical records such as the subtype of psoriasis due to the limited clinical information in judicial sentences. Furthermore, cases with mild adverse reactions are usually settled out of court. Four cases are not sufficient to represent judicial precedents related to psoriasis. However, legal cases involving psoriasis were rarely reported in previous studies.² This study is meaningful in that it is the first article to systematically analyze medical disputes related to psoriasis.

In conclusion, we report on four judicial precedent cases of psoriasis in the Republic of Korea in the past 20 years. A number of psoriasis therapies and associated side effects can lead to litigation. Physicians should check the medical condition of the patients and the adverse effects of psoriasis medication before

and during the clinical course to prevent legal disputes and always obtain proper and sufficient informed consent from the patient.

Financial support and sponsorship Nil.

Conflicts of interest

There are no conflicts of interest.

Soo Ick Cho, Suhwan Shin^{1,2}, Hanjae Lee, Seong Jin Jo

Department of Dermatology, Seoul National University College of Medicine, 'Doctoral Program in Medical Law and Ethics, Yonsei University, 'Blue Urology Clinic, Seoul, Korea

Correspondence: Dr. Seong Jin Jo,
Department of Dermatology, Seoul National University College of
Medicine, 101 Daehak-Ro, Jongno-Gu, 03080, Seoul, Korea.
E-mail: sj.jo@snu.ac.kr

References

- Menter A, Korman NJ, Elmets CA, Feldman SR, Gelfand JM, Gordon KB, et al. Guidelines of care for the management of psoriasis and psoriatic arthritis: Section 4. Guidelines of care for the management and treatment of psoriasis with traditional systemic agents. J Am Acad Dermatol 2009;61:451-85.
- Read S, Hill HF 3rd. Dermatology's malpractice experience: Clinical settings for risk management. J Am Acad Dermatol 2005;53:134-7.
- Chiu HY, Wang IT, Huang WF, Tsai YW, Shiu MN, Tsai TF. Increased risk of avascular necrosis in patients with psoriatic disease: A nationwide population-based matched cohort study. J Am Acad Dermatol 2017;76:903-100.
- Arenas R, Moreno-Coutiño G, Vera L, Welsh O. Tinea incognito. Clin Dermatol 2010;28:137-9.
- Mori S, Cho I, Ichiyasu H, Sugimoto M. Asymptomatic carriage of Pneumocystis jiroveci in elderly patients with rheumatoid arthritis in Japan: A possible association between colonization and development of Pneumocystis jiroveci pneumonia during low-dose MTX therapy. Mod Rheumatol 2008;18:240-6.

This is an open access journal, and articles are distributed under the terms of the Creative Commons Attribution-NonCommercial-ShareAlike 4.0 License, which allows others to remix, tweak, and build upon the work non-commercially, as long as appropriate credit is given and the new creations are licensed under the identical terms.

Access this article online				
Quick Response Code:	Website:			
GD 69679-V GD	www.ijdvl.com			
	DOI: 10.4103/ijdvl.IJDVL_110_19			

How to cite this article: Cho SI, Shin S, Lee H, Jo SJ. Judicial precedents on medicolegal disputes arising from psoriasis treatment in South Korea. Indian J Dermatol Venereol Leprol 2019;85:536-8.

Received: April, 2019. Accepted: April, 2019.

© 2019 Indian Journal of Dermatology, Venereology and Leprology | Published by Wolters Kluwer - Medknow