diagnosis.⁵Although these findings are not seen frequently, but when present, they are highly suggestive of melanoma.⁷Milkyred areas correlate with a positive predictive value of 77.8%.⁷ However, they can also be seen in basal cell carcinoma, Spitz nevus, pyogenic granuloma and even in inflammatory lesions. Cutaneous melanoma metastasis and non-melanoma skin cancer should be considered in the differential diagnosis of polymorphous and corkscrew vessels.⁷ In our opinion and experience, dermoscopic features described in amelanotic melanoma at other locations are noted to be present in amelanotic subungual melanoma also. However, more reports are necessary to substantiate this finding. Dermoscopic examination is of utmost importance in diagnosing early stages of subungual melanoma.

Onychomycosis, trauma, subungual hematoma, onychodystrophy and pyogenic granuloma are other differentials that can cause delay in the diagnosis and worsening of the prognosis. In the present case, the patient consulted for a contact dermatitis which masked the subjacent subungual melanoma hidden by the use of artificial nails. In recent years, there has been an increase in the use of artificial nails resulting in a higher incidence of contact dermatitis.⁸

In conclusion, subungual melanoma is a diagnostic challenge with crucial prognostic implications. A considerable proportion of cases are amelanotic which makes the diagnosis even more difficult. Dermoscopic examination, showing polymorphic and irregular vessels, may be extremely helpful. Contact dermatitis mask its presentation, particularly in users of artificial nails and it is of vital importance to make the general population aware that any destruction of the nail plate should be evaluated by a dermatologist before covering it with an artificial nail.

Declaration of patient consent

The patient's consent is not required as the patient's identity is not disclosed or compromised.

Financial support and sponsorship

Conflicts of interest

There are no conflicts of interest.

Ignasi Marti-Marti, Ramon Pigem, Maria Margarita Narvaez, Llúcia Alós¹, Susana Puig

Departments of Dermatology, 'Pathology, Melanoma Unit, Hospital Clínic, Universitat de Barcelona, Barcelona, Spain

Corresponding author:

Prof. Susana Puig,

Department of Dermatology, Hospital Clínic de Barcelona, Carrer de Villarroel, Barcelona, Spain.

spuig@clinic.cat/susipuig@gmail.com

References

- Gershenwald JE, Scolyer RA, Hess KR, Thompson JF, Long GV, Ross MI. Melanoma of the skin. In: Amin MB, Edge S, Greene F, Byrd DR, Brookland RK, Washington MK, editors. AJCC Cancer Staging Manual. 8th ed. Switzerland: Springer; 2017. p. 563-85.
- Singal A, Pandhi D, Gogoi P, Grover C. Subungual melanoma is not so rare: Report of four cases from India. Indian Dermatol Online J 2017;8:471-4.
- Dunphy L, Morhij R, Verma Y, Pay A. Missed opportunity to diagnose subungual melanoma: Potential pitfalls! BMJ Case Rep. 2017:1-6.
- Chiacchio ND, Hirata SH, Enokihara MY, Michalany NS, Fabbrocini G, Tosti A. Dermatologists' accuracy in early diagnosis of melanoma of the nail matrix. Arch Dermatol 2010;146:382-7.
- Menzies SW, Kreusch J, Byth K, Pizzichetta MA, Marghoob A, Braun R, et al. Dermoscopic evaluation of amelanotic and hypomelanotic melanoma. Arch Dermatol 2008;144:1120-7.
- Lencastre A, Lamas A, Sá D, Tosti A. Onychoscopy. Clin Dermatol 2013;31:587-93.
- Argenziano G, Zalaudek I, Corona R, Sera F, Cicale L, Petrillo G, et al. Vascular structures in skin tumors: A dermoscopy study. Arch Dermatol 2004;140:1485-9.
- Ramos L, Cabral R, Gonçalo M. Allergic contact dermatitis caused by acrylates and methacrylates-a 7-year study. Contact Dermatitis 2014:71:102-7

Dermoscopic features of clofazimine-induced pigmentation in a borderline tuberculoid leprosy plaque

Sir,

A 30-year-old male diagnosed with borderline tuberculoid Hansen disease presented with a new-onset redness over the preexisting lesion since one month. It was not associated with pain or any other systemic complaints. He was on multibacillary multidrug therapy, consisting of rifampicin, dapsone and clofazimine, for the past three months. Cutaneous examination showed a solitary, well-defined, dusky erythematous non-tender

How to cite this article: Behera B, Palit A, Sethy M, Nayak AK, Dash S, Ayyanar P. Dermoscopic features of clofazimine-induced pigmentation in a borderline tuberculoid leprosy plaque. Indian J Dermatol Venereol Leprol 2022;88:85-7.

Received: December, 2020 Accepted: June, 2021 EPub Ahead of Print: August, 2021 Published: December 2021

DOI: 10.25259/IJDVL_1421_20 **PMID**: 34491673

This is an open-access article distributed under the terms of the Creative Commons Attribution-Non Commercial-Share Alike 4.0 License, which allows others to remix, tweak, and build upon the work non-commercially, as long as the author is credited and the new creations are licensed under the identical terms.

plaque on the right side of the forehead extending up to the upper eyelid [Figure 1]. Other mucocutaneous, neuromuscular, general and systemic examinations were within normal limits. Dermoscopy under polarized mode (Dermlite, DL4, ×10) demonstrated a blanchable erythema and blue-gray peppering in a reticular or hexagonal pattern [Figure 2]. The surrounding skin did not have any pigmented structures. The diagnoses of clofazimine-induced pigmentation and type I lepra reaction were considered. Histology demonstrated a normal looking epidermis with fine and coarse brown granular pigment within macrophages, including occasional foamy ones. In addition, freely lying pigment was also noticed in the dermis, along with loose epithelioid granulomas and lymphohistiocytic infiltration [Figures 3a and b]. Fite stain was negative for acid-fast bacilli. Special stains for melanin and iron did not stain the dermal deposits. The diagnosis of clofazimine-induced pigmentation was made. The patient was counseled about the benign nature of the condition.

Clofazimine, a weakly basic lipophilic phenazine antibiotic, is a common cause of drug-induced pigmentation, especially in leprosy patients. It produces a pink to red discoloration of skin during the initial period, followed by a typical dark brown pigmentation after a few months. The pigmentation persists throughout the period of drug intake and fades gradually after the discontinuation of clofazimine. The exact nature of the material responsible for the discoloration is still a topic of debate. The initial reddish to reddish-blue color is thought to be due to the clofazimine (a reddish-blue aniline dye) accumulation. The dark brown color is due to druginduced ceroid lipofuscinosis. It stains negative for melanin and iron. Although clofazimine can produce a generalized pigmentation, it usually involves leprosy-affected skin.

selective discoloration of the borderline tuberculoid leprosy plaque and sparing of other body parts is due to the selective uptake of clofazimine in the borderline tuberculoid plaque.³

The initial red color imparted by clofazimine can have cosmetic implications, especially in light-skinned individuals, and can mimic type I lepra reaction, as in the index case. Clinically, the absence of pain and tenderness over the plaque and neuritis can help rule out type I lepra reaction. However, the subjective nature of pain and self-administration of overthe-counter analgesics or oral corticosteroids can suppress the signs and symptoms, making the diagnosis difficult.

In our case, the demonstration of blanchable erythema and blue-gray peppering in a reticular or hexagonal pattern provided a valuable clue to the diagnosis of clofazimine-induced pigmentation. Dermoscopically, clofazimine-induced pigmentation shows a black background, honeycomb pattern and yellow to white globules.⁴ The dermoscopic features described for the type I reaction are yellowish-orange area, erythematous background and out-of-focus short linear vessels.⁵ Other dermoscopic differentials are fixed drug eruption (grouped brown, gray to steel blue dots) and lichen planus pigmentosus (diffuse brown color, pseudopigment network, slate gray to blue dots and globules, hem-like pigment pattern and periadnexal brown to blue-gray pigment).^{6,7}

On histopathology, a type 1 reaction will show loose epithelioid granulomas, dermal edema, dilated vessels and increased lymphocyte infiltration with or without necrosis within the granuloma. Clofazimine-induced pigmentation shows increased epidermal melanin along with a selective accumulation of lipophilic clofazimine within the histiocytes along with ceroid lipofuscin.^{2,8}

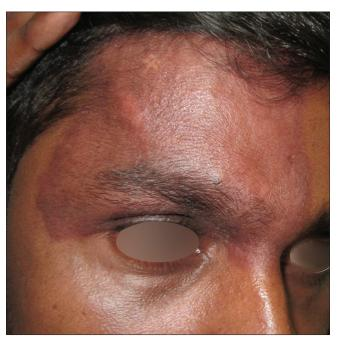

Figure 1: Solitary, well-defined dusky erythematous plaque on the right side of the forehead

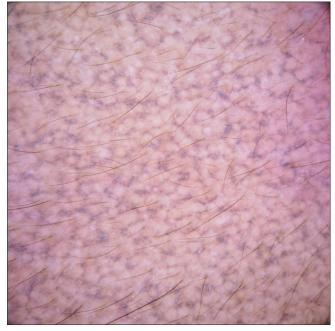

Figure 2: Dermoscopy (Dermlite, DL4, ×10, polarized mode) demonstrates blue-gray peppering in a reticular or hexagonal pattern

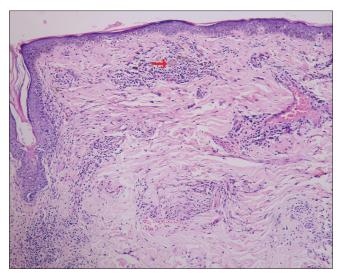

Figure 3a: Histology shows the presence of brown granular pigment within macrophages, including foamy one (arrow). (H and E, ×100)

In conclusion, we report the dermoscopic features of clofazimine-induced pigmentation of a leprosy plaque. In the future, a comparative dermoscopic study may be able to differentiate between clofazimine-induced pigmentation and its clinical mimics.

Declaration of patient consent

The authors certify that they have obtained all appropriate patient consent.

Financial support and sponsorship Nil.

Conflicts of interest

There are no conflicts of interest.

Biswanath Behera, Aparna Palit¹, Madhusmita Sethy², Ashish Kumar Nayak, Siddhartha Dash, Pavithra Ayyanar¹

Department of Dermatology and Venereology, All India Institute of Medical Sciences, Bhubaneswar, Odisha, India, ¹Department of Dermatology, AIIMS, Kalyani, Basantapur, West Bengal, ²Department of Pathology, All India Institute of Medical Sciences, Bhubaneswar, Odisha India

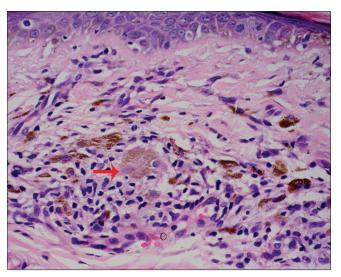

Figure 3b: Histology shows perivascular lymphohistiocytic infiltration and fine and coarse brown granular pigment within macrophages. Note the freelying dermal pigment and fine granular pigment within the foamy macrophage (arrow) (H & E, ×400)

Corresponding author:

Prof. (Dr.) Aparna Palit, Department of Dermatology, AIIMS, Kalyani, West Bengal, India. apalit2011@gmail.com

References

- Job CK, Yoder L, Jacobson RR, Hastings RC. Skin pigmentation from clofazimine therapy in leprosy patients: A reappraisal. J Am Acad Dermatol 1990;23:236-41.
- Bishnoi A, Chatterjee D, Narang T, Dogra S. Image gallery: Clofazimine-induced hyperpigmentation of leprosy plaques. Br J Dermatol 2019;181:e88.
- Levy L, Randall HP. A study of skin pigmentation by clofazimine. Int J Lepr Other Mycobact Dis 1970;38:404-16.
- Chopra A, Mitra D, Agarwal R, Saraswat N, Talukdar K, Solanki A. Correlation of dermoscopic and histopathologic patterns in leprosy-a pilot study. Indian Dermatol Online J 2019;10:663-8.
- Jha AK, Zeeshan MD, Tiwary P, Singh A, Roy PK, Chaudhary RK. Dermoscopy of Type 1 lepra reaction in skin of color. Dermatol Pract Concept 2020;10:e2020083.
- Sankaran D, Sasidharanpillai S, Ajithkumar K, Govindan A, Seemi EV, Sathi PP. Role of histopathology in predicting Type 1 lepra reaction in borderline tuberculoid leprosy. Indian Dermatol Online J 2020;11:586-9.
- Valdebran M, Salinas RI, Ramirez N, Rodriguez A, Guzman L, Marte S, et al. Fixed drug eruption of the eyelids. A dermoscopic evaluation. Our Dermatol Online 2013;4:344-6.
- 8. Chatterjee M, Neema S. Dermoscopy of pigmentary disorders in brown skin. Dermatol Clin 2018;36:473-85.