# PLA2R antibody positive membranous glomerulonephropathy associated with psoriasis vulgaris

### Sir,

Psoriasis is a multisystem, immune-mediated disorder characterized by inflammatory skin and joint manifestations.<sup>1</sup> Comorbidities associated with psoriasis include metabolic diabetes mellitus, cardiovascular syndrome, and cerebrovascular disease. This association is attributed primarily to the chronic inflammatory and oxidative stress contributed by pro inflammatory cytokines such as tumor necrosis factor-alpha.<sup>2</sup> Chronic T cell activation, increased cytokines and immune complex deposition have been reported to cause glomerular injury resulting in focal segmental glomerulosclerosis, IgA nephropathy and membranous glomerular nephropathy.<sup>3</sup> Primary membranous glomerulopathy may be associated with circulating autoantibodies against a podocyte transmembrane receptor (PLA2R) which can be isolated from the immune complexes deposited at the glomeruli. Association of membranous glomerular nephropathy, anti-PLA2R antibodies and psoriasis has been described rarely in the literature.<sup>4</sup> We came across two cases of psoriasis vulgaris with associated nephropathy who were found to have concurrent anti-PLA2R antibodies demonstrated on immunohistochemistry on renal biopsy. Management of their renal disease also resulted in remission of psoriasis.

Our first case, a 39-year-old man, known case of psoriasis vulgaris since last 3 years, presented with recent exacerbation of his skin disease with a PASI score of 18 [Figure 1] and hypertension with blood pressure of 140/100 mm Hg, without any other comorbidity or relevant drug history for psoriasis. Investigations revealed a normal hemogram, elevated serum cholesterol (309 mg/dl), triglycerides (209 mg/dl), normal blood urea and serum creatinine, protein of 4+ on routine urine microscopy with granular casts and 24 h urinary protein of 5175 mg in an output of 2500 ml. Ultrasound scan revealed normal renal morphology. Renal biopsy revealed [Figure 2] normally sized glomeruli and nonproliferative, stiff capillary

Access this article online		
Quick Response Code:	Website: www.ijdvl.com	
	DOI: 10.4103/ijdvl.IJDVL_298_18	

loops. Periodic acid-Schiff-methenamine staining showed a thickened basement membrane along with spikes, but devoid of double contour appearance. Interstitial and vascular components were normal. Immunofluorescence revealed diffuse and globally distributed finely granular deposits with IgG (3+) and C3 (2+) along the capillary loops. Immunohistochemistry with PLA2R staining showed deposits along the same pattern. Based on the biochemistry, histopathology and immunohistochemistry, a diagnosis of PLA2R positive membranous glomerular nephropathy was made. Other investigations for secondary membranous glomerular nephropathy revealed normal complement levels (C3 and C4), negative rheumatoid factor, antinuclear factor, antidouble-stranded DNA antibody, hepatitis B antigen and hepatitis C antibody. He was managed with prednisolone 30 mg daily, tacrolimus 2 mg twice daily, amlodipine 10 mg twice daily and indapamide 1.5 mg once daily with monitoring for blood tacrolimus levels. His skin lesions regressed, with PASI decreasing to 8 at the end of 3 weeks and remitting in 3 months. However, there was incomplete response of his renal disease to treatment with proteinuria persisting. The patient has been followed up for 9 months thereafter without reappearance of skin lesions.

The second case, a 43-year-old normotensive man under evaluation for painless, pitting, pedal edema of both legs of 2 weeks duration, was found to have proteinuria of 7 g with urine output of 3500 ml in 24 h. His hemogram was normal, with raised serum cholesterol (362 mg/dl) and triglycerides (218 mg/dl). Renal biopsy and immunofluorescence findings revealed similar findings as case 1, with PLA2R staining positivity on immunohistochemistry. While undergoing evaluation for his renal disease, he developed multiple papulosquamous lesions, with the skin biopsy reported as consistent with psoriasis vulgaris, and on examination, he had a PASI of 10.

For reprints contact: reprints@medknow.com

How to cite this article: Arora S, Jairam A, Radhakrishnan S, Das N, Vankalakunti M. PLA2R antibody positive membranous glomerulonephropathy associated with psoriasis vulgaris. Indian J Dermatol Venereol Leprol 2019;85:682.

Received: June, 2018. Accepted: August, 2018.

This is an open access journal, and articles are distributed under the terms of the Creative Commons Attribution-NonCommercial-ShareAlike 4.0 License, which allows others to remix, tweak, and build upon the work non-commercially, as long as appropriate credit is given and the new creations are licensed under the identical terms.

He denied any past history of similar complaints, intake of medications or associated comorbidity apart from his present renal status. He was placed on emollients and topical steroids for psoriasis and on modified Ponticelli regime of alternating months of prednisolone 60 mg and oral cyclophosphamide 50 mg for his renal disease, following which the skin lesions regressed after 8 weeks.<sup>5</sup> However, his renal disease showed only partial remission and he is being followed up. He was also screened similar to the earlier case for secondary membranous glomerulopathy with negative results.

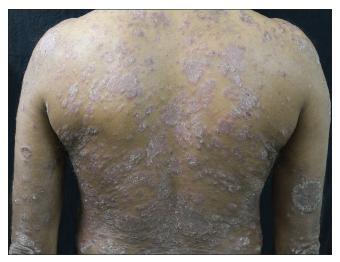

Figure 1: Case 1: Papulosquamous lesions of psoriasis vulgaris

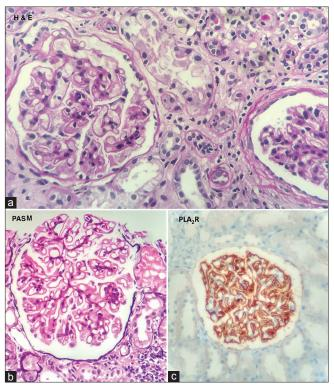

**Figure 2:** Photomicrograph of renal biopsy of case 1, showing normalsized, nonproliferative glomeruli, with stiff capillary loops and thickened basement membrane. (a) hematoxylin and eosin, ×400, (b) periodic acid–Schiff-methenamine, ×400 and (c) positive PLA2R staining on immunohistochemistry, ×400

Study	Study design	Finding	Conclusion
Psoriasis and risk of incident CKD and ESRD: A systematic review and metaanalysis Ungprasert and Raksasuk; 2018 <sup>6</sup>	<i>n</i> =199,808 Meta-analysis	The risk of incident CKD and ESRD was significantly increased among patients with psoriasis with the pooled risk ratio of 1.34 and 1.29	A significantly increased risk of incident CKD and ESRD among patients with psoriasis compared with individuals without psoriasis
No relation between psoriasis and renal abnormalities: A case-control study Tehranchinia; 2018 <sup>7</sup>	n=40 Case-control study	<i>P</i> value of difference between psoriatic patients versus control for abnormal urinalysis, albuminuria mean 24 h proteinuria was not significant	Patients with psoriasis and controls were not significantly different with respect to the prevalence of renal abnormalities
Kidney involvement in psoriasis: A case-control study from China Ren <i>et al.</i> ; 2017 <sup>8</sup>	n=97 Case-control study	Significant 24-h microalbuminuria, 24-h proteinuria, <i>N</i> -acetyl-β-d-glucosaminidase and retinol binding protein urinary levels	The prevalence of abnormal urinalysis (24 h urinary protein) was more common in patients with psoriasis than in controls
Psoriatic arthritis is an indicator of significant renal damage in patients with psoriasis: an observational and epidemiological study Khan <i>et al.</i> ; 2017 <sup>9</sup>	n=30 Observational study	Proteinuria more in the patients with psoriatic arthritis versus without arthritis	Derangement of renal function is more prevalent in psoriatic patients, especially in those with concomitant psoriatic arthritis
Risk of incident CKD and ESRD in patients with psoriasis: A nationwide population-based cohort study Chi <i>et al.</i> ; 2015 <sup>10</sup>	n=4633 Case-control study	Severe psoriasis, but not mild psoriasis, was an independent risk factor of incident CKD and ESRD	Severe psoriasis, but not mild psoriasis, a risk factor of incident renal disease
The spectrum of renal abnormalities in patients with psoriasis Erkan Dervisoglu <i>et al.</i> ; 2011 <sup>11</sup>	n=45 Case-control study	Patients with psoriasis versus controls Had significant pathologic albuminuria	The presence of abnormal urinalysis was not more common in patients with psoriasis than in controls However, the increased prevalence of pathologic albuminuria and its positive correlation with psoriasis severity may suggest subclinical glomerular dysfunction in these patients

Table 1: Psoriasis and kidney disease

Psoriasis, a common skin disorder, is now increasingly being recognized as a harbinger of systemic inflammatory responses with several metabolic and subsequent organ-specific disorders. Renal involvement in psoriasis has been reported variably, although not as conclusively as involvement of other organs. Limited reports link psoriasis with specific renal disorders [Table 1].<sup>6-11</sup> It has been proposed that psoriatic nephropathy be considered a separate entity<sup>12</sup> with its association occurring independent of the traditional risk factors.<sup>13</sup>

Membranous glomerular nephropathy is a common cause of nephrotic syndrome in adults. End-stage renal disease in these may occur in up to 40% within 5–15 years.<sup>3</sup> M-type phospholipase A2 receptor (PLA2R), a transmembrane glycoprotein expressed on glomerular podocytes, may have antibodies directed against them, thus serving as potential markers for identifying idiopathic versus secondary membranous glomerular nephropathy. Ge *et al.*<sup>4</sup> reviewed 24 patients with membranous glomerular nephropathy who had no evidence of any other secondary cause except psoriasis. Clinical remission was much lower in associated psoriasis cases. Severity of psoriasis was, however, not recorded.

In both our cases, psoriasis was moderately severe (PASI score 10-18) and responded to immunosuppressive administered for their renal disease. Both cases were screened for other secondary causes of membranous glomerular nephropathy which were absent. Despite aggressive treatment, their renal disease responded only partially to therapy. Psoriasis in the guise of only skin involvement may clinically harbor complex inflammatory, as well as autoimmune process, resulting in organ damage evident only later during this disease. Authors postulate that antibodies to PLA2R may be a part of the generalized inflammatory phenomenon present in some cases of psoriasis and hence their occurrence may herald an ominous sign of renal involvement. Dermatologists may use positive anti-PLA2R antibody positivity to predict the clinical course, response to treatment and relapse rate in direct proportion to their titers, not only of membranous glomerular nephropathy but also the associated psoriasis. This, however, is yet to be conclusively proven as only rare reports of this association exist. A routine urine examination for proteins must be done in all psoriasis cases and PLA2R screening only in the high-risk cases or when specifically indicated.

#### Declaration of patient consent

The authors certify that they have obtained all appropriate patient consent forms. In the form, the patients have given their consent for their images and other clinical information to be reported in the journal. The patients understand that name and initials will not be published and due efforts will be made to conceal identity, but anonymity cannot be guaranteed.

# Financial support and sponsorship

Nil.

## **Conflicts of interest**

There are no conflicts of interest.

## Sandeep Arora, Anantharam Jairam<sup>1</sup>, S. Radhakrishnan, Niyor Das, Mahesha Vankalakunti<sup>2</sup>

Departments of Dermatology and <sup>1</sup>Nephrology, Command Hospital Air Force, <sup>2</sup>Department of Pathology, Manipal Hospital, Bengaluru, Karnataka, India

Correspondence: Dr. Sandeep Arora, Department of Dermatology, Command Hospital Air Force, Bengaluru, Karnataka, India. E-mail: aroraderma@gmail.com

#### References

- Reich K. The concept of psoriasis as a systemic inflammation: Implications for disease management. J Eur Acad Dermatol Venereol 2012;26 Suppl 2:3-11.
- Griffiths CE, Barker JN. Pathogenesis and clinical features of psoriasis. Lancet 2007;370:263-71.
- 3. Singh NP, Prakash A, Kubba S, Ganguli A, Singh AK, Sikdar S, *et al.* Psoriatic nephropathy – does an entity exist? Ren Fail 2005;27:123-7.
- Ge YC, Jin B, Zeng CH, Zhang MC, Chen DC, Yin R, et al. PLA2R antibodies and PLA2R glomerular deposits in psoriasis patients with membranous nephropathy. BMC Nephrol 2016;17:185.
- Ponticelli C, Altieri P, Scolari F, Passerini P, Roccatello D, Cesana B, et al. A randomized study comparing methylprednisolone plus chlorambucil versus methylprednisolone plus cyclophosphamide in idiopathic membranous nephropathy. J Am Soc Nephrol 1998;9:444-50.
- Ungprasert P, Raksasuk S. Psoriasis and risk of incident chronic kidney disease and end-stage renal disease: A systematic review and meta-analysis. Int Urol Nephrol 2018;50:1277-83.
- Tehranchinia Z, Ghanei E, Mohammadi N, Partovi-Kia M, Rahimi H, Mozafari N. No relation between psoriasis and renal abnormalities: A case-control study. ScientificWorldJournal 2018;2018:5301631.
- Ren F, Zhang M, Hao L, Sang H. Kidney involvement in psoriasis: A case-control study from China. Int Urol Nephrol 2017;49:1999-2003.
- Khan A, Haider I, Ayub M, Humayun M. Psoriatic arthritis is an indicator of significant renal damage in patients with psoriasis: An observational and epidemiological study. Int J Inflam 2017;2017:5217687.
- Chi C, Wang J, Chen Y, Wang S, Chen F, Tung T. Risk of incident chronic kidney disease and end-stage renal disease in patients with psoriasis: A nationwide population-based cohort study. Value Health 2015;18:A415.
- Dervisoglu E, Akturk AS, Yildiz K, Kiran R, Yilmaz A. The spectrum of renal abnormalities in patients with psoriasis. Int Urol Nephrol 2012;44:509-14.
- Glassock RJ. Diagnosis and natural course of membranous nephropathy. Semin Nephrol 2003;23:324-32.
- Wan J, Wang S, Haynes K, Denburg MR, Shin DB, Gelfand JM. Risk of moderate to advanced kidney disease in patients with psoriasis: Population based cohort study. BMJ 2013;347:f5961.