# Painful ulcer of the pinna in an immunocompromised patient

A 35-year-old man living in Malaga, South of Spain, with Crohn's disease presented with a 1 year old history of a painful cutaneous lesion on his right ear and dysacusis [Figure 1a]. He had applied topical corticosteroids and antibiotics without response. He was being treated for Crohn's disease with mesalazine, adalimumab and azathioprine. The general examination was within normal limits. On physical examination, we observed an erythematous—edematous, ulcerated plaque with

superficial desquamation on his right ear with purulent discharge. Otoscopy showed a stenosis of the ear canal without involvement of the tympanic membrane. No regional lymphadenopathy was recorded. Skin biopsy was taken at the margins of the lesion [Figure 2].

### Question

What is your diagnosis?

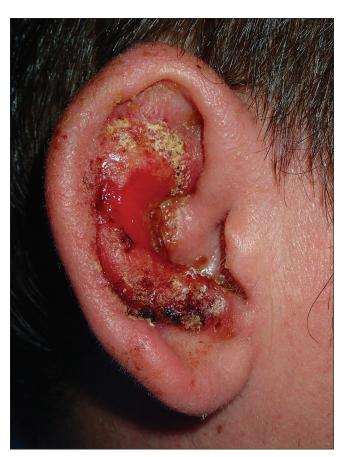

Figure 1a: Erythematous-edematous, ulcerated plaque with superficial desquamation on the right ear

Access this article online	
Quick Response Code:	Website:
	www.ijdvl.com
	<b>DOI:</b> 10.4103/ijdvl.IJDVL_806_16

This is an open access journal, and articles are distributed under the terms of the Creative Commons Attribution-NonCommercial-ShareAlike 4.0 License, which allows others to remix, tweak, and build upon the work non-commercially, as long as appropriate credit is given and the new creations are licensed under the identical terms.

For reprints contact: reprints@medknow.com

**How to cite this article:** Gomez-Moyano E, Blanca-Ayala M, Jimenez-Oñate F, Martinez-Pilar L. Painful ulcer of the pinna in an immunocompromised patient. Indian J Dermatol Venereol Leprol 2018;84:369-72.

Received: September, 2016. Accepted: December, 2016.

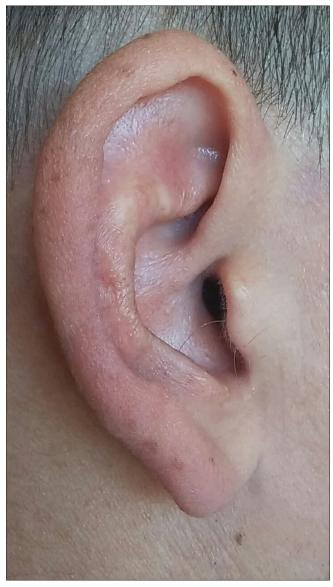

Figure 1b: Complete resolution after the treatment

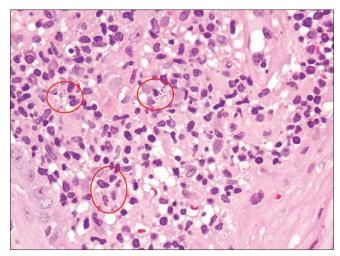

Figure 2: Skin biopsy showing intracellular amastigote forms of Leishmania sp (H and E,  $\times 200)$ 

#### **Answer**

Cutaneous leishmaniasis.

#### Discussion

Skin biopsy demonstrated the presence of dense infiltrate in the whole dermis, consisting mainly of histiocytes, lymphocytes and plasma cells. Several intracellular, oval, small amastigotes were noted [Figure 2]. Polymerase chain reaction analysis identified *Leishmania donovani*. All laboratory blood tests were within normal ranges and serology for human immunodeficiency virus, hepatitis B virus, hepatitis C virus and syphilis was negative. *Leishmania* antigen was not detected in urine. No visceral enlargement was noted on ultrasonography of the abdomen. The patient had no evidence of systemic involvement.

With the diagnosis of cutaneous leishmaniasis, treatment was started with liposomal amphotericin B at doses of 4 mg/kg/day during first 7 days and followed by 4 mg/kg/week for 1 month with complete resolution of the lesion at the end of treatment and recovery of hearing loss [Figure 1b].

Leishmaniasis comprises a group of diseases caused by a protozoan parasite belonging to the genus *Leishmania* and transmitted by the bite of infected female sand flies.<sup>1</sup>

The incidence of leishmaniasis as an opportunistic disease has increased because of the growing number of patients with immune suppression secondary to chronic illness, neoplasm, transplant and human immunodeficiency virus infection, thereby constituting a public health problem.¹ Some authors argue that cutaneous leishmaniasis is a "great imitator" of other conditions.² The ear is an exceptional location of cutaneous leishmaniasis in the Mediterranean area, while it is more common in Mexico, where it is known as "chiclero's ear."³ Chiclero's ear is usually caused by *Leishmania mexicana* and less frequently by *Leishmania braziliensis*. However, in our patient, *L. donovani* was the causative organism

This variety of cutaneous leishmaniasis is common among lumberjacks (chicleros) involved in collecting rubber, from which they extract the "chicle" latex used to produce chewing gum, characterized clinically by an ulcer, especially on the ear lobe, that can last for years and cause scarring and deformities.<sup>4</sup>

Other clinical presentations include edema and diffuse hyperemia of the external ear, erythematous and ulcerated areas on the helix, the antihelix or the external auditory canal without involvement of the tympanic membrane, intense pruritus and painful swelling of the involved areas.<sup>5-7</sup> However, atypical cases can result in a misdiagnosis, even in endemic regions.

Mucocutaneous disease is due to extension of local skin disease into the mucosal tissue through direct extension, hematogenous or lymphatic spread from cutaneous lesions. The species mainly responsible for the mucosal form of the disease are *L. braziliensis*, panamensis and amazoniensis in the New World and *Leishmania infantum*, *L. donovani*, *Leishmania aethiopica* and *Leishmania tropica* in the Old World. This serious clinical form of human leishmaniasis infection usually does not affect the ears; however,

involvement of the rhinopharynx can lead to eustachian tube dysfunction with consequent otitis media with effusion. Conductive hearing loss, tinnitus and dysacusis are the major complaints in such cases, as in the present case.<sup>8</sup>

The differential diagnosis of ulcerative auricular lesions includes pyoderma gangrenosum, bacterial, fungal, atypical mycobacterial or tubercular infections, cutaneous leishmaniasis, lymphoproliferative disorders or neoplasms. The sites of paracoccidioidomycosis on the ear can be confused with other tropical diseases frequently found in the Amazon region such as leishmaniasis, leprosy and lobomycosis. The diagnosis of cutaneous leishmaniasis on the ear requires a high index of suspicion. The detection of antigen of *Leishmania* in urine samples is a tool for predicting clinical visceral leishmaniasis as well as to monitor parasite clearance during treatment.

The treatment of cutaneous leishmaniasis depends on its clinical manifestations as well as on the location and diameter of the lesion. Treatment includes systemic or intralesional pentavalent antimonials, sodium stibogluconate and meglumine antimonials, amphotericin B and cryotherapy. We chose liposomal amphotericin B because of the extensive involvement and since the patient was already on immunosuppressive therapy with good control of the disease. Liposomal amphotericin B presents similar efficacy with fewer side effects, the limiting factor being cost.

To minimize injection-associated complications, different oral drugs, such as ketoconazole, fluconazole, miltefosine and paromomycin, have been recently proposed.<sup>1,10</sup>

## Financial support and sponsorship

Nil There are no financial supports or sponsorships.

#### **Conflicts of interest**

There are no conflicts of interest.

# E. Gómez Moyano, M. Ayala Blanca<sup>1</sup>, F. Jiménez Oñate<sup>2</sup>, L. Martínez Pilar

Departments of Dermatology and <sup>1</sup>Pathology, and <sup>2</sup>Infectious Disease, Hospital Regional Universitario de Málaga, Malaga, Spain

> Correspondence: E. Gómez Moyano, Plaza Hospital Civil, 29009 Malaga, Spain. E-mail: elisabeth.gomez.moyano@gmail.com

### References

- Marra F, Chiappetta MC, Vincenti V. Ear, nose and throat manifestations of mucocutaneous leishmaniasis: A literature review. Acta Biomed 2014:85:3-7.
- Sabri A, Khatib L, Kanj-Sharara S, Husseini ST, Nuwayri-Salti N, Semaan R, et al. Leishmaniasis of the auricle mimicking carcinoma. Am J Otolaryngol 2009;30:285-7.
- 3. Vaira F, Nazzaro G, Pesapane F, Veraldi S. 'Dumbo' ear. Clin Exp Dermatol 2014;39:667-8.
- 4. Abu-Laban RB. "Chiclero's ulcer". CMAJ 1986;134:216.
- Khorsandi-Ashtiani MT, Hasibi M, Yazdani N, Paydarfar JA, Sadri F, Mirashrafi F, et al. Auricular leishmaniasis mimicking squamous cell carcinoma. J Laryngol Otol 2009;123:915-8.

- Silva Mdos S, Sousa RT, Silva EB, Guerra JA, Gomes NM, Santana RF, et al. Primary lesion of mucocutaneous leishmaniasis simulating external otitis. Braz J Otorhinolaryngol 2012;78:137.
- Tarkan Ö, Çetik F, Uzun S. Auricular cutaneous leishmaniasis mimicking neoplastic disease. J Laryngol Otol 2012;126:821-4.
- Lessa MM, Lessa HA, Castro TW, Oliveira A, Scherifer A, Machado P, et al. Mucosal leishmaniasis: Epidemiological and clinical
- aspects. Braz J Otorhinolaryngol 2007;73:843-7.
- 9. Islam MZ, Itoh M, Ul Islam MA, Saifuddin Ekram AR, Rahman MA, Takagi H, *et al.* ELISA with recombinant rKRP42 antigen using urine samples: A tool for predicting clinical visceral leishmaniasis cases and its outbreak. Am J Trop Med Hyg 2012;87:658-62.
- Veraldi S, Nazzaro G. Successful treatment of cutaneous leishmaniasis of the ear with oral fluconazole. Clin Exp Dermatol 2016;41:315-6.