

Giant cerebriform intradermal melanocytic nevus



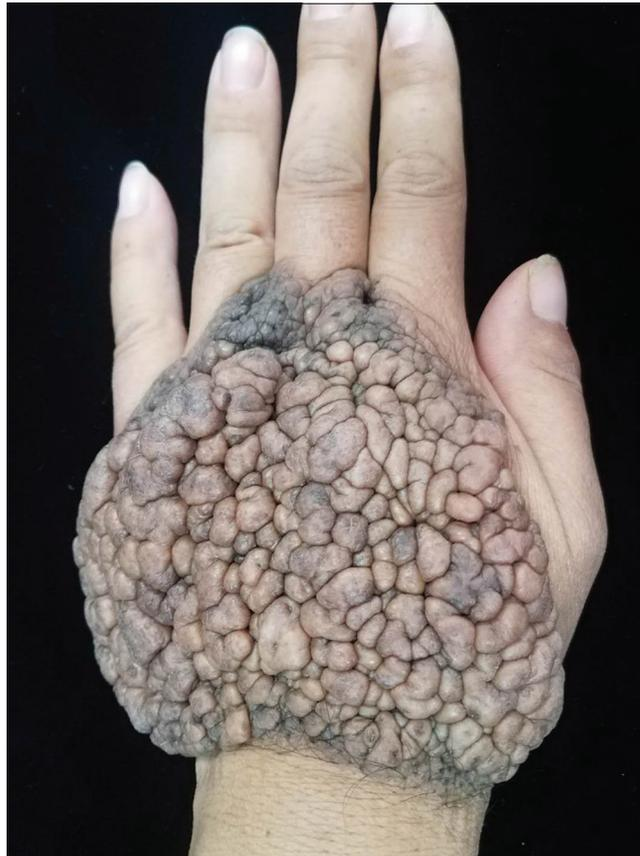

Figure 1: The large plaque on the dorsum of the left hand, surface studded with pebble-like, brownish-yellow plaques of varying sizes

A 43-year-old woman presented with a large brownish-yellow raised lesion on the dorsal aspect of her left hand which was present since birth. Examination revealed a large cerebriform plaque measuring $11.0 \times 9.0 \times 3.0$ cm [Figure 1], the surface of which seemed studded with hundreds of pebble-like, brownish-yellow lesions of varying sizes, with a soft and smooth texture. The remaining skin and appendages did not show any abnormality. A histopathological examination revealed solitary and variably-sized clusters of nevus cells scattered in the dermis, containing a heterogeneous amount of melanin. The patient was advised excision of the lesions.

How to cite this article: Yin GW, Geng MM. Giant cerebriform intradermal melanocytic nevus. *Indian J Dermatol Venereol Leprol* 2021;87:876-7.

Received: October, 2019 **Accepted:** February, 2020 **EPub Ahead of Print:** February, 2021 **Published:** October 2021

DOI: 10.4103/ijdv.IJDVL_850_19 **PMID:** 32969357

This is an open-access article distributed under the terms of the Creative Commons Attribution-Non Commercial-Share Alike 4.0 License, which allows others to remix, tweak, and build upon the work non-commercially, as long as the author is credited and the new creations are licensed under the identical terms.

Declaration of patient consent

The authors certify that they have obtained all appropriate patient consent forms. In the form the patient has given her consent for her images and other clinical information to be reported in the journal. The patient understands that her name and initials will not be published and due efforts will be made to conceal her identity but anonymity cannot be guaranteed.

Financial support and sponsorship

Nil.

Conflicts of interest

There are no conflicts of interest.

Guang-Wen Yin, Meng-Meng Geng

Department of Dermatology, The First Affiliated Hospital of Zhengzhou University, Zhengzhou, China

Corresponding author:

Dr. Guang-Wen Yin,
Department of Dermatology, The First Affiliated Hospital of Zhengzhou University,
Zhengzhou, China.
gwyin67@126.com