Department of Dermatology, INHS Asvini, Mumbai, <sup>2</sup>Department of Dermatology, Command Hospital, Pune, Maharashtra, <sup>1</sup>Department of Dermatology, Command Hospital, Kolkata, West Bengal, India

#### Address for correspondence:

Dr. Biju Vasudevan, Department of Dermatology, INHS Asvini, Near RC Church, Colaba, Mumbai - 400 005, Maharashtra, India. E-mail: biju.deepa@rediffmail.com

# Livedoid vasculopathy: A review of pathogenesis and principles of management

# Biju Vasudevan, Shekhar Neema<sup>1</sup>, Rajesh Verma<sup>2</sup>

#### ABSTRACT

Livedoid vasculopathy is a rare cutaneous disease manifesting as recurrent ulcers on the lower extremities. The ulceration results in atrophic, porcelain white scars termed as atrophie blanche. The pathogenesis is yet to be understood with the main mechanism being hypercoagulability and inflammation playing a secondary role. The important procoagulant factors include protein C and S deficiency, factor V Leiden mutation, antithrombin III deficiency, prothrombin gene mutation and hyperhomocysteinemia. Histopathology of livedoid vasculopathy is characterized by intraluminal thrombosis, proliferation of the endothelium and segmental hyalinization of dermal vessels. The treatment is multipronged with anti-thrombotic measures such as anti-platelet drugs, systemic anticoagulants and fibrinolytic therapy taking precedence over anti-inflammatory agents. Colchicine, hydroxychloroquine, vasodilators, intravenous immunoglobulin, folic acid, immunosuppressive therapy and supportive measures are also of some benefit. A multidisciplinary approach would go a long way in the management of these patients resulting in relief from pain and physical as well as psychological scarring.

Key words: Anticoagulant, antiplatelet agents, livedoid vasculopathy, thrombosis

#### **INTRODUCTION**

Livedoid vasculopathy is a hyalinising vascular disease characterised by thrombosis and ulceration of the lower extremities. Various terms are in use to designate livedoid vasculopathy including livedoid vasculitis, segmental hyalinizing vasculitis, atrophie blanche, livedo reticularis with ulcerations and painful purpuric ulcers with reticular pattern on the lower extremities. This entity was first described by Milian (1929) as atrophie blanche. Feldakar (1955) added the role of coagulation factors to the definition; the term "livedoid vasculopathy" was coined by Bard and Winkelmann (1967).<sup>[1,2]</sup> The disorder continues to baffle researchers and clinicians alike by its enigmatic pathogenesis. The main mechnaism in the pathogenesis is hypercoagulability while inflammation plays a secondary role. Autoimmunity has recently been found to be contributory. It is a rare

Access this article online		
Quick Response Code:	Website:	
	www.ijdvl.com	
	DOI: 10.4103/0378-6323.183635	

disorder with an estimated incidence of 1:100,000. There is female preponderance in the ratio of 3:1.<sup>[3]</sup> Disease manifestations start either in late adolescence or middle age with the mean age of onset at 32 years.

#### **PATHOGENESIS**

Initially livedoid vasculopathy was considered to be vasculitis; subsequently, its pathogenesis has been found to be related to occlusion of the cutaneous capillary microcirculation leading to thrombosis, ischemia and infarction. This explains the debilitating pain, paresthesia and hyperesthesia experienced by affected patients.<sup>[4]</sup> The thrombotic effect results from defects either in the endothelial cell plasminogen activation, platelet dysfunction or enhanced fibrin formation. Pericapillary deposition of fibrin and formation of thrombus act as a diffusion barrier

How to cite this article: Vasudevan B, Neema S, Verma R. Livedoid vasculopathy: A review of pathogenesis and principles of management. Indian J Dermatol Venereol Leprol 2016;82:478-88. Received: October, 2014. Accepted: September, 2015.

This is an open access article distributed under the terms of the Creative Commons Attribution-NonCommercial-ShareAlike 3.0 License, which allows others to remix, tweak, and build upon the work non-commercially, as long as the author is credited and the new creations are licensed under the identical terms. **For reprints contact:** reprints@medknow.com

impairing tissue oxygen supply causing ischemic infarction. Low tissue perfusion leads to poor wound healing. In sluggish circulation, there is ineffective killing of the microorganisms by leucocytes enhancing the chance of infection. A vicious cycle of tissue destruction, edema and thrombosis develops, further jeopardizing tissue perfusion. The important causative associations of livedoid vasculopathy are given in Table 1 and are discussed herewith.

The prothrombotic effect is substantiated by the presence of lupus anticoagulant and anticardiolipin antibodies in a significant number of patients, increased level of plasminogen activator inhibitor and low level of tissue plasminogen activator activity (<0.03IU/mL).<sup>[5]</sup> The prothrombotic state may also be augmented by some other factors;<sup>[6]</sup> these include increased serum homocysteine level, protein C and protein S deficiency, antithrombin III deficiency and abnormalities in fibrinolytic pathways. Some underlying diseases such as antiphospholipid antibody syndrome and sickle cell disease predispose to thrombotic episodes. Individuals with prothrombin G20210A gene mutation and factor V Leiden mutation are at high risk for thrombosis.

Hyperhomocysteinemia can be acquired or genetic. Acquired causes of homocysteinemia include nutritional deficiencies (folic acid, vitamin  $B_{12}$  and vitamin  $B_6$ ), renal failure, pernicious anemia, use of folic acid and vitamin  $B_6$  antagonists, cardiovascular and cerebral diseases and peripheral arterial occlusive disease. Genetic causes include defects in the enzymes cystathione- $\beta$ -synthase, methylenetetrahydrofolate reductase and methionine synthase. The normal serum homocysteine concentration ranges between 5 to 15  $\mu$ mol/L. Levels higher than this are associated with livedoid vasculopathy.<sup>[7,8]</sup>

Table 1: Conditions associated with livedoid vasculopathy			
Broad groups	Specific conditions		
Inherited thrombophilias	FLV mutation, protein C and S deficiency, antithrombin III deficiency, prothrombin G20210A gene mutation, mutation of plasminogen activator inhibitor-1 promoter, elevated lipoprotein (a), mutation of MTHFR gene, inherited homocysteinemia		
Acquired thrombophilias	Acquired homocysteinemia, cryoglobulinemia, cryofibrinogenemia, antiphospholipid syndrome		
Autoimmune connective tissue disease	Rheumatoid arthritis, scleroderma, SLE, mixed and undifferentiated connective tissue diseases		
Neoplasms	Hematological (multiple myeloma), solid organ		
MTHFR: Methylene	tetrahydrofolate reductase. SLE: Systemic lupus		

erythematosus, FLV: Factor V Leiden

Activated protein C resistance is the more common inherited cause of thrombophilia associated with livedoid vasculopathy.<sup>[9,10]</sup>

A glutamine with arginine substitution at position 506 of factor V (factor V Leiden mutation) causes protein C resistance. This mutation impairs activation of coagulation factor V by activated protein C leading to an increased risk of deep vein thrombosis. Heterozygous factor V Leiden mutation was found in 22.2% of patients with livedoid vasculopathy tested in a large American cohort.<sup>[11]</sup> The prevalence of heterozygous factor V Leiden mutation among ethnic Indians was found to be 10.7%.<sup>[12]</sup> Prothrombin gene mutation has an estimated prevalence of 0.7-2.6% in healthy people.<sup>[13]</sup> This mutation leads to increased plasma levels of prothrombin and several reports have associated these mutations with livedoid vasculopathy.<sup>[14,15]</sup> Protein C deficiency has an estimated prevalence of <3%. The heterozygous deficiency of this protein with functional levels <65% is associated with an increased risk of thrombotic events which improves with antiplatelet treatment.[16,17] Increased level of plasminogen activator inhibitor-1, a glycoprotein that inhibits the fibrinolytic system leads to inhibition of plasminogen and, therefore, venous thrombosis.[18]

The link between coagulation and inflammation is exemplified by the fact that protease-activated receptors-1 present on endothelium induces pro-inflammatory cytokine secretion (interleukin-6, interleukin-2, monocyte chemo-attractant protein-1) and adhesion molecule expression (intercellular adhesion molecule-1, P-selectin). This promotes leukocyte diapedesis and contributes to the inflammatory response.<sup>[19]</sup>

Autoimmunity may also be contributory. Therapeutic response to immunosuppressive and immunomodulatory agents and association with other autoimmune disorders support this fact. Increased perfusion pressure at the ankles seems to play an important role.

Rheumatoid arthritis, scleroderma, systemic lupus erythematosus, mixed and undifferentiated connective tissue diseases, polyarteritis nodosa and Sjogren's syndrome have been associated with livedoid vasculopathy. Patients who have antiphospholipid antibody syndrome with systemic lupus erythematosus are particularly predisposed. Presence of antiphospholipid antibodies, lupus anticoagulant and anticardiolipin antibodies in patients with livedoid vasculopathy also support this association.<sup>[20,21]</sup>

Livedoid vasculopathy may also occur in patients with solid organ or hematological malignancies. Pregnancy may worsen livedoid vasculopathy, especially during the third trimester though there have been no reports of fetal compromise. A large proportion of cases, however, remain idiopathic.

An overview of the pathogenesis of livedoid vasculopathy is provided in Figures 1 and 2. The various etiopathological factors in livedoid vasculopathy are listed in Table 2.<sup>[12]</sup>

#### **CLINICAL FEATURES**

Livedoid vasculopathy is characterized by a chronic, recurrent course with episodic exacerbations. The classical triad of manifestations is livedo reticularis, leg ulcerations and atrophie blanche.

The initial phase of livedo reticularis or livedo racemosa is characterized by livid, erythematous to purple net-like streaks, mainly due to abnormal perfusion of the cutaneous microcirculation. Initial lesions are purpuric macules, papules or ecchymotic streaks [Figure 3a and b] distributed symmetrically on the dorsa of feet, ankles and lower legs. This is followed by the second stage characterized by acute-onset, painful ulcers of livedoid vasculopathy.

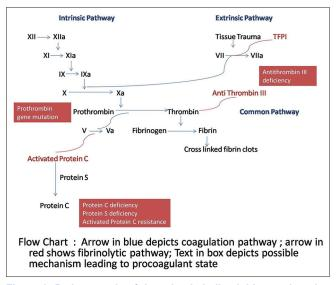

Figure 1: Pathogenesis of thrombosis in livedoid vasculopathy, the coagulation and fibrinolytic pathways

Inadequate blood supply due to thrombotic ischemia is the proposed cause for necrotic ulcers. These exquisitely painful ulcers are classically located asymmetrically on the ankle with extension to the dorsum and back of the foot, up to the distal leg [Figure 3c and d]. Burning pain, severe enough to hamper daily activities, precedes the ulceration and is a clue for early diagnosis. Ulcers are characteristically small (4-6 mm), irregular, painful and recurrent. Rarely, these may coalesce to form big ulcers. Treatment at this stage may prevent ischemic cutaneous infarction and subsequent scarring. Ulcers may take 3-4 months to heal resulting in atrophie blanche (capillaritis alba). These are porcelain-white stellate scars usually surrounded by telangiectasias and hyperpigmentation representing irreversible infarction [Figure 4a and b]. Atrophie blanche may also be seen in many other conditions [Table 3].

Peripheral nervous system involvement may occur due to multifocal thrombosis and ischemia of the vasa nervorum. Systemic involvement is not a feature of idiopathic livedoid vasculopathy. However, when

Table 2: Underlying conditions seen in livedoid vasculopathy		
Cause	Percentage	
Factor V Leiden mutation (heterozygous)	22.2	
Decreased activity for protein C or protein S	13.3	
Prothrombin G20210A gene mutation	8.3	
Lupus anticoagulant	17.9	
Anticardiolipin antibodies	28.6	
Increased homocysteine levels	14.3	
ANA positivity	14	
Biopsy specimens showing intraluminal thrombosis	97.8	
Biopsy specimens with direct immunofluorescence test results showing multiple vascular conjugates	86.1	
ANA: Antinuclear antibodies, FLV: Factor V Leiden		

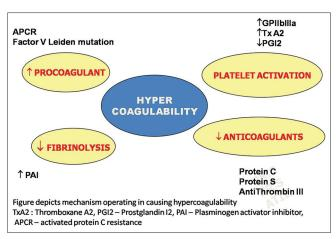

Figure 2: Main thrombotic mechanisms in livedoid vasculopathy

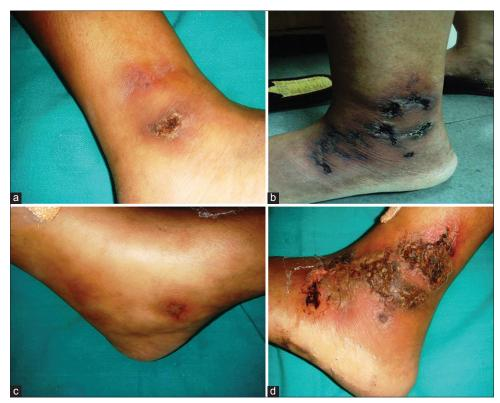

Figure 3: Stages of ulcer formation in livedoid vasculopathy; (a) violaceous streaks just above the ankle with a solitary ulcer on the ankle. (b) Reticulate pattern of ecchymosis with impending ulceration. (c) Solitary impending ulcer on medial aspect of the foot. (d) Fully formed and coalescing ulcers on the lateral aspect of foot with a purplish macule on the lowermost border suggesting a new impending ulcer

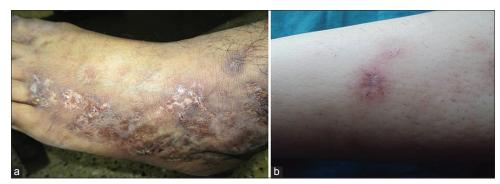

Figure 4: Atrophie blanche: (a) scars on the entire lateral aspect of dorsum of the foot. (b) Characteristic telangiectasia around a healed scar

Table 3: Causes of atrophie blanche			
Vascular	Hematological	Connective tissue disorders	Others
Peripheral vascular disease Vasculitis-esp. PAN Livedoid vasculopathy Stasis dermatitis Sneddon's syndrome Cryoglobulinemia Dego's disease	Polycythemia vera Thalassemia Essential thrombocytosis Chronic myeloid leukemia	SLE Scleroderma	Pulsed dye laser effects Factitious Pyoderma gangrenosum Drugs- hydroxyurea

associated with autoimmune connective tissue disorders, multi-organ involvement may be present.

#### DIAGNOSIS

A detailed history, dermatological examination and laboratory work-up is essential to diagnose livedoid vasculopathy and its antecedent causes. Estimation of ankle brachial pressure index is important to rule out arterial and venous disorders. Investigations should be aimed at detecting associations and ruling out mimickers, as given in Table 4. The clinical features to be taken into account in resolving the differential diagnosis have been presented in Table 5. At times, it may be particularly challenging to differentiate

# Table 4: Investigations to be undertaken in patients withlivedoid vasculopathy

Type of work up	Component investigations
Baseline investigations	Full blood count, liver function tests, renal function tests, blood glucose, lipid profile, thyroid function tests, erythrocyte sedimentation rate, C-reactive protein
To assess procoagulant state	<i>PT/PTTK</i> , activated partial thromboplastin time, fibrinogen, D-dimer, protein C, protein S, anti-thrombin-III deficiency, lupus anticoagulant, lipoprotein (a), serum homocysteine, MTHFR-C677T polymorphism, prothrombin-G20210A mutation, serum fibrinopeptide A
To detect associated conditions	ANA, extractable nuclear antigen, anti-Ro, anti-La, serum complement, cryoglobulin, cryofibrinogen, vitamin B6, B12, folic acid, plasminogen activator inhibitor, ANCA, rheumatoid factor, hepatitis B, hepatitis C, ELISA for HIV
Rule out other causes of atrophie blanche	Venous Doppler, serum immunoglobulin, serum and urine protein electrophoresis

Investigations mentioned in italics are recommended in every patient suspected to have livedoid vasculopathy. The rest may be undertaken in appropriate clinical settings. MTHFR: Methylenetetrahydrofolate reductase, ANA: Antinuclear antibodies, PT: Prothrombin time, PTTK: Partial thromboplastin time with kaolin, ANCA: Antineutrophil cytoplasmic antibody

#### Table 5: Findings to differentiate livedoid vasculopathy from its mimickers **Disease Differentiating features** condition Peripheral Varicosities, superficial telangiectasias, pedal edema, stasis dermatitis, abnormal venous venous disease Doppler findings Pale skin, painful ulcerations, claudication, Peripheral arterial disease abnormal arterial Doppler findings SLE Fever, joint pain, malar erythema, photosensitivity, hair loss, oral ulcers, nail fold telangiectasia, livedo reticularis, miscarriages, anticardiolipin antibody Scleroderma Difficulty in swallowing, shortness of breath, tight, pinched facies and extremities, capillary loop enlargement of nail folds Rheumatoid Deformed joints arthritis Cutaneous PAN Livedo racemosa, subcutaneous tender nodules Microscopic Palpable purpura, pulmonary and renal disease, polyangitis mononeuritis multiplex, p-ANCA positivity Granulomatous Palpable purpura, ANCA positivity, pulmonary vasculitis and renal disease Cold exacerbation of disease, serum Cryoglobulinemia cryoglobulins, renal involvement, complement consumption, palpable purpura

PAN: Polyarteritis nodosa, SLE: Systemic lupus erythematosus, ANCA: Antineutrophil cytoplasmic antibody

it from polyarteritis nodosa. There is a higher prevalence of anti-myeloperoxidase antibodies and anti-phosphatidylserine prothrombin complex antibodies in the latter.<sup>[22]</sup> Polyarteritis nodosa is corticosteroid-responsive, while this drug is of little help in livedoid vasculopathy; on the other hand, anticoagulants improve livedoid vasculopathy.

Histopathological examination of the ulcers is almost diagnostic. It is important to include the borders of the ulcer while doing a biopsy rather than taking only the base. There is characteristic fibrin occlusion and thrombus formation involving the upper and mid-dermal capillaries [Figure 5]. As compared to primary vasculitis, there is hardly any perivascular inflammatory infiltrate. When present, the infiltrate is predominantly lymphocytic. Extravasation of red blood cells results from vessel wall damage and there is endothelial proliferation. Neutrophil infiltration and leukocytoclasia are usually absent (unlike in primary vasculitis). When neutrophils are found in the ulcerated area, it is usually secondary to the necrotizing ulcerative process. In the stage of atrophie blanche, there is hyalinization of the dermis and capillary walls. It is important to recognize that the histopathologic appearance varies at different stages of the disease [Table 6].

Direct immunofluorescence study commonly demonstrates homogenous or granular deposition of immune complexes, fibrin and complement in the vessel wall. C3, IgM, IgA, IgG and fibrin, in descending order are the most common components of the deposits. The granular pattern of immunoreactant deposition, comprising mainly of C3 and IgM, is a

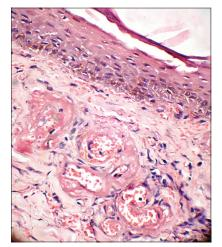

Figure 5: Fibrin deposition and thrombus formation in the dermal vessels with absence of leukocytoclasia (H and E, ×400)

Stage	Histopathology
Early	Sparse perivascular lymphocytic infiltrate Presence of fibrin within the walls and fibrin thrombi within lumen of venules in upper dermis
Full blown	Moderately dense, superficial and deep perivascular lymphocytic infiltrate Fibrin in walls of venules in upper dermis Thrombi occluding lumen of venules in upper dermis Large number of extravasated red blood cells in upper dermis Papillary dermal edema Rarely epidermal spongiosis and necrosis
Late	Sparse lymphocytic infiltrate in upper dermis Sclerosis in upper dermis Numerous telangiectases in upper dermis Thin atrophic epidermis

differentiating feature from other immune complex deposition disorders.

Immune complexes may be deposited within thickened vessel walls indicating a secondary pathogenesis; most likely thrombosis is a primary event followed by fibrin deposition. It may also be a primary phenomenon with deposition of immune complexes leading to activation of the complement cascade in the microcirculation in turn causing activation of local coagulation. Electron microscopy shows dilated capillaries (diameter >100  $\mu$ m) with thin endothelium and obliterated capillaries within a dense, fibrotic connective tissue matrix. Fibrin deposition and luminal occlusion of superficial blood vessels may be present. Erythrocytes and platelets are found trapped within the fibrin. Endothelial cells are replaced by fibrin in later stages.

Measurement of skin oxygen tension (transcutaneous oxygen pressure) or partial pressure of oxygen by transcutaneous oximetry adjacent to the ulcer can be used as a reliable marker of tissue ischemia and also to assess effects of therapy. The microcirculation can be studied better with Doppler flowmetry, laser Doppler perfusion imaging and microlymphography.

#### TREATMENT

Treatment of this condition is very challenging as there are no therapeutic guidelines due to low incidence and lack of multicenter studies. In cases with impending ulceration, prompt treatment reduces pain and prevents scarring. The main therapeutic options and treatment strategies have been presented in Tables 7 and 8 and are discussed below.

Table 7: Treatment options in livedoid vasculopathy

Therapeutic class	Drugs/measure
Anticoagulant	Heparin LMWH (enoxaparin, dalteparin, nadroparin) Rivaroxaban Vitamin K antagonists (warfarin, phenprocoumon, acenocoumarol, fluindione)
Anti-platelets	Aspirin Dipyridamole Pentoxifylline Buflomedil hydrochloride Ticlopidine Sarpogrelate hydrochloride
Fibrinolytics	tPA Danazol Phenformin Ethylestrenol
Vasodilators	Nifedipine Cilostazol Nicotinic acid Prostacyclin analogues: loprost, beraprost (oral) Alprostadil-alpha (PGE-1) Ketanserin
Anti-inflammatory	Colchicine Dapsone Sulfasalazine Doxycycline Hydroxychloroquine
Immunosuppressants	Prednisolone Azathioprine Cyclophosphamide Cyclosporine
Supplements	Folic acid Vitamin B12 Vitamin B6
Miscellaneous	IVIG Hyperbaric oxygen PUVA
Supportive measures and prevention	Pain relief Compression stockings Cessation of smoking Bed rest with leg elevation Normal saline soaks for the ulcers

PGE-1: Prostaglandin E1, tPA: Tissue plasminogen activator, PUVA: Psoralen plus ultraviolet A, IVIG: Intravenous immunoglobulin, LMWH: Low molecular weight heparin

#### Antiplatelet drugs

Aspirin is the most commonly used drug. It is a cyclooxygenase inhibitor that suppresses thromboxane  $A_2$  and prostaglandin  $I_2$  and thus promotes vasodilation, prevents thrombus formation and improves ulcer healing.<sup>[23,24]</sup> It is usually used in combination with other anti-platelet agents in doses ranging from 75 to 325 mg, higher doses (up to 325 mg, thrice daily) offering better results. It may be helpful when there is associated sickle cell trait.<sup>[25]</sup> Dipyridamole also inhibits the synthesis of thromboxane  $A_2$  but stimulates the release of prostaglandin  $I_2$ . The drug is used in a dose of 50 mg,

Table 8: Treatment principles in livedoid vasculopathy			
Type of LV	First line	Second line	Third line
Idiopathic	Combination therapy: aspirin, pentoxifylline, LMWH/warfarin, wound care	First line + vasodilators + Hyperbaric oxygen or colchicine/dapsone/IVIG/steroids	Second line plus azathioprine or cyclophosphamide or rituximab
With cryoglobulinemia	Add oral corticosteroids Anticoagulants are a must		
With hyperhomocysteinemia	Add folic acid, vitamin B6, vitamin B12 Anticoagulants are a must Cessation of smoking is a must		
With idiopathic cryofibrinogenemia	Add anabolic steroids-danazol, stanozolol, or ethylestrenol		
With SLE, APLA	Add hydroxychloroquine		
With FLV mutation	Anticoagulants are a must		
With prothrombin gene mutation	Anticoagulants are a must		
With sticky platelet syndrome	Heparin is a must		
With antithrombin III protein C and S deficiency	Anticoagulants are a must	Add danazol	
with lipoprotein (a)	Add antifibrinolytics		
With features of stasis	Add compression therapy		
With features of vasculitis	Add oral corticosteroids/colchicine/dapsone		

IVIG: Intravenous immunoglobulin, SLE: Systemic lupus erythematosus, APLA: Antiphospholipid antibodies, LMWH: Low molecular weight heparin, LV: Livedoid vasculopathy, FLV: Factor V Leiden

thrice daily and may be combined with aspirin; fixed dose combinations are available. Pentoxifylline acts as a competitive non-selective phosphodiesterase inhibitor and thus reduces inflammation. It modifies red blood cell structure to reduce exocytosis, decreases blood viscosity and thus reduces platelet aggregation and thrombus formation.<sup>[26]</sup> Combination with other anti-platelet and anti-fibrinolytic agents enhances its effectiveness.[27-29] The recommended dose of pentoxyfylline is 400 mg thrice daily. Buflomedil hydrochloride, in addition to its anti-platelet effect, is a weak, non-specific calcium channel antagonist and alpha-blocker and is recommended orally at the dose of 150 mg, 3-4 times daily.<sup>[30]</sup> Sarpogrelate hydrochloride, an antagonist of 5-hydroxytryptamine 2A receptor (serotonin), has anti-platelet and vasodilator property and can be used at daily doses of 300 mg orally.<sup>[31]</sup>

#### Systemic anticoagulants

Heparin is used in refractory cases of livedoid vasculopathy as it not only inactivates the coagulation cascade but also decreases blood viscosity and increases fibrinolytic activity. A dose of 5000 U of heparin subcutaneously every 3 days may be enough to control the disease though 12 hourly doses have also been used.<sup>[32]</sup> The best evidence appears to be for low molecular weight heparin due to its effect on multiple stages of thrombin synthesis. Subcutaneous enoxaparin, 1 mg/kg up to twice daily has produced satisfactory results in many patients producing a rapid response with a favorable side effect profile.<sup>[33,34]</sup> Dalteparin and nadroparin are newer alternatives to enoxaparin. Rivaroxaban, a new low molecular weight heparin is a direct inhibitor of factor Xa that was shown to be superior to enoxaparin in thrombo-prophylaxis and can prevent cutaneous ulcerations with the added advantage of oral administration.<sup>[35]</sup> Warfarin is another treatment option but requires to be monitored using international normalized ratio (to be maintained between 2 and 3) because of its effect on vitamin K-dependent factors. It may be helpful in patients with associated factor V Leiden mutation.<sup>[10,36,37]</sup> Other Vitamin K antagonists such as fluindione can also be used and also require monitoring of international normalized ratio which should be maintained between 2.5-3.5.<sup>[38]</sup> A visual analog scale for patient-assessment of pain can be used as an indicator for starting anticoagulant therapy. Patients must be counseled about the risk of bleeding when taking these drugs.

# **Fibrinolytic therapy**

Livedoid vasculopathy is associated with elevated levels of plasminogen activator inhibitor which antagonizes the fibrinolytic pathway. Plasminogen activator inhibitors antagonize tissue plasminogen activator and urokinase-type plasminogen activator leading to a prothrombotic state. Fibrinolysis with recombinant tissue plasminogen activator lyses microvascular thrombi, restores the circulation

Table 9: Antithrombotic drugs used in livedoid vasculopathy			
Drug group	Drug	Dose	Side effects
Anti-platelet agents	Aspirin	75-325 mg 4 times daily	GI bleeding, Reye's syndrome, salicylism (CNS, tinnitus)
	Clopidogrel	75 mg daily	TTP, hemorrhage
	Ticlopidine	250 mg twice daily	Bleeding, renal, hepatic impairment, febrile neutropenia
	Cilostazol	100 mg twice daily	Headache, diarrhea, tachycardia, palpitations
	Abciximab	0.25 mg/kg IV bolus followed by continuous IV infusion of 0.125 $\mu g/kg/min$ for 12 h	Bleeding, thrombocytopenia
	Dipyridamole	25-75 mg OD	Bleeding, dizziness
Anticoagulant drugs	Warfarin	2-5 mg oral/IV OD for 1-2 days, then adjust dose based on INR. Maintenance: 2-10 mg oral/IV OD	Bleeding, pain abdomen, jaundice
	LMW heparin	40 mg SC OD for 6-11 days	Severe hypersensitivity, injection site reactions, increase in liver enzymes
Anti-fibrinolytic agents	tPA	10 mg IV × 14 days	Bleeding, allergic reactions
	Danazol	4 mg/kg/day	Weight gain, acne, steroid-like side effects
	Stanozolol	4 mg/day	Allergic reaction, weight gain, edema, pedal edema

GI: Gastrointestinal, CNS: Central nervous system, TTP: Thrombotic thrombocytopenic purpura, IV: Intravenous, INR: International normalized ratio

and promotes wound healing.<sup>[5]</sup> Intravenous tissue plasminogen activator, is recommended in a dose of 10 mg administered intravenously initially 6 hourly and subsequently once daily for 14 days.<sup>[18,39]</sup> Tissue plasminogen activator therapy may be considered especially in patients who have not responded to multiple conventional therapies. After tissue plasminogen activator therapy, maintenance with antiplatelet or anticoagulant agents has to be continued. Anabolic steroids such as stanozolol and danazol also have potential fibrinolytic activity.<sup>[40,41]</sup> Danazol in low doses (200 mg/day or 4 mg/kg/day) for a short duration of 4-12 weeks has been found to be beneficial.[42-44] The adverse effects include hirsutism, breast atrophy, alopecia, weight gain, edema, hypertension, menstrual disturbances and clitoral hypertrophy.

Details of these antithrombotic drugs have been presented in Table 9.

#### Anti-inflammatory drugs

Colchicine is one of the primary anti-inflammatory drugs found to be beneficial in livedoid vasculopathy. Its anti-inflammatory effects are mediated through neutrophil inhibition. The drug is adminstered orally in doses of 0.5 mg, twice to thrice daily. Dapsone has a similar mechanism of action and is used in oral doses of 50–100 mg/day. Sulfasalazine, 1g 3 times daily orally has been found to improve ulcer healing. The drug exerts its anti-inflammatory effect through its sulfapyridine metabolite and probable inhibition of platelet aggregation by 5-aminosalicylic acid. It may also prevent cytokine release from mononuclear cells, thereby inhibiting platelet aggregation. Doxycycline at a dose of 100 mg twice a day can be used as adjuvant therapy.<sup>[45]</sup> Hydroxychloroquine, up to 0.6 mg/kg/day can also be used.<sup>[46]</sup>

#### Vasodilators

As vasospasm and peripheral vascular endothelial dysfunction are important etiological factors in livedoid vasculopathy, vasodilators such as nifedipine, cilostazol and nicotinic acid are reported to be beneficial as adjuvant therapy.<sup>[47]</sup>

#### **Nutritional supplements**

In cases with reduced methylenetetrahydrofolate reductase levels, additional supplementation of folic acid (5 mg/day), vitamin  $B_6$  (1500 µg/day) and vitamin  $B_{12}$  is indicated.<sup>[8]</sup> Folic acid is required for homocysteine remethylation. Serum folate may be low due to dietary deficiency, heavy alcohol consumption, renal failure and in patients on anti-folate drugs such as methotrexate. Smoking also reduces serum folate concentration by interfering with its absorption. Individuals with methylenetetrahydrofolate reductase 677TT genotype, especially smokers, are recommended to increase folate intake to maintain adequate plasma homocysteine and serum folate levels.<sup>[48]</sup>

#### Immunosuppressive agents

Addition of immunosuppressive drugs to anti-platelet agents and anticoagulants has been found to enhance the efficacy of treatment. Prednisolone, azathioprine and colchicine are used to control disease activity.<sup>[49]</sup> The role of corticosteroids is controversial. In widespread disease, prednisolone has been used in many patients for rapid control of pain and early healing with beneficial results. In this context, the anti-inflammatory action of corticosteroids is probably of greater benefit than its immunosuppressive effect.<sup>[50]</sup> The drug may also act by its antifibrinolytic effect. Corticosteroids are used at the dosage of 0.5–1 mg/kg/day prednisolone equivalent. Cyclophosphamide, 1.5–2.5 mg/kg/dayandazathioprine 2–3 mg/kg/day are other immunosuppressive agents that have been used for livedoid vasculopathy.<sup>[46]</sup>

#### Intravenous immunoglobulin

It acts by inhibiting Fc receptor function in macrophages, T cells and B cells leading to decreased cytokine production. There are various other proposed mechanisms of action that include reduction of immune complex deposition in small vessels, modulation of functional activity of T cells, solubilizing circulating and tissue-bound immune complexes, specific blockade of Fas via anti-Fas antibodies and inhibition of thromboxane synthetase thereby decreasing the vasoconstriction.<sup>[51,52]</sup> When used in the treatment of livedoid vasculopathy, the combined anti-inflammatory and antithrombotic effects of intravenous immunoglobulin contribute to its effectiveness. It has been used as monthly infusions in the dose of  $0.4-2g/kg.^{[53,54]}$ 

#### Hyperbaric oxygen

In hyperbaric oxygen therapy, the person is allowed to breath 100% O<sub>2</sub> under increased atmospheric pressure. This increased pressure enhances tissue oxygenation and microvascular perfusion by stimulating nitric oxide synthesis.<sup>[55]</sup> It also accelerates angiogenesis and fibrinolysis, inhibits collagen formation, accelerates fibroblast proliferation, diminishes tissue re-perfusion injury and has bacteriostatic and bactericidal effects. Growth of granulation tissue is accelerated leading to faster wound healing. Hyberbaric oxygen is administered for 1.5-2 hours, 1-3 times daily.[56,57] Ulcers usually heal in 3-4 weeks making it a reasonably safe, fast and effective treatment option. Psoralen and ultraviolet A (PUVA) therapy may alter the ability of lymphocytes to respond to cytokine production. This therapy also induces release of immunosuppressive factors leading to decreased cell trafficking and altered proportion of lymphocyte subtypes in peripheral blood.<sup>[58,59]</sup> In livedoid vasculopathy, PUVA has been used in an initial dose of ultraviolet A, 4 J/cm<sup>2</sup> increased by 0.5-1 J/cm<sup>2</sup> every week.<sup>[60]</sup>

#### **Miscellaneous**

Ketanserin, an S2 serotonergic receptor blocker, has been reported to be effective in the treatment of livedoid vasculopathy at a dose of 20 mg thrice daily. It prevents the vasoconstrictive effect of serotonin and thereby increases cutaneous blood flow.<sup>[61]</sup> Recently, alprostadil-alpha prostaglandin E1 has been found to be beneficial; the dose is 60  $\mu$ g/day over 3 hours for 5 days, followed by a monthly infusion of 60  $\mu$ g over 3 hours. Rituximab has also been used successfully.<sup>[62]</sup>

# Preventive and supportive measures

Smoking is known to worsen morbidity in patients with livedoid vasculopathy.<sup>[58]</sup> Smoking significantly reduces peripheral blood flow, damages the vascular endothelium and increases the risk of venous thromboembolism.<sup>[63]</sup> In patients with livedoid vasculopathy, it will thus enhance tissue hypoxia and impair healing of ulcers. Smoking cessation is therefore an important preventive measure. Nine to 38% of patients with chronic venous insufficiency may suffer from livedoid vasculopathy. Compression therapy is helpful in the presence of a venous ulcer. It reduces edema and promotes ulcer healing. Avoidance of extreme changes in environmental temperature and topical application of perfusion-promoting formulations are some other preventive measures.

# Financial support and sponsorship

Nil.

#### **Conflicts of interest**

There are no conflicts of interest.

# REFERENCES

- 1. Feldaker M, Hines EA Jr, Kierland RR. Livedo reticularis with summer ulcerations. AMA Arch Derm 1955;72:31-42.
- 2. Bard JW, Winkelmann RK. Livedo vasculitis. Segmental hyalinizing vasculitis of the dermis. Arch Dermatol 1967;96:489-99.
- 3. Fritsch P, Zelger B. Livedo vasculitis. Hautarzt 1995;46:215-24.
- 4. Amato L, Chiarini C, Berti S, Massi D, Fabbri P. Idiopathic atrophie blanche. Skinmed 2006;5:151-4.
- 5. Klein KL, Pittelkow MR. Tissue plasminogen activator for treatment of livedoid vasculitis. Mayo Clin Proc 1992;67:923-33.
- Shankar S, Vasudevan B, Deb P, Langer V, Verma R, Nair V. Livedoid vasculopathy – A vasculitic mimic. Arthritis Rheum 2013;65:791.
- 7. Gibson GE, Li H, Pittelkow MR. Homocysteinemia and livedoid vasculitis. J Am Acad Dermatol 1999;40(2 Pt 1):279-81.
- 8. Meiss F, Marsch WC, Fischer M. Livedoid vasculopathy. The role of hyperhomocysteinemia and its simple therapeutic consequences. Eur J Dermatol 2006;16:159-62.
- 9. Biedermann T, Flaig MJ, Sander CA. Livedoid vasculopathy in a patient with factor V mutation (Leiden). J Cutan Pathol 2000;27:410-2.

- Kavala M, Kocaturk E, Zindanci I, Turkoglu Z, Altintas S. A case of livedoid vasculopathy associated with factor V Leiden mutation: Successful treatment with oral warfarin. J Dermatolog Treat 2008;19:121-3.
- 11. Hairston BR, Davis MD, Pittelkow MR, Ahmed I. Livedoid vasculopathy: Further evidence for procoagulant pathogenesis. Arch Dermatol 2006;142:1413-8.
- Pauer HU, Neesen J, Hinney B. Factor V Leiden and its relevance in patients with recurrent abortions. Am J Obstet Gynecol 1998; 178:129-130.
- Vicente V, González-Conejero R, Rivera J, Corral J. The prothrombin gene variant 20210A in venous and arterial thromboembolism. Haematologica 1999;84:356-62.
- Anavekar NS, Kelly R. Heterozygous prothrombin gene mutation associated with livedoid vasculopathy. Australas J Dermatol 2007;48:120-3.
- 15. Gotlib J, Kohler S, Reicherter P, Oro AE, Zehnder JL. Heterozygous prothrombin G20210A gene mutation in a patient with livedoid vasculitis. Arch Dermatol 2003;139:1081-3.
- Boyvat A, Kundakçi N, Babikir MO, Gürgey E. Livedoid vasculopathy associated with heterozygous protein C deficiency. Br J Dermatol 2000;143:840-2.
- 17. Baccard M, Vignon-Pennamen MD, Janier M, Scrobohaci ML, Dubertret L. Livedo vasculitis with protein C system deficiency. Arch Dermatol 1992;128:1410-1.
- Deng A, Gocke CD, Hess J, Heyman M, Paltiel M, Gaspari A. Livedoid vasculopathy associated with plasminogen activator inhibitor-1 promoter homozygosity (4G/4G) treated successfully with tissue plasminogen activator. Arch Dermatol 2006;142:1466-9.
- Papi M, Didona B, De Pità O, Frezzolini A, Di Giulio S, De Matteis W, et al. Livedo vasculopathy vs small vessel cutaneous vasculitis: Cytokine and platelet P-selectin studies. Arch Dermatol 1998;134:447-52.
- Di Giacomo TB, Hussein TP, Souza DG, Criado PR. Frequency of thrombophilia determinant factors in patients with livedoid vasculopathy and treatment with anticoagulant drugs – A prospective study. J Eur Acad Dermatol Venereol 2010;24:1340-6.
- 21. Atsumi T, Ieko M, Bertolaccini ML, Ichikawa K, Tsutsumi A, Matsuura E, *et al.* Association of autoantibodies against the phosphatidylserine-prothrombin complex with manifestations of the antiphospholipid syndrome and with the presence of lupus anticoagulant. Arthritis Rheum 2000;43:1982-93.
- 22. Kawakami T, Yamazaki M, Mizoguchi M, Soma Y. High titer of anti-phosphatidylserine-prothrombin complex antibodies in patients with cutaneous polyarteritis nodosa. Arthritis Rheum 2007;57:1507-13.
- 23. Yang LJ, Chan HL, Chen SY, Kuan YZ, Chen MJ, Wang CN, *et al.* Atrophie blanche. A clinicopathological study of 27 patients. Changgeng Yi Xue Za Zhi 1991;14:237-45.
- 24. Ibbotson SH, Layton AM, Davies JA, Goodfield MJ. The effect of aspirin on haemostatic activity in the treatment of chronic venous leg ulceration. Br J Dermatol 1995;132:422-6.
- El Khoury J, Taher A, Kurban M, Kibbi AG, Abbas O. Livedoid vasculopathy associated with sickle cell trait: Significant improvement on aspirin treatment. Int Wound J 2012;9:344-7.
- 26. Sams WM Jr. Livedo vasculitis. Therapy with pentoxifylline. Arch Dermatol 1988;124:684-7.
- 27. Sauer GC. Pentoxifylline (Trental) therapy for the vasculitis of atrophie blanche. Arch Dermatol 1986;122:380-1.
- 28. Ely H, Bard JW. Therapy of livedo vasculitis with pentoxifylline. Cutis 1988;42:448-53.
- 29. Zecevic RD. Livedo vasculitis. Vojnosanit Pregl 2001;58:263-6.
- Drucker CR, Duncan WC. Antiplatelet therapy in atrophie blanche and livedo vasculitis. J Am Acad Dermatol 1982;7:359-63.
- 31. Antunes J, Filipe P, André M, Fraga A, Miltenyi G, Marques Gomes M. Livedoid vasculopathy associated with

plasminogen activator inhibitor-1 promoter homozygosity (4G/4G) and prothrombin G20210A heterozygosity: Response to t-PA therapy. Acta Derm Venereol 2010;90:91-2.

- 32. Jetton RL, Lazarus GS. Minidose heparin therapy for vasculitis of atrophie blanche. J Am Acad Dermatol 1983;8:23-6.
- 33. Guinier MC, Gauthier O, Chatelan M, Lemoing M, Boisseau MR. Low-molecular-weight heparin in leg ulcers due to microangiopathy Results with curative doses in nineteen patients. Semaine Des Hopitaux 1996;72:231-6.
- Hairston BR, Davis MD, Gibson LE, Drage LA. Treatment of livedoid vasculopathy with low-molecular-weight heparin: Report of 2 cases. Arch Dermatol 2003;139:987-90.
- 35. Kerk N, Drabik A, Luger TA, Schneider SW, Goerge T. Rivaroxaban prevents painful cutaneous infarctions in livedoid vasculopathy. Br J Dermatol 2013;168:898-9.
- Browning CE, Callen JP. Warfarin therapy for livedoid vasculopathy associated with cryofibrinogenemia and hyperhomocysteinemia. Arch Dermatol 2006;142:75-8.
- Davis MD, Wysokinski WE. Ulcerations caused by livedoid vasculopathy associated with a prothrombotic state: Response to warfarin. J Am Acad Dermatol 2008;58:512-5.
- Francès C, Barete S. Difficult management of livedoid vasculopathy. Arch Dermatol 2004;140:1011.
- Agirbasli M, Eren M, Eren F, Murphy SB, Serdar ZA, Seckin D, et al. Enhanced functional stability of plasminogen activator inhibitor-1 in patients with livedoid vasculopathy. J Thromb Thrombolysis 2011;32:59-63.
- 40. Rizzo SC, Grignani G, Gamba G, Nalli G. Fibrinolysis induced by danazol. Blut 1986;53:351-2.
- 41. Shigekiyo T, Tomonari A, Uno Y, Kishi Y. Danazol therapy in hypoplasminogenemia. Thromb Haemost 1992;68:233-4.
- 42. Hsiao GH, Chiu HC. Livedoid vasculitis. Response to low-dose danazol. Arch Dermatol 1996;132:749-51.
- Hsiao GH, Chiu HC. Low-dose danazol in the treatment of livedoid vasculitis. Dermatology 1997;194:251-5.
- Wakelin SH, Ellis JP, Black MM. Livedoid vasculitis with anticardiolipin antibodies: Improvement with danazol. Br J Dermatol 1998;139:935-7.
- 45. Keller MS, Lee J, Webster GF Livedoid thrombotic vasculopathy responding to doxycycline therapy. J Clin Aesthet Dermatol 2008;1:22-4.
- 46. Gan EY, Tang MB, Tan SH, Chua SH, Tan AW. A ten-year retrospective study on livedo vasculopathy in Asian patients. Ann Acad Med Singapore 2012;41:400-6.
- Purcell SM, Hayes TJ. Nifedipine treatment of idiopathic atrophie blanche. J Am Acad Dermatol 1986;14 (5 Pt 1):851-4
- 48. Anderson CA, Beresford SA, McLerran D, Lampe JW, Deeb S, Feng Z, Motulsky AG. Response of serum and red blood cell folate concentrations to folic acid supplementation depends on methylenetetrahydrofolate reductase C677T genotype: Results from a crossover trial. Mol Nutr Food Res 2013;57:637-44.
- Lee SS, Ang P, Tan SH. Clinical profile and treatment outcome of livedoid vasculitis: A case series. Ann Acad Med Singapore 2003;32:835-9.
- 50. Marzano AV, Vanotti M, Alessi E. Widespread livedoid vasculopathy. Acta Derm Venereol 2003;83:457-60.
- Ravat FE, Evans AV, Russell-Jones R. Response of livedoid vasculitis to intravenous immunoglobulin. Br J Dermatol 2002;147:166-9.
- 52. Oravec S, Ronda N, Carayon A, Milliez J, Kazatchkine MD, Hornych A. Normal human polyspecific immunoglobulin G (intravenous immunoglobulin) modulates endothelial cell function *in vitro*. Nephrol Dial Transplant 1995;10:796-800.
- 53. Amital H, Levy Y, Shoenfeld Y. Use of intravenous immunoglobulin in livedo vasculitis. Clin Exp Rheumatol 2000;18:404-6.
- 54. Kreuter A, Gambichler T, Breuckmann F, Bechara FG, Rotterdam S, Stücker M, *et al.* Pulsed intravenous immunoglobulin therapy in livedoid vasculitis: An open trial evaluating 9 consecutive patients. J Am Acad Dermatol 2004;51:574-9.

- 55. Fernandes TD. Hyperbaric medicine. Acta Med Port 2009;22:323-34.
- 56. Yang CH, Ho HC, Chan YS, Liou LB, Hong HS, Yang LC. Intractable livedoid vasculopathy successfully treated with hyperbaric oxygen. Br J Dermatol 2003;149:647-52.
- Juan WH, Chan YS, Lee JC, Yang LC, Hong HS, Yang CH. Livedoid vasculopathy: Long-term follow-up results following hyperbaric oxygen therapy. Br J Dermatol 2006;154:251-5.
- Choi HJ, Hann SK. Livedo reticularis and livedoid vasculitis responding to PUVA therapy. J Am Acad Dermatol 1999;40 (2 Pt 1):204-7.
- 59. Lee JH, Choi HJ, Kim SM, Hann SK, Park YK. Livedoid vasculitis responding to PUVA therapy. Int J Dermatol 2001;40:153-7.
- 60. Tuchinda C, Leenutaphong V, Sudtim S, Lim HW. Refractory livedoid vasculitis responding to PUVA: A report of four cases. Photodermatol Photoimmunol Photomed 2005;21:154-6.
- Rustin MH, Bunker CB, Dowd PM. Chronic leg ulceration with livedoid vasculitis, and response to oral ketanserin. Br J Dermatol 1989;120:101-5.
- 62. Zeni P, Finger E, Scheinberg MA. Successful use of rituximab in a patient with recalcitrant livedoid vasculopathy. Ann Rheum Dis 2008;67:1055-6.
- 63. Hansson PO, Eriksson H, Welin L, Svärdsudd K, Wilhelmsen L. Smoking and abdominal obesity: Risk factors for venous thromboembolism among middle-aged men: "The study of men born in 1913". Arch Intern Med 1999;159:1886-90.