Indian Journal of Dermatology, Venereology & Leprology

Journal indexed with SCI-E, PubMed, and EMBASE

S

Vol 74 Issue 2 Mar-Apr 2008 C O N T E	N T
EDITORIAL	
Management of autoimmune urticaria Arun C. Inamadar, Aparna Palit	89
VIEW POINT	
Cosmetic dermatology versus cosmetology: A misnomer in need of urgent correction Shyam B. Verma, Zoe D. Draelos	92
REVIEW ARTICLE Psoriasiform dermatoses Virendra N. Sehgal, Sunil Dogra, Govind Srivastava, Ashok K. Aggarwal	94
ORIGINAL ARTICLES	
A study of allergen-specific IgE antibodies in Indian patients of atopic dermatitis V. K. Somani	100
Chronic idiopathic urticaria: Comparison of clinical features with positive autologous serum skin test George Mamatha, C. Balachandran, Prabhu Smitha	105
Autologous serum therapy in chronic urticaria: Old wine in a new bottle A. K. Bajaj, Abir Saraswat, Amitabh Upadhyay, Rajetha Damisetty, Sandipan Dhar	109
Use of patch testing for identifying allergen causing chronic urticaria Ashimav Deb Sharma	114
Vitiligoid lichen sclerosus: A reappraisal Venkat Ratnam Attili, Sasi Kiran Attili	118

CONTENTS (Contd.)

BRIEF REPORTS

Activated charcoal and baking soda to reduce odor associated with extensive blistering disorders Arun Chakravarthi, C. R. Srinivas, Anil C. Mathew.....

Nevus of Ota: A series of 15 cases Shanmuga Sekar, Maria Kuruvila, Harsha S. Pai.....



122

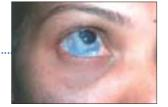

125

CASE REPORTS

Hand, foot and mouth disease in Nagpur Vikrant A. Saoji.....

Non-familial multiple keratoacanthomas in a 70 year-old long-term non-progressor HIV-seropositive man Hemanta Kumar Kar, Sunil T. Sabhnani, R. K. Gautam, P. K. Sharma, Kalpana Solanki, Meenakshi Bhardwaj.....

Late onset isotretinoin resistant acne conglobata in a patient with acromegaly Kapil Jain, V. K. Jain, Kamal Aggarwal, Anu Bansal.....

Familial dyskeratotic comedones M. Sendhil Kumaran, Divya Appachu, Elizabeth Jayaseelan......

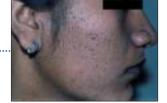

139

133

136

142

CONTENTS (Contd.)

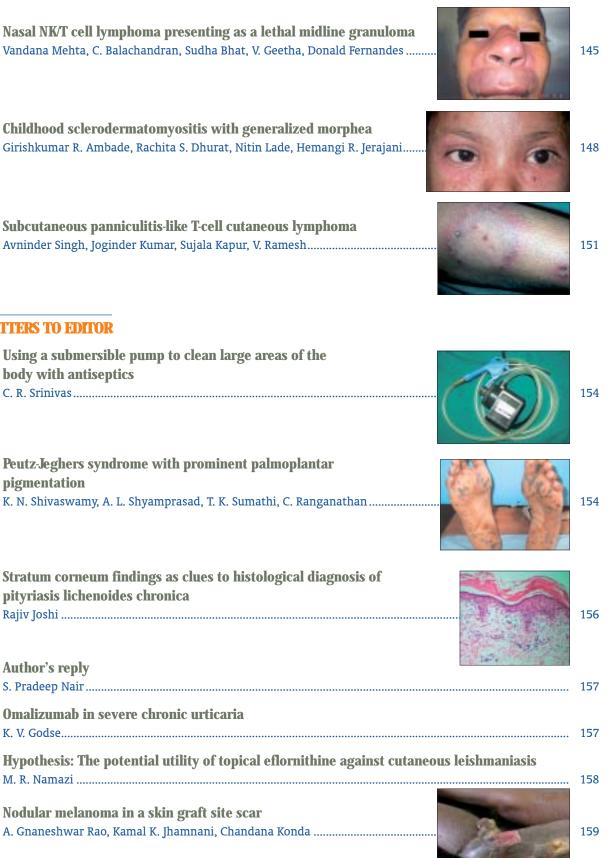

LETTERS TO EDITOR

Author's reply

body with antiseptics C. R. Srinivas **Peutz-Jeghers syndrome with prominent palmoplantar** pigmentation

K. N. Shivaswamy, A. L. Shyamprasad, T. K. Sumathi, C. Ranganathan

CONTENTS (Contd.)

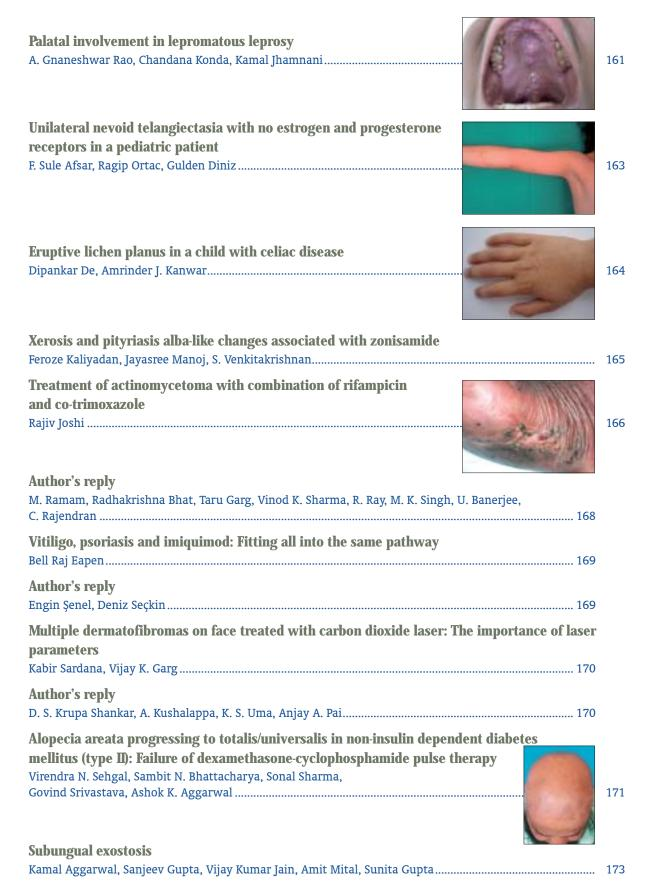

	CONTENTS	(Contd.)
Clinicohistopathological correlation of leprosy Amrish N. Pandya, Hemali J. Tailor		174
RESIDENT'S PAGE		
Dermatographism Dipti Bhute, Bhavana Doshi, Sushil Pande, Sunanda Mahajan, Vidya Kharkar		177
FOCUS		
Mycophenolate mofetil Amar Surjushe, D. G. Saple		180
QUIZ		
Multiple papules on the vulva G. Raghu Rama Rao, R. Radha Rani, A. Amareswar, P. V. Krishnam Raju, P. Raja Kumari, Y. Hari Kishan Kumar		185
EIDVL	and a second second second	
Net Study Oral isotretinoin is as effective as a combination of oral isotretinoin and t agents in nodulocystic acne Rajeev Dhir, Neetu P. Gehi, Reetu Agarwal, Yuvraj E. More	•	187
Net Case		
Cutaneous diphtheria masquerading as a sexually transmitted disease T. P. Vetrichevvel, Gajanan A. Pise, Kishan Kumar Agrawal, Devinder Mohan Thappa		187
Net Letters		
Patch test in Behcet's disease Ülker Gül, Müzeyyen Gönül, Seray Külcü Çakmak, Arzu Kılıç		187
Cerebriform elephantiasis of the vulva following tuberculous		
lymphadenitis Surajit Nayak, Basanti Acharjya, Basanti Devi, Satyadarshi Pattnaik, Manoj Kumar Patra		188
Net Quiz	and the state	
Vesicles on the tongue Saurabh Agarwal, Krishna Gopal, Binay Kumar		188

The copies of the journal to members of the association are sent by ordinary post. The editorial board, association or publisher will not be responsible for non-receipt of copies. If any of the members wish to receive the copies by registered post or courier, kindly contact the journal's / publisher's office. If a copy returns due to incomplete, incorrect or changed address of a member on two consecutive occasions, the names of such members will be deleted from the mailing list of the journal. Providing complete, correct and up-to-date address is the responsibility of the members. Copies are sent to subscribers and members directly from the publisher's address; it is illegal to acquire copies from any other source. If a copy is received for personal use as a member of the association/society, one cannot resale or give-away the copy for commercial or library use.

Non-familial multiple keratoacanthomas in a 70 year-old long-term non-progressor HIV-seropositive man

Hemanta Kumar Kar, Sunil T. Sabhnani, R. K. Gautam, P. K. Sharma, Kalpana Solanki, Meenakshi Bhardwaj¹

Department of Dermatology and Venerology, ¹Department of Pathology, Dr. RML Hospital, New Delhi, India

Address for correspondence: Dr. Hemanta Kumar Kar, D-II/A-71, South Moti Bagh, New Delhi-110 021, India. E-mail: hkkar_2000@yahoo.com

ABSTRACT

We describe here multiple keratoacanthomas in an Human Immunodeficiency Virus (HIV)-seropositive 70 year-old man. The patient had multiple epithelial tumors of the skin showing rapid growth, histopathological features of a keratoacanthoma and a conspicuous tendency toward spontaneous remission. A diagnosis of nonfamilial multiple keratoacanthoma was established. The patient had a CD4 count of 633 cells/µL. The HIV disease in our patient was of a nonprogressive nature with CCR5-positive T cells.

Key Words: HIV infection, Multiple keratoacanthoma, Non-familial type

INTRODUCTION

Keratoacanthoma is an epithelial tumor of the skin characterized by rapid growth, histopathology similar to that of squamous cell carcinoma and a tendency towards spontaneous remission.^[1] Keratoacanthomas have been noted in patients with immunosuppression but rarely in the HIV-infected.^[2] We report here a case of non-familial multiple keratoacanthomas in a 70 year-old, long-term non-progressor, HIV-seropositive male patient.

CASE REPORT

A 70 year-old male presented with a few pinhead-sized, itchy, papular lesions on his left wrist and the adjoining forearm. Within a week, similar lesions appeared elsewhere. These lesions increased in size over three weeks to form nodules of variable sizes (1-1.5 cm). Sexual history of the patient revealed exposure to multiple extramarital sexual contacts with female sex workers while working in Mumbai from 1958 to 1968 at his age of 28 to 38 years. There was no history of any blood transfusion, surgery, fever, diarrhea, loss of weight, joint pains or drug reaction or any other systemic disease including diabetes. The patient was a chain smoker for the last 25 years. He denied

any history of skin diseases or sexually transmitted infections in the past. There was no history of similar lesions observed in his parents or siblings. The patient's HIV status was noticed two years ago only after the death of his wife (HIV status unknown). The patient's children had died young at ages below five years; hence, no information was available about their HIV status.

On examination, the patient looked healthy for his age and had no pallor. There was clubbing of the fingernails. He had bilateral 2-3 cm-in size, soft, nontender, mobile, discrete inguinal lymph nodes. Cutaneous examination revealed multiple skin-colored and a few pigmented papules and nodules of various sizes on the dorsal aspect of both hands, the extensor aspect of the left forearm, the medial side of both legs, on the left foot and upper back [Figures 1 and 2]. Some of the lesions on the left leg had central crusting while the lesions on the forearm, both legs and the back showed umbilication. The papules and nodules on the left leg showed grouping and Köbner's phenomenon [Figure 1].

Investigations revealed normal complete hemogram, liver and kidney function tests and blood sugar levels; VDRL was nonreactive. Anti-HIV-1 antibodies were detected by using both ELISA and Western Blot. Rapid test for CCR5 cell surface

How to cite this article: Kar HK, Sabhnani ST, Gautam RK, Sharma PK, Solanki K, Bhardwaj M. Non-familial multiple keratoacanthomas in a 70 year-old long-term non-progressor HIV-seropositive man. Indian J Dermatol Venereol Leprol 2008;74:136-8. Received: January, 2007. Accepted: July, 2007. Source of Support: Nil. Conflict of Interest: Nil.

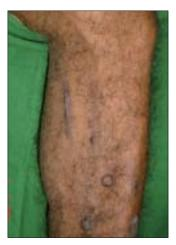

Figure 1: Multiple keratoacanthomas over leg with koebner phenomenon

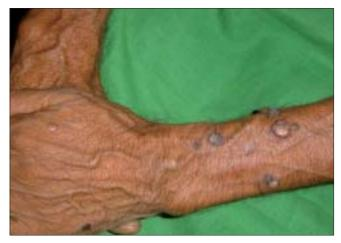

Figure 2: Multiple Keratoacanthomas at the time of admission over forearm and hand

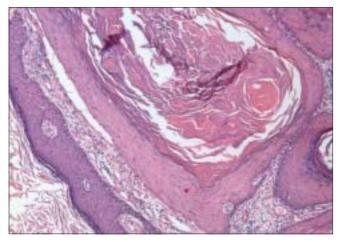

Figure 3: Keratin-fi lled crater with irregular epidermal proliferation extending into the dermis (H and E, 40X)

marker was positive in lymphocytes using flow cytometry (conducted at the National Institute of Immunology, New Delhi). The CD4 count was 633 cells/ μ L, CD8: 1568 cells μ L, CD₂: 2271 cells/ μ L, CD₄:CD8 = 0.40. Mantoux test was

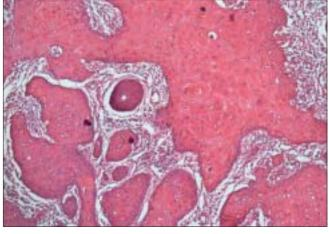

Figure 4: Epidermal proliferation showing glassy cytoplasm (H and E, 100X)

positive (13 mm \times 14 mm) and sputum for acid-fast bacilli tested negative on three occasions. The X-ray chest (PA view), ultrasound (abdomen and pelvis) and sigmoidoscopy were normal.

The histopathological evaluation from one of the nodules showed an acanthotic epidermis with irregular elongations of the rete ridges. There was irregular epithelial proliferation in the islands of stratified squamous epithelium with glassy cytoplasm [Figures 3-4]. Individual cell keratinization was also observed. The dermis showed the presence of a chronic inflammatory infiltrate. There was no human papilloma virus (HPV) DNA in the skin tissue samples analyzed by means of the polymerase chain reaction (PCR) technique.

During the patient's stay in the wards, there were fresh crops of similar lesions followed by resolution. However, some of the bigger lesions were treated with cryotherapy using liquid nitrogen for quicker resolution. In the next two months' follow-up period after discharge from the hospital, there was almost complete resolution of all lesions.

DISCUSSION

Keratoacanthoma commonly occurs in the elderly as a solitary lesion; however, occasionally, there are several lesions growing rapidly within a few weeks.^[2] The lesions usually measure 1-2.5 cm and three clinical stages have been described: proliferative, mature and resolving.^[2] There are two variants of multiple keratoacanthoma: the selfhealing epitheliomas (Ferguson-Smith) type and the eruptive Grzybowski type. Both variants are rare. The Ferguson-Smith type is a familial form, which affects both sexes with equal severity. Most cases develop during childhood and adolescence and are characterized by the appearance of multiple, sometimes hundreds of keratoacanthomas. This disorder is inherited in an autosomal dominant form and has been described only in a few Scottish families. The eruptive Grzybowski type is characterized by tiny (2-3 mm diameter) and numerous follicular keratotic papules disseminated all over the body including the oral mucosa. In our case, the lesions clinically and histopathologically resembled solitary keratoacanthoma although they were multiple. In our patient, lesions of all three stages were observed during his continuous four months' stay indoors.

Graells *et al.* reported a case of Muir-Torré syndrome in an HIV-positive male, who presented with a solitary keratoacanthoma and multiple sebaceous adenomas without any visceral neoplasm.^[3] Our patient with multiple keratoacanthomas was evaluated for the presence of the typical traits of Muir-Torré syndrome but there was no cutaneous sebaceous tumor or any other carcinoma of the Gl tract, lung and genitourinary tract.

Keratoacanthomas have also been reported in immunosuppresed patients after bone marrow transplantation cyclosporine treatment or infection with HIV, thus suggesting that immunosuppression may play an etiologic role in some cases.^[2-4] Payne et al. reported two homosexual HIV-positive men with solitary keratoacanthoma, one preceded an epidermal cyst on the cheek while the chest was affected in the other patient.^[4] Studies by Payne et al. and others showed an association of keratoacanthoma with human papilloma virus (HPV) 25, HPV-19 and HPV-48 in lesions arising in HIVinfected patients.^[4-5] By the use of PCR, cutaneous HPV DNA was detected in only 51% (37/72) of the keratoacanthomas.^[5] In our case, the isolation and typing of HPV by PCR revealed a negative result, which was in corroboration with study by Lus et al.^[6] who did not find any association between known HPV types and keratoacanthoma.

The atypical features in our case were multiple keratoacanthomas occurring in crops for a few months and the prolonged asymptomatic phase of the HIV disease itself. The patient possibly acquired HIV infection thirty-five years ago and was still asymptomatic and disease-free but for the appearance of multiple keratoacanthomas. The present CD4 count was 633 cells/ μ L. Our case can be labeled as a long-term nonprogressor case. The lack of HIV disease progression has been explained in some by a defect in the virus, in others by any of a variety of host factors including recognized and as yet unrecognized genetic factors and in yet others by a combination of both. Several genetic mutations have been demonstrated to result in a delay in

the progression of HIV disease. They include heterozygosity for CCR5- Δ 32 deletion, heterozygosity for CCR2-641 mutation, homozygosity for the SDF1-3'A mutation and heterozygosity for the RANTES-28G mutation.^[7] Peripheral lymphocytes from our patient tested positive for CCR5 cell surface markers and thus, we excluded one of the genetic factors of nonprogression.

It is difficult to ascertain the cause and association of HIV and multiple keratoacanthoma in the absence of HPV infection, significant immunosuppression due to HIV infection (nonprogressive) and Muir-Torre syndrome as in this case. It is possible that HIV infection could have influenced the appearance of keratoacanthomas over several months. To the best of our knowledge, this is the first case of an association of HIV infection with multiple keratoacanthomas.

ACKNOWLEDGMENT

The authors gratefully acknowledge Dr. Jameel Shahid, group leader, Virology group, National Institute of Immunology, New Delhi for his contribution in the determination of CCR5 on the lymphocytes and for ongoing studies factors for the nonprogression of HIV disease.

REFERENCES

- MacKie RM, Quinn AG. Non-melanoma skin cancer and other epidermal skin tumors. *In*: Burns T, Breathnach S, Cox N, Griffiths C, *et al.* editors. Rook's textbook of dermatology, 7th ed, Oxford: Blackwell Publishing; 2004. p. 36.45.
- Cerroni L, Kerl H. Keratoacanthoma. *In*: Freedberg IM, Eisen AZ, Austen KF, Goldsmith LA, Katz SI, editors. Fitzpatrick's dermatology in general medicine, 6th ed. New York: McGraw Hill; 2003. p. 762-3.
- 3. Graells J, Marcoval M, Badell A, Notario J, Fulladosa X. Muir-Torré syndrome in a patient with acquired immunodeficiency syndrome. Br J Dermatol 1996;135:159-61.
- 4. Payne D, Newman C, Trying S. Human papillomavirus DNA in nonanogenital keratoacanthoma and squamous cell carcinoma of patients with HIV infection. J Am Acad Dermatol 1995;33:1047-9.
- 5. Forslund O, DeAngelis PM, Beigi M, Schjolberg AR, Clausen OP. Identification of human papillomavirus in keratoacanthomas. J Cutan Pathol 2003;30:423-9.
- 6. Lu S, Syrjanen SL, Havu VK, Syrjanen S. Known HPV types have no association with keratoacanthomas. Arch Dermatol Res 1996;288:129-32.
- Anthony S, Fauci H, Lane C. Human immunodeficiency virus (HIV) disease: AIDS and related disorders. *In*: Braunwald, Fauci, Kasper, Hauser, Longo, Jameson, editors. Harrison's principles of clinical medicine, 15th ed, New York: McGrawHill; 2003. p. 1865.