Indian Journal of

Dermatology, Venereology & Leprology

Vol 74 | Issue 1 | Jan-Feb 2008

The Indian Journal of Dermatology, Venereology and Leprology (IJDVL)

is a bimonthly publication of the Indian Association of Dermatologists, Venereologists and Leprologists (IADVL) and is published for IADVL by Medknow Publications.

The Journal is indexed/listed with Science Citation Index Expanded, PUBMED, EMBASE, Bioline International, CAB Abstracts, Global Health, DOAJ, Health and Wellness Research Center, SCOPUS, Health Reference Center Academic, InfoTrac One File, Expanded Academic ASAP, NIWI, INIST, Uncover, JADE (Journal Article Database), IndMed, Indian Science Abstract's and PubList.

All the rights are reserved. Apart from any fair dealing for the purposes of research or private study, or criticism or review, no part of the publication can be reproduced, stored, or transmitted, in any form or by any means, without the prior permission of the Editor, IJDVL.

The information and opinions presented in the Journal reflect the views of the authors and not of the IJDVL or its Editorial Board or the IADVL. Publication does not constitute endorsement by the journal.

The IJDVL and/or its publisher cannot be held responsible for errors or for any consequences arising from the use of the information contained in this journal. The appearance of advertising or product information in the various sections in the journal does not constitute an endorsement or approval by the journal and/or its publisher of the quality or value of the said product or of claims made for it by its manufacturer.

The journal is published and distributed by Medknow Publications. Copies are sent to subscribers directly from the publisher's address. It is illegal to acquire copies from any other source. If a copy is received for personal use as a member of the association/society, one can not resale or give-away the copy for commercial or library use.

The Journal is printed on acid free paper.

EDITOR

Uday Khopkar

ASSOCIATE EDITORS

Ameet Valia

Sangeeta Amladi

ASSISTANT EDITORS

K. C. Nischal

Sushil Pande

Vishalakshi Viswanath

EDITORIAL BOARD

Chetan Oberai (Ex-officio) Arun Inamdar Binod Khaitan D. A. Satish D. M. Thappa H. R. Jerajani Koushik Lahiri (Ex-officio) Joseph Sundharam Kanthraj GR M. Ramam Manas Chatterjee Rajeev Sharma Sandipan Dhar

Sanjeev Handa S. L. Wadhwa Sharad Mutalik Shruthakirti Shenoi Susmit Haldar Venkatram Mysore

EDITORIAL ADVISORY BOARD

Aditya Gupta, Canada C. R. Srinivas, India Celia Moss, UK Giam Yoke Chin, Singapore Gurmohan Singh, India Howard Libman, USA J. S. Pasricha, India

gapore R. G. Valia, India
n, India Robert A. Schwartz, USA
n, USA Robin Graham-Brown, UK
v. N. Sehgal, India

Rodney Sinclair, Australia

STATISTICAL EDITOR

S. R. Suryawanshi

OMBUDSMAN

Jag Bhawan, USA

John McGrath, UK

K. Pavithran, India

A. K. Bajaj

IADVL NATIONAL EXECUTIVE 2006 - 2007

President

Chetan M. Oberai

Immediate Past President Suresh Joshipura President (Elect)
S. Sacchidanand

Vice-Presidents

Amrinder Jit Kanwar Secretary Dilip Shah

Treasurer

Ariiit Coord

Koushik Lahiri

Arijit Coondoo

Jt. Secretaries

Rakesh Bansal Manas Chatterjee

EDITORIAL OFFICE

Dr. Uday Khopkar

Editor, IJDVL, Department of Dermatology, 117, 1st Floor, Old OPD Building, K.E.M. Hospital, Parel, Mumbai - 400012, India. E-mail: editor@ijdvl.com

Published for IADVL by

MEDKNOW PUBLICATIONS

A-109, Kanara Business Centre, Off Link Road, Ghatkopar (E), Mumbai - 400075, India. Tel: 91-22-6649 1818 / 1816 Website: www.medknow.com

> www.ijdvl.com www.journalonweb.com/ijdvl www.bioline.org.br/dv

Indian Journal of

Dermatology, Venereology & Leprology

Journal indexed with SCI-E, PubMed, and EMBASE

Vol 74 | Issue 1 | Jan-Feb 2008

C O N T E N T S

C U N I E I	N I
EDITORIAL REPORT - 2007	
IDVL gets into the Science Citation Index Expanded! Uday Khopkar	1
EDITORIAL	
Registration and reporting of clinical trials Uday Khopkar, Sushil Pande	2
SPECIALTY INTERFACE	
Preventing steroid induced osteoporosis Jyotsna Oak	5
REVIEW ARTICLE	
Molecular diagnostics in genodermatoses - simplified Ravi N. Hiremagalore, Nagendrachary Nizamabad, Vijayaraghavan Kamasamudram	8
ORIGINAL ARTICLES	
A clinicoepidemiological study of polymorphic light eruption Lata Sharma, A. Basnet	15
A clinico-epidemiological study of PLE was done for a period of one year to include 220 cases of PLE of skin type between IV and VI. The manifestation of PLE was most common in house wives on sun exposed areas. Most of the patients of PLE presented with mild symptoms and rash around neck, lower forearms and arms which was aggravated on exposure to sunlight. PLE was more prevalent in the months of March and September and the disease was recurrent in 31.36% of cases.	
Comparative study of efficacy and safety of hydroxychloroquine and chloroquine in polymorp light eruption: A randomized, double-blind, multicentric study Anil Pareek, Uday Khopkar, S. Sacchidanand, Nitin Chandurkar, Geeta S. Naik	hic 18
In a double-blind randomized, comparative multicentric study evaluating efficacy of antimalarials in polymorphic light eruption, a total of 117 patients of PLE were randomized to receive hydroxychloroquine and chloroquine tablets for a period of 2 months (initial twice daily dose was reduced to once daily after 1 month). A significant	

light eruption, a total of 117 patients of PLE were randomized to receive hydroxychloroquine and chloroquine tablets for a period of 2 months (initial twice daily dose was reduced to once daily after 1 month). A significant reduction in severity scores for burning, itching, and erythema was observed in patients treated with hydroxychloroquine as compared to chloroquine. Hydroxychloroquine was found to be a safe antimalarial in the dosage studied with lesser risk of ocular toxicity.

Many faces of cutaneous leishmaniasis

Arfan Ul Bari, Simeen Ber Rahman

Symptomatic cutaneous leishmaniasis is diverse in its presentation and outcome in a tropical country like Pakistan where the disease is endemic. The study describes the clinical profile and atypical presentations in 41 cases among 718

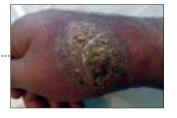

patients of cutaneous leishmaniasis. Extremity was the most common site of involvement and lupoid cutaneous leishmaniasis was the most common atypical form observed. Authors suggest that clustering of atypical cases in a geographically restricted region could possibly be due to emergence of a new parasite strain.

Forehead plaque: A cutaneous marker of CNS involvement in tuberous sclerosis

- G. Raghu Rama Rao, P. V. Krishna Rao, K. V. T. Gopal, Y. Hari Kishan Kumar,
- B. V. Ramachandra

In a retrospective study of 15 patients of tuberous sclerosis, eight patients had central nervous system involvement. Among these 8 cases, 7 cases had forehead plaque. This small study suggests that presence of forehead plaque is significantly associated with CNS involvement.

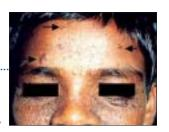

28

23

BRIEF REPORTS

Ligand-binding prediction for ErbB2, a key molecule in the pathogenesis of leprosy

Viroj Wiwanitkit.....

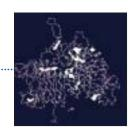

32

SCORTEN: Does it need modification?

Col. S. S. Vaishampayan, Col. A. L. Das, Col. R. Verma

35

CASE REPORTS

Universal acquired melanosis (Carbon baby)

P. K. Kaviarasan, P. V. S. Prasad, J. M. Joe, N. Nandana, P. Viswanathan.....

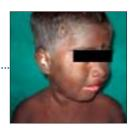

38

Adult onset, hypopigmented solitary mastocytoma: Report of two cases

D. Pandhi, A. Singal, S. Aggarwal.....

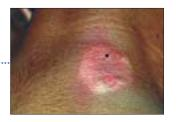

41

Incidental finding of skin deposits of corticosteroids without associated granulomatous inflammation: Report of three cases Rajiv Joshi 44 Erythromelanosis follicularis faciei et colli: Relationship with keratosis pilaris M. Augustine, E. Jayaseelan.... 47 Naxos disease: A rare occurrence of cardiomyopathy with woolly hair and palmoplantar keratoderma R. Rai, B. Ramachandran, V. S. Sundaram, G. Rajendren, C. R. Srinivas...... 50 Granular parakeratosis presenting with facial keratotic papules R. Joshi, A. Taneja 53 Adult cutaneous myofibroma V. Patel, V. Kharkar, U. Khopkar 56 LETTERS TO THE EDITOR Extragenital lichen sclerosus of childhood presenting as erythematous patches N. G. Stavrianeas, A. C. Katoulis, A. I. Kanelleas, E. Bozi, E. Toumbis-Ioannou... 59

Leukocytoclastic vasculitis during pegylated interferon and ribavirin treatment of hepatitis C virus infection

Esra Adisen, Murat Dizbay, Kenan Hize, Nilsel İlter......

60

Poland's syndrome	
Saurabh Agarwal, Ajay Arya	62
Hereditary leiomyomatosis with renal cell carcinoma Sachin S. Soni, Swarnalata Gowrishankar, Gopal Kishan Adikey, Anuradha S. Raman	63
Infantile onset of Cockayne syndrome in two siblings Prerna Batra, Abhijeet Saha, Ashok Kumar	65
Multiple xanthogranulomas in an adult Surajit Nayak, Basanti Acharjya, Basanti Devi, Manoj Kumar Patra	67
Bullous pyoderma gangrenosum associated with ulcerative colitis Naik Chandra Lal, Singh Gurcharan, Kumar Lekshman, Lokanatha K	68
Sporotrichoid pattern of malignant melanoma Ranjan C. Rawal, Kanu Mangla	70
Acitretin for Papillon-Lefèvre syndrome in a five-year-old girl Didem Didar Balci, Gamze Serarslan, Ozlem Sangun, Seydo Homan	71
Bilateral Becker's nevi Ramesh Bansal, Rajeev Sen	73
Madarosis: A dermatological marker	
Silonie Sachdeva, Pawan Prasher	74

FOCUS

	Botulinum toxin Preeti Savardekar	77
E	IIDVL	
	Net Studies	
	A study of oxidative stress in paucibacillary and multibacillary leprosy P. Jyothi, Najeeba Riyaz, G. Nandakumar, M. P. Binitha	80
	Clinical study of cutaneous drug eruptions in 200 patients M. Patel Raksha, Y. S. Marfatia.	80
	Net case Porokeratosis confined to the genital area: A report of three cases Sujata Sengupta, Jayanta Kumar Das, Asok Gangopadhyay	80
	Net Letters Camisa disease: A rare variant of Vohwinkel's syndrome T. S. Rajashekar, Gurcharan Singh, Chandra Naik, L. Rajendra Okade	81
	Cross reaction between two azoles used for different indications Arika Bansal, Rashmi Kumari, M. Ramam	81
	Net Quiz Asymptomatic erythematous plaque on eyelid Neeraj Srivastava, Lakhan Singh Solanki, Sanjay Singh	82
Q	A bluish nodule on the arm Ragunatha S., Arun C. Inamadar, Vamseedhar Annam, B. R. Yelikar	83

REFEREE INDEX-2007

INSTRUCTIONS FOR AUTHORS

The copies of the journal to members of the association are sent by ordinary post. The editorial board, association or publisher will not be responsible for non-receipt of copies. If any of the members wish to receive the copies by registered post or courier, kindly contact the journal's / publisher's office. If a copy returns due to incomplete, incorrect or changed address of a member on two consecutive occasions, the names of such members will be deleted from the mailing list of the journal. Providing complete, correct and up-to-date address is the responsibility of the members. Copies are sent to subscribers and members directly from the publisher's address; it is illegal to acquire copies from any other source. If a copy is received for personal use as a member of the association/society, one cannot resale or give-away the copy for commercial or library use.

Leukocytoclastic vasculitis during pegylated interferon and ribavirin treatment of hepatitis C virus infection

Sir,

Chronic hepatitis C virus (HCV) infection is one of the main causes of liver disease in the world. Based on several clinical trials, pegylated interferon (peg-IFN) plus ribavirin

(RIB) given for 24 or 48 weeks is now established as the standard therapy in chronic HCV infection.^[1] However, side-effects are common and sometimes serious, leading to discontinuation of treatment. Compared with IFN alone, peg-IFN/RIB combination treatment is associated with a higher incidence of cutaneous side-effects.^[1] Herein we report a woman who developed leukocytoclastic vasculitis (LCV) during peg-IFN and RIB treatment of HCV infection. To our knowledge, new onset LCV in HCV patients taking this combination has not been described so far.

A 57-year-old woman was diagnosed of chronic HCV infection in March 2005 with a HCV viral load of 4×10^5 copy/ml. Genotyping was not performed due to financial constraints. Serum alanine aminotransferase (ALT) was 53 U/L (Normal <40 U/L) and aspartate aminotransferase (AST) was 66 U/L (Normal <40 U/L). The rest of the biochemistry panel and hematological counts were in normal limits. Serum assay for cryoglobulins and autoimmune markers (antinuclear antigens, antimitochondrial antigen, anti-liver kidney microsomal antibodies, anti-smooth muscle antibodies) was negative. Thyroid function tests were normal. Liver ultrasonography showed minimal hepatomegaly with Grade I steatosis. Patient had a Knodell histology activity index score of 10. The patient had not been treated with any type of IFN. Combination therapy with peg-IFN 2a (180 mcg wk) and RIB (1000 mg/d) for 48 weeks was initiated. Three months later, HCV-RNA was undetectable in the serum and liver function tests returned to normal values. However, absolute neutrophil count was found to decrease to 1000/mm³ and peg-IFN 2a dose was reduced to 135 mcg/ wk while RIB was continued with the initial dose. In the sixth month of the therapy, absolute neutrophil count was found to decrease to 750/mm³, even after the reduction of peg-IFN 2a to 135 mcg/wk. Because adjustment of the size of peg-IFN 2b dose is easier, it was decided to give peg-IFN 2b with a low dose (0.75 mcg/kg/wk) with close monitoring of neutrophil count. One month later, the patient noticed painful skin lesions four days after the last injection of peg-IFN 2b. She denied using any other medications. On dermatological examination, palpable erythematous plaques were observed on the anterior aspect of her right leg. Histopathological examination of these lesions revealed LCV [Figure 1]. Hematocrit, leukocyte and platelet counts, AST, ALT, serum protein, urinalysis and serum creatinine levels, thyroid-stimulating hormone, α -1 antitrypsin, α-fetoprotein, ceruloplasmin, the C3 and C4 fractions of complement and rheumatoid factor were either normal or negative. Occult blood was not determined in the stool. In the serum, HCV-RNA was still negative with PCR method.

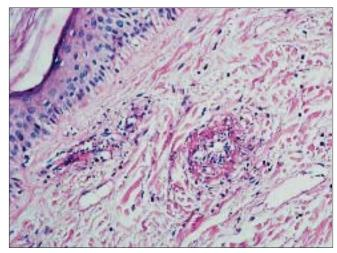

Figure 1: Predominantly neutrophilic infiltrate affecting papillary dermal vessel walls, leukocytoclasia and deposition of fibrin (H and E, X200)

Serological assays for autoimmune markers and serum assay for cryoglobulins were negative. The combination therapy was stopped. The patient was treated with tiaprofenic acid (300 mg/d) and clobetasol 17-propionate ointment. After three weeks, skin symptoms healed with postinflammatory pigmentation. During the follow-up, the patient remained HCV-RNA negative.

In our patient, the chronological link between the occurrence of LCV and the treatment, the resolution of lesions after withdrawal of peg-IFN/RIB, negative PCR results of HCV and the absence of any other detectable cause of LCV forced us to think that this condition represented a side-effect of peg-IFN/RIB combination therapy. This potential relationship deserves further attention. At this point, it is important to distinguish the lesions associated with the combination therapy from those associated with the disease itself. The most common form of vasculitis in HCV patients is mixed cryoglobulinemia.^[2,3] Our patient lacked clinical signs of the cryoglobulinemia syndrome and her disease was not in the active stage as shown by a negative PCR. Also, the onset of lesions just after the injection of peg-IFN at a time when virus C was undetectable favored existence of a cause other than HCV infection in the development of LCV. In our opinion, a possible association between LCV and the peg-IFN/RIB treatment should be considered. Though we could not confirm it in the absence of a challenge test, according to current literature, peg-IFN is much more likely to have played a role in our patient's disease than RIB.

The IFNs may cause new onset or exacerbation of cryoglobulinemic or non-cryoglobulinemic vasculitis in HCV-infected patients.^[2] Since peg-IFN has a similar side-effect

profile when compared with standard IFNs, peg-IFN may also have the capacity to induce vasculitis. Case reports showing exacerbation of HCV-associated cryoglobulinemic vasculitis during peg-IFN therapy support this possibility. [4] Therefore, peg-IFN might have been involved in the development of LCV in our patient. To our knowledge, there are no previous reports on the onset of non-cryoglobulinemic vasculitis or LCV during peg-IFN/RIB therapy of HCV infection.

While recent data encourages using peg-IFN/RIB combination in new indications such as treatment of HCV-related systemic vasculitis,^[5] the reasons or the mechanisms of initiation or exacerbation of vasculitis in HCV patients receiving this combination treatment need to be clarified.

Esra Adışen, Murat Dizbay*, Kenan Hızel*, Nilsel İlter

Departments of Dermatology and *Clinical Microbiology and Infectious Diseases, Gazi University Faculty of Medicine, Ankara-Turkey

Address for correspondence: Dr. Esra Adışen, Gazi University Faculty of Medicine, Department of Dermatology, Besevler, 06500 Ankara, Turkey. E-mail: eozsoy@gazi.edu.tr

REFERENCES

- 1. Marrache F, Consigny Y, Ripault MP, Cazals-Hatem D, Martinot M, Boyer N, *et al.* Safety and efficacy of peginterferon plus ribavirin in patients with chronic hepatitis C and bridging fibrosis or cirrhosis. J Viral Hepat 2005;12:421-8.
- 2. Beuthien W, Mellinghoff HU, Kempis J. Vasculitic complications of interferon-alpha treatment for chronic hepatitis C virus infection: Case report and review of the literature. Clin Rheumatol 2005;24:507-15.
- 3. Daoud MS, el-Azhary RA, Gibson LE, Lutz ME, Daoud S. Chronic hepatitis C, cryoglobulinemia and cutaneous necrotizing vasculitis. J Am Acad Dermatol 1996;34:219-23.
- 4. Batisse D, Karmochkine M, Jacquot C, Kazatchkine MD, Weiss L. Sustained exacerbation of cryoglobulinemia related vasculitis following treatment of hepatitis C with peginterferon alfa. Eur J Gastroenterol Hepatol 2004;16:701-3.
- 5. Cacoub P, Saadoun D, Limal N, Sene D, Lidove O, Piette JC. Pegylated interferon alfa-2b and ribavirin treatment in patients with hepatitis C virus-related systemic vasculitis. Arthritis Rheum 2005;52:911-5.