Granular parakeratosis in a case of dermatomyositis

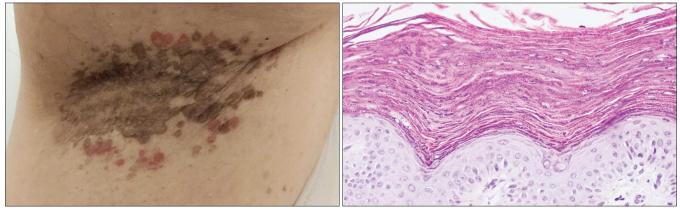

Figure 1: Right axilla with brown and red hyperkeratotic papules and plaques Figure 2: Compact parakeratosis with basophilic keratohyaline granules (H&E, plaque ×400)

A 66-year-old female with dermatomyositis presented with reddish-brown hyperkeratotic papules and coalescent plaques, symmetrically involving both axilla since last two years [Figure 1]. The eruption had recurred twice with similiar clinical presentation. No other areas were involved.

Histopathology from right axillary lesion demonstrated compact parakeratotic stratum corneum with retention of basophilic keratohyaline granules [Figure 2]. Fungal and bacterial cultures were negative.

Granular parakeratosis was diagnosed and topical calcipotriol successfully cleared all lesions.

Declaration of patient consent

The authors certify that they have obtained all appropriate patient consent.

Financial support and sponsorship Nil.

Conflicts of interest There are no conflicts of interest.

Leandro Silva, Bernardo Vasconcelos Pimentel, João Teles Sousa, Isabel Faro Viana

Department of Dermatology, Hospital Egas Moniz, Lisboa, Portugal

Corresponding author: Dr. Leandro Silva, Rua da Junqueira 126, 1349-019 Lisboa. leandrofilipe@hotmail.com

How to cite this article: Silva L, Pimentel BV, Sousa JT, Viana IF. Granular parakeratosis in a case of dermatomyositis. Indian J Dermatol Venereol Leprol 2023;89:287.

Received: August, 2020 Accepted: March, 2021 Published: March, 2023

DOI: 10.25259/IJDVL_1129_20 PMID: 34379961

This is an open-access article distributed under the terms of the Creative Commons Attribution-Non Commercial-Share Alike 4.0 License, which allows others to remix, tweak, and build upon the work non-commercially, as long as the author is credited and the new creations are licensed under the identical terms.