### Indian Journal of

## Dermatology, Venereology & Leprology

Journal indexed with SCI-E, PubMed, and EMBASE

Val 74	Lacres 2	Mar-Apr	ാഗഗ
VOI /4	135UE /	i wai-adi	-/000

#### EDITORIAL

Management of aut	oimmune urticaria
-------------------	-------------------

Arun C. Inamadar, Aparna Palit

#### **VIEW POINT**

Cosmetic dermatology versus cosmetology: A misnomer in need of urgent correction Shyam B. Verma, Zoe D. Draelos

#### **REVIEW ARTICLE**

#### **Psoriasiform dermatoses**

Virendra N. Sehgal, Sunil Dogra, Govind Srivastava, Ashok K. Aggarwal......

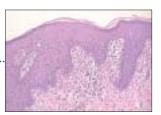

94

#### **ORIGINAL ARTICLES**

A study of allergen-specific IgE antibodies in Indian patients of atopic dermatitis

V. K. Somani

Chronic idiopathic urticaria: Comparison of clinical features with positive autologous serum skin test

George Mamatha, C. Balachandran, Prabhu Smitha.....

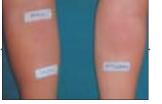

105

Autologous serum therapy in chronic urticaria: Old wine in a new bottle

Use of patch testing for identifying allergen causing chronic urticaria

Vitiligoid lichen sclerosus: A reappraisal

Venkat Ratnam Attili, Sasi Kiran Attili.....



118

#### **BRIEF REPORTS**

Activated charcoal and baking soda to reduce odor associated with extensive blistering disorders

Arun Chakravarthi, C. R. Srinivas, Anil C. Mathew.....



122

Nevus of Ota: A series of 15 cases

Shanmuga Sekar, Maria Kuruvila, Harsha S. Pai

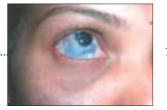

125

#### **CASE REPORTS**

Hand, foot and mouth disease in Nagpur

Vikrant A. Saoji.....

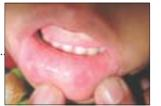

133

Non-familial multiple keratoacanthomas in a 70 year-old long-term non-progressor HIV-seropositive man

Hemanta Kumar Kar, Sunil T. Sabhnani, R. K. Gautam, P. K. Sharma,
Kalpana Solanki, Meenakshi Bhardwaj......

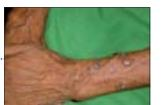

136

Late onset isotretinoin resistant acne conglobata in a patient with acromegaly

Kapil Jain, V. K. Jain, Kamal Aggarwal, Anu Bansal.....

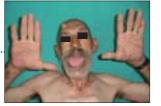

139

Familial dyskeratotic comedones

M. Sendhil Kumaran, Divya Appachu, Elizabeth Jayaseelan.....

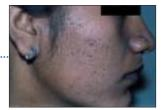

142

158

159

Nasal NKT cell lymphoma presenting as a lethal midline granuloma Vandana Mehta, C. Balachandran, Sudha Bhat, V. Geetha, Donald Fernandes ........ 145 Childhood sclerodermatomyositis with generalized morphea Girishkumar R. Ambade, Rachita S. Dhurat, Nitin Lade, Hemangi R. Jerajani...... 148 Subcutaneous panniculitis-like T-cell cutaneous lymphoma Avninder Singh, Joginder Kumar, Sujala Kapur, V. Ramesh..... 151 **LETTERS TO EDITOR** Using a submersible pump to clean large areas of the body with antiseptics C. R. Srinivas 154 **Peutz-Jeghers syndrome with prominent palmoplantar** pigmentation K. N. Shivaswamy, A. L. Shyamprasad, T. K. Sumathi, C. Ranganathan ...... 154 Stratum corneum findings as clues to histological diagnosis of pityriasis lichenoides chronica Rajiv Joshi 156 **Author's reply** S. Pradeep Nair 157 Omalizumab in severe chronic urticaria Hypothesis: The potential utility of topical effornithine against cutaneous leishmaniasis

M. R. Namazi

A. Gnaneshwar Rao, Kamal K. Jhamnani, Chandana Konda .....

Nodular melanoma in a skin graft site scar

Palatal involvement in lepromatous leprosy  A. Gnaneshwar Rao, Chandana Konda, Kamal Jhamnani	161
Unilateral nevoid telangiectasia with no estrogen and progesterone receptors in a pediatric patient  E. Sule Afsar, Ragip Ortac, Gulden Diniz	163
Eruptive lichen planus in a child with celiac disease  Dipankar De, Amrinder J. Kanwar	164
Xerosis and pityriasis alba-like changes associated with zonisamide Feroze Kaliyadan, Jayasree Manoj, S. Venkitakrishnan	165
Treatment of actinomycetoma with combination of rifampicin and co-trimoxazole  Rajiv Joshi	166
Author's reply M. Ramam, Radhakrishna Bhat, Taru Garg, Vinod K. Sharma, R. Ray, M. K. Singh, U. Banerjee, C. Rajendran	
Vitiligo, psoriasis and imiquimod: Fitting all into the same pathway  Bell Raj Eapen	
Author's reply Engin Şenel, Deniz Seçkin	
Multiple dermatofibromas on face treated with carbon dioxide laser: The importance of laser parameters  Kabir Sardana, Vijay K. Garg	
Author's reply D. S. Krupa Shankar, A. Kushalappa, K. S. Uma, Anjay A. Pai	
Alopecia areata progressing to totalis/universalis in non-insulin dependent diabetes mellitus (type II): Failure of dexamethasone-cyclophosphamide pulse therapy Virendra N. Sehgal, Sambit N. Bhattacharya, Sonal Sharma, Govind Srivastava, Ashok K. Aggarwal	171
Subungual exostosis  Kamal Aggarwal Sanjeey Gupta Vijay Kumar Jain Amit Mital Sunita Gupta	173

Clinicohistopathological correlation of leprosy Amrish N. Pandya, Hemali J. Tailor	174
RESIDENT'S PAGE	
<b>Dermatographism</b> Dipti Bhute, Bhavana Doshi, Sushil Pande, Sunanda Mahajan, Vidya Kharkar	177
<b>FOCUS</b>	
Mycophenolate mofetil Amar Surjushe, D. G. Saple	180
<b>QUIZ</b>	
Multiple papules on the vulva G. Raghu Rama Rao, R. Radha Rani, A. Amareswar, P. V. Krishnam Raju, P. Raja Kumari, Y. Hari Kishan Kumar	185
E-UDVL	
Net Study Oral isotretinoin is as effective as a combination of oral isotretinoin and topical anti-acne agents in nodulocystic acne Rajeev Dhir, Neetu P. Gehi, Reetu Agarwal, Yuvraj E. More	187
Net Case	
Cutaneous diphtheria masquerading as a sexually transmitted disease T. P. Vetrichevvel, Gajanan A. Pise, Kishan Kumar Agrawal, Devinder Mohan Thappa	187
Net Letters	•
Patch test in Behcet's disease Ülker Gül, Müzeyyen Gönül, Seray Külcü Çakmak, Arzu Kılıç	187
Cerebriform elephantiasis of the vulva following tuberculous lymphadenitis Surajit Nayak, Basanti Acharjya, Basanti Devi, Satyadarshi Pattnaik, Manoj Kumar Patra	188
Net Quiz Vesicles on the tongue Saurabh Agarwal, Krishna Gopal, Binay Kumar	188

The copies of the journal to members of the association are sent by ordinary post. The editorial board, association or publisher will not be responsible for non-receipt of copies. If any of the members wish to receive the copies by registered post or courier, kindly contact the journal's / publisher's office. If a copy returns due to incomplete, incorrect or changed address of a member on two consecutive occasions, the names of such members will be deleted from the mailing list of the journal. Providing complete, correct and up-to-date address is the responsibility of the members. Copies are sent to subscribers and members directly from the publisher's address; it is illegal to acquire copies from any other source. If a copy is received for personal use as a member of the association/society, one cannot resale or give-away the copy for commercial or library use.

# Late onset isotretinoin resistant acne conglobata in a patient with acromegaly

#### Kapil Jain, V. K. Jain, Kamal Aggarwal, Anu Bansal

Department of Dermatology, Venereology and Leprology, Pt. B.D.S. Post Graduate Institute of Medical Sciences, Rohtak, Haryana, India

Address for correspondence: Dr. V. K. Jain, H.No. 16/6J, Medical Campus, Post Graduate Institute of Medical Sciences, Rohtak - 124 001, Haryana, India. E-mail: dr\_kapiljain@yahoo.com

#### **ABSTRACT**

A 55 year-old male presented with multiple pus-discharging abscesses and sinuses and mutilating scarring on the gluteal region and back prevalent for the last ten years with exacerbations and remissions. Physical examination revealed acromegaly with frontal bossing, prognathism, a barrel chest and acral hypertrophy. Dermatological examination revealed cutis verticis gyrata, thick eyelids, a large triangular nose, a thickened lower lip, macroglossia, widely spaced teeth and widened skin pores with wet and oily skin. Hair was fine and nails were flat and wide. There were multiple inflammatory papules, tender nodules, draining sinuses, and grouped, polyporous comedones as well as multiple and extensive depressed and keloidal scars localized predominantly over the gluteal region with a few scattered lesions over the back. A computed tomography (CT) scan showed widened sella turcica. His basal fasting growth hormone (GH) levels were markedly raised (230 ng/mL; normal 1-5 ng/mL) while the prolactin levels were moderately raised (87 ng/mL; normal 2-5 ng/mL). These findings were consistent with a diagnosis of acromegaly. The patient was put on antibiotics, nonsteroidal antiinflammatory drugs and isotretinoin at a dose of 1 mg/kg/day, which was increased to 1.5 mg/kg/day. Except for an initial mildly beneficial response, the skin lesions were largely resistant to high doses of isotretinoin at the end of four months.

Key Words: Acne conglobata, Acromegaly, Cutis verticis gyrata

#### INTRODUCTION

Acne conglobata (AC) is a rare and severe form of acne seen predominantly as familial cases in males with only a few cases being reported in females. It is a highly inflammatory disease with nodules, abscesses, draining sinus tracts and comedones; healing results in severe scarring. AC is frequently associated with hidradenitis suppurativa and dissecting cellulitis of scalp completing the follicular occlusion triad. Pyoderma gangrenosum (PG) has been reported with AC. Recently, a new entity - the PAPA syndrome has been described, linking pyogenic arthritis, PG and AC. Acne conglobata, especially during exacerbation, may be associated with arthralgia or arthritis, which resembles seronegative spondyloarthropathies. Herein, we report an unusual presentation of acne conglobata associated with acromegaly.

#### **CASE REPORT**

A 55 year-old male presented with multiple pus-discharging abscesses and sinuses and mutilating scarring on the gluteal region and back prevalent for the past ten years with multiple exacerbations and remissions. The patient complained of low back pain and joint pains predominantly involving the hip joints during periods of exacerbation. There was no antecedent history of acne vulgaris and no family history of similar lesions. The patient had no other systemic manifestations including fever, diarrhea and uveitis. Physical examination revealed acromegaly with frontal bossing, prognathism, a barrel chest and acral hypertrophy [Figure 1]. A round cystic swelling, 25 mm in diameter, was present on the right frontal area. Dermatological examination revealed cutis verticis gyrata [Figure 2], thick eyelids, a large triangular nose, a thickened lower lip,

How to cite this article: Jain K, Jain VK, Aggarwal K, Bansal A. Late onset isotretinoin resistant acne conglobata in a patient with acromegaly. Indian J Dermatol Venereol Leprol 2008;74:139-41.

Received: August, 2006. Accepted: March, 2007. Source of Support: Nil. Conflict of Interest: Nil.

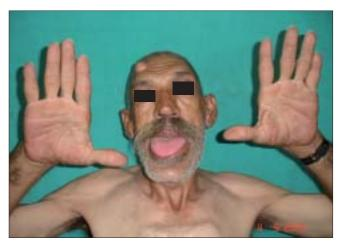

Figure 1: Frontal bossing, prognathism, macroglossia, acral hypertrophy and a round cystic swelling over right frontal area

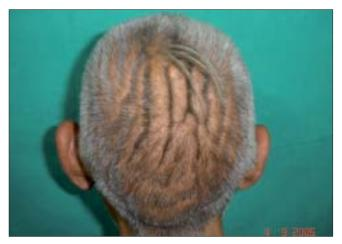

Figure 2: Cutis verticis gyrata

macroglossia, widely spaced teeth as well as widened skin pores with wet and oily skin. Hair was fine and nails were flat and wide. Furthermore, there were multiple inflammatory papules, tender nodules, draining sinuses; and grouped, multiple, fused black heads and extensive depressed and keloidal scars localized predominantly over the gluteal region with a few scattered lesions over the back [Figure 3]. The discharge was foul-smelling and sero-purulent. Axillae and groins were spared. A clinical diagnosis of acromegaly with acne conglobata was made.

Laboratory analysis revealed leukocytosis (14,000/mm³) with neutrophilia and lymphopenia, moderate anemia (Hemoglobin: 10 g/dL), an elevated ESR (35 mm at the end of one hour) and an elevated C-reactive protein. The patient was found to be diabetic with raised fasting (226 mg/dL) and postprandial (340 mg/dL) blood sugar levels. Urine analysis was normal. Biochemical screening showed no abnormality. Rheumatoid and antinuclear factors as well as HLA-B27 antigen were absent.

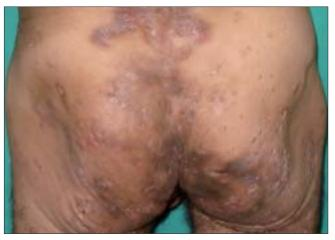

Figure 3: Multiple inflammatory nodules, draining sinuses, polyporous comedones and depressed and keloidal scars over gluteal region

Bacteriological culture from a pustule showed coagulasenegative staphylococci. Histopathological examination of a typical skin lesion revealed ducts and cystic lesions in the middle and lower dermis lined by keratinizing epithelium and an inflammatory infiltrate mainly consisting of neutrophils, consistent with the diagnosis of acne conglobata.

The patient was hypertensive. Heal pad thickness was increased (28 mm; normal for males <23 mm). A CT scan of the head revealed widened sella turcica. Radiological examination of the affected joints and spine was normal and no periosteal thickening was visible on the X-ray of the feet. Serum IGF-1 level was mildly raised (575 ng/mL; normal 71-290 ng/mL) while basal fasting growth hormone (GH) levels were markedly raised (230 ng/mL; normal 1-5 ng/mL). Prolactin levels were moderately raised (87 ng/mL; normal 2-5 ng/mL) and these findings were consistent with the diagnosis of acromegaly. The patient was put on antibiotics, nonsteroidal antiinflammatory drugs and isotretinoin in a dose of 1 mg/kg/day, which was increased to 1.5 mg/kg/day. Except for an initial mildly beneficial response, the skin lesions were largely resistant to high doses of isotretinoin at the end of four months.

#### DISCUSSION

Acromegaly, the clinical state of growth hormone (GH) hypersecretion, is usually the result of somatotropic adenomas but is also caused by extrapituitary lesions in some rare cases.<sup>[5]</sup> GH stimulates synthesis of collagen and glycosaminoglycan in the skin and skeleton leading to insidious hypertrophy of skin, subcutaneous tissue and viscera and to periosteal overgrowth. GH also causes increase in size and function of sweat glands and sebaceous

glands as seen in acromegaly, which results in an offensive odor and exacerbation of acne.

Acne conglobata, an uncommon and severe form of acne, usually appears in early teens and becomes increasingly active in the second to third decade of life. Acute anterior uveitis, [6] renal amyloidosis<sup>[7]</sup> and IgA gammopathy<sup>[8]</sup> have been reported with AC. The primary cause of AC remains unknown. In our patient, the late age of onset and chronic unremitting course refractory to medical treatment was probably secondary to pituitary adenoma and related to abnormal GH levels. This rare variant of acne has not been reported till date with endocrinopathies.

The archetypical lesion of acne conglobata is the nodule - a large, succulent, tender mass, often fusing to form odd-shaped aggregates, hence the name conglobata. The nodules may evolve into draining sinuses, which typically remain active for years with off-and-on discharges. There are burrowing and interconnecting abscesses and cysts containing foul-smelling and seropurulent material. Polyporous comedones are the most extraordinary finding. The lesions mainly involve the trunk. Healing results in disfiguring scarring, both keloidal and atrophic. The course of AC is chronic and the prognosis is poor. Squamous cell carcinoma has been reported to arise in chronic scars of AC.<sup>[9]</sup> Treatment is difficult and often ineffective. Intensive antibiotic therapy is necessary. Systemic steroids are effective but long-term therapy is necessary. The use of isotretinoin has produced prolonged remission<sup>[10]</sup> and is considered the treatment of choice. In our patient, isotretinoin was largely ineffective.

This case is being reported for the unusual features of acne

conglobata, *i.e.*, its onset in the latter part of the 4<sup>th</sup> decade of life, localization to the gluteal region and resistance to high doses of isotretinoin and association with acromegaly.

#### REFERENCES

- 1. Moschella SL. Hidradenitis suppurativa: Complications resulting in death. JAMA 1966;198:83-5.
- 2. Velez A, Alcala J, Fernandez-Roldan JC. Pyoderma gangrenosum associated with acne conglobata. Clin Exp Dermatol 1995;20:496-8.
- 3. Yeon HB, Lindor NM, Seidman JG, Seidman CE. Pyogenic arthritis, pyoderma gangrenosum and acne syndrome maps to chromosome 15q. Am J Hum Genet 2000;66:1443-8.
- 4. Ehrenfeld M, Samra Y, Kaplinsky N. Acne conglobata and arthritis: Report of a case and review of literature. Clin Rheumatol 1986;5:407-9.
- Leonhardt JM, Heymann WR. Cutaneous manifestations of other endocrine diseases. *In*: Freedberg IM, Eisen AZ, Wolff K, Austen KF, Goldsmith LA, Katz SI, editors. Fitzpatrick's dermatology in general medicine. 6<sup>th</sup> ed. McGraw-Hill: New York; 2003. p. 1669.
- Villaverde V, Munnoz-Fernandez S, Hidalgo V, Cortes I, Fonseca A, Gijon-Banos J, *et al.* Acute anterior uvietis in a patient with sacroiliitis and acne conglobata, Rheumatol (Oxford) 1999;38:797-8.
- 7. Perez-Villa F, Campistol JM, Ferrando J, Botey A. Renal amyloidosis secondary to acne conglobata. Int J Dermatol 1989;28:132-3.
- 8. Birnkrant MJ, Papadopoulos AJ, Schwartz RA, Lambert WC. Pyoderma gangrenosum, acne conglobata and IgA gammopathy. Int J Dermatol 2003;42:213-6.
- 9. Whipp MJ, Harrington CI, Dundas S. Fatal squamous cell carcinoma associated with acne conglobata in a father and daughter. Br J Dermatol 1987;117:389-92.
- 10. Jeong SJ, Lee CW. Acne conglobata: Treatment with isotretinoin, colchicine and cyclosporin as compared with surgical intervention. Clin Exp Dermatol 1996;21:461-8.