An observational study on glabellar wrinkle patterns in Indians

Amala Kamat^{1,2}, Trisha Quadros^{2,3}

¹Department of Dermatology, Topiwala National Medical College, Mumbai, Maharashtra, ²Cosmetic Dermatology, Kamat Nursing Home, Ponda, Goa, ³Medicine, K.S. Hegde Medical Academy, Mangalore, Karnataka, India

Abstract

Background: Botulinum A exotoxin is an established treatment for glabellar frown lines, crow's feet, and horizontal furrows of the forehead. The glabella is probably the most common site for botulinum toxin treatment in Asians. Five glabellar contraction patterns have been classified in earlier studies based on eyebrow approximation, depression, and elevation. Unfortunately, this was found to be confusing by many practitioners. Indians, as all Asians, have smaller muscles compared to the European population, and there is no consensus on the optimal dosage per injection site or concentration of toxin to be used.

Aims: (a) Identification and classification of glabellar wrinkle patterns in Indians. (b) Optimization of the minimal effective dose of toxin per site.

Materials and Methods: Retrospective photographic analysis of 200 patients who received botulinum toxin for the first time to treat glabellar wrinkles was conducted. The wrinkle patterns were identified and classified by the authors based on the prevalence of perpendicular and transverse glabellar lines, nasal, and forehead wrinkles.

Results: Six patterns were identified: (1) 11 (2) U (3) Pi (4) X (5) W (6) I. The relevant muscles were identified and doses optimized for those sites.

Limitations: The doses mentioned in this study are not universal for all patients and toxin units would have to be altered and individualized according to the bulk of the facial muscles and individual needs.

Conclusion: The investigators classification, injection patterns, and dosage may provide valuable guidance to facial esthetic treatment.

Key words: Botulinum A toxin, glabellar lines, glabellar rhytids, glabellar wrinkles, Indian, toxin dosage, toxin units, wrinkle patterns

Correspondence:

Dr. Amala Kamat, Kamat Nursing Home, Sapana Plaza, Alto Mount, Margao - 403 601, Goa, India. E-mail: docamkam65@gmail.com

Introduction

Glabella is the smooth midline elevation between the two eyebrows. It easily attracts the attention of patients and their observers as it occupies a relatively central location on the face. Contraction of the forehead muscles can lead to the formation of wrinkles that may range from fine lines to deep furrows and often express varied emotions such as annoyance, exhaustion, fear, worry, or anger.

Access this article online	
Quick Response Code:	Website: www.ijdvl.com
	DOI: 10.4103/ijdvl.IJDVL_211_17

As an individual ages, the glabellar wrinkle lines along with other facial folds remain noticeable and ingrained on the face not only when the individual is expressing an emotion but even when he is in repose.^{2,3}

Vertical glabellar folds are produced by the action of the corrugators, while horizontal glabellar lines appear due to the

This is an open access journal, and articles are distributed under the terms of the Creative Commons Attribution-NonCommercial-ShareAlike 4.0 License, which allows others to remix, tweak, and build upon the work non-commercially, as long as appropriate credit is given and the new creations are licensed under the identical terms.

For reprints contact: reprints@medknow.com

How to cite this article: Kamat A, Quadros T. An observational study on glabellar wrinkle patterns in Indians. Indian J Dermatol Venereol Leprol 2019;85:182-9.

Received: April, 2017. Accepted: September, 2017.

activity of the procerus. Other muscles like the orbicularis oculi pars palpebralis, depressor supercili, frontalis and nasalis are also involved in the formation of glabellar wrinkles.^{4,5}

In 2012, Almeida *et al.* described five types of glabellar contraction patterns: "U," "V," "Omega," "Inverted omega," and "Converging arrows".^{6,7} These were not clinical patterns and were more dependent on eyebrow movements like raising, lowering, and approximation.

In 2014, Kim *et al.* described five wrinkle patterns in the Koreans: "U," "'11," "X," "Pi," and "I." These were clinical representations of final wrinkle shapes determined by transverse and perpendicular glabellar lines as well as forehead and nasal wrinkles.⁸ We found the Korean impressions easy to follow and compatible for our patients. As Indians have smaller muscles, the requirement of botulinum A toxin is lesser than Caucasian individuals and moreover, is not the same in men and women.^{2,3,9-11}

We found six wrinkle patterns – "11," "U," "Pi," "X," "W," and a rare "I" in addition to a few combination patterns. The W/Trident pattern has not been described earlier.

Objective

The purpose of our study is to help select the correct muscles for injection of the botulinum toxin in Indians, as well as to optimize the units of toxin required, to decrease the appearance of glabellar lines that suggest negative emotions like anger and irritation, but still allow an adequate degree of emotional expressivity.

The patterns defined in all the studies done so far cater mostly to the western population and as Indians have smaller muscles in comparison, we aimed to find a consensus on the optimal dosage per injection site.

The study ultimately aims to not inject excessive toxin in unnecessary sites.

Materials and Methods

This is a retrospective observational case study done at Kamat Nursing Home, Madgaon, Goa, consisting of 200 randomly selected Indian patients; 70 males and 130 females; who had not undergone any cosmetic treatment in the preceding 6 months. Informed consent was obtained from all participants prior to the study.

The patients' age ranged from 21 to 80 years old. Patients with history of peels, microdermabrasion, fillers, and botulinum toxin in the past 6 months were not included in the analysis.

There was no restriction in gender or phenotype. The photos were taken at rest and during movement of the glabella in the same clinical settings.

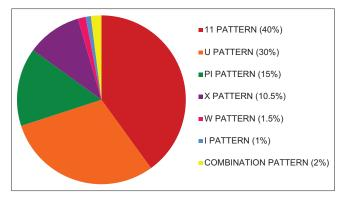

Pie Chart 1: Distribution of Glabellar Wrinkle Patterns in Indians

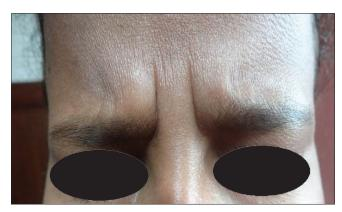

Figure 1: Patient 1 - 11 Pattern

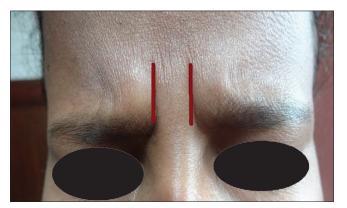

Figure 2: Patient 1 - 11 Pattern - edited

Four members set up this classification pattern according to the wrinkle patterns observed in patients. This group consists of two dermatologists, an occuloplastic surgeon, and a medical clinical assistant. The study was presented at a clinical meeting with around 40 dermatologists, where the panel validated an Indian consensus recommendation on botulinum toxin treatment for the individual wrinkle patterns. A strong consensus was defined as approval from majority of the board members.

Results

Through our study of 200 Indian patients, we found six main wrinkle patterns -"11" pattern, "U" pattern, "X" pattern, "Pi"

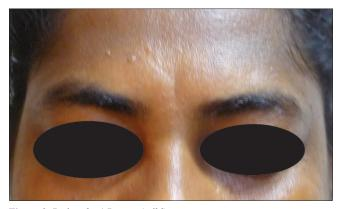

Figure 3: Patient 2 - 1 Pattern (mild)

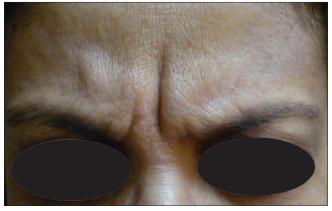

Figure 5: Patient 3 - 1 Pattern (severe)

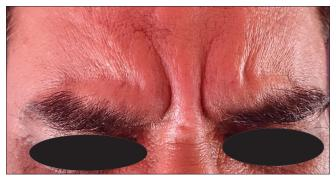

Figure 7: Patient 4 - 11 Pattern (severe)

pattern, "W" pattern, and a rare 'I' pattern. We also found some combination patterns in a few of our patients [Pie Chart 1].

11 pattern

This pattern is the most common, and accounted for 80 (40%) cases in our study [Figures 1 and 2]. Patients with this pattern showed perpendicular glabellar lines across the forehead. The main muscles involved are the corrugators. Variants resembled "1" as a single line or as multiple lines across the eyebrows [Figures 3–6]. Participants with this pattern can be injected at 2 points; 2 units into each of the corrugators, with a total dose of 4 units. In severe cases [Figures 7 and 8], a

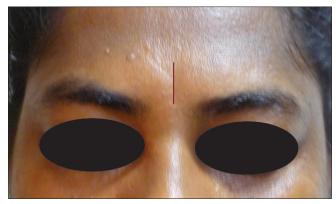

Figure 4: Patient 2 - 1 Pattern (mild) - edited

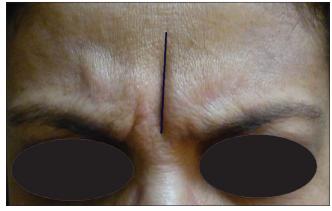

Figure 6: Patient 3 - 1 Pattern (severe) - edited

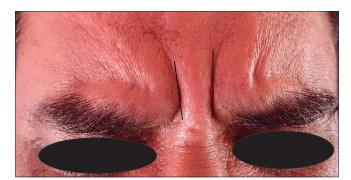

Figure 8: Patient 4 - 11 Pattern (severe) - edited

4-point injection into the corrugators; 2 at each site with a total of 8 units was found effective.

U pattern

This is the second most common pattern among the patients in our study [Figures 9–14]. It accounted for 60 (30%) cases. The patients classified in this pattern show both perpendicular and transverse glabellar lines formed by corrugators and the procerus forming a "U" shape. Participants with this pattern can be injected at 3 points; 2 units into each of the corrugators and 4 units in procerus, with a total dose of 8 units. In severe cases, a 5-point injection is advised; 2 units into 2 sites in

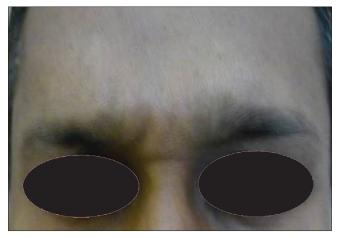

Figure 9: Patient 5 – U Pattern (mild)

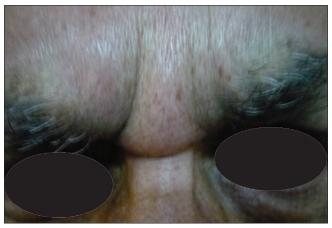

Figure 11: Patient 6 - U Pattern (moderate)

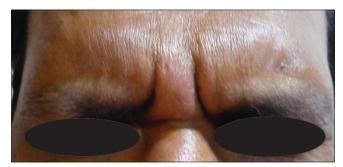

Figure 13: Patient 7 - U Pattern (severe)

each of the corrugators, and 4 units in the procerus, with a total of 12 units.

Pi pattern/omega pattern

This pattern accounted for 30 (15%) cases in our study [Figures 15–18]. Patients with this pattern showed perpendicular glabellar lines along with forehead wrinkles, forming a pattern such as "Pi" or "Omega." The main muscles involved are corrugators, medial part of orbicularis, and frontalis. Patients with this pattern can



Figure 10: Patient 5 - U Pattern (mild) - edited

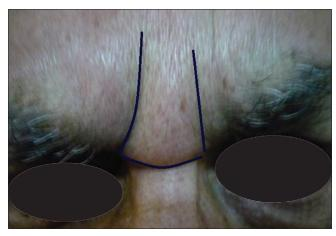

Figure 12: Patient 6 - U Pattern (moderate) - edited

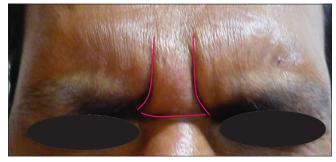

Figure 14: Patient 7 - U Pattern (severe) - edited

be injected at 5 points; 2 units at 3 sites into the frontalis, and 2 units into each corrugator, with a total dosage of 10 units.

X pattern

This pattern was seen in 21 (10.5%) cases and is formed due to nasal wrinkles and both perpendicular and transverse glabellar lines [Figures 19–22]. In this group of patients, the main muscles involved are the procerus and depressor supercilli. Internal portion of the orbicularis oculi, the corrugators, and the nasalis are also

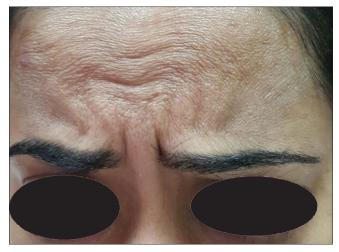

Figure 15: Patient 8 – Pi Pattern (mild)

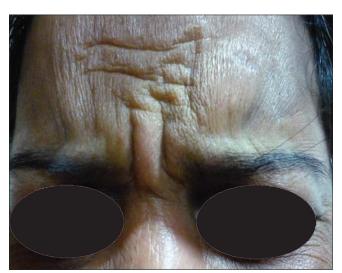

Figure 17: Patient 9 - Pi Pattern (Severe)

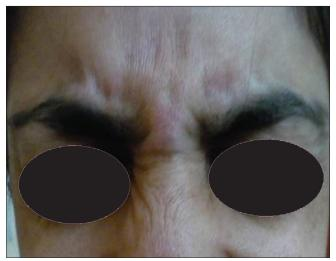

Figure 19: Patient 10 - X Pattern (mild)

involved but to a lesser degree. Patients with this pattern can be injected at 5 points with the total dose of 10–12 units. They should

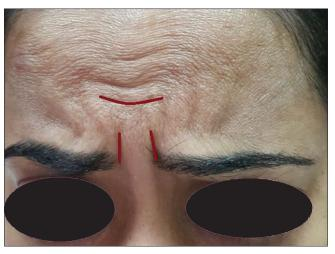

Figure 16: Patient 8 - Pi Pattern (mild) - edited

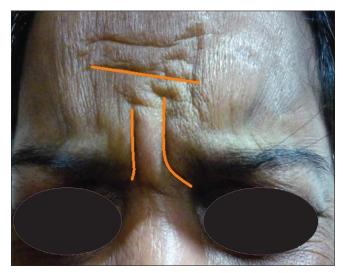

Figure 18: Patient 9 - Pi Pattern (Severe) – edited

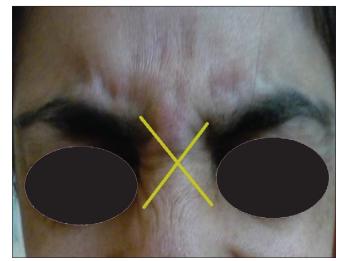

Figure 20: Patient 10 - X Pattern (mild) - edited

be injected with 4 units in the procerus, 2 units in each nasalis, and 1-2 units into each corrugator.

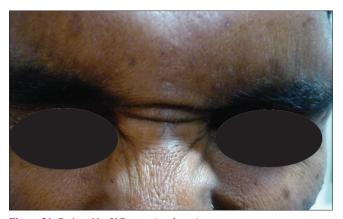

Figure 21: Patient 11 - X Pattern (moderate)

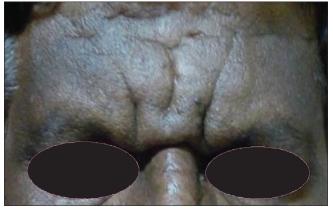

Figure 23: Patient 12 - W Pattern

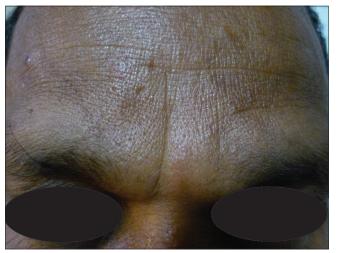

Figure 25: Patient 13 – I Pattern

W pattern/trident pattern

This pattern is rare and seen in only 3 (1.5%) of our patients [Figures 23 and 24]. Muscles involved in the formation of this pattern are bulky corrugators, procerus and frontalis. This pattern has not been described earlier in other studies, but we found it in some of our patients, however uncommon. This group needed to be injected with 3–4 units in the corrugators, 4 units in the

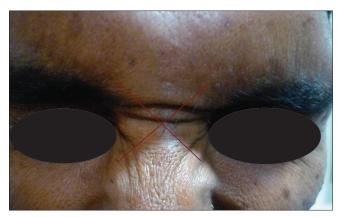

Figure 22: Patient 11 - X Pattern (moderate) - edited

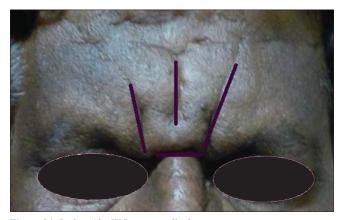

Figure 24: Patient 12 - W Pattern – edited

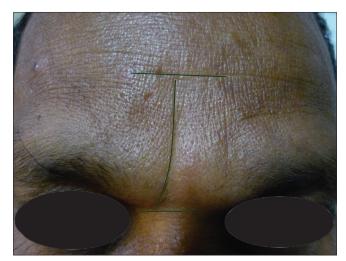

Figure 26: Patient 13 – I Pattern - edited

procerus, and 2 units into 3 sites on each side of the frontalis, with a total dose of 16–18 units.

I pattern

This is the most uncommon pattern of all and is formed by both perpendicular and transverse wrinkles [Figures 25 and 26]. Seen in only 2 (1%) of our patients. Muscles involved are the

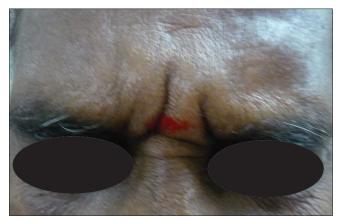

Figure 27: Patient 14 – Combination Pattern (Pi and U)

corrugators, procerus and the frontalis. These patients will benefit from injecting 4 units into the procerus, 2 units into corrugators, and one unit into frontalis, with a total dosage of 9 units.

Combination patterns

There can sometimes be a combination of 2 wrinkle patterns in some patients and we saw 4 (2%) patients with such combination patterns. For example, we observed a combination of Pi and U pattern in one of our participants [Figures 27 and 28]. Here, in addition to the perpendicular and transverse lines formed by the corrugators and procerus (forming the U pattern), there is a horizontal line on the top formed by the frontalis. This patient needed to be injected at 6 points; 2 units into each of the corrugators, 4 units into the procerus and 2 units at 3 sites into the frontalis, with a total dosage of 14 units.

Discussion

The most noticeable signs of facial aging begin to appear as glabellar rhytids. These changes become more pronounced as aging continues, and glabellar lines, along with other facial wrinkles and folds, remain unmistakable. This makes the glabella the most popular site for botulinum toxin injection.

Diversity in glabellar wrinkle patterns have been observed and classified by Almeida *et al.* and Kim *et al.*; however, we felt that these classifications and the dosages would not be suitable for Indian patients due to smaller facial muscles. ^{7,8} To overcome this problem, we have set up a classification with the approximate dosage of botulinum injection into each area of the forehead. In our study, we found 6 main wrinkle patterns – "11" pattern, "U" pattern, "X" pattern, "Pi" pattern and a rare "W" and "I" pattern. Overall, the "11" pattern was most common, followed by "U," "X," and "Pi" patterns. In few patients, we also found the rare "W/Trident" and "I" patterns. From the findings, we could postulate that the glabellar wrinkles mostly start with the sole presentation of the perpendicular lines of the glabellar (11 pattern) with the gradual involvement of the procerus (U pattern) and

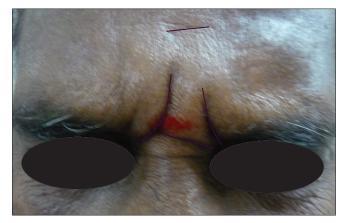

Figure 28: Patient 14 – Combination Pattern (Pi and U) – edited

frontalis (Pi and I) as one ages or as the wrinkles become deeper.² The X pattern, however, is not age related.

To achieve satisfactory results in glabellar wrinkles with botulinum toxin, it is necessary to understand that, even among individuals with similar anatomical features, use of their musculature may vary. The classification of the glabellar wrinkle patterns facilitates the dose to be concentrated in the involved muscles and sparing those less used. We hope the consensus recommendation will help ensure treatment safety and efficacy in Indians, but should be further adapted in clinical practice to meet individual needs such as wrinkle asymmetry. We found our doses of botulinum toxin A adequate in our patients. This is not to say that this is sufficient or long lasting in all patients and the doses would have to be individualized.

Capsule summary

- Studies done on glabellar rhytids, have shown 5 patterns based on eyebrow movements, with doses of botulinum A toxin pertaining to the western population
- We identified 6 glabellar wrinkle patterns in Indians and suggested minimal effective dosage of toxin per site
- Selected the correct muscles for injection of toxin in Indians, and optimized units required.

Declaration of patient consent

The authors certify that they have obtained all appropriate patient consent forms. In the form, the patient has given his consent for his images and other clinical information to be reported in the journal. The patient understand that name and initials will not be published and due efforts will be made to conceal identity, but anonymity cannot be guaranteed.

Financial support and sponsorship Nil.

Conflicts of interest

There are no conflicts of interest.

References

- Cox SE, Finn JC. Social implications of hyperdynamic facial lines and patient satisfaction outcomes. Int Ophthalmol Clin 2005;45:13-24.
- Shirakabe Y, Suzuki Y, Lam SM. A new paradigm for the aging Asian face. Aesthetic Plast Surg 2003;27:397-402.
- Zhuang Z, Landsittel D, Benson S, Roberge R, Shaffer R. Facial anthropometric differences among gender, ethnicity, and age groups. Ann Occup Hyg 2010;54:391-402.
- Kane MA. Commentary: Asian consensus recommendations on the aesthetic usage of botulinum toxin type A. Dermatol Surg 2013;39:1861-7.
- Wen JH, Ji ZL, Lu F. Clinical anatomical study of the corrugators and procerus muscles. Chin J Aesthetic Plast Surg 2001;12: 42-45.
- de Almeida AR, da Costa Marques ER, Banegas R, Kadunc BV. Glabellar contraction patterns: A tool to optimize botulinum toxin

- treatment. Dermatol Surg 2012;38:1506-15.
- Trindade de Almeida AR, da Costa Marques ER, Kadunc BV. Glabellar wrinkles: A pilot study of contraction patterns. Surg Cosmet Dermatol 2010;2:23-28.
- Kim HS, Kim C, Cho H, Hwang JY, Kim YS. A study on glabellar wrinkle patterns in Koreans. J Eur Acad Dermatol Venereol 2014;28:1332-9.
- Hexsel C, Hexsel D, Porto MD, Schilling J, Siega C. Botulinum toxin type A for aging face and aesthetic uses. Dermatol Ther 2011;24:54-61.
- Carruthers JD, Glogau RG, Blitzer A; Facial Aesthetics Consensus Group Faculty. Advances in facial rejuvenation: Botulinum toxin type a, hyaluronic acid dermal fillers, and combination therapies – Consensus recommendations. Plast Reconstr Surg 2008;121:5S-30S.
- Rawlings AV. Ethnic skin types: Are there differences in skin structure and function? Int J Cosmet Sci 2006;28:79-93.