Total dystrophic onychomycosis caused by *Talaromyces* marneffei in a patient with Acquired immunodeficiency syndrome on combined anti-retroviral therapy

Sir,

Onychomycosis (Tinea unguium) is a fungal infection of the nails caused by dermatophytes, nondermatophytes, yeasts, and moulds. Onychomycosis is seen in all groups but more common in the immunosuppressed. *Talaromyces marneffei* (Old name *Penicillium marneffei*) is a saprophytic hyaline nonpigmented dimorphic fungus naturally inhabiting bamboo rats (Rhizomys and Cannomys species) and causing serious systemic illness in HIV patients with very low CD4 counts.

A 42-year-old male diagnosed with acquired immunodeficiency syndrome (AIDS) since 5 years and currently on combined antiretroviral therapy (cART) with tenofovir, lamivudine, and efavirenz, presented with nail lesions of 4 years duration. The patient first noticed brownish-black pigmentation of all the nails of the left hand, and over time there was thickening of the nails with the surface turning rough. During the next 3 years, the toenails also developed similar features.

On examination, the fingernails of the left hand showed dystrophic changes characterized by brownish black pigmentation, rough surface of the nail plate, and subungual hyperkeratosis [Figure 1]. There was an ill-defined ulcer (traumatic) of the left middle finger partly destroying the nail [Figure 2]. The lateral and posterior nail folds were normal. The big toe and little toes of the feet showed similar dystrophic changes [Figure 3]. A total of 9 nails were involved. The rest of the skin and mucous membrane were normal. Systemic examination showed HIV wasting disease and cART-induced lipodystrophy. There was no hepatosplenomegaly, and respiratory system was normal.

The patient's hemogram, renal, and liver function tests were within normal limits. Serological tests for syphilis, hepatitis B and C, and herpes simplex 1 and 2 were negative. Current CD4 count was 97 cells/mm³. The ulcer of the left finger was negative for bacteria, acid fast bacilli, and fungal culture. Culture of the sputum and bronchial-alveolar lavage were negative for acid fast

bacilli, fungus, and protozoans. Nail clippings for fungus in 20% KOH showed fungal hyphae. The nail clippings were sent for fungal culture. Culture was done separately for 3 finger nails, 2 big toenails, and 2 little toenails. Thus, a total of 7 nails were cultured separately. A positive culture was repeated two more times a week apart. Repeated fungal cultures of the finger and toe nails in Sabouraud's dextrose agar with gentamycin and actidione at 22°C after 1 week showed greenish-velvetty colonies with red pigment diffusion [Figure 4]. Staining of the fungal growth with lactophenol cotton blue showed thin, hyaline hyphae, with erect conidiophores

bearing metulae with secondary branching phialides with a "paint brush" appearance, bearing ovoid unicellular conidia, which were diagnostic of *T. marneffei* [Figure 5]. Subculture in Sabouraud's dextrose agar at 37°C and staining with gram stain showed round to oval septate yeast forms, diagnostic of the dimorphic pathogenic *T. marneffei* [Figure 6]. We made a final diagnosis of total dystrophic onychomycosis caused by *T. marneffei* and the patient was put on systemic fluconazole (400 mg weekly) because he could not afford amphotericin or itraconazole. The response to fluconazole was modest. There was only slight decrease in the thickness of the nails.

Table 1: List of fungi rarely causing onychomycosis				
Author	Year	Species	Salient clinical and culture features	Treatment given
Sageerabano, et al. ³	2016	Trichosporon mucoides	Fingernails only, repeated culture positive, not sent to reference lab and stringent criteria for nondermatophyte species culture not followed	Fluconazole
Asch, et al.4	2016	Chaetomium globosum	Finger and toenails. Culture confirmed in reference lab and standard culture criteria for nondermatophyte species followed	Itraconazole
Bunyaratavej, et al.5	2015	Trichophyton tonsurans	Single fingernail. Culture not repeated and not sent to reference lab and stringent criteria for nondermatophyte species not followed	Fluconazole
Kaur, et al.6	2013	Rhizophus pusillus	Fingernails in a HIV with psoriasis patient, culture repeated, but not sent to reference lab and stringent criteria for nondermatophyte species not followed	Fluconazole
Vijaya, et al. ⁷	2000	Trichosporon beigelii	Toenails, 2 sets of culture and confirmed at reference center, Christian Medical College, Vellore, and standard criteria for nondermatophyte species culture followed	Itraconazole
Ertam, et al.8	2007	Malassezia furfur	Toenails in a liver transplant patient, culture positive both in SDA, and modified dixon agar, but not sent to reference lab and stringent criteria for nondermatophyte species culture not followed	Topical ciclopirox olamin
Adhikari et al.9	2009	T marneffei	Site of involvement not specified, only general description of all the cases in the study. Culture not confirmed in reference lab and stringent criteria for nondermatophyte species culture not followed and area (Sikkim) known to be endemic for TM	Not mentioned
Gupta et al. ¹⁰		T marneffei	Single fingernail in an immunocompetent patient who was a gardener by profession. Culture not confirmed in reference lab and stringent criteria for nondermatophyte species culture not followed and area known to be endemic for TM	Not mentioned
Present report	2016	T marneffei		Fluconazole

T marneffei: Talaromyces marneffei, SDA: Sabouraud's dextrose agar

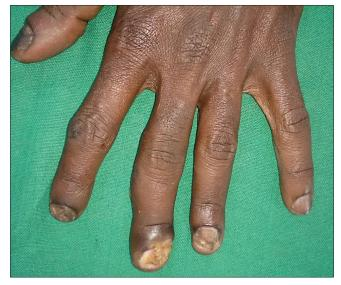

Figure 1: Total dystrophic onychomycosis of the finger nails

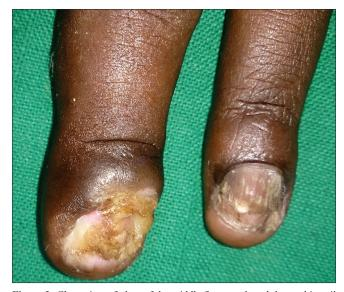

Figure 2: Close view of ulcer of the middle finger and total dystrophic nail of ring finger

Our AIDS patient with a CD4 count of 97 cells/mm³ presented with clinical features of total dystrophic onychomycosis. A positive nail clipping for fungus, positive culture for *T. marneffei*, characteristic morphology with lactophenol cotton blue, and subculture at 37°C showing septate yeast forms indicated dimorphic pathogenic strain, which is the conversion of the mycelial form seen at 22°C to the yeast form seen at 37°C. This enabled us to make a diagnosis of onychomycosis caused by T. marneffei. The presence of septate yeast forms in subculture in tissues is characteristic of pathogenic strains of T. marneffei because it is a dimorphic fungus which is never seen in cases of contamination. A positive culture for this fungus was seen in all the 7 nails cultured separately. A repeat culture done twice, 1 week apart, also showed growth of the same species. No dermatophyte species were grown in culture. The above features definitely satisfies the criteria laid by English and Summerbell et al. for nondermatophyte species causing onychomycosis as a pathogenic strain and not as a contaminant.2 Moreover, even though common penicillium and mould species are known to be environmental contaminants, this fungus is not known to be a contaminant, and though the source is believed to be soil, evidence is lacking. In tissue specimens, the round to oval yeast forms of this fungus may resemble histoplasmosis.2 T. marneffei usually caused severe systemic disease in AIDS patients, presenting with pulmonary symptoms, anemia, lymphadenopathy,

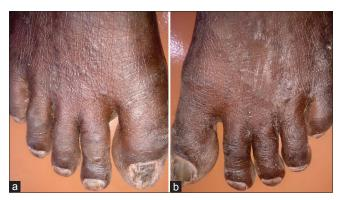

Figure 3: (a) Total dystrophic onychomycosis of the big and little toes of left foot. (b) Total dystrophic onychomycosis of the big and little toes of right foot

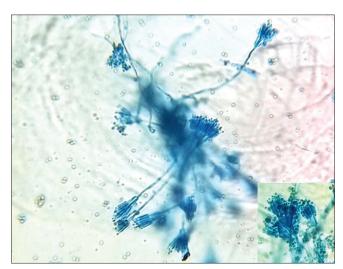

Figure 5: Thin hyaline hyphae with erect coniodophores and secondary branching phialides resembling "paint brush," while inset shows small ovoid unicellular conidia (lactophenol cotton blue, ×400)

and hepatosplenomegaly. However, our patient had no systemic involvement clinically or with investigations. The cutaneous manifestations of this fungus are molluscum contagiosum like lesions, acniform papules, necrotic papules, and mucosal ulcers, none of which were seen in our patient. The lack of cutaneous and systemic involvement and only nail involvement by this fungus in an AIDS patient with low CD4 count on combined antiretrovital therapy is the unique feature of this case. Moreover, this fungus is not endemic in our state. Our patient has also not been in any area where this fungus is endemic. However, cutaneous and systemic *Talaromyces* infection has been reported in AIDS patients with

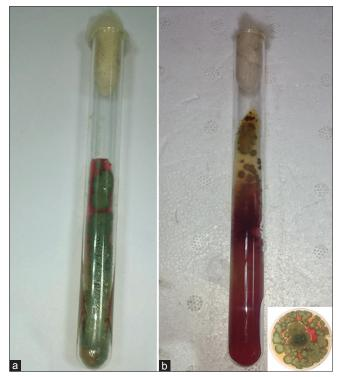

Figure 4: (a) Culture in Sabouraud's dextrose agar at 22°C showing green velvety colonies. (b) Red pigment diffusion and inset showing similar findings in petri dish culture

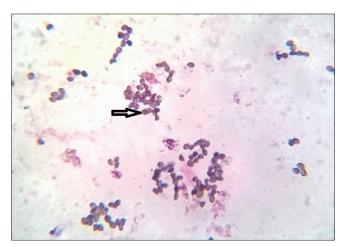

Figure 6: Oval to round yeast forms with septa due to binary fission (arrow) (Gram-stain, $\times 1000$)

very low CD4 counts in regions where this fungi is not endemic. The list of fungi rarely causing onychomycosis in patients is given in Table 1.³⁻⁸ Failure of early diagnosis of systemic *Talaromyces* infection and delay in treatment usually causes mortality in AIDS patients. *Talaromyces* causing onchomycosis has been reported in India, however, these reports have not followed the stringent criteria which we have followed for diagnosing nondermatophytosis onychomycosis, and in such cases raises the doubt of being a contaminant. ^{9,10} Intravenous amphotericin (0.6 mg/kg) followed by itraconazole (400 mg/day) are the first line drugs for *Talaromyces* causing systemic or cutaneous involvement, whereas posaconazole, voriconazole, terbinafine, and fluconazole are alternatives.

We are reporting a very rare case of onychomycosis caused by *T. marneffei* in the absence of systemic involvement in an AIDS patient on combined antiretroviral therapy.

Declaration of patient consent

The authors certify that they have obtained all appropriate patient consent forms. In the form the patient(s) has/have given his/her/their consent for his/her/their images and other clinical information to be reported in the journal. The patients understand that their names and initials will not be published and due efforts will be made to conceal their identity, but anonymity cannot be guaranteed.

Fiannacial support and sponsorship Nil

Conflicts of interest

There are no conflicts of interest.

Neethu Sunny, Sukumaran Pradeep Nair, Lancy Justus¹, Aparna Beena¹

Department of Dermatology and Venereology and ¹Department of Microbiology, Government Medical College, Trivandrum, Kerala, India

Correspondence: Dr. Sukumaran Pradeep Nair,
Department of Dermatology and Venereology, Government Medical
College Trivandrum - 695 011, Kerala, India.
E-mail: dvmchtvm@yahoo.co.in

References

- Wortman PD. Infection with *Penicillium marneffei*. Int J Dermatol 1996;35:393-9.
- 2. Summerbell RC, Kane J, Krajden S. Onychomycosis, tinea pedis

- and tinea manuum caused by non-dermatophytic filamentous fungi. Mycoses 1989;32:609-19.
- Sageerabanoo, Malini A, Oudeacoumar P, Udayashankar C. Onychomycosis due to *Trichosporon mucoides*. Indian J Dermatol Venereol Leprol 2011;77:76-7.
- 4. Asch S, Cronin MN, North JP. Cutaneous *Chaetomium globosum* in a vedolizumab treated patient. J Am Acad Dermatol 2016;74:157-9.
- Bunyaratavej S, Bunyaratavej S, Muanprasart C, Matthapan L, Varothai S, Tangjaturonrusamee C, et al. Endonyx onychomycosis caused by *Trichophyton tonsurans*. Indian J Dermatol Venereol Leprol 2015;81:390-2.
- Kaur R, Shweta, Matlani M. Onychomycosis due to rhizomucor in psoriatic patient with HIV infection. Indian J Dermatol 2013:58:242.
- Vijaya D, Kumar BA, Nagarathamma T, Joseph M. Onychomycosis caused by *Trichosporon beigelii*. Indian J Dermatol Venereol Leprol 2000:66:93-4.
- Ertam I, Aytimur D, Alper S. Malassezia furfur onychomycosis in an immunosuppressed liver transplant recipient. Indian J Dermatol Venereol Leprol 2007;73:425-6.
- Adhikari L, Das Gupta A, Pal R, Singh TS. Clinico-etiologic correlates of onychomycosis in Sikkim. Indian J Pathol Microbiol 2009;52:194-7.
- Gupta M, Sharma NL, Kanga AK, Mahajan VK, Tegta GR. Onychomycosis: Clinico-mycologic study of 130 patients from Himachal Pradesh, India. Indian J Dermatol Venereol Leprol 2007;73:389-92.

This is an open access article distributed under the terms of the Creative Commons Attribution-NonCommercial-ShareAlike 3.0 License, which allows others to remix, tweak, and build upon the work non-commercially, as long as the author is credited and the new creations are licensed under the identical terms.

Access this article online				
Quick Response Code:	Website:			
GINWA-NG	www.ijdvl.com			
	DOI: 10.4103/ijdvl.IJDVL_971_16			

How to cite this article: Sunny N, Nair SP, Justus L, Beena A. Total dystrophic onychomycosis caused by *Talaromyces marneffei* in a patient with Acquired immunodeficiency syndrome on combined anti-retroviral therapy. Indian J Dermatol Venereol Leprol 2018;84:87-90.

Received: November, 2016. Accepted: August, 2017.

@ 2017 Indian Journal of Dermatology, Venereology and Leprology | Published by Wolters Kluwer - Medknow