Basal cell carcinoma, blue-white variant: Dermatoscopic findings in 32 cases

Ricardo Quiñones-Venegas, Juan Enrique Paniagua-Santos, Elizabeth Guevara-Gutierrez, Gabriel Esteban-Salerni¹, Roger Adrian Gonzalez-Ramirez², Alberto Tlacuilo-Parra³

Department of Dermatology, Dermatology Institute of Jalisco, "Dr. José Barba Rubio", Jalisco Secretary of Health, Zapopan, ¹Department of Dermatology, Provincial Centenary Hospital, Rosario, Argentina, ²Department of Introduction to Clinical Medicine, Faculty of Medicine, Autonomous University of Nuevo Leon, Nuevo Leon, ³Medical Research Division, UMAE Pediatric Hospital, CMNO, IMSS, Guadalajara, Mexico

Abstract

Background: The diagnosis of basal cell carcinoma is histopathological, but there are dermatoscopic criteria that confer high sensitivity and specificity to help the clinician improve its identification. However, the basal cell carcinoma blue-white variant does not totally meet these dermatoscopic criteria, and thus can be confused with other pigmented tumors. In the literature reviewed, we found only five cases of this variant.

Aims: The present objective is to describe the dermatoscopic characteristics of the blue-white variant of basal cell carcinoma observed in a tertiary dermatology institute.

Methods: The dermatoscopy files of patients with a histopathological diagnosis of basal cell carcinoma between January 1, 2006 and December 31, 2015 were reviewed.

Results: A total of 32 cases with blue-white variant of basal cell carcinoma were observed over a period of 10 years. Of these cases, 97% presented dermatoscopic findings not included in the aforementioned criteria, such as whitish septa, structureless white areas, homogenous blue pigmentation and shiny white structures

Limitations: The small sample size and the retrospective nature of the design.

Conclusion: We consider it important for dermatologists to know this rare variant of basal cell carcinoma and to familiarize themselves with their dermatoscopic findings, in order to prevent erroneous diagnoses or inadequate treatments.

Key words: Basal cell carcinoma, dermatoscopy, diagnosis

Introduction

Skin cancer is the most frequent neoplasia in humans with 75–80% corresponding to basal cell carcinoma.¹ Although histopathology is the gold standard for diagnosis,² dermatoscopy is a tool augmenting diagnostic certainty from 60% with the "naked eye" to 90% with the use of dermatoscope.³⁻⁵

The dermatoscopic criteria for the diagnosis of basal cell carcinoma proposed by Menzies *et al.* include the absence of pigment network and at least one of the following: ulceration,

blue-gray ovoid nests, blue-gray globules, maple leaves, spoke wheels and/or arborizing vessels.⁶ These criteria confer a sensitivity of 97% and specificity of 93%. Moreover, Altamura *et al.* proposed additional dermatoscopic findings known as "nonclassical criteria," including concentric structures, multiple blue-gray dots, superficial short and fine telangiectasias, reddish-white shiny areas and multiple small erosions.⁷

In 2006, Felder *et al*. described two cases of nodular pigmented basal cell carcinoma that with dermatoscopy showed diffuse blue-white areas not previously described, associated with the

How to cite this article: Quiñones-Venegas R, Paniagua-Santos JE, Guevara-Gutierrez E, Esteban-Salerni G, Gonzalez-Ramirez RA, Tlacuilo-Parra A. Basal cell carcinoma, blue-white variant: Dermatoscopic findings in 32 cases. Indian J Dermatol Venereol Leprol 2021;87:29-33.

Corresponding author:

Dr. Alberto Tlacuilo-Parra, Monte Olimpo 1413, Colonia Independencia, CP 44340, Guadalajara, Jalisco, Mexico. albtlacuilo@yahoo.com

> Received: June, 2018 Accepted: January, 2019 Published: February 2021

DOI: 10.4103/ijdvl.IJDVL 452 18

PMID: 31417071

This is an open-access article distributed under the terms of the Creative Commons Attribution-Non Commercial-Share Alike 4.0 License, which allows others to remix, tweak, and build upon the work non-commercially, as long as the author is credited and the new creations are licensed under the identical terms.

existence of blue-gray ovoid nests, denominated "blue-white variant." In 2012, Verduzco-Martinez *et al.* published three cases of this variant on dermatoscopy showing areas of diffuse blue color alternating with shiny-white areas. Like Felder *et al.*, these authors considered that the blue-white pattern corresponded to large ovoid nests in lesions with more pigment.

The clinical and dermatoscopic diagnosis of this basal cell carcinoma variant is not easily established with the criteria proposed by Menzies *et al.*,⁶ and even less with that of Altamura *et al.*,⁷ thereby rousing interest to describe the dermatoscopic findings of blue-white variant of basal cell carcinoma in order to enhance the characterization.

Methods

The dermatoscopy files of patients who were histopathologically diagnosed with basal cell carcinoma and who attended the Dermatology Institute of Jalisco, "*Dr. José Barba Rubio*," between January 1, 2006 and December 31, 2015 were reviewed. Clinical images were obtained with a Nikon digital P5000 camera (Nikon Corporation; Tokyo, Japan) with 14 megapixels.

The dermatoscopic images were obtained with polarized light using a Dermlite DL3 dermatoscope (Dermlite Company; San Juan Capistrano, CA, USA), and evaluated using a blinded method by three dermatologist experts in dermatoscopy, to determine the frequency of the classical dermatoscopic criteria, nonclassical criteria and other dermatoscopic observations. A finding was considered positive when observed by at least two of the three dermatologists.

Results

A total of 32 cases with the blue-white variant were identified. Thirteen (41%) cases corresponded to males and 19 (59%) to females. The average age was 69.9 ± 14 years (range 42–92 years) and the average evolution time 31.5 ± 26 months (range 2–96 months). The affected areas were the face in 24 (75%) patients, hairy skin in 6 (19%) and the trunk in 2 (6%) patients. The 32 patients clinically had pigmented basal cell carcinoma.

The absence of pigment network was attained in 32 cases, although the classical diagnostic criteria were confirmed in 30 (94%) cases, and 2 (6%) had the absence of pigment network as a finding without any other dermatoscopic characteristic to orientate the diagnosis. In the remainder of cases the number of findings had the following distribution: one dermatoscopic finding in 5 (16%) cases, two findings in 10 (31%) cases, three findings in 12 (37.5%) cases and four findings in 3 (9%) cases. Ulceration was the most frequent finding in 21 (66%) cases.

The nonclassical dermatoscopic findings presented in 10 (31%) cases and multiple blue-gray dots were the most

frequent finding in 8 (25%). Other dermatoscopic findings not included in the classical criteria or the nonclassical criteria were observed in 31 (97%) patients with the most frequent being homogenous blue pigmentation in 19 (59%) patients. Table 1 shows the frequency of dermatoscopic criteria observed, and Figures 1–4 show examples of the basal cell carcinoma blue-white variant.

The most frequent histopathological variation was the solid-pigmented basal cell carcinoma in 15 (47%) patients, and the solid basal cell carcinoma found in 5 (16%) [Table 2].

Discussion

Reporting these 32 cases of blue-white variant of basal cell carcinoma is in contrast to the merely five cases previously published since its first description by Felder *et al.* in 2006.⁸ We consider this could be due to underdiagnosis because of the rarity of this variant easily confused with other pigmented lesions such as seborrheic keratosis, blue nevus or malignant melanoma; and its little diffusion in medical literature.

Previous publications mention that cases did not present all the classical dermatoscopic criteria described by Menzies *et al.*,⁶ which made their clinical-dermatoscopic diagnosis difficult.^{8,9} In patients reported by Verduzco-Martinez *et al.*, one presented with maple leaves and ulceration, another with ovoid nests and ulceration and the third with only maple leaves.⁹ The two cases reported by Felder *et al.* presented only blue-gray ovoid nests and ulceration.⁸

In the present report, 53% of cases had only two or less of the "classical" dermatoscopic findings, which would be a more difficult diagnosis to distinguish the blue-white variant from other pigmented tumors. The most frequent classic

Table 1: Dermatoscopic findings in basal cell carcinoma blue-white variant (n=32)

Criteria	n (%)
Classical criteria	
Absence of pigment network	32 (100)
Ulceration	21 (66)
Blue-gray ovoid nests	15 (47)
Fine arborizing vessels	15 (47)
Maple leaves	11 (34)
Arborizing vessels	8 (25)
Blue-gray globules	3 (9)
Nonclassical criteria	
Multiple blue-gray dots	8 (25)
Shiny reddish-white areas	2 (6)
Other findings	
Homogenous blue pigmentation	19 (59)
Whitish septa	14 (44)
Structureless white areas	11 (34)
Erythematous halo	8 (25)
Shiny white structures	4 (12.5)

criterion was ulceration found in 66% of cases, being a dermatoscopic characteristic also observed in four of the five cases of basal cell carcinoma blue-white variant previously published, 8,9 demonstrating greater sensitivity and specificity for the diagnosis of basal cell carcinoma. 10 The second most frequent findings were both fine arborizing vessels and blue-gray ovoid nests, both 47%. These latter two findings, similar to the maple leaves found in 34% of cases, were present in the two previously published cases. 8,9 We found other dermatoscopic findings considered typical of basal cell carcinoma in lower percentages, such as the arborizing vessels in 25% and blue-gray globules in 9%. 3-7 We did not find the typical dilated telangiectasias vessels observed in up to 57% of the conventional variants of basal cell carcinoma. 3,7

Regarding the nonclassical criteria,⁷ they were not described in the previous cases of basal cell carcinoma blue-white variant,^{8,9} and presented in only 31% of our patients, including multiple

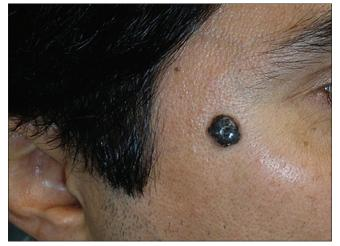

Figure 1a: Male, 42 years of age, with nodular lesion on the face that corresponds to an adenoid basal cell carcinoma

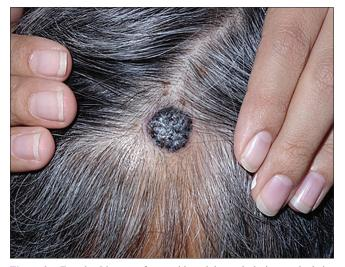

Figure 2a: Female, 56 years of age, with nodular scaly lesion on the hairy skin corresponding to a superficial pigmented basal cell carcinoma

blue-gray dots in 25% and shiny reddish-white areas in 6%. In 97% of cases we encountered findings not included in the

Table 2: Histopathological variations of basal cell carcinoma blue-white variant (n=32)

Histopathological variant	n (%)
Low-grade variant (n=27; 84%)	
Solid	5 (16)
Adenoid	4 (13)
Solid and pigmented	15 (47)
Solid and cystic	1 (3)
Superficial and pigmented	1 (3)
Adenoid and pigmented	1 (3)
High-grade variant (<i>n</i> =5; 16%)	
Infiltrating	2 (6)
Micronodular	1 (3)
Infiltrating and pigmented	2 (6)

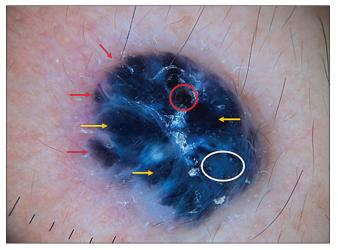

Figure 1b: Large ovoid nests (*yellow arrows*), maple leaves (*red arrows*), ulceration (*red circle*), homogenous blue area (*white circle*) (mode polarized light, magnification 10×).

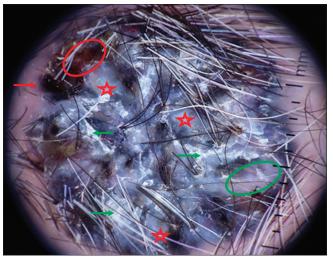

Figure 2b: Maple leave (*red arrow*), ulceration (*red circle*), reddish-white shiny area (*green circle*), structureless white areas (*red stars*), areas with scaling (*green arrows*) (mode polarized light, magnification 10×).

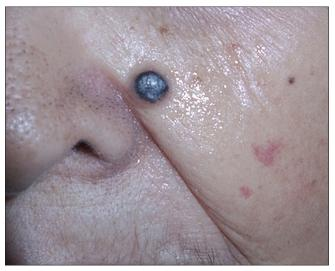

Figure 3a: Female, 66 years of age, with ovoid tumor that corresponds to a solid basal cell carcinoma

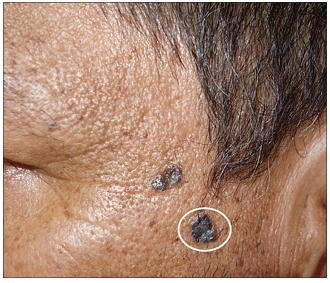

Figure 4a: Male, 50 years of age, with a flat tumor that corresponds to a solid pigmented basal cell carcinoma

aforementioned dermatoscopic criteria, the most frequent being homogenous blue pigmentation in 59% and whitish septa in 44%. These characteristics are important as we consider homogenous blue pigmentation together with blue-gray globules, multiple blue-gray dots and blue-gray ovoid nests that bestow the blue color to this dermatoscopic variant of basal cell carcinoma. It is also noteworthy that in blue-white variant of basal cell carcinoma, the type of ovoid nest is large size, to the degree of presenting a homogenous aspect. Meanwhile, the white color would be provided by whitish septa together with structureless white areas and shiny white structures.

Regarding the histopathological variations of the basal cell carcinoma blue-white variant, we found that solid basal cell carcinoma (whether single or mixed variant) corresponded

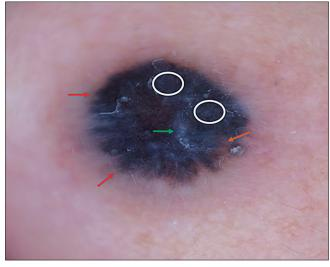

Figure 3b: Maple leaves (*red arrows*), homogenous blue area (*white circle*), areas with scaling (*green arrow*), truncated blood vessel (*orange arrow*) (mode polarized light, magnification 10×)

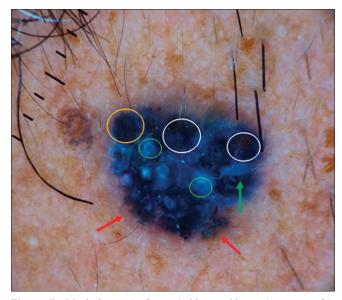

Figure 4b: Maple leaves (*red arrow*), blue ovoid nest (*orange circle*), homogenous blue area (*white circle*), shiny white structures (*green arrow*), white perifollicular structures (*green circle*) histopathologically corresponding to tumoral cells surrounding the follicle (mode polarized light, magnification 10×)

to 66% of cases. Three cases reported by Verduzco-Martinez *et al.*⁹ were also solid. Felder *et al.*⁸ did not specify this data.

The main limitations of the present study are the small sample size and the retrospective nature of the design. In order to corroborate our findings, a bigger sample size as well as a correlation between the dermatoscopic findings and histology is required.

Conclusion

The importance of the basal cell carcinoma blue-white variant not only lies in establishing its rarity but also in that the dermatoscopic exploration does not present the classical criteria with the same frequency as conventional basal cell carcinoma; they can be confused with other pigmented tumors with different prognosis, such as melanoma. The dermatologist should be familiarized with the dermatoscopic findings described here in order to detect this basal cell carcinoma variant in a timely manner.

Declaration of patient consent

The authors certify that they have obtained all appropriate patient consent forms. In the form the patients have given their consent for their images and other clinical information to be reported in the journal. The patients understand that their names and initials will not be published and due efforts will be made to conceal their identity, but anonymity cannot be guaranteed.

Financial support and sponsorship

Nil

Conflicts of interest

There are no conflicts of interest.

References

 Mydlarz WK, Weber RS, Kupferman ME. Cutaneous malignancy of the head and neck. Surg Oncol Clin N Am 2015;24:593-613.

- Telfer NR, Colver GB, Morton CA; British Association of Dermatologists. Guidelines for the management of basal cell carcinoma. Br J Dermatol 2008;159:35-48.
- Lallas A, Apalla Z, Argenziano G, Longo C, Moscarella E, Specchio F, et al. The dermatoscopic universe of basal cell carcinoma. Dermatol Pract Concept 2014;4:11-24.
- Demirtaşoglu M, Ilknur T, Lebe B, Kuşku E, Akarsu S, Ozkan S, et al. Evaluation of dermoscopic and histopathologic features and their correlations in pigmented basal cell carcinomas. J Eur Acad Dermatol Venereol 2006;20:916-20.
- Lallas A, Argenziano G, Zendri E, Moscarella E, Longo C, Grenzi L, et al. Update on non-melanoma skin cancer and the value of dermoscopy in its diagnosis and treatment monitoring. Expert Rev Anticancer Ther 2013;13:541-58.
- Menzies SW, Westerhoff K, Rabinovitz H, Kopf AW, McCarthy WH, Katz B, et al. Surface microscopy of pigmented basal cell carcinoma. Arch Dermatol 2000;136:1012-6.
- Altamura D, Menzies SW, Argenziano G, Zalaudek I, Soyer HP, Sera F, et al. Dermatoscopy of basal cell carcinoma: Morphologic variability of global and local features and accuracy of diagnosis. J Am Acad Dermatol 2010;62:67-75.
- Felder S, Rabinovitz H, Oliviero M, Kopf A. Dermoscopic pattern of pigmented basal cell carcinoma, blue-white variant. Dermatol Surg 2006;32:569-70.
- Verduzco-Martinez AP, Quiñones-Venegas R, Guevara-Gutiérrez E. Pigmented basal cell carcinoma with atypical dermoscopic pattern: Report of three cases with blue-white variant. Dermatol Rev Mex 2012;56:207-9.
- Verduzco-Martínez AP, Quiñones-Venegas R, Guevara-Gutiérrez E, Tlacuilo-Parra A. Correlation of dermoscopic findings with histopathologic variants of basal cell carcinoma. Int J Dermatol 2013;52:718-21.