Indian Journal of

Dermatology, Venereology & Leprology

Journal indexed with SCI-E, PubMed, and EMBASE

Vol 74	lecus 2	Mar Anr	ാവവ
VUI / 4 I	ISSUE 2	IVIAI-ADI	2000

EDITORIAL

Management of autoimmune urticaria	Management	of	autoimmune	urticaria
------------------------------------	-------------------	----	------------	-----------

Arun C. Inamadar, Aparna Palit

VIEW POINT

Cosmetic dermatology versus cosmetology: A misnomer in need of urgent correction Shyam B. Verma, Zoe D. Draelos

REVIEW ARTICLE

Psoriasiform dermatoses

Virendra N. Sehgal, Sunil Dogra, Govind Srivastava, Ashok K. Aggarwal......

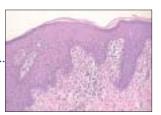

94

ORIGINAL ARTICLES

A study of allergen-specific IgE antibodies in Indian patients of atopic dermatitis

V. K. Somani

Chronic idiopathic urticaria: Comparison of clinical features with positive autologous serum skin test

George Mamatha, C. Balachandran, Prabhu Smitha.....

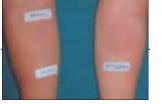

105

Autologous serum therapy in chronic urticaria: Old wine in a new bottle

Use of patch testing for identifying allergen causing chronic urticaria

Vitiligoid lichen sclerosus: A reappraisal

Venkat Ratnam Attili, Sasi Kiran Attili.....



118

BRIEF REPORTS

Activated charcoal and baking soda to reduce odor associated with extensive blistering disorders

Arun Chakravarthi, C. R. Srinivas, Anil C. Mathew.....



122

Nevus of Ota: A series of 15 cases

Shanmuga Sekar, Maria Kuruvila, Harsha S. Pai

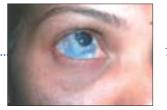

125

CASE REPORTS

Hand, foot and mouth disease in Nagpur

Vikrant A. Saoji.....

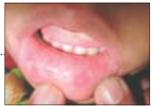

133

Non-familial multiple keratoacanthomas in a 70 year-old long-term non-progressor HIV-seropositive man

Hemanta Kumar Kar, Sunil T. Sabhnani, R. K. Gautam, P. K. Sharma,
Kalpana Solanki, Meenakshi Bhardwaj......

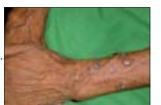

136

Late onset isotretinoin resistant acne conglobata in a patient with acromegaly

Kapil Jain, V. K. Jain, Kamal Aggarwal, Anu Bansal.....

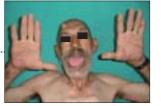

139

Familial dyskeratotic comedones

M. Sendhil Kumaran, Divya Appachu, Elizabeth Jayaseelan.....

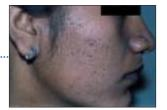

142

158

159

Nasal NKT cell lymphoma presenting as a lethal midline granuloma Vandana Mehta, C. Balachandran, Sudha Bhat, V. Geetha, Donald Fernandes 145 Childhood sclerodermatomyositis with generalized morphea Girishkumar R. Ambade, Rachita S. Dhurat, Nitin Lade, Hemangi R. Jerajani...... 148 Subcutaneous panniculitis-like T-cell cutaneous lymphoma Avninder Singh, Joginder Kumar, Sujala Kapur, V. Ramesh..... 151 **LETTERS TO EDITOR** Using a submersible pump to clean large areas of the body with antiseptics C. R. Srinivas 154 **Peutz-Jeghers syndrome with prominent palmoplantar** pigmentation K. N. Shivaswamy, A. L. Shyamprasad, T. K. Sumathi, C. Ranganathan 154 Stratum corneum findings as clues to histological diagnosis of pityriasis lichenoides chronica Rajiv Joshi 156 **Author's reply** S. Pradeep Nair 157 Omalizumab in severe chronic urticaria Hypothesis: The potential utility of topical effornithine against cutaneous leishmaniasis

M. R. Namazi

A. Gnaneshwar Rao, Kamal K. Jhamnani, Chandana Konda

Nodular melanoma in a skin graft site scar

Palatal involvement in lepromatous leprosy A. Gnaneshwar Rao, Chandana Konda, Kamal Jhamnani	161
Unilateral nevoid telangiectasia with no estrogen and progesterone receptors in a pediatric patient E. Sule Afsar, Ragip Ortac, Gulden Diniz	163
Eruptive lichen planus in a child with celiac disease Dipankar De, Amrinder J. Kanwar	164
Xerosis and pityriasis alba-like changes associated with zonisamide Feroze Kaliyadan, Jayasree Manoj, S. Venkitakrishnan	165
Treatment of actinomycetoma with combination of rifampicin and co-trimoxazole Rajiv Joshi	166
Author's reply M. Ramam, Radhakrishna Bhat, Taru Garg, Vinod K. Sharma, R. Ray, M. K. Singh, U. Banerjee, C. Rajendran	
Vitiligo, psoriasis and imiquimod: Fitting all into the same pathway Bell Raj Eapen	
Author's reply Engin Şenel, Deniz Seçkin	
Multiple dermatofibromas on face treated with carbon dioxide laser: The importance of laser parameters Kabir Sardana, Vijay K. Garg	
Author's reply D. S. Krupa Shankar, A. Kushalappa, K. S. Uma, Anjay A. Pai	
Alopecia areata progressing to totalis/universalis in non-insulin dependent diabetes mellitus (type II): Failure of dexamethasone-cyclophosphamide pulse therapy Virendra N. Sehgal, Sambit N. Bhattacharya, Sonal Sharma, Govind Srivastava, Ashok K. Aggarwal	171
Subungual exostosis Kamal Aggarwal Sanjeey Gupta Vijay Kumar Jain Amit Mital Sunita Gupta	173

Clinicohistopathological correlation of leprosy Amrish N. Pandya, Hemali J. Tailor	174
RESIDENT'S PAGE	
Dermatographism Dipti Bhute, Bhavana Doshi, Sushil Pande, Sunanda Mahajan, Vidya Kharkar	177
FOCUS	
Mycophenolate mofetil Amar Surjushe, D. G. Saple	180
QUIZ	
Multiple papules on the vulva G. Raghu Rama Rao, R. Radha Rani, A. Amareswar, P. V. Krishnam Raju, P. Raja Kumari, Y. Hari Kishan Kumar	185
E-LIDVL	
Net Study Oral isotretinoin is as effective as a combination of oral isotretinoin and topical anti-acne agents in nodulocystic acne Rajeev Dhir, Neetu P. Gehi, Reetu Agarwal, Yuvraj E. More	187
Net Case	
Cutaneous diphtheria masquerading as a sexually transmitted disease T. P. Vetrichevvel, Gajanan A. Pise, Kishan Kumar Agrawal, Devinder Mohan Thappa	187
Net Letters	•
Patch test in Behcet's disease Ülker Gül, Müzeyyen Gönül, Seray Külcü Çakmak, Arzu Kılıç	187
Cerebriform elephantiasis of the vulva following tuberculous lymphadenitis Surajit Nayak, Basanti Acharjya, Basanti Devi, Satyadarshi Pattnaik, Manoj Kumar Patra	188
Net Quiz Vesicles on the tongue Saurabh Agarwal, Krishna Gopal, Binay Kumar	188

The copies of the journal to members of the association are sent by ordinary post. The editorial board, association or publisher will not be responsible for non-receipt of copies. If any of the members wish to receive the copies by registered post or courier, kindly contact the journal's / publisher's office. If a copy returns due to incomplete, incorrect or changed address of a member on two consecutive occasions, the names of such members will be deleted from the mailing list of the journal. Providing complete, correct and up-to-date address is the responsibility of the members. Copies are sent to subscribers and members directly from the publisher's address; it is illegal to acquire copies from any other source. If a copy is received for personal use as a member of the association/society, one cannot resale or give-away the copy for commercial or library use.

Cerebriform elephantiasis of the vulva following tuberculous lymphadenitis

Surajit Nayak, Basanti Acharjya, Basanti Devi, Satyadarshi Pattnaik, Manoj Kumar Patra¹

Departments of Skin and VD and ¹Pathology, MKCG Medical College and Hospital, Berhampur, India

Address for correspondence: Dr. Surajit Nayak, Lecturer, Dept of Skin and VD, MKCG Medical College, Berhampur - 760 010, Orissa, India. E-mail: surajitnyk@yahoo.co.in

Sir,

Genital elephantiasis is an important medical problem in the tropics and usually affects the young and productive age group. Most reported cases occur as an end result of lymphatic obstruction due to various diseases like filariasis, Sexually Transmitted Diseases (STD) such as lymphogranuloma venereum (LGV) and donovanosis as well as malignancies. We report here a case of elephantiasis in a 35 year-old female.

A 35 year-old woman, who had been married for 20 years, reported to the Skin and VD OPD of MKCG Medical College Hospital of Orissa, in the month of May 2007 with complaints of a genital swelling since the past 1.5 years. Her gait was unusually wide and on examination, we found a large, hypertrophied, pendulous, multilobed mass of hypertrophied tissue hanging down and obstructing the vulval cleft [Figure 1]. The swelling was almost of the size of a human brain and comprised two separate parts which arose from both labia majora and were very symmetrical. The whole mass was pyriform in shape, firm and fibrosed, the surface was smooth, shiny and skin-colored with multiple lobular swellings of different sizes over it, resembling big pebble stones. The individual labial swelling was however, hemispherical with a medial vertical smooth

surface apposed with the growth of the other side like that of an adult cerebral hemisphere. We could not visualize the introitus, clitoris and other parts due to the huge size of the swelling and the inability to introduce a speculum. No ulceration was seen on the surface. On examination, inguinal lymph nodes were palpable on both sides and they were matted, firm and nontender. Multiple puckered scars with overhanging margins were seen over both cervical and axillary regions of both sides without any sign of activity or

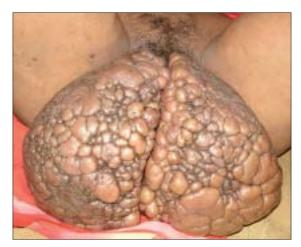

Figure 1: Huge swelling of both labia

How to cite this article: Nayak S, Acharjya B, Devi B, Pattnaik S, Patra MK. Cerebriform elephantiasis of the vulva following tuberculous lymphadenitis. Indian J Dermatol Venereol Leprol 2008;74:188.

discharge. Underlying lymph nodes in respective sites were small, fibrotic and nontender but matted, indicating old healed lesions. As stated by her, she had intermittent fever two years ago with marked weight loss for two months and subsequently, developed one discharging sinus over the left cervical region. She consulted a local physician and was given some antibiotic without any improvement. Subsequently, similar swellings appeared in the opposite side of the neck and axillae and a diagnosis of tubercular lymphadenitis was made. The patient was then discharged after being prescribed an antituberculosis regimen. She adhered to the regimen for the initial intensive phase, i.e., two months at which the lesions healed and she discontinued the therapy without a single follow-up. After two months, she noticed signs of inflammation and swelling of both vulva without any pain but never reported to any doctor and the swellings gradually increased to attain the present size. But since the last few months, she again had low-grade fever with rapid loss of weight, for which she reported to us.

The patient was a housewife with a single child. She and her spouse denied any extramarital exposure. No one in the family had any history of tuberculosis (TB). She was underweight (34 kg) and febrile. There was gross pallor and general physical and systemic examinations did not reveal any other abnormality. Vaginal, urethral and anal orifices appeared normal. Routine laboratory tests of urine and stool were normal. Hemoglobin was 8 gm%; total leukocyte count (TLC) 8600 cells/cubic mm; erythrocyte sedimentation rate (ESR) 80 mm at the end of first hour; Tridot screening for Human Immunodeficiency Virus (HIV), VDRL and serological tests for other STDs were negative. The night blood for microfilaria was negative. Mantoux test was strongly positive with blister formation [Figure 2]. Sputum sample and fine needle aspiration cytology (FNAC) from inguinal lymph node was negative for acid-fast bacilli. X-rays of the chest and pelvic region were normal. A lymph node biopsy showed multiple granulomas comprising epithelioid cells, Langhans giant cells and lymphocytes, some showing central caseation necrosis. An ultra-sonogram of the pelvis was advised which showed fibrosed, atrophic, superficial inguinal lymph nodes. The patient did not allow for biopsy from the vulvar mass. Other biochemical parameters were within the normal range.

A provisional diagnosis of relapsing TB lymphadenitis was made and a presumptive trial of antituberculosis therapy was initiated with a regimen of isoniazid 300 mg, rifampicin 450 mg, etambutol 800 mg and pyrazinamide 800 mg for

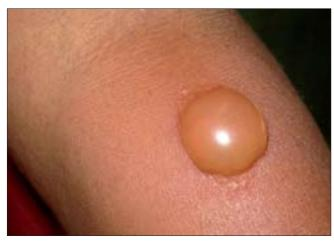

Figure 2: Strongly positive Mantoux test

the 1st two months and followed up with first two drugs for the following four months. After five weeks, there was symptomatic improvement and the patient was without fever and had started gaining weight. Taking into consideration the clinical features, histopathological findings, positive Mantoux and excellent therapeutic response, a confirmed diagnosis of resurgent tuberculous adenitis was made. However, the vulval lesion did not show any response. The patient was advised to complete the regimen and was further scheduled for a vulvectomy by a plastic surgeon after completion of therapy.

Genital elephantiasis is defined as grotesque enlargement of the genitals due to lymphatic channel obstruction from various causes. Although the term 'elephantiasis' was originally used to describe the elephant-like appearance of the legs, the term was subsequently used to describe the similar enlargement of the arm, chest, breast, penis, scrotum and vulva.[1] The term "esthiomene" is applied when genital elephantiasis is associated with ulceration in genital labia in females^[3,4] and is derived from a Greek verb, which means "to eat" and evoking the idea of something being gnawed, eroded or ulcerated.^[5] The majority of the cases are due to filariasis; however, a small but significant proportion of patients develop genital elephantiasis due to bacterial sexually transmitted infections (STIs), mainly lymphogranuloma venereum (LGV) and donovanosis. STIrelated genital elephantiasis should be differentiated from elephantiasis due to other causes, including filariasis, tuberculosis, hematological malignancies, iatrogenic or dermatological diseases. [6] Irrespective of etiology, the basic process remains the same, i.e., permanent obstruction of lymphatic channels \rightarrow lymphatic stasis \rightarrow stimulation of growth of fibroblasts \rightarrow destruction of lymph nodes \rightarrow lymphedema and elephantiasis.

In a patient with genital elephantiasis, the importance of taking proper history and thorough clinical examination cannot be overemphasized as it may help to find the cause for the elephantiasis. Rarely, genital elephantiasis has also been described as a complication of syphilis and infection with nonLGV strains of *C. trachomatis*. Laboratory investigations like microscopy of tissue smear and nucleic acid amplification test for donovanosis and serology and polymerase chain reaction for LGV may help in the diagnosis. However, in the absence of laboratory facilities in endemic areas, diagnosis largely depends on clinical characteristics.

Elephantiasis associated with tuberculosis, closely resembles elephantiasis due to LGV, as both are associated with inguinal lymphadenitis. However, a reactive Mantoux test, suggestive histopathology, isolation of *Mycobacterium tuberculosis* by polymerase chain reaction (PCR) or culture and response to antituberculosis therapy are confirmatory for tuberculosis. ^[7,8] In the context of tuberculosis, it must be remembered that the disease can also produce pseudoelephantiasis (*i.e.*, elephantiasis of genitalia secondary to genital pathology) with a similar clinical presentation. ^[9,10]

Genital elephantiasis is a significant medical problem and persons affected may become a major burden to their family and community, especially when the disease interferes with their economic livelihood. At present, surgery is the only effective option for patients like this one, in whom the disorder is disabling, persistent and psychologically devastating.

REFERENCES

- 1. Rough HB. Elephantiasis. Int J Dermatol 1992;31:845-52.
- Sarkar R, Kaur C, Thami GP, Kanwar AJ. Genital elephantiasis. Int J STD AIDS 2002;13:427-9.
- 3. Kanwar AJ, Singh OP. Esthiomene: A report of two cases. Castellania 1977;5:241.
- 4. Rajam RV, Rangiah PN. Monograph of Lymphogranuloma venereum. WHO: Geneva; 1955.
- Osaba AO. Lymphogranuloma venereum. *In*: Holmes KK, Mardh PA, editors. International perspectives of neglected sexually transmitted diseases. Washington: Hemisphere Publishing Corporation; 1983. p. 193-204.
- Gupta S, Ajith C, Kanwar AJ. Genital elephantiasis and sexually transmitted infections-revisited. Int J STD AIDS 2006;17:157-65.
- Richens J. Genital manifestations of tropical diseases. Sex Transm Infect 2004;80:12-7.
- 8. Gupta M, Chandalia BS. Scrofuloderma leading to lymphedema of external genitalia and lower extremities. Plast Reconstr Surg 1977;59:436-8.
- 9. Naik RPC, Srinivas CR, Balachandran C, Narayan PK. Esthomene resulting from cutaneous tuberculosis of external genitalia. Genitourin Med 1987;63:133-4.
- 10. Shah BH, Shah DM. Pseudoelephantiasis of vulva of tuberculous etiology. Indian J Dermatol Venereol Leprol 1968;34:245-7.