Median raphe cyst of penis

Sir,

Median raphe cyst is a rare, benign congenital cyst presenting most commonly on the ventral aspect of penile shaft. These lesions present mostly in young men, whereas some cases in children have also been reported. It was first described by Mermet in 1895¹ and by Lantin and Thompson in 1956.² It usually presents anywhere along the median raphe, i.e., in the midline from the urethral meatus extending ventrally to the anus.^{3,4}

Two married men aged 26 years and 30 years presented with a round swelling on the penis for 8 and 10 years, respectively. The swelling gradually increased in size and was associated with pain and discomfort during sexual intercourse. There was no history of trauma, infection or other relevant clinical history.

Cutaneous examination of the first patient revealed a single well-defined non-tender smooth globular cystic lesion measuring $1 \text{ cm} \times 1 \text{ cm}$ on the ventral aspect of prepuce with overlying normal skin [Figure 1a]. Transillumination test was positive. Cutaneous examination in the second patient revealed a single

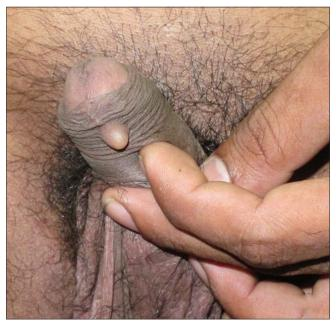

Figure 1a: Case 1: Single well-defined smooth globular cystic lesion measuring 1 cm \times 1 cm, on the ventral aspect of prepuce (preputial cyst)

Access this article online	
Quick Response Code:	Code: Website: www.ijdvl.com
	DOI: 10.4103/0378-6323.193627

well-defined non-tender smooth globular cystic lesion measuring $0.5 \text{ cm} \times 0.5 \text{ cm}$ on the ventral aspect of glans penis in a parametaal location [Figure 1b]. Excision biopsy was undertaken in both the patients.

Histopathology of the lesions showed compact stratum corneum overlying acanthotic epidermis with evidence of a disrupted cyst in the dermis showing an epithelial lining of stratified squamous and columnar (mixed) cells [Figure 2a and b]. The postoperative follow-up revealed no recurrence in the first patient at 1-year follow-up and the second patient was lost to follow-up [Figure 3].

Median raphe cysts are rarely reported since they are usually asymptomatic. They are not noticed during childhood and usually present during adulthood with difficulty in micturition and difficulty in having sexual intercourse. The most common location of such cysts is the ventral aspect of penile shaft and in the parametal position.⁵



Figure 1b: Case 2: Single well-defined smooth globular cystic lesion measuring 0.5 cm \times 0.5 cm, on the tip of prepuce (parametal cyst)

This is an open access journal, and articles are distributed under the terms of the Creative Commons Attribution-NonCommercial-ShareAlike 4.0 License, which allows others to remix, tweak, and build upon the work non-commercially, as long as appropriate credit is given and the new creations are licensed under the identical terms.

For reprints contact: reprints@medknow.com

How to cite this article: Tarate DC, Tambe SA, Nayak CS. Median raphe cyst of penis. Indian J Dermatol Venereol Leprol 2018;84:380-1. **Received:** December, 2015. **Accepted:** July, 2016.

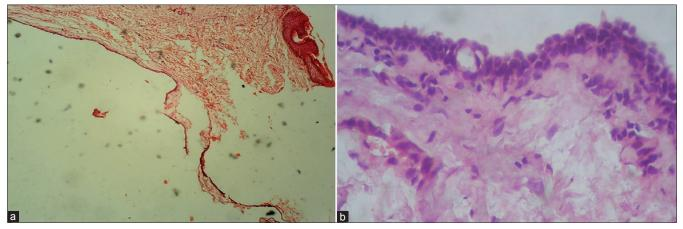

Figure 2: (a) Evidence of a disrupted cyst in the dermis. (b) Cyst wall showing epithelial lining of stratified squamous and columnar cells (mixed), (H and E, ×400)

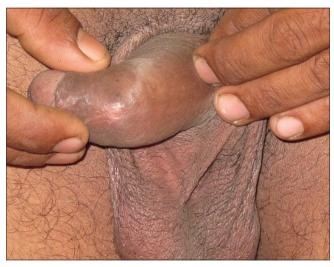

Figure 3: Follow-up of first patient at 1 year

These cysts were previously reported as genito-perineal cyst of the median raphe, mucous cyst of the penis and parametal cyst.⁶

Various theories have been considered as the exact pathogenesis is not known. According to Lantin and Thompson, median raphe cyst occurs in the process of separation of the foreskin from the glans penis,² Littre theorizes its occurrence due to the presence of ectopic periurethral glands.⁴ The tissue trapping theory attributes its occurrence either due to a defective fusion of the urethral folds or an anomalous outgrowth of the epithelium that becomes sequestrated and independent after the primary closure of the median raphe. This theory also explains the different types of epithelial lining it has: (1) pseudostratified columnar epithelium (trapping of distal urethral cells), (2) squamous cell epithelium (trapping of distal urethral cells), (3) glandular epithelium (trapping of periurethral glands) and (4) the mixed type.

Treatment options include simple aspiration, wide local excision and marsupialization or deroofing for deeply located large cysts. Postoperative complications such as urethrocutaneous fistula, gaping sinuses and recurrences are seen with deroofing and aspiration of the cyst.⁵ Complete local excision with primary closure is the treatment of choice.

Financial support and sponsorship Nil.

Conflicts of interest

There are no conflicts of interest.

Deepali Chandrakant Tarate, Swagata Arvind Tambe, Chitra Shivanand Nayak

Department of Dermatology, Topiwala National Medical College and B.Y.L. Nair Hospital, Mumbai, Maharashtra, India

Correspondence: Dr. Deepali Chandrakant Tarate, Ashtavinayak Society, Flat No. 1801, Ekta Nagar, Kandivali (West), Mumbai - 400 067, Maharashtra, India. E-mail: drdeepalitarate9@gmail.com

References

- Mermet P. Congenital cysts of the genitoperineal raphe. Rev Chir 1895;15:382-435.
- Lantin PM, Thompson IM. Parameatal cysts of the glans penis. J Urol 1956;76:753-5.
- Nagore E, Sánchez-Motilla JM, Febrer MI, Aliaga A. Median raphe cysts of the penis: A report of five cases. Pediatr Dermatol 1998;15:191-3.
- Kirkham N. Tumors and cysts of the epidermis. In: Elder D, Elenitsas R, Jasorsky C, Jonhson B, editors. Lever's Histopathology of Lever. 8th ed. Philadelphia: Lippincott-Raven; 1997. p. 685-746.
- Shao IH, Chen TD, Shao HT, Chen HW. Male median raphe cysts: Serial retrospective analysis and histopathological classification. Diagn Pathol 2012;7:121.
- Otsuka T, Ueda Y, Terauchi M, Kinoshita Y. Median raphe (parameatal) cysts of the penis. J Urol 1998;159:1918-20.