# Lymphangiomas: Rare presentations in oral cavity and scrotum in pediatric age group

Ankush Arunrao Kurude, Meghana Madhukar Phiske, Ketan Kallapa Kolekar, Chitra Shivanand Nayak

Department of Dermatology, Topiwala National Medical College and B.Y.L. Nair Ch. Hospital, Mumbai, Maharashtra, India

## **Abstract**

The incidence of lymphangioma is 1.2 to 2.8/1000 newborns. They present at birth/before 2 years, with predilection for the head and neck (50%–70%). The buccal mucosa is the second most common site reported (14 cases reported) after the anterior two-thirds of tongue. The scrotum is a rare site with less than 50 cases reported (till 2002). Involvement of vital structures, aesthetic, and functional requirements may necessitate treatments such as surgical excision, radiation, cryotherapy, electrocautery, sclerotherapy, embolization, ligation, and laser. Two rare cases – the first being primary, late-onset buccal lymphangioma, with vesicular presentation, and the second being genital lymphangioma involving the right side of scrotum, thigh, and groin with extension to the left groin – are highlighted.

Key words: Buccal mucosa, lymphangiomas, scrotum

# Correspondence:

Dr. Meghana Madhukar Phiske, Department of Dermatology, OPD 14, 2<sup>nd</sup> Floor, OPD Building, Topiwala National Medical College and B.Y.L. Nair Ch. Hospital, Mumbai - 400 008, Maharashtra, India. E-mail: phiskemeghana@gmail.

# Introduction

Lymphangiomas, first described by Redenbacher in 1828, are benign congenital or hamartomatous malformation of lymphatic vessels, arising from sequestration of lymphatic tissue. Their incidence ranges from 1.2 to 2.8/1000 newborns. Approximately 50% are present at birth and 90% are diagnosed before the age of 2 years. They are most frequently found in the neck (75%) and axillae (15%). The oral cavity is rarely involved, the most common involved site being tongue. The less commonly involved sites include palate, buccal mucosa, gingiva, floor of mouth, and lips.

We found 24 cases of lymphangiomas of buccal mucosa reported till date [Table 1], of which 6 were children as per available data.

We found less than 65 cases of primary genital lymphangiomas till date, of which 12 cases had scrotal and thigh/inguinal involvement [Table 2].

Access this article online		
Quick Response Code:	Website: www.ijdvl.com	
	DOI: 10.4103/ijdvl.IJDVL_139_18	

Involvement of vital structures or aesthetic/functional requirements may necessitate treatment. <sup>4</sup> Two rare cases, one of bilateral buccal lymphangioma and the other, a lymphangioma involving scrotum, groin, and thigh with bony involvement, are reported. The cases presented to the skin OPD, TNMC, and B.Y.L. Nair Ch. Hospital, Mumbai.

# **Case Reports**

## Case 1

A 15-year-old boy presented with asymptomatic raised lesions over the right side of scrotum and the right thigh since 4 years, with history of discharge from the scrotal lesions. Cutaneous examination revealed multiple, 2–3 mm, flat topped, yellowish-white papules with smooth surface, arranged in serpiginous pattern on the

This is an open access journal, and articles are distributed under the terms of the Creative Commons Attribution-NonCommercial-ShareAlike 4.0 License, which allows others to remix, tweak, and build upon the work non-commercially, as long as appropriate credit is given and the new creations are licensed under the identical terms

For reprints contact: reprints@medknow.com

How to cite this article: Kurude AA, Phiske MM, Kolekar KK, Nayak CS. Lymphangiomas: Rare presentations in oral cavity and scrotum in pediatric age group. Indian J Dermatol Venereol Leprol 2020;86:230.

Received: March, 2018. Accepted: July, 2019.

right hemiscrotum along with scrotal edema [Figure 1a]. Multiple, discrete, skin-colored, soft, cystic papules, 3–7 mm were seen over the right upper thigh. At 51 cm, the midthigh girth of the right lower limb was much greater than the midthigh girth of the left lower limb, which was 44 cm. The left groin showed a single large, 15 × 7 cm cystic swelling [Figure 1b]. Testicular examination was normal. Ultrasonography of the right inguinoscrotal region showed a large thick-walled hyperechoeic collection with internal echoes and septation within the right hemiscrotum. The right scrotal wall appeared thickened with evidence of edema. Subcutaneous edema was noted over both the right and left inguinal regions (left more than

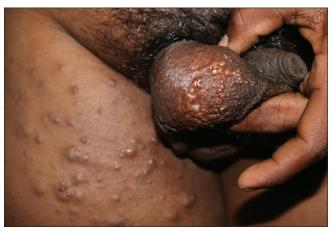

Figure 1a: Multiple, 2–3 mm, flat topped, yellowish-white papules arranged in serpiginious pattern on right hemiscrotum

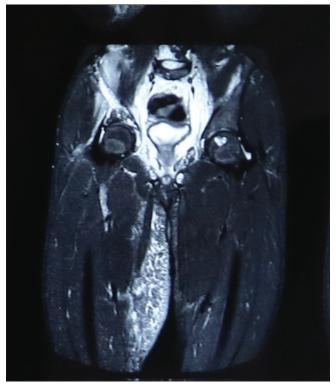

Figure 2a: Hyperintense mass lesion involving entire pelvis, including iliac (right more than left) and ischial bones

right). Magnetic resonance imaging (MRI) of the scrotum and local parts revealed diffuse multicompartmental T2 hyperintense infiltrative mass lesion with mild postcontrast enhancement involving the pelvis, ileum, ischial bones, subcutaneous and intermuscular planes, anterior (medial and lateral) aspect of bilateral thigh, and both scrotal sacs consistent with clinical diagnosis of

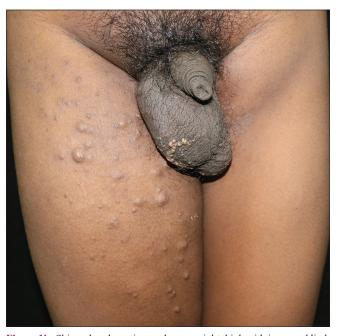

**Figure 1b:** Skin-colored, cystic papules over right thigh with increased limb girth and single, 15 cm × 7 cm, cystic swelling in left groin

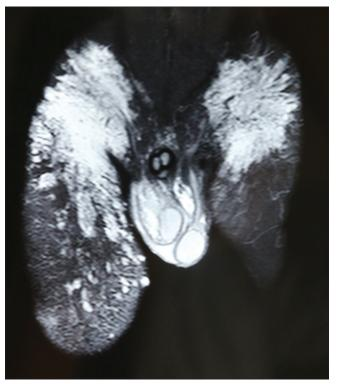

Figure 2b: Hyperintense mass lesion in scrotal sacs

cystic lymphangiomas [Figure 2a and b]. Histopathologic examination from the lesions over the thigh and scrotum showed numerous collapsed, irregular dilated lymph channels with flattened endothelial cells suggestive of lymphangioma [Figure 3]. Plastic surgeons opined that surgical treatment would be considered if the lesions become symptomatic.

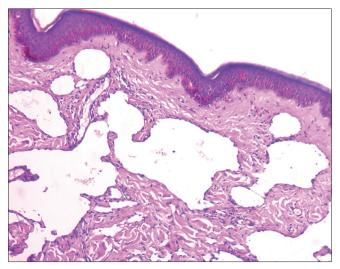

Figure 3: Biopsy (H and E, ×100) – numerous collapsed, irregular dilated channels in the upper dermis with flattened endothelial cells

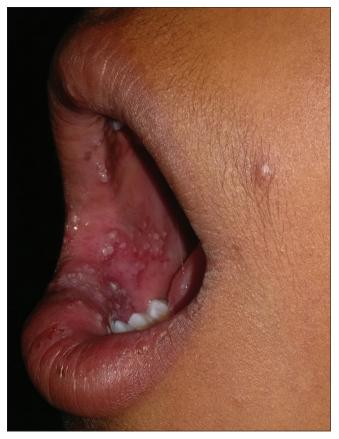

Figure 4a: Multiple, soft, flesh-colored, 2–3 mm papules extending in linear fashion from inner aspect of right lower lip to buccal mucosa

Table 1: Details of total number of lymphangioma of buccal mucosa cases reported in the literature

Year	Name of the author	Age/sex	No. of cases
1979	Pereira JC et al.	NA/NA	1
1995	Tasar F et al.	10/female	1
1997	Brennan et al.	NA	8
2001	Harashima T et al.	10/female	1
2006	Bozkaya et al.	21/male	1
2008	Torres-Doming et al.	NA	2
2010	Dogan et al.	35/female	1
2012	Coskunses et al.	47/male	1
2013	Haranal et al.	28/female	1
2014	SS Yoganna et al.	14/male	1
2015	Mandeep K et al.	17/male	1
2015	Babu DB et al.	60/male	1
2015	Pammar C et al.	45/female	1
2016	Anju Devi et al.	17/female, 6/female	2
2018	Kolay S et al.	32/female	1

NA: not available

Table 2: Details of total number of cases of genital lymphangioma involving both scrotum and inguinal area/thigh

Year	Name of the author	Age/sex	No. of cases
1956	Gueukdjian SA et al.	NA	1
1957	Fertitta S et al.	NA	1
1957	AA Abantanga	NA	1
1987	Sheth S et al.	NA	1
1997	Hurwitz RS et al.	Children	4
2007	Vikicevic J et al.	10/male	1
2014	I Patoulias et al.	4, 9, 13/male	3

NA: not available

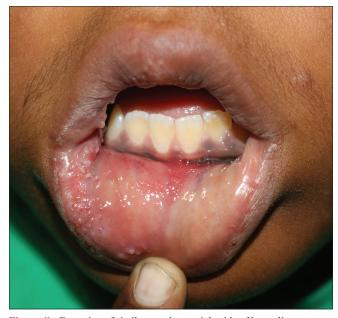

Figure 4b: Extension of similar papules on right side of lower lip

## Case 2

A 10-year-old boy presented for evaluation of asymptomatic lesions on the right buccal mucosa with swelling of cheek and lips on the right side since 1 year. The lesions had gradually increased to the present size, with gradual involvement of left buccal mucosa also. He had difficulty in mastication. Cutaneous examination revealed multiple, soft, flesh-colored, 2–3 mm papules extending in a linear fashion from the inner aspect of the right lower lip to the buccal mucosa, with discrete papules adjacent to the linear lesions [Figure 4a and b]. Few similar papules were seen on the left buccal mucosa. There was associated edema of the right cheek and right side of upper and lower lip. Biopsy was consistent with lymphangioma. Ultrasound showed multiple, unilocular, sub centimeter sized, noncommunicating cystic spaces in the submucosal and intramuscular planes in the right cheek, with few similar spaces also seen on the left submucosal plane. MRI lymphangiography showed abnormal T2 hyperintense lesions involving bilateral buccal mucosa with minimal postcontrast enhancement without any bony involvement. One USG-guided sclerotherapy treatment using injection

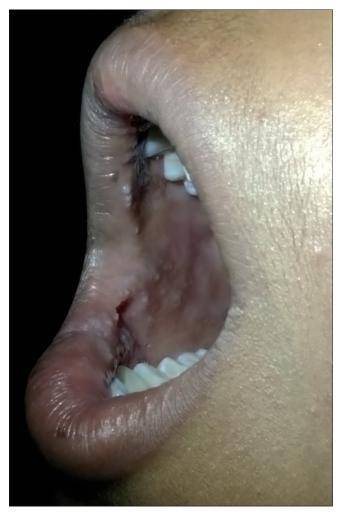

Figure 5: Postsclerotherapy (end of 6 months) using polidoconol with marked reduction in right buccal mucosa lesions

polidocanol (40% dilution) was done by the radiology department with marked reduction in lesions, clinically and radiologically, at the end of 6 months [Figure 5].

#### **Discussion**

Buccal lymphangiomas with different presentations have been reported in children. Cases reported by Yoganna *et al.* and Kaur *et al.* in 2014 and 2015 had congenital and acquired unilateral buccal lymphangioma presenting as diffuse swelling with overlying translucent papules,<sup>5,6</sup> with similar lesions on the right commissural region of the lip.<sup>6</sup> Devi *et al.* in 2016 reported two unilateral cases, one with palatal extension.<sup>3</sup> Our case was primary, late onset, with vesicles over both cheeks, extending on the inner aspect of the right side of the lower lip, but with unilateral cheek swelling.

Of the 30 cases of genital lymphangiomas, most had scrotal lymphangiomas; few had inguinoscrotal and penoscrotal presentation. Vikicevic *et al.* reported similar presentation like ours, but with the additional feature of cryptorchidism. Sheth *et al.* reported a cystic hygroma involving the soft tissue of thigh, scrotum, and pelvis on ultrasonogram. Similar areas of involvement were seen in our case, with the additional finding of pelvic bone involvement. Our case had late onset and predominant involvement of the right side of scrotum, thigh, and groin with extension to the left groin, leading to limb girth discrepancy, with additional evidence of pelvic bone involvement on MRI with contrast.

Morphological classification of lymphangiomas includes macrocystic, microcystic, and mixed variants.

They can be categorized into capillary, cavernous, and cystic lymphangioma, the clinical features being mentioned in Table 3.6

Table 3: Types of lymphangiomas with their clinical features

Type of lymphangioma Clinical features

Capillary Pink/flesh-colored clustered papules/vesicles resembling frog spawn

Cavernous Subcutaneous rubbery nodules without surface/texture change

Cystic Larger than cavernous lymphangiomas, commonly occurring in head and neck region

Table 4: Differential diagnosis of oral and scrotal lymphangiomas		
Type of lymphangioma	Differential diagnosis	
Oral	Lipomas, salivary retention phenomena, hemangiomas	
Scrotal	Hernia, hydrocoele, hematocoele, spermatocoele, and varicocoele, torsion, teratomas, enlargement of rete testis, intra/extra-testicular dermoid and epidermoid cysts, lymphoedema of thigh or scrotal skin	

Table 4 includes differential diagnosis of oral and scrotal lymphangiomas.<sup>2,5</sup>

Biopsy confirms diagnosis, ultrasonography detects cystic nature and fluid component, and helps in planning the surgical approach in scrotal lymphangiomas. Angiography rules out vascular lesions and computed tomography/MRI detects extension to adjacent structures.<sup>2</sup>

Treatment includes surgical excision, radiation, cryotherapy, electrocautery, sclerotherapy, embolisation, ligation, lasers, and observation.<sup>9</sup>

For recurrent, residual, unresectable/surgically challenging lesions, sclerotherapy with 25% dextrose, hypertonic saline, bleomycin, and picibanil (OK-432) is recommended.<sup>4</sup> Sclerotherapy leads to total regression of lesions, as endothelial lining of lymphangiomas is vulnerable to chemical irritants. Polidocanol (hydroxypolyathoxydodecan) is a liquid surfactant that acts as an endothelial irritant inducing thrombosis and fibrosis around the vascular space into which it is injected. Jain achieved a volume reduction of 96%–100% in three patients with lymphangiomas with polidocanol.<sup>10</sup>

## Conclusion

Awareness of occurrence of lymphangiomas at rare sites like oral cavity/scrotum is important to avoid misdiagnosis and for initiation of appropriate treatment.

# Declaration of patient consent

The authors certify that they have obtained all appropriate patient consent forms. In the form the patients have given their consent for their images and other clinical information to be reported in the journal. The patients understand that their names and initials will not be published and due efforts will be made to conceal their identity, but anonymity cannot be guaranteed.

# Financial support and sponsorship

Nil

#### Conflicts of interest

There are no conflicts of interest.

## References

- Grasso DL, Pelizzo G, Zocconi E, Schleef J. Lymphangiomas of the head and neck in children. Acta Otorhinolaryngol Ital 2008;28:17-20.
- Patoulias I, Prodromou K, Feidantsis T, Kallergis I, Koutsoumis G. Cystic lymphangioma of the inguinal and scrotal regions in childhood – Report of three cases. Hippokratia 2014;18:88-91.
- Devi A, Narwal A, Yadav AB, Singh V, Gupta A. Classical cases of lymphangioma – As multiple vesicular eruptions. J Clin Diagn Res 2016;10:ZD22-3.
- Dogan N, Durmaz CE, Sencimen M, Ucok O, Okcu KM, Gunhan O, et al. The treatment of recurrent lymphangioma in the oral buccal mucosa by cryosurgery: A case report. OHDMBSC 2010;9:7-10.
- Yoganna SS, Rajendra Prasad RG, Sekar B. Oral lymphangioma of the buccal mucosa a rare case report. J Pharm Bioallied Sci 2014;6:S188-91.
- Kaur M, Gombra V, Subramanyam RV, Hasan S. Lymphangioma of the buccal mucosa-A case report and review of literature. J Oral Med Oral Surg Oral Pathol Oral Radiol 2015;1:123-5.
- 7. Vikicevic J, Milobratovic D, Vukadinovic V, Golubovic Z, Krstic Z. Lymphangioma scroti. Pediatr Dermatol 2007;24:654-6.
- Sheth S, Nussbaum AR, Hutchins GM, Sanders RC. Cystic hygromas in children: Sonographic-pathologic correlation. Radiology 1987;162;821-4.
- 9. Haroon S, Hasan SH. Lymphangioma circumscriptum in the scrotum: A case report. J Med Case Rep 2012;6:233.
- Wiegand S, Eivazi B, Zimmermann AP, Sesterhenn AM, Werner JA. Sclerotherapy of lymphangiomas of the head and neck. Head Neck 2011;33:1649-55.