Adult-onset Still's disease presenting as blotchy and flagellate pigmentation

Sir,

A 17-year-old girl presented to the dermatology department with fever, moderately itchy rash on the trunk, lower limbs and hands associated with pain and swelling of joints of upper and lower limbs for the past 3 months. She also had history of loss of weight and appetite. However, there was no photosensitivity, malar rash or muscle weakness. Her previous investigations revealed anemia [hemoglobin (Hb) 6 g%] and neutrophilic leukocytosis (30,000/cmm with 85% neutrophils). She was treated with oral antibiotics and a transfusion of 2 units of packed red blood cells. Computed tomography scan of the abdomen at that time revealed mesenteric lymphadenopathy for which she was

empirically treated with antitubercular therapy for 2 weeks. Her condition did not improve with antitubercular therapy. As fever and rash continued to progress, she presented to us. On examination, she was febrile (101°F) and had pallor. She had tenderness and mild swelling of interphalangeal joints of hands, right knee and right ankle joint. There was diffuse non-cicatricial alopecia on scalp. Cutaneous examination revealed symmetrical dusky erythematous plaques with central semi-adherent scaling on trunk, lower limbs, nape of neck and dorsum of hands [Figures 1 and 2]. There were linear streaks extending from the plaques in a flagellate pattern [Figure 2]. There was no organomegaly or lymphadenopathy. She was found to have anemia (Hb 9.0

g%), high total leucocyte count (22,240/cmm, neutrophilia 88%), high erythrocyte sedimentation rate (150 mm) and a very high serum ferritin (30,879 ng/mL). Her rheumatoid arthritis factor and antinuclear antibodies were negative and liver function tests were within normal limits. Histopathology from a skin biopsy specimen showed many necrotic (dyskeratotic) keratinocytes in the superficial epidermis specifically in the stratum corneum and upper spinous layer with a moderate perivascular infiltrate of neutrophils, eosinophils and lymphocytes in the superficial dermis [Figure 3]. Alcian blue–periodic acid–Schiff stain revealed moderate increase in dermal mucin.

A diagnosis of adult-onset Still's disease was considered in view of fever and polyarthritis without evidence of infection, autoimmune disease or malignancy. Her clinical and laboratory parameters fulfilled the Yamaguchi's diagnostic criteria (fulfilled three major and two minor criteria) for the disease.¹ Diagnosis was supported by very high serum ferritin level. She was started on oral steroids (prednisolone 1 mg/kg/day) and methotrexate 15mg weekly. Fever subsided in 5 days and joint pain improved with near-complete clearance of skin lesions in 1 month.

Adult-onset Still's disease is a rare systemic inflammatory disease of unknown etiology with an estimated prevalence

of 1.5 cases per 100,000–1000,000 people. It has a bimodal age distribution with 2 peaks, the first peak affecting people within 15 to 25 years of age and the second peak affecting people within 36 to 46 years of age. The disease affects females more than males.² Severe joint pain is a prominent feature seen in all patients. The most commonly involved joints are the knees, wrists, ankles, elbows and distal interphalangeal joints of the hand. Adult-onset Still's disease is classically associated with an evanescent salmon colored rash that usually appears with the spikes of fever, but it can have atypical cutaneous manifestations in about 14% of cases. Persistent pruritic plaques some with a flagellate appearance resembling our patient have been described in various case series.3 Other commonly reported cutaneous manifestations are nonpruritic persistant erythema, 4 urticarial papules, lichenoid papules, pigmented plaques, prurigo pigmentosa-like,⁵ lichen amyloidosis like and dermatomyositis like rash with dusky red macules photodistributed location.³ The histopathological spectrum of cutaneous lesions of ASOD has been recently described and the characteristic histopathological features of persistent pruritic plaque have been identified as dyskeratotic keratinocytes in the upper epidermal layer in most of the cases with perivascular infiltrate of lymphocytes, neutrophils and eosinophils. Increase in dermal mucin deposition was noted in 50% of the cases.6 This specific

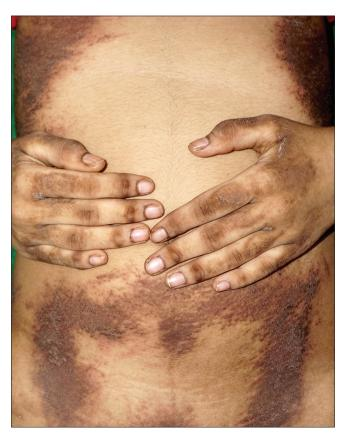

Figure 1: Blotchy hyperpigmentation and dusky erythematous plaques on abdomen and hands

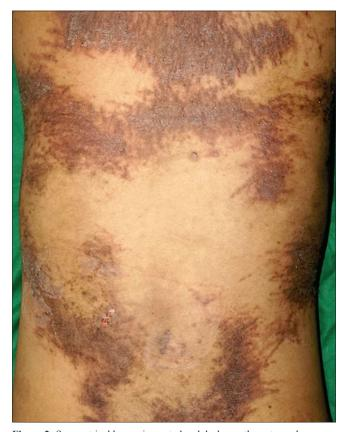

Figure 2: Symmetrical hyperpigmented and dusky erythematous plaques on back with linear streaks extending in a flagellate pattern

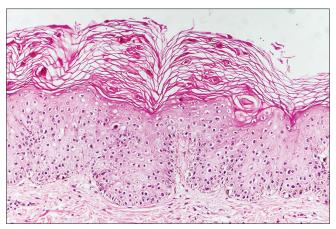

Figure 3: Necrotic keratinocytes in the stratum corneum and spinous layer (H and E, ×400)

cutaneous feature has been found to be associated with worse prognosis and usually requires systemic treatment. Management and further prognosis is determined by the extent of joint involvement. Systemic corticosteroid is the mainstay of treatment. Disease-modifying antirheumatic drugs such as methotrexate, azathioprine, cyclosporine and cyclophosphamide may be used for maintenance therapy when required. 8

Declaration of patient consent

The authors certify that they have obtained all appropriate patient consent forms. In the form, the patient has given her consent for her images and other clinical information to be reported in the journal. The patient understands that name and initials will not be published and due efforts will be made to conceal identity, but anonymity cannot be guaranteed.

Financial support and sponsorship Nil.

Conflicts of interest

There are no conflicts of interest.

Suman Patra, Neetu Bhari, Pratik Mohta, Sanjay Singh, M. Ramam, Shipra Agarwal¹

Departments of Dermatology and Venereology and ¹Pathology, All India Institute of Medical Sciences, New Delhi, India Correspondence: Dr. Neetu Bhari,
Department of Dermatology and Venereology, All India Institute
of Medical Sciences, Room No: 4070, 4th Floor Teaching Block,
New Delhi, India.
E-mail: drntbhari@gmail.com

References

- Yamaguchi M, Ohta A, Tsunematsu T, Kasukawa R, Mizushima Y, Kashiwagi H, et al. Preliminary criteria for classification of adult Still's disease. J Rheumatol 1992;19:424-30.
- Owlia MB, Mehrpoor G. Adult-onset Still's disease: A review. Indian J Med Sci 2009;63:207-21.
- Narváez Garcia FJ, Pascual M, López de Recalde M, Juarez P, Morales-Ivorra I, Notario J, et al. Adult-onset Still's disease with atypical cutaneous manifestations. Medicine (Baltimore) 2017;96:e6318.
- Fujii K, Konishi K, Kanno Y, Ohgou N. Persistent generalized erythema in adult-onset Still's disease. Int J Dermatol 2003;42:824-5.
- Tomaru K, Nagai Y, Ohyama N, Hasegawa M, Endo Y, Tamura A, et al. Adult-onset Still's disease with prurigo pigmentosa-like skin eruption. J Dermatol 2006;33:55-8.
- Woods MT, Gavino AC, Burford HN, Hughey SL, Mercado P, Danila M, et al. The evolution of histopathologic findings in adult Still disease. Am J Dermatopathol 2011;33:736-9.
- Lee JY, Yang CC, Hsu MM. Histopathology of persistent papules and plaques in adult-onset Still's disease. J Am Acad Dermatol 2005;52:1003-8.
- Gopalarathinam R, Orlowsky E, Kesavalu R, Yelaminchili S. Adult onset Still's disease: A review on diagnostic workup and treatment options. Case Rep Rheumatol 2016;2016:6502373.

This is an open access journal, and articles are distributed under the terms of the Creative Commons Attribution-NonCommercial-ShareAlike 4.0 License, which allows others to remix, tweak, and build upon the work non-commercially, as long as appropriate credit is given and the new creations are licensed under the identical terms.

Access this article online	
Quick Response Code:	Website:
	www.ijdvl.com
	DOI:
£2888888	10.4103/ijdvl.IJDVL_513_18
EDMO # 35 kg	

How to cite this article: Patra S, Bhari N, Mohta P, Singh S, Ramam M, Agarwal S. Adult-onset Still's disease presenting as blotchy and flagellate pigmentation. Indian J Dermatol Venereol Leprol 2019;85:626-8.

Received: August, 2018. Accepted: May, 2019.

@ 2019 Indian Journal of Dermatology, Venereology and Leprology | Published by Wolters Kluwer - Medknow