Oral lichenoid reactions to talcum powder: A usual report with unusual history

Sir,

We report a case of oral lichenoid reaction in a 41-year-old male patient who reported to the Department of Oral Medicine and Radiology, Indira Gandhi Institute of Dental Sciences, Puducherry. He presented with a complaint of oral pigmentation associated with a burning sensation. The history obtained from him, revealed a unique application of talcum powder intraorally with the belief that it will whiten his teeth. He reported applying this for 2 weeks for a period of 10 minutes, before brushing his teeth and later washing it off with water. On examination, dimensionally dissimilar grayish-white lesions were seen bilaterally on the buccal mucosae and the attached gingiva of all teeth. The lesions had no clinically detectable pattern and surrounding mucosa was normal [Figure 1a and b]. They were provisionally diagnosed as "lichenoid reactions," whereas lichen planus, stomatitis venenata and discoid lupus erythematosus were considered as differential diagnoses. The lesions were biopsied, and the histopathology showed orthokeratosis, acanthosis in spinous layer, "finger-like" rete ridges, basal cell degeneration, and juxtaepithelial band of chronic inflammatory cells [Figure 2a and b], suggestive of lichen planus. The final diagnosis of "oral lichenoid lesions histopathologically only compatible with lichen planus" was considered (as per WHO criteria). A patch test (antigen kit - Systopic labs, Delhi) was done, which was found to be negative for standard antigens [Figure 3a and b]. The manufacturer details on the talcum powder, revealed the following compounds - (1) titanium dioxide, (2) calcium carbonate, (3) magnesium stearate, (4) alumina, silica, (5) vinyl dimethicone polymer and fragrance mix. These compounds were obtained (as

raw samples from the Department of Chemistry, Puducherry) and applied with a petroleum jelly (as per Goossens¹) for another patch test. The results showed an erythema reaction (graded as + as per Wilkinson and colleagues) to titanium dioxide (1), magnesium stearate (3), and negative to other 3 ingredients after 48 hours of application [Figure 3c]. The patient was counselled regarding the lesions and was advised cessation of intraoral usage of the powder. The lesions showed regression in 3 weeks [Figure 4]. The patient was advised repeated open application tests (ROATs) but he did not consent to the procedure as the lesions had regressed completely.

Oral lichenoid reaction is a clinical and histologic analogue of oral lichen planus (OLP), but has an associated cause and predicted outcome. The lichenoid lesions are examples of late reaction, manifesting similar to type IV hypersensitive reaction, lichen planus.

Literature search revealed that diagnostic criteria are not universal for oral lichenoid reactions and lichen planus.² WHO-modified classification is advised in reporting these lesions.³ Drug interactions resulting in oral lesions clinically similar to lichen planus were first mentioned by Almeyda and Levantine (1971). Pinkus (1973) described that the oral mucosa or skin may exhibit

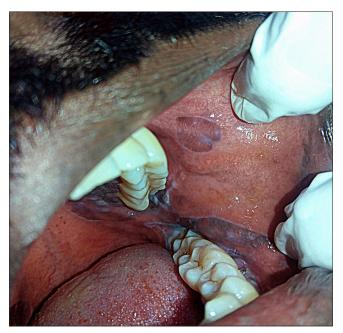

Figure 1a: Clinical view of the initial lesions on the left buccal mucosa

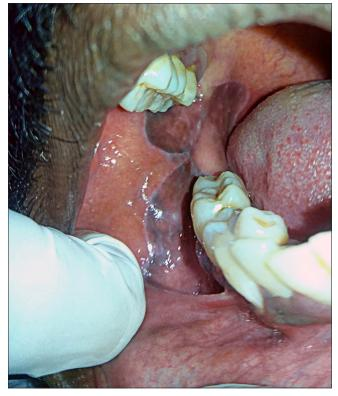

Figure 1b: Clinical view of the initial lesions on the right buccal mucosa

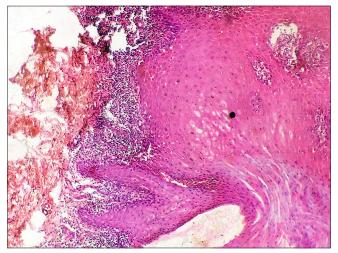

Figure 2a: Histopathology of lesion, under H and E staining at 40x magnification



Figure 3a: Patch test- applied with standard reagents

similar clinical and microscopic alterations as that of lichen planus.⁴ Currently, "oral lichenoid lesions" is the apt diagnostic term.

Oral reactions in our case were a consequence of lack of patient's knowledge regarding the chemical components of the talcum powder and the presumed false outcome of teeth whitening. The manufacturer's label clearly stated denial of application in any mucosal sites, but also mentioned a tag "lightening skin tone" which was misunderstood by the user. The association of an allergic compound triggering lichen planus and regression of the lesion without any intervention, can be used to differentiate oral lichenoid reactions from oral lichen planus.

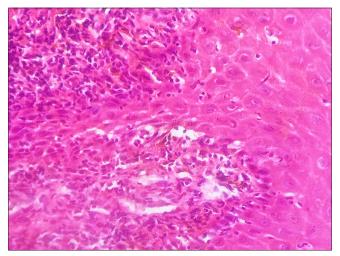

Figure 2b: Histopathology of lesion, under H and E staining at 100x magnification, showing sub-epithelial band of lymphocytes



Figure 3b: Negative results of patch test (with standard reagents)

The compounds implicated in patch testing, especially titanium dioxide, have to be considered as there is an evidence of reported damage to bronchial epithelium.⁵ Clinicians can consider an association of mucosal lesions with a cosmetic containing titanium dioxide and magnesium stearate, as seen in this report. The association, however, needs to be established by further research.

Financial support and sponsorship Nil.

Conflicts of interest

There are no conflicts of interest.

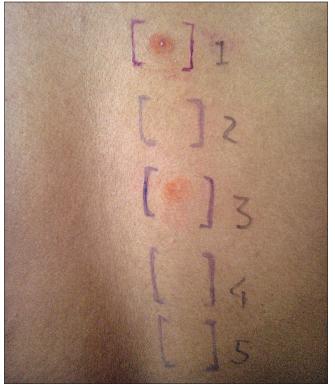

Figure 3c: Positive results of patch test with specific chemicals no 1,3

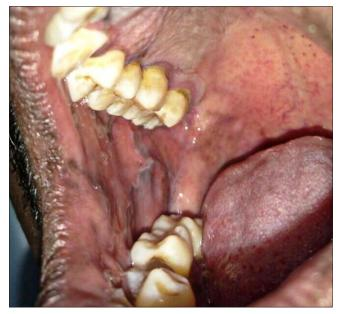

Figure 4: Resolution of lesion (towards palate) and signs of regression (buccal mucosa) after discontinuation of irritant powder

Santosh Palla, Vishwanath Rangdhol, Vandana Shekar, A. Juhi Jahan

Department of Oral Medicine and Radiology, Indira Gandhi Institute of Dental Sciences, Puducherry, India

Correspondence: Dr. Santosh Palla, Department of Oral Medicine and Radiology, Indira Gandhi Institute of Dental Sciences, MGMCRI Campus, Puducherry - 607 402, India. E-mail: pallasantosh7@gmail.com

References

- Goossens A. Art and science of patch testing. Indian J Dermatol Venereol Leprol 2007;73:289-91.
- Fitzpatrick SG, Hirsch SA, Gordon SC. The malignant transformation of oral lichen planus and oral lichenoid lesions: A systematic review. J Am Dent Assoc 2014;145:45-56.
- van der Meij EH, van der Waal I. Lack of clinicopathologic correlation in the diagnosis of oral lichen planus based on the presently available diagnostic criteria and suggestions for modifications. J Oral Pathol Med 2003;32:507-12.
- Almeyda J, Levantine A. Drug reactions. XVI. Lichenoid drug eruptions. Br J Dermatol 1971;85:604-7.
- Gurr JR, Wang AS, Chen CH, Jan KY. Ultrafine titanium dioxide particles in the absence of photoactivation can induce oxidative damage to human bronchial epithelial cells. Toxicology 2005;213:66-73.

This is an open access journal, and articles are distributed under the terms of the Creative Commons Attribution-NonCommercial-ShareAlike 4.0 License, which allows others to remix, tweak, and build upon the work non-commercially, as long as appropriate credit is given and the new creations are licensed under the identical terms.

Access this article online	
Quick Response Code: Website: www.ijdvl.com	
	DOI: 10.4103/ijdvl.IJDVL_159_17

How to cite this article: Palla S, Rangdhol V, Shekar V, Jahan AJ. Oral lichenoid reactions to talcum powder: A usual report with unusual history. Indian J Dermatol Venereol Leprol 2018;84:347-9.

Received: February, 2017. Accepted: October, 2017. © 2018 Indian Journal of Dermatology, Venereology and Leprology | Published by Wolters Kluwer - Medknow