# **Curcumin-induced acute generalized exanthematous pustulosis**

### Sir,

Acute generalized exanthematous pustulosis (AGEP) is a severe cutaneous adverse drug reaction, which presents with rapid onset of numerous sterile non-follicular pustules on edematous erythema, accompanied with fever and neutrophilia.<sup>1</sup> AGEP is primarily associated with drug use, mainly antibiotics and antifungal agents.<sup>2</sup> Here, we report a case of curcumin-induced AGEP. Curcumin, also called turmeric yellow, is a medicinal herb extracted from the plant *Curcuma longa* that has potential hepatoprotective abilities and was believed to be beneficial to our patient.

An 81-year-old woman visited the emergency department due to abrupt onset of extensive skin rashes on the trunk and limbs, accompanied by fever since 3 days. She had a history of hypertension, diabetes mellitus, was under regular entecavir treatment for hepatitis B infection and had multifocal hepatocellular carcinoma, previously treated with trans-arterial chemotherapy embolization. She reported experiencing redness of the palms and swelling, accompanied by tingling sensation since 3 days. The rashes then spread to involve bilateral upper arms, axillae, buttocks, inguinal area and right thigh with pustule formation [Figure 1]. She had no allergies in the past and denied any previous adverse drug reaction or psoriasis history.

Physical examination showed widespread erythematous and edematous plaques with many tiny non-follicular pustules on thighs, groin, bilateral upper arms and axillae [Figure 1]. Laboratory results revealed an elevated white blood cell count of 11800/µL and elevated eosinophil count of 1215/

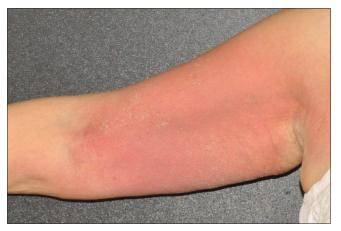

Figure 1a: AGEP induced by curcumin. Erythematous plaques with pustules formation on the right upper arm

 $\mu$ L. Histological examination of skin biopsy specimen from the right arm revealed neutrophil-containing spongiform pustules in epidermis along with mixed perivascular and interstitial cellular infiltrate in the dermis [Figure 2]. The cutaneous morphology, clinical course and histological findings were consistent with a definite diagnosis of AGEP, according to the validation score by EuroSCAR study group [Table 1].<sup>3</sup>

The patient denied any recent new medication except over-the-counter curcumin (1200mg per day) during the past month. Curcumin is an herb thought to benefit patients with liver disease in traditional Chinese medicine. After discontinuing the curcumin use, on the basis of a Naranjo score of 6, and initiating topical steroid therapy (Diflucortolone oint 0.1% BID), the rashes resolved with desquamation in 7 days. Patch test with curcumin, diluted to 10% and 30% in petrolatum, respectively, gave negative results on day 2 and day 4 after initial application. Nevertheless, *in-vitro* lymphocyte transformation test confirmed the hypersensitivity reaction to curcumin. Two drug concentration,

Table 1: The patient score for AGEP by validation scoring of European project dedicated to severe cutaneous adverse effect study group

Criteria	Description	Score
Morphology		
Pustules	Typical, nonfollicular and sterile	+2
Erythema, % of total body surface area	Typical, widespread (>50%)	+2
Distribution	Typical, predominance in the folds	+2
Postpustular desquamation	Yes	+1
Course		
Mucosal involvement	No	0
Acute onset (≦10 days)	No (1 month)	-2
Resolution of pustules and erythema (≦15 days)	Yes (1 week)	0
Fever ≧38°C	Yes (38°C)	+1
Blood neutrophil count (≧7000/μL)	Yes (11,800/µL)	+1
Histopathology		
Skin histology (-10 to +3)	Spongiform intraepidermal pustules with dermal edema; perivascular infiltrate	+3
Overall score		+10

Interpretation: ≦0: No AGEP, 1-4: Possible, 5-7: Probable, 8-12: Definite. AGEP: Acute generalized exanthematous pustulosis

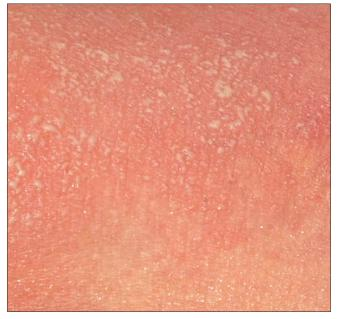

Figure 1b: AGEP induced by curcumin. Close-up view of pustules on an erythematous base

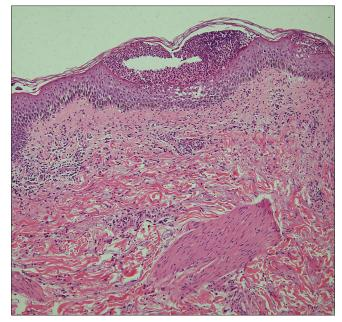

Figure 2: A subcorneal pustule with neutrophils infiltrate and epidermal spongiosis (H and E,  $\times 200$ )

0.2ug/mL and 2ug/mL, were done. A positive result was defined as a 1.25-fold increase in granulysin expression compared to the tolerant controls. This cut-off value was calculated by using the values of mean and 2-fold standard deviation (SD) from the tolerant controls.

Incidence of AGEP was one to five cases per million per year and 90% of the cases were attributed to drugs, especially antibiotics. <sup>2</sup> The differential diagnosis includes pustular psoriasis. However, lack of previous psoriasis history, acute clinical onset and rapid resolution of skin rash after discontinuing the culprit drug suggested the diagnosis of AGEP [Table 1]. Additionally, there was no development of psoriatic plaques during a 2-year follow-up. We further performed allergy evaluation tests to confirm our diagnosis.

Since oral provocation is dangerous for patients who have suspected severe cutaneous drug reaction, patch tests and lymphocyte transformation test are safe and useful tools that can reproduce delayed hypersensitivity to drugs.<sup>4</sup> In previous studies, patch testing had a 50% positive rate for those with AGEP, which may explain the false-negative result in our patient.<sup>5</sup> However, the lymphocyte transformation test, a test that measures the *in-vitro* proliferation of T cells that were previously sensitized to a drug, confirmed the hypersensitivity reaction to curcumin.<sup>6</sup> Also, we excluded the possibility of curcumin-induced contact dermatitis which has been reported in previous literature according to the negative result of the patch test.<sup>7</sup>

Curcumin, a yellow pigment extract from turmeric, is a commonly used coloring agent as well as a food additive in Asian cuisines. Its therapeutic effects purportedly due to its antioxidant and anti-inflammatory properties, have recently garnered attention from a range of different fields; including wound recovery, pulmonary injury induced by smoke, metabolic syndrome, atherosclerosis, diabetes and a variety of liver disorders such as viral hepatitis, alcoholic liver disease, cirrhosis and hepatocellular carcinoma.<sup>8,9</sup> Moreover, it has been postulated as a potential treatment for psoriasis via inhibition of interleukin-17/23 production.<sup>10</sup> These cytokines also play an important role in the pathogenesis of AGEP, but further investigation is needed to verify the biological mechanism by which curcumin may induce AGEP.

In summary, we report a patient who took curcumin for her unresectable hepatocellular carcinoma and developed a severe cutaneous skin eruption. To our knowledge, this is the first case of AGEP induced by curcumin, reported in the literature. As more and more cases have found an association between adverse drug eruption and traditional medication, we believe it is critical for physicians to recognize herbal drugs as potential culprits of severe cutaneous adverse reaction.

### Declaration of patient consent

The authors certify that they have obtained all appropriate patient consent forms. In the form, the patient has given her consent for her images and other clinical information to be reported in the journal. The patient understands that name and initials will not be published and due efforts will be made to conceal the identity, but anonymity cannot be guaranteed.

## Financial support and sponsorship Nil.

#### **Conflicts of interest**

There are no conflicts of interest.

### Ming-Ying Wu<sup>1,2,3</sup>, Hsi Yen<sup>1,2</sup>, Chuang-Wei Wang<sup>4</sup>, Wen-Hung Chung<sup>1,2,3,4</sup>

<sup>1</sup>Department of Dermatology, Linkou Chang Gung Memorial Hospital, Taoyuan, <sup>2</sup>Drug Hypersensitivity Clinical and Research Center, Linkou, Taipei and Keelung Chang Gung Memorial Hospital, <sup>3</sup>College of Medicine, Chang Gung University, Taoyuan, <sup>4</sup>Whole-Genome Research Core Laboratory of Human Diseases, Chang Gung Memorial Hospital, Keelung, Taiwan

### Correspondence: Prof. Wen-Hung Chung,

333 5, Fu-Hsing Street, Kuei Shan Hsiang, Taoyuan Hsien, Taiwan. E-mail: chung1@cgmh.org.tw

#### References

- Lee YY, Chung WH. Acute generalized exanthematous pustulosis: A retrospective study of 51 cases in Taiwan. Dermatol Sin 2014;32:137-40.
- Sidoroff A. Acute generalized exanthematous pustulosis. Chem Immunol Allergy 2012;97:139-48.
- SidoroffA, DunantA, ViboudC, HalevyS, BavinckJN, NaldiL, etal. Risk factors for acute generalized exanthematous pustulosis (AGEP)-results of a multinational case-control study (EuroSCAR). Br J Dermatol 2007;157:989-96.
- Peter JG, Lehloenya R, Dlamini S, Risma K, White KD, Konvinse KC, et al. Severe delayed cutaneous and systemic reactions to drugs: A global perspective on the science and art of current practice. J Allergy Clin Immunol Pract 2017;5:547-63.
- Barbaud A, Collet E, Milpied B, Assier H, Staumont D, Avenel-Audran M, *et al.* A multicentre study to determine the value and safety of drug patch tests for the three main classes of severe cutaneous adverse drug reactions. Br J Dermatol 2013;168:555-62.
- Kano Y, Hirahara K, Mitsuyama Y, Takahashi R, Shiohara T. Utility of the lymphocyte transformation test in the diagnosis of drug sensitivity:

Dependence on its timing and the type of drug eruption. Allergy 2007;62:1439-44.

- Chaudhari SP, Tam AY, Barr JA. Curcumin: A contact allergen. J Clin Aesthet Dermatol 2015;8:43-8.
- Aggarwal BB, Sundaram C, Malani N, Ichikawa H. Curcumin: The Indian solid gold. Adv Exp Med Biol 2007;595:1-75.
- Lam P, Cheung F, Tan HY, Wang N, Yuen MF, Feng Y. Hepatoprotective effects of Chinese medicinal herbs: A focus on anti-inflammatory and anti-oxidative activities. Int J Mol Sci 2016;17:465.
- Kang D, Li B, Luo L, Jiang W, Lu Q, Rong M, *et al.* Curcumin shows excellent therapeutic effect on psoriasis in mouse model. Biochimie 2016;123:73-80.

This is an open access journal, and articles are distributed under the terms of the Creative Commons Attribution-NonCommercial-ShareAlike 4.0 License, which allows others to remix, tweak, and build upon the work non-commercially, as long as appropriate credit is given and the new creations are licensed under the identical terms.

Access this article online		
Quick Response Code:	Website:	
	www.ijdvl.com	
	DOI: 10.4103/ijdvl.IJDVL_9_19	

How to cite this article: Wu MY, Yen H, Wang CW, Chung WH. Curcumin-induced acute generalized exanthematous pustulosis. Indian J Dermatol Venereol Leprol 2020;86:571-3.

Received: April, 2019. Accepted: February, 2020.

@ 2020 Indian Journal of Dermatology, Venereology and Leprology  $\mid$  Published by Wolters Kluwer - Medknow