# Indian Journal of

# Dermatology, Venereology & Leprology

### Vol 74 | Issue 1 | Jan-Feb 2008

## The Indian Journal of Dermatology, Venereology and Leprology (IJDVL)

is a bimonthly publication of the Indian Association of Dermatologists, Venereologists and Leprologists (IADVL) and is published for IADVL by Medknow Publications.

The Journal is indexed/listed with Science Citation Index Expanded, PUBMED, EMBASE, Bioline International, CAB Abstracts, Global Health, DOAJ, Health and Wellness Research Center, SCOPUS, Health Reference Center Academic, InfoTrac One File, Expanded Academic ASAP, NIWI, INIST, Uncover, JADE (Journal Article Database), IndMed, Indian Science Abstract's and PubList.

All the rights are reserved. Apart from any fair dealing for the purposes of research or private study, or criticism or review, no part of the publication can be reproduced, stored, or transmitted, in any form or by any means, without the prior permission of the Editor, IJDVL.

The information and opinions presented in the Journal reflect the views of the authors and not of the IJDVL or its Editorial Board or the IADVL. Publication does not constitute endorsement by the journal.

The IJDVL and/or its publisher cannot be held responsible for errors or for any consequences arising from the use of the information contained in this journal. The appearance of advertising or product information in the various sections in the journal does not constitute an endorsement or approval by the journal and/or its publisher of the quality or value of the said product or of claims made for it by its manufacturer.

The journal is published and distributed by Medknow Publications. Copies are sent to subscribers directly from the publisher's address. It is illegal to acquire copies from any other source. If a copy is received for personal use as a member of the association/society, one can not resale or give-away the copy for commercial or library use.

The Journal is printed on acid free paper.

#### **EDITOR**

Uday Khopkar

### **ASSOCIATE EDITORS**

Ameet Valia

Sangeeta Amladi

### **ASSISTANT EDITORS**

K. C. Nischal

Sushil Pande

Vishalakshi Viswanath

#### **EDITORIAL BOARD**

Chetan Oberai (Ex-officio) Arun Inamdar Binod Khaitan D. A. Satish D. M. Thappa H. R. Jerajani Koushik Lahiri (Ex-officio) Joseph Sundharam Kanthraj GR M. Ramam Manas Chatterjee Rajeev Sharma Sandipan Dhar

Sanjeev Handa S. L. Wadhwa Sharad Mutalik Shruthakirti Shenoi Susmit Haldar Venkatram Mysore

#### **EDITORIAL ADVISORY BOARD**

Aditya Gupta, Canada C. R. Srinivas, India Celia Moss, UK Giam Yoke Chin, Singapore Gurmohan Singh, India Howard Libman, USA J. S. Pasricha, India

gapore R. G. Valia, India
n, India Robert A. Schwartz, USA
n, USA Robin Graham-Brown, UK
v. N. Sehgal, India

Rodney Sinclair, Australia

### STATISTICAL EDITOR

S. R. Suryawanshi

### **OMBUDSMAN**

Jag Bhawan, USA

John McGrath, UK

K. Pavithran, India

A. K. Bajaj

### **IADVL NATIONAL EXECUTIVE 2006 - 2007**

### President

Chetan M. Oberai

Immediate Past President Suresh Joshipura President (Elect)
S. Sacchidanand

Vice-Presidents

Amrinder Jit Kanwar Secretary Dilip Shah

Treasurer

Ariiit Coord

Koushik Lahiri

Arijit Coondoo

Jt. Secretaries

Rakesh Bansal Manas Chatterjee

### **EDITORIAL OFFICE**

### Dr. Uday Khopkar

Editor, IJDVL, Department of Dermatology, 117, 1st Floor, Old OPD Building, K.E.M. Hospital, Parel, Mumbai - 400012, India. E-mail: editor@ijdvl.com

### Published for IADVL by

#### **MEDKNOW PUBLICATIONS**

A-109, Kanara Business Centre, Off Link Road, Ghatkopar (E), Mumbai - 400075, India. Tel: 91-22-6649 1818 / 1816 Website: www.medknow.com

> www.ijdvl.com www.journalonweb.com/ijdvl www.bioline.org.br/dv

# Indian Journal of

# Dermatology, Venereology & Leprology

Journal indexed with SCI-E, PubMed, and EMBASE

Vol 74 | Issue 1 | Jan-Feb 2008

C O N T E N T S

C U N I E I	N I
EDITORIAL REPORT - 2007	
IDVL gets into the Science Citation Index Expanded!  Uday Khopkar	1
EDITORIAL	
Registration and reporting of clinical trials  Uday Khopkar, Sushil Pande	2
SPECIALTY INTERFACE	
Preventing steroid induced osteoporosis  Jyotsna Oak	5
REVIEW ARTICLE	
Molecular diagnostics in genodermatoses - simplified Ravi N. Hiremagalore, Nagendrachary Nizamabad, Vijayaraghavan Kamasamudram	8
ORIGINAL ARTICLES	
A clinicoepidemiological study of polymorphic light eruption  Lata Sharma, A. Basnet	15
A clinico-epidemiological study of PLE was done for a period of one year to include 220 cases of PLE of skin type between IV and VI. The manifestation of PLE was most common in house wives on sun exposed areas. Most of the patients of PLE presented with mild symptoms and rash around neck, lower forearms and arms which was aggravated on exposure to sunlight. PLE was more prevalent in the months of March and September and the disease was recurrent in 31.36% of cases.	
Comparative study of efficacy and safety of hydroxychloroquine and chloroquine in polymorp light eruption: A randomized, double-blind, multicentric study  Anil Pareek, Uday Khopkar, S. Sacchidanand, Nitin Chandurkar, Geeta S. Naik	<b>hic</b> 18
In a double-blind randomized, comparative multicentric study evaluating efficacy of antimalarials in polymorphic light eruption, a total of 117 patients of PLE were randomized to receive hydroxychloroquine and chloroquine tablets for a period of 2 months (initial twice daily dose was reduced to once daily after 1 month). A significant	

light eruption, a total of 117 patients of PLE were randomized to receive hydroxychloroquine and chloroquine tablets for a period of 2 months (initial twice daily dose was reduced to once daily after 1 month). A significant reduction in severity scores for burning, itching, and erythema was observed in patients treated with hydroxychloroquine as compared to chloroquine. Hydroxychloroquine was found to be a safe antimalarial in the dosage studied with lesser risk of ocular toxicity.

# Many faces of cutaneous leishmaniasis

Arfan Ul Bari, Simeen Ber Rahman

Symptomatic cutaneous leishmaniasis is diverse in its presentation and outcome in a tropical country like Pakistan where the disease is endemic. The study describes the clinical profile and atypical presentations in 41 cases among 718

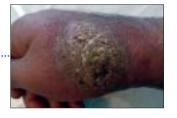

patients of cutaneous leishmaniasis. Extremity was the most common site of involvement and lupoid cutaneous leishmaniasis was the most common atypical form observed. Authors suggest that clustering of atypical cases in a geographically restricted region could possibly be due to emergence of a new parasite strain.

Forehead plaque: A cutaneous marker of CNS involvement in tuberous sclerosis

- G. Raghu Rama Rao, P. V. Krishna Rao, K. V. T. Gopal, Y. Hari Kishan Kumar,
- B. V. Ramachandra

In a retrospective study of 15 patients of tuberous sclerosis, eight patients had central nervous system involvement. Among these 8 cases, 7 cases had forehead plaque. This small study suggests that presence of forehead plaque is significantly associated with CNS involvement.

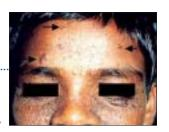

28

23

# **BRIEF REPORTS**

Ligand-binding prediction for ErbB2, a key molecule in the pathogenesis of leprosy

Viroj Wiwanitkit.....

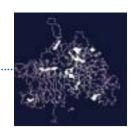

32

**SCORTEN:** Does it need modification?

Col. S. S. Vaishampayan, Col. A. L. Das, Col. R. Verma .....

35

# **CASE REPORTS**

Universal acquired melanosis (Carbon baby)

P. K. Kaviarasan, P. V. S. Prasad, J. M. Joe, N. Nandana, P. Viswanathan.....

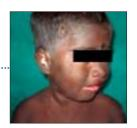

38

Adult onset, hypopigmented solitary mastocytoma: Report of two cases

D. Pandhi, A. Singal, S. Aggarwal.....

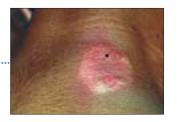

41

Incidental finding of skin deposits of corticosteroids without associated granulomatous inflammation: Report of three cases Rajiv Joshi ..... 44 Erythromelanosis follicularis faciei et colli: Relationship with keratosis pilaris M. Augustine, E. Jayaseelan.... 47 Naxos disease: A rare occurrence of cardiomyopathy with woolly hair and palmoplantar keratoderma R. Rai, B. Ramachandran, V. S. Sundaram, G. Rajendren, C. R. Srinivas...... 50 Granular parakeratosis presenting with facial keratotic papules R. Joshi, A. Taneja 53 Adult cutaneous myofibroma V. Patel, V. Kharkar, U. Khopkar ..... 56 LETTERS TO THE EDITOR Extragenital lichen sclerosus of childhood presenting as erythematous patches N. G. Stavrianeas, A. C. Katoulis, A. I. Kanelleas, E. Bozi, E. Toumbis-Ioannou... 59

Leukocytoclastic vasculitis during pegylated interferon and ribavirin treatment of hepatitis C virus infection

Esra Adisen, Murat Dizbay, Kenan Hize, Nilsel İlter......

60

Poland's syndrome	
Saurabh Agarwal, Ajay Arya	62
Hereditary leiomyomatosis with renal cell carcinoma Sachin S. Soni, Swarnalata Gowrishankar, Gopal Kishan Adikey, Anuradha S. Raman	63
Infantile onset of Cockayne syndrome in two siblings Prerna Batra, Abhijeet Saha, Ashok Kumar	65
Multiple xanthogranulomas in an adult Surajit Nayak, Basanti Acharjya, Basanti Devi, Manoj Kumar Patra	67
Bullous pyoderma gangrenosum associated with ulcerative colitis  Naik Chandra Lal, Singh Gurcharan, Kumar Lekshman, Lokanatha K	68
Sporotrichoid pattern of malignant melanoma Ranjan C. Rawal, Kanu Mangla	70
Acitretin for Papillon-Lefèvre syndrome in a five-year-old girl Didem Didar Balci, Gamze Serarslan, Ozlem Sangun, Seydo Homan	71
Bilateral Becker's nevi Ramesh Bansal, Rajeev Sen	73
Madarosis: A dermatological marker	
Silonie Sachdeva, Pawan Prasher	74

# **FOCUS**

	Botulinum toxin Preeti Savardekar	77
E-	IIDVL	
	Net Studies	
	A study of oxidative stress in paucibacillary and multibacillary leprosy P. Jyothi, Najeeba Riyaz, G. Nandakumar, M. P. Binitha	80
	Clinical study of cutaneous drug eruptions in 200 patients  M. Patel Raksha, Y. S. Marfatia.	80
	Net case  Porokeratosis confined to the genital area: A report of three cases  Sujata Sengupta, Jayanta Kumar Das, Asok Gangopadhyay	80
	Net Letters Camisa disease: A rare variant of Vohwinkel's syndrome T. S. Rajashekar, Gurcharan Singh, Chandra Naik, L. Rajendra Okade	81
	Cross reaction between two azoles used for different indications  Arika Bansal, Rashmi Kumari, M. Ramam	81
	Net Quiz  Asymptomatic erythematous plaque on eyelid  Neeraj Srivastava, Lakhan Singh Solanki, Sanjay Singh	82
Q	A bluish nodule on the arm Ragunatha S., Arun C. Inamadar, Vamseedhar Annam, B. R. Yelikar	83

REFEREE INDEX-2007

INSTRUCTIONS FOR AUTHORS

The copies of the journal to members of the association are sent by ordinary post. The editorial board, association or publisher will not be responsible for non-receipt of copies. If any of the members wish to receive the copies by registered post or courier, kindly contact the journal's / publisher's office. If a copy returns due to incomplete, incorrect or changed address of a member on two consecutive occasions, the names of such members will be deleted from the mailing list of the journal. Providing complete, correct and up-to-date address is the responsibility of the members. Copies are sent to subscribers and members directly from the publisher's address; it is illegal to acquire copies from any other source. If a copy is received for personal use as a member of the association/society, one cannot resale or give-away the copy for commercial or library use.

# Many faces of cutaneous leishmaniasis

### Arfan Ul Bari, Simeen Ber Rahman\*

Department of Dermatology, Combined Military Hospital, Muzaffarabad, AJK, Pakistan; \*Department of Dermatology, Military Hospital, Rawalpindi, Pakistan

Address for correspondence: Maj. Dr. Arfan ul Barl, Consultant Dermatologist, Combined Military Hospital, Muzaffarabad, AJK, Pakistan. E-mail: albariul@yahoo.com, albariul@gmail.com

### **ABSTRACT**

**Background:** Cutaneous leishmaniasis (CL) is known for its clinical diversity and increasing numbers of new and rare variants of the disease are being reported these days. **Aim:** The aim of this descriptive study was to look for and report the atypical presentations of this common disease occurring in Pakistan. **Methods:** The study was carried out in three hospitals (MH, Rawalpindi; PAF Hospital, Sargodha; and CMH, Muzaffarabad) from 2002 to 2006. Military and civilian patients of all ages, both males and females, belonging to central and north Punjab province and Kashmir were included in the study. Clinical as well as parasitological features of cutaneous leishmaniasis were studied. The unusual lesions were photographed and categorized accordingly using simple descriptive statistics. **Results:** Out of 718 patients of cutaneous leishmaniasis, 41 (5.7%) had unusual presentations. The commonest among unusual morphologies was lupoid leishmaniasis 14 (34.1%), followed by sporotrichoid 5 (12.1%), paronychial 3 (7.3%), lid leishmaniasis 2 (4.9%), psoriasiform 2 (4.9%), mycetoma-like 2 (4.9%), erysipeloid 2 (4.9%), chancriform 2 (4.9%), whitlow 1 (2.4%), scar leishmaniasis 1 (2.4%), palmar/plantar 1 (2.4%) and mucocutaneous 1 (2.4%). **Conclusion:** In Pakistan, an endemic country for CL, the possibility of CL should be kept in mind while diagnosing common dermatological diseases like erysipelas, chronic eczema, herpes zoster, paronychia; and uncommon disorders like lupus vulgaris, squamous cell carcinoma, sporotrichosis, mycetoma and other deep mycoses.

Key Words: Atypical leishmaniasis, Cutaneous leishmaniasis, Unusual leishmaniasis

### INTRODUCTION

Cutaneous leishmaniasis (CL) is a major world health problem that is growing epidemically in Pakistan and Afghanistan.<sup>[1]</sup> It is a parasitic disease caused by *Leishmania* and transmitted by the bite of some species of sandflies and it affects various age groups. *Phlebotomus* papatasi, *Phlebotomus sergenti* and *Phlebotomus salehi* are the sandfly species reported from Pakistan.<sup>[2]</sup> Depending on the infecting Leishmania species and host immunocompetence, there are cutaneous, mucocutaneous and visceral forms of the disease. CL typically presents with a skin ulcer over exposed regions of the body after a sandfly bite and generally heals spontaneously within 3-6 months. In addition to classical clinical picture, several unusual and atypical clinical features of the disease have been reported in the literature.<sup>[3-8]</sup>

Lesions may appear at unusual sites or the disease may present with atypical morphologies. We recorded all the atypical and unusual morphological variants of the disease that we encountered during the last 5 years. Our cases have actually extended the spectrum of clinical presentations of CL in the Old World.

### **METHODS**

Patients of all ages and both sexes, military personnel as well as civilian population, reporting to dermatology departments of Military Hospital, Rawalpindi (January 2002 to December 2002); Pakistan Air Force Hospital, Sargodha (January 2003 to December 2005); and Combined Military Hospital, Muzaffarabad (January 2006 to December 2006), were included in the study. They either belonged to an

How to cite this article: Bari AU, Rahman SB. Many faces of cutaneous leishmaniasis. Indian J Dermatol Venereol Leprol 2008;74:23-7. Received: March, 2007. Accepted: July, 2007. Source of Support: Nil. Conflict of Interest: None declared.

endemic area of the disease or had traveled to some endemic region during the last 6 months. Apparently infected patients who showed clearance of their lesions after short courses of antibiotics were excluded from the study. All patients having clinically suggestive lesions (one or more discrete nodules, plaques, non-healing ulcers on exposed sites or any atypical lesion anywhere on the body not responding to repeated courses of antibiotics and anti tuberculosis drugs) were subjected to slit skin smear examination for Leishman Donovan (LD) bodies. Negative skin smears were followed by skin biopsy for histopathological diagnosis. They all had clinical and parasitological diagnosis of cutaneous leishmaniasis, but some of them exhibited unusual clinical pattern or atypical morphology of the disease. Patients initially diagnosed differently but later proving to be leishmaniasis on slit skin smears and histopathology were also included. Number of the lesions, type of the lesions, site of involvement and gross morphology of the lesions were noted before starting treatment. Any change in morphology of the lesions and new developments during progression of the disease were also recorded. Out of all these, patients with unusual lesions (other than typical papulo-noduloulcerative lesions and crusted plaques) were isolated and categorized accordingly using simple descriptive statistics. All unusual lesions were also photographed. Majority of the patients were treated indoors with once-daily intramuscular injection of meglumine antimonate for 2-3 weeks. Some with isolated lesions over non-articular and nonfacial sites were given intralesional injection of meglumine antimonate twice weekly for a total of six to eight injections in the outpatient clinic. In a few patients having chronic, large, heaped-up lesions not adequately responding to systemic treatment, cryotherapy twice weekly was used as an adjunctive treatment modality.

### **RESULTS**

The study included 500 (69.6%) males and 137 (19.1%) females and 81 (11.3%) children. There age ranged from 2 to 68 years (mean age 25.7 years). Majority of the patients had lesions over exposed parts of the body. The duration of the disease varied between 1 and 18 months. The sites commonly affected were upper limbs (40%), lower limbs (32%), face (21%) and trunk (6%). The clinical profile that emerged was basically of the following three types: dry type (slowly evolving nodule or plaque with late ulceration, urban type) in 529 (73.7%) patients, wet type (rapidly evolving papule, nodule or plaque with early ulceration, rural type) in 156 (21.7%) patients and miscellaneous type (lupoid and other unusual morphologies) in 33 (4.6%) patients. Almost

all patients who contracted the disease in Punjab had dry type lesions and patients with wet type disease were either from Kashmir or were those who had been in some endemic regions of Baluchistan or interior Sindh in the recent past or at least had visited the same areas during the last 1 year. Out of the total 718 patients, 41 (5.7%) had unusual presentations. Most common was lupoid leishmaniasis 14 (34.1%) [Figure 1], followed by sporotrichoid 5 (12.1%) [Figure 2] and paronychial 3 (7.3%) [Figure 3], erysipeloid, lid leishmaniasis [Figure 4], psoriasiform, mycetomatous and chancriform lesions were seen in 2 (4.9%) patients each. Scar leishmaniasis, zosteriform, whitlow, palmar/plantar [Figure 5], DLE-like, squamous cell carcinoma, eczematous and verrucous morphology [Figure 6] were seen in 1 (2.4%) patient each. Mucocutaneous lesions were seen in 1 (2.4%) child. Chronic cutaneous disease (recidivans cutaneous leishmaniasis) was not seen in any of the patients; however, one patient presented with persistent boggy swelling over the dorsum of foot for the last 18 months, which mimicked squamous cell carcinoma. Geographical distribution of these unusual presentations is given in Table 1. Atypical presentations of cutaneous leishmaniasis are detailed in Figure 7.

### DISCUSSION

Symptomatic CL is diverse in its presentation and outcome. This clinical diversity is basically governed by parasite and host factors and immuno-inflammatory responses.[3] Clinically the wet (rural) type of the disease is more common in Baluchistan (southern province which borders with Iran and Afghanistan) and interior regions of Sindh province, while dry (urban) type is more prevalent in Punjab province, suggesting the presence of the two main strains of parasite (Leishmania major and leishmania tropica) in the country.[5,9] Vast majority of our patients had dry (urban) type lesions, as the causative strain of parasite in these geographical regions was Leishmania tropica. Wet (rural type) lesions were only seen in patients who had a history of stay in or visit to, Baluchistan or Sindh province, where the prevalent strain was Leishmania major. We encountered a number of atypical variants of localized cutaneous disease. The proportion of these unusual morphologies was significantly higher in our study and the spectrum we observed was also greater than that seen in any of the previous studies.[5-8] Unusual variants were seen in 5.7% of our patients. This was twice to what has been reported earlier by Raja et al,<sup>[5]</sup> Shams et al<sup>[7]</sup> and Calvopena *et al.*<sup>[8]</sup> We had 17 different atypical presentations. Some of these atypical variants were already described by Raja et al, [5] (paronychial, chancriform, annular, palmoplantar,

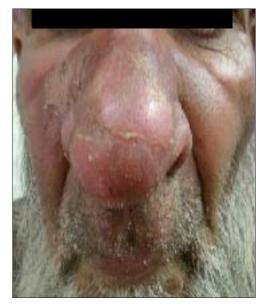

Figure 1: Lupoid lesion involving nose and central part of the face

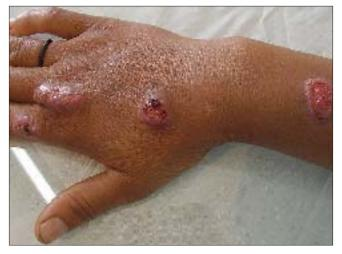

Figure 2: Sporotrichoid pattern over dorsum of hand and forearm

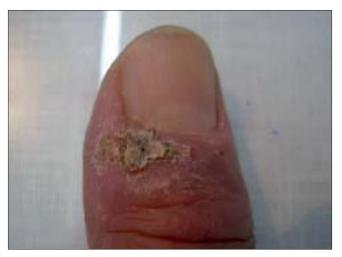

Figure 3: Paronychial lesion of cutaneous leishmaniasis

zosteriform and erysipeloid) and more recently by Shams *et al*,<sup>[7]</sup> (paronychial, annular, eyelid, chancriform, zosteriform, palmoplantar, DLE-like and eczematous CL). Both of these studies were done in Baluchistan, while all of our patients belonged to central and northern Punjab and the northern

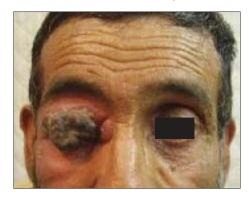

Figure 4: Hyperkeratotic plaque over upper eyelid, causing mechanical ptosis

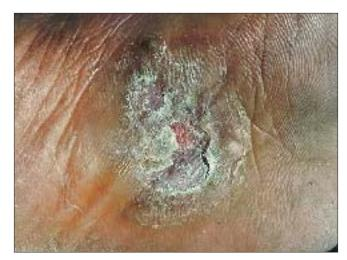

Figure 5: Hyperkeratotic, eczematoid lesion of cutaneous leishmaniasis over plantar aspect of foot

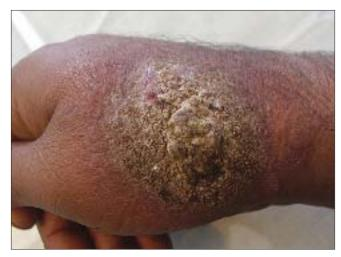

Figure 6: Verruciform and heaped-up plaque over the dorsum of hand

areas of the country from where such atypical cases were not reported previously.

The commonest atypical pattern (34%) was lupoid leish manias is and surprisingly these were not very chronic cases of CL or the leish manias recidivans as described in the past. They had duration of less than 1 year (mostly 4-8 months) and 12 out of the 14 cases were from the Kashmir region. In these patients the lesion started as small painless plaque on the nose or a side of the face, which progressively enlarged to involve most of the face in 2-3 months' time. Ten of the 14 affected patients were females. This geographical restriction points towards the possibility of some different strains of parasite in the region or the altered host-immune response and predominance in females could be due to social or cultural factors (as most Kashmiri women work outdoors in fields and the face is the only uncovered part of the body apart from hands and feet).

Sporotrichoid pattern was restricted to wet type and was seen in patients who visited the endemic areas of Baluchistan or Sindh province. These nodules are thought to represent an immune reaction from direct lymphatic extension of leishmania organisms or antigens. [10,11] Relative rarity of this pattern was due to the fact that a vast majority of our patients had dry type of lesion due *to Leishmania tropica*, where sporotrichoid spread is not commonly seen.

Most of the other atypical presentations, like paronychial, [6] whitlow, [6] lid, [12] scar, [13] palmoplantar [5] and chancriform, [5,14] were probably related to the normal host response to the bite of the sandfly at these atypical sites. Verrucous, [15] psoriasiform, [5] erysipeloid, [5,16] zosteriform, [5,17] mycetomatous, [18] DLE-like, [7] squamous cell carcinoma-like [18] and eczematous [19] morphologies were likely to be due to some altered or over-expressed immune host responses. One

case of mucocutaneous<sup>[20]</sup> disease in a child was probably due to local extension of the lesions over the lip and nose to the mucosal surfaces and was not due to different strain of the parasite. We did not see any patient with chronic recidivans lesions,<sup>[5]</sup> scalp lesions.<sup>[7]</sup> Recidivans cases were not encountered probably due to variable immune host response or different causative strain of parasite in the region. It may be a chance finding as recidivans cases had been reported earlier from Baluchistan.<sup>[5,7]</sup> Similarly, no case of post-kala-azar dermal leishmaniasis,<sup>[21,22]</sup> diffuse cutaneous leishmaniasis<sup>[23]</sup> and cutaneous disease in immunocompromised<sup>[23,24]</sup> patient was encountered, possibly because of low prevalence of visceral leishmaniasis and AIDS.

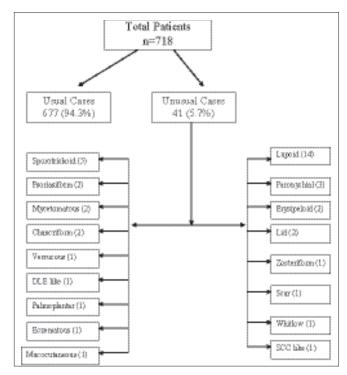

Figure 7: Pattern of atypical clinical presentations

Table 1: Demographical features and clinical presentations of the patients										
Regions	Males	Females	Children	Total no	Typical	Atypical	Atypical presentations			
Central Punjab	134	26	20	180	172	8 (4.4%)	Sporotrichoid, eczematous, scar, mucocutaneous, chancriform			
North Punjab	256	45	34	335	321	14 (4.2%)	Sporotrichoid, zosteriform, DLE like, mycetomatous, paronychial, erysipelas, palmar, whitlow, lupoid			
Northern Areas	8	2	2	12	11	1 (9.1%)	SCC like			
Kashmir	102	64	25	191	173	18 (9.5%)	Lupoid, lid, chancriform, paronychial, psoriasiform, verrucous			
Total	500	137	81	718	677 (94.3%)	41 (5.7%)				

Many of these atypical variants have already been described in literature, though very infrequently; but such a large spectrum with 17 different types of unusual morphologies was never described earlier. Moreover, the clinical spectrum was quite different compared to two other studies from the country. Most of the atypical morphologies were correctly diagnosed, keeping a high index of suspicion regarding the endemicity of the disease in the regions; but in a few cases, there was substantial delay, as in cases of chancriform, psoriasiform, zosteriform, erysipeloid, mycetoma and SCClike lesions of CL. These were initially diagnosed as syphilitic chancre, psoriasis, herpes zoster, erysipelas, mycetoma and SCC; but it was after therapeutic unresponsiveness and/or further investigations that an ultimate diagnosis of atypical CL could be made. Response to treatment in these atypical cases encountered in the study was quite satisfactory.

Atypical clinical presentations of cutaneous leishmaniasis are increasingly seen in Pakistan and clustering of atypical cases in a geographically restricted region could possibly be due to a new parasite strain. To confirm this, further studies should be focused for species characterization in patients presenting with unusual morphology. It is further recommended that CL should be included in the differential diagnosis of common dermatological diseases like erysipelas, chronic eczema, herpes zoster, paronychia; and uncommon disorders like lupus vulgaris, squamous cell carcinoma, sporotrichosis, mycetoma and other deep mycoses.

### **REFERENCES**

- 1. Murray HW, Berman JD, Davies CR, Saravia NG. Advances in leishmaniasis. Lancet 2005;366:1561-77.
- 2. Rub MA, Azmi FA, Iqbal J, Hamid J, Ghafoor A, Burney MI, *et al.* Cutaneous leishmaniasis in Baluchistan: Reservoir hosts and sandfly vector in Uthal, Lasbella. J Pak Med Assoc 1986;36:134-8.
- 3. Grevelink SA, Lerner EA. Leishmaniasis. J Am Acad Dermatol 1996;34:257-72.
- 4. Lainson R, Shaw JJ. Evolution, classification and geographical distribution. *In:* Peters W, Killick-Kendrick R, editors. The leishmaniasis in biology and medicine. Academic Press: San Diego; 1987. p. 1-120.
- 5. Raja KM, Khan AA, Hameed A, Rahman S. Unusual clinical variants of cutaneous leishmaniasis in Pakistan. Br J Dermatol 1998;139:111-3.
- 6. Iftikhar N, Bari I, Ejaz A. Rare variants of cutaneous leishmaniasis: Whitlow, paronychia and sporotrichoid. Int J

- Dermatol 2003;42:807-9.
- 7. Shamsuddin S, Mengal JA, Gazozai S, Mandokhail ZK, Kasi M, Muhammad N, *et al.* Atypical presentation of cutaneous leishmaniasis in native population of Baluchistan. J Pak Assoc Dermatol 2006;16:196-200.
- Calvopina M, Gomez EA, Uezato H, Kato H, Nonaka S, Hashiguchi Y. Atypical clinical variants in new world cutaneous leishmaniasis: Disseminated, erysipeloid and recidiva cutis due to leishmania panamensis. Am J Trop Med Hyg 2005;73:281-4.
- 9. Mujtaba G, Khalid M. Cutaneous leishmaniasis in Multan, Pakistan. Int J Dermatol 1998;37:843-5.
- Walsh DS, Balagon MV, Abalos RM, Tiongco ES, Cellona RV, Fajardo TT, *et al.* Multiple lesions of cutaneous leishmaniasis in a Filipino expariate. J Am Acad Dermatol 1997;36:847-9.
- 11. Gaafar A, Fadl A, el Kadaro AY, el Hassan MM, Kemp M, Ismail AI, *et al.* Sporotrichoid cutaneous leishmaniasis due to Leishmania major of different zymodemes in the Sudan and Saudi Arabia: A comparative study. Trans R Soc Trop Med Hyg 1994;88:552-4.
- 12. Bari AU, Haq IU, Rani M. Lid leishmaniasis: An atypical clinical presentation. J Coll Physicians Surg Pak 2006;16:725-6.
- 13. Bari AU, Rahman SB. Scar Leishmaniasis. J Coll Physicians Surg Pak 2006;16:294-5.
- 14. Petit JH. Comparative trial of fine-particle griseofulvin in favus. Br J Dermatol 1962;74:62-5.
- 15. Criton S, Sridevi PK, Asokan PU. Lip leishmaniasis. Indian J Dermatol Venereol Leprol 1995;61:303-4.
- Elamin EM, Guerbouj S, Musa AM, Guizani I, Khalil EA, Mukhtar MM, *et al.* Uncommon clinical presentations of cutaneous leishmaniasis in Sudan. Trans R Soc Trop Med Hyg 2005;99:803-8.
- 17. Omidian M, Mapar MA. Chronic zosteriform cutaneous leishmaniasis. Indian J Dermatol Venereol Leprol 2006;72:41-2.
- 18. Rahman SB, Bari AU. Morphological patterns of cutaneous leishmaniasis seen in Pakistan. J Pak Assoc Dermatol 2002;12:122-9.
- 19. Manzur A, Butt UA. Atypical cutaneous leishmaniasis resembling eczema on the foot. Dermatol Online | 2006;12:18.
- 20. Bari AU, Manzoor A. Mucocutaneous leishmaniasis: Does it really exist in Pakistan? J Pak Assoc Dermatol 2005;15: 200-3.
- 21. Rawal RC, Bilimoria FE. Post kala azar dermal leishmaniasis. Indian | Dermatol Venereol Leprol 1998;64:243-4.
- 22. Bittencourt A, Silva N, Straatmann A, Nunes VL, Follador I, Badaro R. Post kala-azar dermal leishmaniasis associated with AIDS. Braz J Infect Dis 2003;7:229-33.
- 23. Khatri ML, Shafi M, Banghazil M. Cutaneous leishmaniasis with unusual presentation. Indian J Dermatol Venereol Leprol 1999;65:140-2.
- 24. Calza L, D'Antuono A, Marinacci G, Manfredi R, Colangeli V, Passarini B, et al. Disseminated cutaneous leishmaniasis after visceral disease in a patient with AIDS. J Am Acad Dermatol 2004;50:461-5.