# Verrucous dermatophytosis on photoexposed areas resembling pellagra in acquired immunodeficiency syndrome

Sir,

A woman in her 40s with acquired immunodeficiency syndrome (AIDS)—associated cachexia presented for evaluation of multiple, well-defined, dark gray to black, polycyclic arciform plaques with a rugose surface and an erythematous rim on her face, V-area of neck and upper back [Figure 1a and b]. Plaques on the face had a malar distribution and were also extending till the lower face and chin with well-defined areas of spared skin in between. Nasolabial folds were involved. In addition, she also suffered from severe herpes labialis and oral mucositis. Dorsa of hands and feet were not involved. She denied having pruritus, but had significant photosensitivity and complained of burning on exposure to sun light. She denied applying any topical medications prior to this presentation. Rubbing with alcohol swab did not clear the lesions.

Her CD4 count was 12/mm<sup>3</sup>. She also complained of loose stools and slight mental confusion, though she was

cooperative and well-oriented to surroundings. Provisional diagnoses of pellagra and lupus erythematosus were considered and a skin biopsy was obtained from a lesion on the upper back. She was prescribed oral acyclovir and niacin 500 mg/day in addition to photoprotection. She had also been prescribed daily fluconazole, cotrimoxazole, atazanavir and ritonavir from the immunodeficiency clinic.

Interestingly, on her follow-up after a fortnight, the velvety hyperpigmented plaques on the upper back and neck were replaced by polycyclic plaques with raised rims, peripheral scaling and central clearing, precisely conforming to the margins of the previous plaques. These lesions were clinically suggestive of dermatophytosis [Figure 2] and the change in morphology was attributed to the intake of fluconazole prescribed from immunodeficiency clinic (for oropharyngeal candidiasis, in a dose of 100 mg/day). Potassium hydroxide mount from the skin lesions at this time revealed abundant

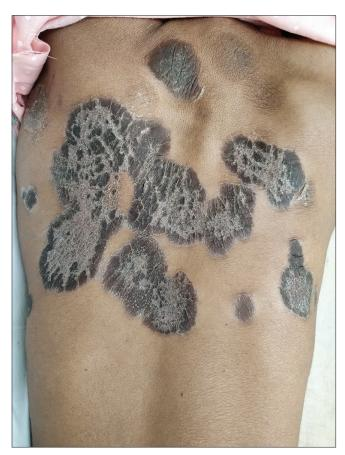

Figure 1a: (Patient in supine position) Well-defined, dark gray to black, polycyclic arciform plaques with a rugose surface on upper back

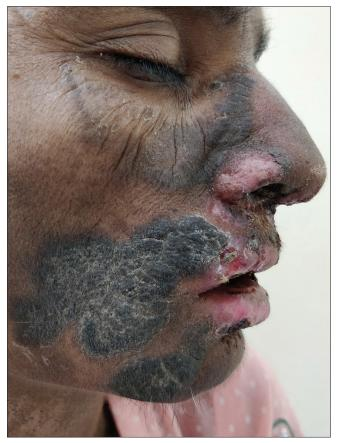

**Figure 1b:** Multiple, dark gray to black, arciform plaques with a rugose surface on the face. Plaques are distributed on malar area, lower face, and chin with well-defined areas of spared skin in between. Nasolabial folds are involved

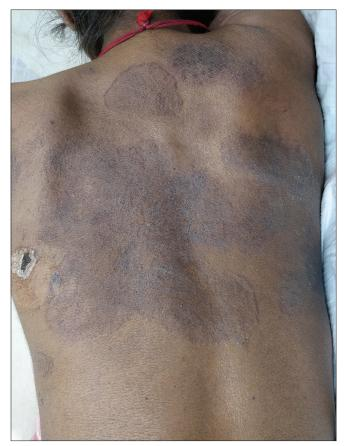

**Figure 2:** (Patient in supine position) First follow-up visit, 2 weeks after baseline; polycyclic plaques with raised rims, peripheral scaling, and central clearing, precisely conforming to the margins of the previous plaques

branching fungal hyphae. The histopathology of the skin biopsy that had been obtained on her first visit revealed hyperkeratosis, parakeratosis, mild papillomatosis and a slightly atrophic epidermis. On higher power, numerous fungal hyphae and spores suggestive of dermatophytes were seen in stratum corneum. Periodic acid—Schiff staining confirmed the presence of dermatophytic colonies in the stratum corneum [Figure 3a and b]. There were no features suggestive of pellagra or lupus erythematosus in histopathology.

Her antinuclear antibody titer was negative. There was no clinical evidence of onychomycosis. The lesions of orolabial herpes had healed. There was minimal improvement in the lesions of oropharyngeal candidiasis and therefore fluconazole was replaced with capsule itraconazole 100 mg twice a day (in consultation with immunodeficiency clinic). A skin scraping was sent for fungal culture and antifungal sensitivity at this visit.

Fungal culture of the skin scrapings revealed *Trichophyton rubrum* (susceptible to terbinafine and itraconazole, resistant to fluconazole). The patient reported after 6 weeks and the dermatophytic lesions and candidiasis had resolved completely [Figure 4a and b].

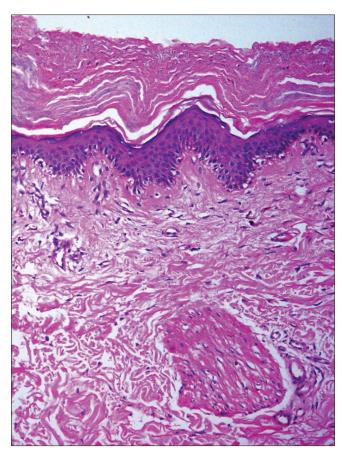

**Figure 3a:** Compact hyperkeratosis, atrophic epidermis, and mild perivascular inflammation are visible. Stratum corneum has multiple basophilic spores and hyphae (H and E,  $\times 200$ )

Owing to the deterioration of the cellular immunity, AIDS is characterized by atypical morphological patterns of cutaneous viral infections (larger, chronic, necrotic, verrucous, hyperkeratotic, ecthymatous, and ulcerative lesions). The prevalence of dermatophytosis in the setting of human immunodeficiency virus infection has been reported variably in different studies. It is suggested that the occurrence of dermatophytosis correlates better with the viral load rather than CD4 cell counts. "Anergic tinea" with large, sharply marginated areas of hyperkeratosis, lacking a raised border and central clearance typical of tinea corporis, has been previously described in advanced human immunodeficiency virus infection.<sup>3</sup>

Photosensitivity occurs in 5% of people with human immunodeficiency virus infection and is attributed to a relative increase in the number of CD8+ T lymphocytes; deficiency of glutathione, thioredoxin, and tryptophan due to malnutrition and cachexia coupled with an accelerated metabolism; and concomitant administration of photosensitizing drugs (cotrimoxazole, etc.) in advanced human immunodeficiency virus infection/AIDS (CD4 counts below 50/mm³).<sup>4</sup>

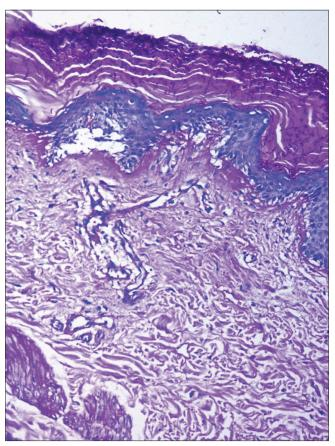

**Figure 3b:** Periodic acid–Schiff staining revealing the presence of dermatophytic spores and hyphae in the stratum corneum. There is hyperkeratosis and epidermis is atrophic (PAS, ×200)

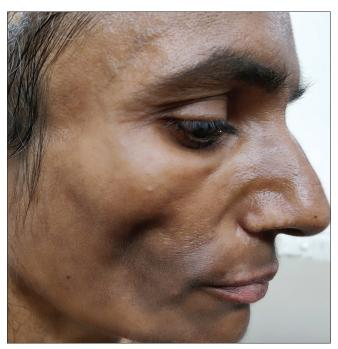

**Figure 4b:** Second follow-up visit after 6 weeks of prescribing itraconazole. Complete clearance of the lesions on face

"Tinea atypia" is being frequently encountered by dermatologists nowadays, in both immunosuppressed

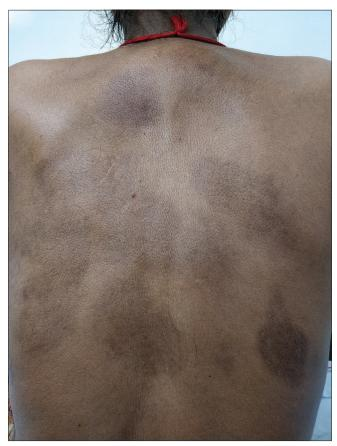

**Figure 4a:** Second follow-up visit after 6 weeks of prescribing itraconazole. The plaques on back have cleared completely leaving behind postinflammatory hyperpigmentation

and immunocompetent individuals. There are reports in literature where at the time of presentation, dermatophytosis simulated other dermatoses such as psoriasis, granuloma annulare, eczema, impetigo, purpura, rosacea, seborrheic dermatitis, dermatitis herpetiformis, erythema multiforme and polymorphous light eruptions. From Reports also describe the localization of dermatophytosis on photoexposed sites that simulated lupus erythematosus. Photodistribution in dermatophytosis, as also seen in the index patient, is interesting and needs to be studied further. To conclude, dermatophytosis should be thought of when photodistributed atypical verrucous polycyclic plaques present in immunocompromised individuals and it is prudent to obtain a potassium hydroxide mount from such lesions.

#### Declaration of patient consent

The authors certify that they have obtained all appropriate patient consent forms. In the form, the patient has given her consent for her images and other clinical information to be reported in the journal. The patient understands that name and initials will not be published and due efforts will be made to conceal identity, but anonymity cannot be guaranteed.

## Financial support and sponsorship Nil.

#### **Conflicts of interest**

There are no conflicts of interest.

### Anuradha Bishnoi, Raihan Ashraf, Nirmalya Banerjee<sup>1</sup>, Uma Nahar Saikia<sup>1</sup>, Dipankar De

Departments of Dermatology, Venereology and Leprology and 'Histopathology, Postgraduate Institute of Medical Education and Research, Chandigarh, India

Correspondence: Dr. Dipankar De,
Department of Dermatology, Venereology and Leprology,
Postgraduate Institute of Medical Education and Research, Sector 12,
Chandigarh - 160 012, India.
E-mail: dr\_dipankar\_de@yahoo.in

#### References

- da Silva BC, Paula CR, Auler ME, Ruiz Lda S, Dos Santos JI, Yoshioka MC, et al. Dermatophytosis and immunovirological status of HIV-infected and AIDS patients from Sao Paulo city, Brazil. Mycoses 2014;57:371-6.
- Costa JE, Neves RP, Delgado MM, Lima-Neto RG, Morais VM, Coêlho MR, et al. Dermatophytosis in patients with human immunodeficiency virus infection: Clinical aspects and etiologic agents. Acta Trop 2015;150:111-5.
- Kaviarasan PK, Jaisankar TJ, Thappa DM, Sujatha S. Clinical variations in dermatophytosis in HIV infected patients. Indian J Dermatol Venereol Leprol 2002;68:213-6.
- Bilu D, Mamelak AJ, Nguyen RH, Queiroz PC, Kowalski J, Morison WL, et al. Clinical and epidemiologic characterization of photosensitivity in HIV-positive individuals. Photodermatol

- Photoimmunol Photomed 2004:20:175-83.
- Atzori L, Pau M, Aste N, Aste N. Dermatophyte infections mimicking other skin diseases: A 154-person case survey of tinea atypica in the district of Cagliari (Italy). Int J Dermatol 2012;51:410-5.
- Ziemer M, Seyfarth F, Elsner P, Hipler UC. Atypical manifestations of tinea corporis. Mycoses 2007;50 Suppl 2:31-5.
- D'Antuono A, Bardazzi F, Andalou F. Unusual manifestations of dermatophytoses. Int J Dermatol 2001;40:164-6.

This is an open access journal, and articles are distributed under the terms of the Creative Commons Attribution-NonCommercial-ShareAlike 4.0 License, which allows others to remix, tweak, and build upon the work non-commercially, as long as appropriate credit is given and the new creations are licensed under the identical terms.

Access this article online	
Quick Response Code:	Website:
	www.ijdvl.com
	DOI: 10.4103/ijdvl.IJDVL_3_19

How to cite this article: Bishnoi A, Ashraf R, Banerjee N, Saikia UN, De D. Verrucous dermatophytosis on photoexposed areas resembling pellagra in acquired immunodeficiency syndrome. Indian J Dermatol Venereol Leprol 2019:85:499-502.

Received: January, 2019. Accepted: April, 2019.

@ 2019 Indian Journal of Dermatology, Venereology and Leprology | Published by Wolters Kluwer - Medknow