Indian Journal of

Dermatology, Venereology & Leprology

Vol 74 | Issue 1 | Jan-Feb 2008

The Indian Journal of Dermatology, Venereology and Leprology (IJDVL)

is a bimonthly publication of the Indian Association of Dermatologists, Venereologists and Leprologists (IADVL) and is published for IADVL by Medknow Publications.

The Journal is indexed/listed with Science Citation Index Expanded, PUBMED, EMBASE, Bioline International, CAB Abstracts, Global Health, DOAJ, Health and Wellness Research Center, SCOPUS, Health Reference Center Academic, InfoTrac One File, Expanded Academic ASAP, NIWI, INIST, Uncover, JADE (Journal Article Database), IndMed, Indian Science Abstract's and PubList.

All the rights are reserved. Apart from any fair dealing for the purposes of research or private study, or criticism or review, no part of the publication can be reproduced, stored, or transmitted, in any form or by any means, without the prior permission of the Editor, IJDVL.

The information and opinions presented in the Journal reflect the views of the authors and not of the IJDVL or its Editorial Board or the IADVL. Publication does not constitute endorsement by the journal.

The IJDVL and/or its publisher cannot be held responsible for errors or for any consequences arising from the use of the information contained in this journal. The appearance of advertising or product information in the various sections in the journal does not constitute an endorsement or approval by the journal and/or its publisher of the quality or value of the said product or of claims made for it by its manufacturer.

The journal is published and distributed by Medknow Publications. Copies are sent to subscribers directly from the publisher's address. It is illegal to acquire copies from any other source. If a copy is received for personal use as a member of the association/society, one can not resale or give-away the copy for commercial or library use.

The Journal is printed on acid free paper.

EDITOR

Uday Khopkar

ASSOCIATE EDITORS

Ameet Valia

Sangeeta Amladi

ASSISTANT EDITORS

K. C. Nischal

Sushil Pande

Vishalakshi Viswanath

EDITORIAL BOARD

Chetan Oberai (Ex-officio) Arun Inamdar Binod Khaitan D. A. Satish

D. M. Thappa H. R. Jerajani Koushik Lahiri (Ex-officio) Joseph Sundharam Kanthraj GR M. Ramam Manas Chatterjee Rajeev Sharma Sandipan Dhar

Sanjeev Handa S. L. Wadhwa Sharad Mutalik Shruthakirti Shenoi Susmit Haldar Venkatram Mysore

EDITORIAL ADVISORY BOARD

Aditya Gupta, Canada C. R. Srinivas, India Celia Moss, UK Giam Yoke Chin, Singapore Gurmohan Singh, India

Gurmohan Singh, India Howard Libman, USA J. S. Pasricha, India

apore R. G. Valia, India
India Robert A. Schwartz, USA
USA Robin Graham-Brown, UK
India V. N. Sehgal, India

Rodney Sinclair, Australia

STATISTICAL EDITOR

S. R. Suryawanshi

OMBUDSMAN

Jag Bhawan, USA

John McGrath, UK

K. Pavithran, India

A. K. Bajaj

IADVL NATIONAL EXECUTIVE 2006 - 2007

President

Chetan M. Oberai

Immediate Past President Suresh Joshipura President (Elect)
S. Sacchidanand

. .

Vice-Presidents
anwar Dilip Shah

Amrinder Jit Kanwar Secretary

Treasurer
Arijit Coondoo

Koushik Lahiri

Arijit Coondoo

Jt. Secretaries

Rakesh Bansal Mar

Manas Chatterjee

EDITORIAL OFFICE

Dr. Uday Khopkar

Editor, IJDVL, Department of Dermatology, 117, 1st Floor, Old OPD Building, K.E.M. Hospital, Parel, Mumbai - 400012, India. E-mail: editor@ijdvl.com

Published for IADVL by

MEDKNOW PUBLICATIONS

A-109, Kanara Business Centre, Off Link Road, Ghatkopar (E), Mumbai - 400075, India. Tel: 91-22-6649 1818 / 1816 Website: www.medknow.com

> www.ijdvl.com www.journalonweb.com/ijdvl www.bioline.org.br/dv

Indian Journal of

Dermatology, Venereology & Leprology

Journal indexed with SCI-E, PubMed, and EMBASE

Vol 74 | Issue 1 | Jan-Feb 2008

C O N T E N T S

CUNIE	N I
EDITORIAL REPORT - 2007	
UDVL gets into the Science Citation Index Expanded! Uday Khopkar	1
EDITORIAL	
Registration and reporting of clinical trials Uday Khopkar, Sushil Pande	2
SPECIALTY INTERFACE	
Preventing steroid induced osteoporosis Jyotsna Oak	5
REVIEW ARTICLE	
Molecular diagnostics in genodermatoses - simplified Ravi N. Hiremagalore, Nagendrachary Nizamabad, Vijayaraghavan Kamasamudram	8
ORIGINAL ARTICLES	
A clinicoepidemiological study of polymorphic light eruption Lata Sharma, A. Basnet	15
A clinico-epidemiological study of PLE was done for a period of one year to include 220 cases of PLE of skin type between IV and VI. The manifestation of PLE was most common in house wives on sun exposed areas. Most of the patients of PLE presented with mild symptoms and rash around neck, lower forearms and arms which was aggravated on exposure to sunlight. PLE was more prevalent in the months of March and September and the disease was recurrent in 31.36% of cases.	
Comparative study of efficacy and safety of hydroxychloroquine and chloroquine in polymorp light eruption: A randomized, double-blind, multicentric study Anil Pareek, Uday Khopkar, S. Sacchidanand, Nitin Chandurkar, Geeta S. Naik	hic 18
In a double-blind randomized, comparative multicentric study evaluating efficacy of antimalarials in polymorphic light eruption, a total of 117 patients of PLE were randomized to receive hydroxychloroquine and chloroquine tablets for a period of 2 months (initial twice daily dose was reduced to once daily after 1 month). A significant	

light eruption, a total of 117 patients of PLE were randomized to receive hydroxychloroquine and chloroquine tablets for a period of 2 months (initial twice daily dose was reduced to once daily after 1 month). A significant reduction in severity scores for burning, itching, and erythema was observed in patients treated with hydroxychloroquine as compared to chloroquine. Hydroxychloroquine was found to be a safe antimalarial in the dosage studied with lesser risk of ocular toxicity.

Many faces of cutaneous leishmaniasis

Arfan Ul Bari, Simeen Ber Rahman

Symptomatic cutaneous leishmaniasis is diverse in its presentation and outcome in a tropical country like Pakistan where the disease is endemic. The study describes the clinical profile and atypical presentations in 41 cases among 718

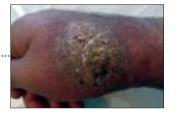

patients of cutaneous leishmaniasis. Extremity was the most common site of involvement and lupoid cutaneous leishmaniasis was the most common atypical form observed. Authors suggest that clustering of atypical cases in a geographically restricted region could possibly be due to emergence of a new parasite strain.

Forehead plaque: A cutaneous marker of CNS involvement in tuberous sclerosis

- G. Raghu Rama Rao, P. V. Krishna Rao, K. V. T. Gopal, Y. Hari Kishan Kumar,
- B. V. Ramachandra

In a retrospective study of 15 patients of tuberous sclerosis, eight patients had central nervous system involvement. Among these 8 cases, 7 cases had forehead plaque. This small study suggests that presence of forehead plaque is significantly associated with CNS involvement.

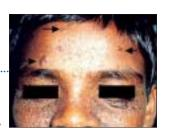

28

23

BRIEF REPORTS

Ligand-binding prediction for ErbB2, a key molecule in the pathogenesis of leprosy

Viroj Wiwanitkit.....

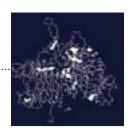

32

SCORTEN: Does it need modification?

Col. S. S. Vaishampayan, Col. A. L. Das, Col. R. Verma

35

CASE REPORTS

Universal acquired melanosis (Carbon baby)

P. K. Kaviarasan, P. V. S. Prasad, J. M. Joe, N. Nandana, P. Viswanathan.....

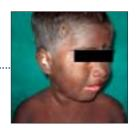

38

Adult onset, hypopigmented solitary mastocytoma: Report of two cases

D. Pandhi, A. Singal, S. Aggarwal.....

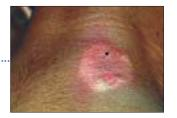

41

Incidental finding of skin deposits of corticosteroids without associated granulomatous inflammation: Report of three cases Rajiv Joshi 44 Erythromelanosis follicularis faciei et colli: Relationship with keratosis pilaris M. Augustine, E. Jayaseelan.... 47 Naxos disease: A rare occurrence of cardiomyopathy with woolly hair and palmoplantar keratoderma R. Rai, B. Ramachandran, V. S. Sundaram, G. Rajendren, C. R. Srinivas...... 50 Granular parakeratosis presenting with facial keratotic papules R. Joshi, A. Taneja 53 Adult cutaneous myofibroma V. Patel, V. Kharkar, U. Khopkar 56 LETTERS TO THE EDITOR Extragenital lichen sclerosus of childhood presenting as erythematous patches N. G. Stavrianeas, A. C. Katoulis, A. I. Kanelleas, E. Bozi, E. Toumbis-Ioannou... 59

Leukocytoclastic vasculitis during pegylated interferon and ribavirin treatment of hepatitis C virus infection

Esra Adisen, Murat Dizbay, Kenan Hize, Nilsel İlter

Poland's syndrome	
Saurabh Agarwal, Ajay Arya	62
Hereditary leiomyomatosis with renal cell carcinoma Sachin S. Soni, Swarnalata Gowrishankar, Gopal Kishan Adikey, Anuradha S. Raman	63
Infantile onset of Cockayne syndrome in two siblings Prerna Batra, Abhijeet Saha, Ashok Kumar	65
Multiple xanthogranulomas in an adult Surajit Nayak, Basanti Acharjya, Basanti Devi, Manoj Kumar Patra	67
Bullous pyoderma gangrenosum associated with ulcerative colitis Naik Chandra Lal, Singh Gurcharan, Kumar Lekshman, Lokanatha K	68
Sporotrichoid pattern of malignant melanoma Ranjan C. Rawal, Kanu Mangla	70
Acitretin for Papillon-Lefèvre syndrome in a five-year-old girl Didem Didar Balci, Gamze Serarslan, Ozlem Sangun, Seydo Homan	71
Bilateral Becker's nevi Ramesh Bansal, Rajeev Sen	73
Madarosis: A dermatological marker	
Silonie Sachdeva, Pawan Prasher	74

FOCUS

	Botulinum toxin Preeti Savardekar	77
E	IDVL	
	Net Studies	
	A study of oxidative stress in paucibacillary and multibacillary leprosy P. Jyothi, Najeeba Riyaz, G. Nandakumar, M. P. Binitha	80
	Clinical study of cutaneous drug eruptions in 200 patients M. Patel Raksha, Y. S. Marfatia.	80
	Net case Porokeratosis confined to the genital area: A report of three cases Sujata Sengupta, Jayanta Kumar Das, Asok Gangopadhyay	80
	Net Letters Camisa disease: A rare variant of Vohwinkel's syndrome T. S. Rajashekar, Gurcharan Singh, Chandra Naik, L. Rajendra Okade	81
	Cross reaction between two azoles used for different indications Arika Bansal, Rashmi Kumari, M. Ramam	81
	Net Quiz Asymptomatic erythematous plaque on eyelid Neeraj Srivastava, Lakhan Singh Solanki, Sanjay Singh	82
Q	A bluish nodule on the arm Ragunatha S., Arun C. Inamadar, Vamseedhar Annam, B. R. Yelikar	83

REFEREE INDEX-2007

INSTRUCTIONS FOR AUTHORS

The copies of the journal to members of the association are sent by ordinary post. The editorial board, association or publisher will not be responsible for non-receipt of copies. If any of the members wish to receive the copies by registered post or courier, kindly contact the journal's / publisher's office. If a copy returns due to incomplete, incorrect or changed address of a member on two consecutive occasions, the names of such members will be deleted from the mailing list of the journal. Providing complete, correct and up-to-date address is the responsibility of the members. Copies are sent to subscribers and members directly from the publisher's address; it is illegal to acquire copies from any other source. If a copy is received for personal use as a member of the association/society, one cannot resale or give-away the copy for commercial or library use.

Camisa disease: A rare variant of Vohwinkel's syndrome

Sir.

Vohwinkel's syndrome is a rare, dominantly inherited keratoderma of palms and soles with a characteristic honeycomb appearance, linear and/or starfish keratoses on the extensor surfaces of the elbows, knees, knuckles and hands with flexion contractures and constricting bands (pseudoainhum) of digits resulting in autoamputation. [1.2] We report a case of Camisa disease, a rare variant of Vohwinkel's syndrome.

A 3-year-old female child born of 2nd degree consanguineous marriage presented with hyperkeratosis of the palms and soles, linear hyperkeratotic plaques over dorsa of hands with loss of left great toe, of 1-year duration [Figure 1]. Constricting fibrous bands were seen over the right great toe and right 5th toe [Figure 2]. Generalized ichthyosis was present, being more prominent over extremities [Figures 1-2]. Ridging and onychodystrophy was seen in toe nails though hair growth was normal.

Her audiogram, eyes and dental examination were normal. There was no delay in developmental milestones. Hematological and biochemical investigations were within normal limits and peripheral smear showed microcytic hypochromic anemia with mild eosinophilia. Blood serological investigations (HIV and VDRL) were normal. Abdominal scan showed hepatomegaly. Skin biopsy revealed hyperkeratosis, focal parakeratosis, acanthosis, elongation of rete ridges and sparse dermal lymphocytic infiltrate with normal appendages.

Camisa disease is a rare variant of Vohwinkel's syndrome associated with generalized ichthyosis and without deafness. [1.2] On the basis of recent molecular studies, it is now clear that Vohwinkel's syndrome associated with ichthyosis is caused by mutations in loricrin gene. [3-5] However, a variant of Vohwinkel's syndrome which had all the classical clinical features of Vohwinkel's syndrome but lacking atypical associations like ichthyosis and sensorineural deafness with negative gene mapping for loricrin mutation has been reported recently. [6]

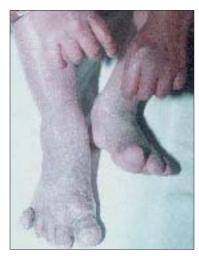

Figure 1: Linear keratosis over dorsum of hands associated with ichthyosis

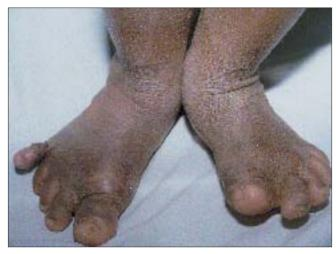

Figure 2: Constricting fibrous bands over right great toe and fifth toe with loss of left great toe

Along with the features of Vohwinkel's syndrome, our patient had generalized ichthyosis, which is similar to the previous case reports of Camisa variant of Vohwinkel's syndrome. [1,4] The other clinical variant of Vohwinkel's syndrome is associated with deafness but no ichthyosis. [3] However, audiogram

How to cite this article: Rajashekar TS, Singh G, Naik CL, Okade R. Camisa disease: A rare variant of Vohwinkel's syndrome. Indian J Dermatol Venereol Leprol 2008:74:81.

revealed no hearing loss in our patient. Histologically the skin lesion showed hyperkeratosis, focal parakeratosis, acanthosis, elongation of rete ridges and sparse dermal lymphocytic infiltrate with normal appendages, which were consistent to earlier case report of an ichthyotic (or Camisa) variant of Vohwinkel's syndrome. ^[4] Thus our case represents a rare variant of Vohwinkel's syndrome, termed as Camisa disease.

T. S. Rajashekar, Gurcharan Singh, Chandra Naik L. Rajendra Okade

Department of Dermatology, Sri Devaraj Urs Medical College, Tamaka, Kolar, Karnataka, India

Address for correspondence: Dr. T. S. Rajashekar, Department of Dermatology, R. L. Jalappa Hospital and Research Centre, Tamaka, Kolar - 563 101, Karnataka, India. E-mail: yeshits@rediffmail.com

REFERENCES

- 1. Camisa C, Rossano C. Variant of keratoderma hereditaria mutilans (Vohwinkel's syndrome). Treatment with orally administered isotretinoin. Arch Dermatol 1984;120:1323-8.
- 2. Solis RR, Diven DG, Trizna Z. Vohwinkel's syndrome in three generations. J Am Acad Dermatol 2001;44:376-8.
- Korge BP, Ishida-Yamamoto A, Pünter C, Dopping-Hepenstal PJ, Iizuka H, Stephenson A, et al. Loricrin mutation in Vohwinkel' keratoderma is unique to the variant with ichthyosis. J Invest Dermatol 1997;109:604-10.
- Takahashi H, Ishida-Yamamoto A, Kishi A, Ohara K, Iizuka H. Loricrin gene mutation in a Japanese patient of Vohwinkel's syndrome. J Dermatol Sci 1999;19:44-7.
- Maestrini E, Monaco AP, McGrath JA, Ishida-Yamamoto A, Camisa C, Hovnanian A, et al. A molecular defect in loricrin, the major component of the cornified cell envelope, underlies Vohwinkel's symdrome. Nat Genet 1996;13:70-7.
- Ali MM, Upadya GM. Variant of Vohwinkel's syndrome. Indian J Dermatol Venereol Leprol 2006;72:449-51.