

Various techniques for marking patch test sites

Neel Prabha, Hitesh Yadav

Department of Dermatology, All India Institute of Medical Sciences, Raipur, Chhattisgarh, India.

Abstract

Patch test helps in identifying the allergen causing allergic contact dermatitis. Proper identification of the site of individual patch test allergen is very important for identifying the positive allergen. In this article, various techniques for markings patch test sites are discussed.

Key words: Patch test, marking

Patch test helps in identifying the allergen causing allergic contact dermatitis. It is one of the commonest procedures performed in the dermatology outpatient department. The first reading of the patch test is taken at 48 hours and subsequent readings at 72 hours or 96 hours are obligatory. For some allergens like corticosteroids and aminoglycoside antibiotics, a reading between 120 and 240 hours is necessary.¹

Proper identification of the site of individual patch test allergen is very important for identifying the positive allergen. For this, various techniques for markings patch test sites are available, which will be discussed in this article.

Techniques for marking patch test sites

These can be divided into:

- Marking pen, ink or dyes [Figures 1a-c]
- Patch test mapping
- Reading plates

Table 1 shows comparison between techniques for marking patch test sites.

Marking pen, ink or dyes

Permanent surgical markers or fluorescent highlighter are recommended for marking patch test sites.² After removal of the patch, outlining of the entire panel and the individual chamber is done with these markers.

A permanent surgical marker is readily available and is commonly used in clinical practice. However, there are certain drawbacks to permanent surgical marker.

- It is messy and stains clothing [Figure 2].
- Skin moisture causes difficulty in marking.
- The marking fades quickly. Fading will cause difficulty in locating the exact site of allergens leading to difficulty in interpreting late readings.
- The marker does not last long. Petrolatum, tape adhesive residue and sebum damage their tip, increasing the overall cost.³
- There is a risk of allergic contact dermatitis to making pen ink.^{4,5}

A fluorescent skin marker can also be used for marking.^{2,6} Wood lamp is needed to localize the markings. This technique has many advantages over permanent skin

Method	Advantage	Disadvantage
Marking pen, ink or dyes	Readily available	Messy, stains clothing and skin, marking fades quickly, risk of allergic contact dermatitis to ink
Marking using patch test mapping.	Transparent sheet readily available, no risk of staining of skin or clothing, delayed reading can be recorded, and transparent sheet can be reused	No particular disadvantage
Reading plates	Less messy as there is no need to mark individual chamber	Available with a few patch test chambers only

How to cite this article: Prabha N, Yadav H. Various techniques for marking patch test sites. Indian J Dermatol Venereol Leprol 2023;89:622-5.

Corresponding author: Dr. Neel Prabha, Department of Dermatology, All India Institute of Medical Sciences, Raipur, Chhattisgarh, India. ripuneel@gmail.com

Received: September, 2021 Accepted: August, 2022 EPub Ahead of Print: November, 2022 Published: June, 2023

DOI: 10.25259/IJDVL_948_2021 PMID: 36461809

This is an open-access article distributed under the terms of the Creative Commons Attribution-Non Commercial-Share Alike 4.0 License, which allows others to remix, transform, and build upon the work non-commercially, as long as the author is credited and the new creations are licensed under the identical terms.

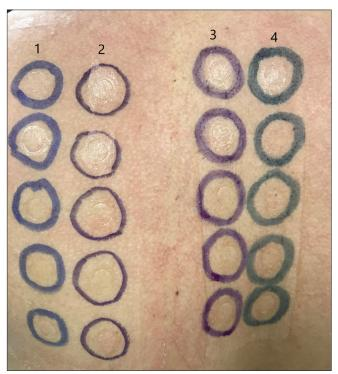

Figure 1a: Markings with permanent pen (1), surgical marker (2), gentian violet (3), triple dye (4) after removing patch

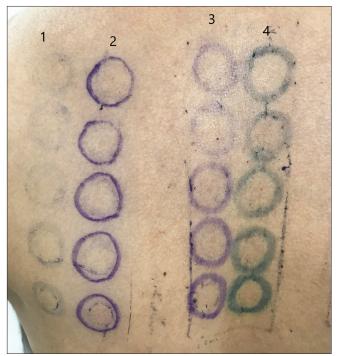

Figure 1c: Markings on 3rd day (96 hours of patch test application) showing almost complete fading of permanent pen markings

markers. In this technique, markings are not visible by the naked eye, less messy, do not stain clothing, and do not fade quickly; fluorescence persists for weeks even after bathing and is helpful for patients with darker skin tones. The problem with this is that it is not readily available, and Wood lamp is required for reading.

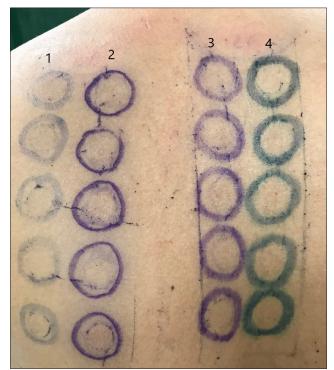

Figure 1b: Markings on 2nd day (72 hours of patch test application) showing faded permanent pen markings



Figure 2: Staining of cloth by marker ink

Dye solutions like gentian violet, Castellani paint and similar other dyes have also been proposed for markings the patch test sites.⁷ These are efficacious, readily available and economical for marking patch test sites compared to commercially available markers. Some commercially available markers have gentian violet and silver nitrate

Prabha, et al.

for prolonged skin staining.⁸ Skin moisture does not cause difficulty in marking with dyes. The main drawback is the staining of skin and clothing. For white-skinned individuals

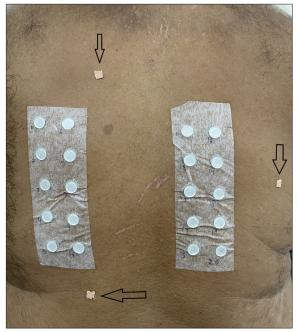

Figure 3a: In case of the non-availability of moles/scars, create artificial landmark by sticking adhesive elastic tape (arrow) outside the patch

a concentrated solution of dihydroxyacetone in a mixture of water, alcohol and acetone can be used for marking. It does not stain clothing.⁷

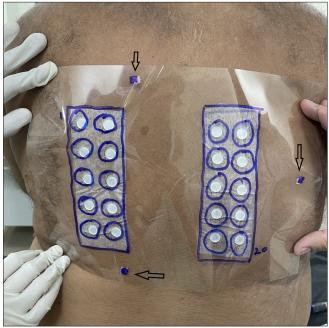

Figure 3b: Marking on A4 size overhead projector transparency sheet, just after patch application. Artificial landmarks are also marked (arrow)

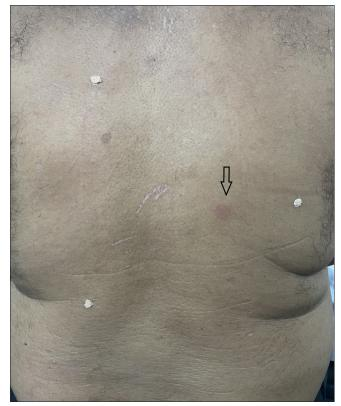

Figure 3c: One positive reaction (arrow) after 30 minutes of patch removal; note that marking is not done on the patient's skin

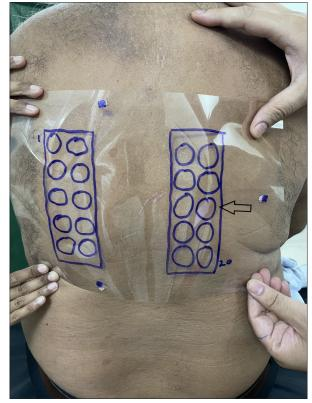

Figure 3d: Marked overhead projector transparency sheet is applied to the patient's back, according to marks of artificial landmarks. This helped in the identification of positive test site

Marking using patch test mapping [Figures 3a–d]

In this technique, transparent plastic non-adherent sheets or commercially available patchMap are used.3,9 Immediately after applying the patch test, the transparent sheet is placed over the patient's back, covering the patch panel. Outlining of panel and chambers is done over these sheets with an erasable pen. For alignment, certain landmarks like permanent skin lesions (moles, scars) are also marked. In case of the non-availability of these landmarks, artificial landmarks outside the patch (preferably at the periphery of the transparent sheet) are created and marked. When the patch is removed for reading, the sheet is applied to the patient's back, according to marks of permanent or artificial landmarks. This helps in the identification of positive test sites. These sheets can be stored for delayed readings. This method has several advantages over other marking methods.³ There is no risk of staining of skin or clothing, and the patient can wash their back after the first reading, no risk of allergic reaction to inks, delayed reading can be recorded and inexpensive.

Reading plates

Reading plates identify the individual chamber sites without marking each site.¹⁰ These are plastic templates, that match the shape of the patch, and the holes in it match the individual chamber. In some reading plates pictures of grades of positivity are also provided for easy reading.

Conclusion

Identifying the exact site of individual allergens is very important while interpreting the patch test results. For this, various techniques of patch test markings have been described. All methods have some advantages or disadvantages. A permanent surgical marker is commonly used in clinical practice. However, it is messy and fades quickly. Patch map is a clean, patient-friendly and durable method.

Declaration of patient consent

Patient's consent not required as identity is not disclosed or compromised.

Financial support and sponsorship

Nil.

Conflict of interest

There are no conflicts of interest.

References

- Johansen JD, Aalto-Korte K, Agner T, Andersen KE, Bircher A, Bruze M, et al. European Society of Contact Dermatitis guideline for diagnostic patch testing-Recommendations on best practice. Contact Dermatitis 2015;73:195–221.
- Nixon RL, Mowad CM, Marks JG Jr. Allergic Contact Dermatitis. In:Bolognia JL, Schaffer JV, Cerroni L, editors. Dermatology. 4th ed. China: Elsevier; 2018.p. 242–261.
- Le Coz CJ, Muller B, Donnay C. Marking patch tests sites: Description of a practical, clean, durable and inexpensive method. Contact Dermatitis 2003;49:284–6.
- Hagdrup H, Egsgaard H, Carlsen L, Andersen KE. Contact allergy to 2-hydroxy-5-tert-butyl benzylalcohol and 2,6-bis(hydroxymethyl) —4-tert-butylphenol, components of a phenolic resin used in marking pens. Contact Dermatitis 1994;31:154–6.
- McKenna K E, Burrows D. Allergy to patch test marking ink. Contact Dermatitis 1994;30:182–3.
- Jacob SE. Procedure pearl: Patch testing, a light in the dark. Dermatitis 2007;18:57–8.
- Rietschel RL, Fowler JF Jr. Practical aspects of patch testing. In:Rietschel RL, Fowler JF Jr, editors. Fisher's Contact Dermatitis. 6th ed. BC Decker Inc: Hamilton, Ontario;2008.p. 11–29.
- Goldenberg A, Ehrlich A, Machler BC, Jacob SE. Patch test clinic start-up: From basics to pearls. Dermatitis 2020;31:287–96.
- Admani S, Jacob SE. Using a nonadherent transparent scribing sheet: Tip for allergen location in pediatric contact dermatitis testing. Pediatr Dermatol 2014;31:410–1.
- Love J, Galarza N, Jacob SE. Patch testing tools of the trade: Techniques for marking and identifying patch application sites. J Dermatol Nurses Assoc 2015;7:104–6.