Angoori Gnaneshwar Rao, Amit Kolli, Syeda Saba Farheen, Uday Deshmukh Reddy, Aparna Karanam, Kranthi Jagadevapuram, Ruhi Haqqani

Department of Dermatology, SVS Medical College, Mahbubnagar, Telangana, India

Correspondence: Prof. Angoori Gnaneshwar Rao, F12, B8, HIG-2 APHB, Baghlingampally, Hyderabad - 500 044, Telangana, India.

E-mail: dr a g rao@yahoo.co.in

References

- 1. Wade HW. The histoid leproma. Int J Lepr 1960;28:469-70.
- Sehgal VN, Gautam RK, Srivastava G, Koranne RV, Beohar PC. Erythema nodosum leprosum (ENL) in histoid leprosy. Indian J Lepr 1985;57:346-9.
- Job CK, Chacko CJ, Taylor PM. Electromicroscopic study of histoid leprosy with special reference to its histogenesis. Lepr India 1977;49:467-71.
- Namisato M, Kakuta M, Kawatsu K, Obara A, Izumi S, Ogawa H, et al. Transepidermal elimination of lepromatous granuloma: A mechanism for mass transport of viable bacilli. Lepr Rev 1997;68:167-72.
- Ghorpade A. Molluscoid skin lesions in histoid leprosy with pseudo-isomorphic Koebner phenomenon. Int J Dermatol 2008;47:1278-80.

 Lee CW, Lee HY, Son SJ, Kim Do 2nd. In situ characterization of immune cells in the annular lesions of leprosy. Korean J Dermatol 1986;24:49-55.

This is an open access journal, and articles are distributed under the terms of the Creative Commons Attribution-NonCommercial-ShareAlike 4.0 License, which allows others to remix, tweak, and build upon the work non-commercially, as long as appropriate credit is given and the new creations are licensed under the identical terms.

Access this article online		
Quick Response Code:	Website:	
	www.ijdvl.com	
	DOI: 10.4103/ijdvl.IJDVL_475_17	

How to cite this article: Rao AG, Kolli A, Farheen SS, Reddy UD, Karanam A, Jagadevapuram K, *et al.* Histoid leprosy presenting with figurate lesions: A unique and rare presentation. Indian J Dermatol Venereol Leprol 0;0:0.

Received: July, 2017. Accepted: July, 2018.

@ 2018 Indian Journal of Dermatology, Venereology and Leprology | Published by Wolters Kluwer - Medknow

Cutaneous epithelioid hemangioendothelioma: A rare presentation

Sir,

Epithelioid hemangioendothelioma is a rare malignant tumor of vascular endothelial origin. Initially, it was described as a tumor of intermediate malignant potential, but recently it has been classified as a neoplasm with full malignant potential. It usually arises in the superficial and deep soft tissues, liver, lung, bones and muscles of the extremities. Underlying bone tumors are commonly associated with cutaneous epithelioid hemangioendotheliomas. Skin-limited epithelioid hemangioendothelioma is an extremely rare entity, with less than 15 cases reported worldwide. To the best of the authors' knowledge, this is first such case being reported in India.

A 15-year-old man from Jodhpur presented with a 6-month history of an asymptomatic, gradually enlarging mass on the margin of the left external nares. There was no history of pain, itching, epistaxis, eye pain, nasal obstruction, breathing difficulty or anosmia.

On examination, the 6×5 cm mass had a proximal firm verrucous portion, extending 1 cm into the left nasal cavity, and a distal hard indurated part that extended until the margin

of the upper lip [Figure 1]. There was no clinical evidence of spread into the nasopharynx, paranasal sinuses or attachment to underlying bone or soft tissue. Routine examinations including hemogram, liver and renal function tests and urine examination were within normal limits. Scintigraphy and computed tomography did not reveal any connection to the underlying bone. Imaging studies of the chest, abdomen and pelvis did not reveal any distant metastases.

Clinically, based on the long standing history and indurated appearance of the lesion, numerous differential diagnoses were suspected. Deep mycotic infection, cutaneous leishmaniasis, cutaneous tuberculosis (tuberculosis verrucosa cutis), sarcoidosis, cutaneous lymphoma, verrucous angioma and other vascular tumors were included in the differential diagnoses.

Two punch biopsies were taken, one each from verrucous and indurated regions and the histopathology revealed diffuse infiltration by the tumor cells up till the deep dermis. On higher magnification, expanded sinusoids lined by large epithelioid tumor cells [Figure 2] and occasional mitotic figures were seen. Not only were tumor cells seen within sinusoids, but single cells and small group of cells were seen embedded within the stroma [Figure 3]. No well-formed

vascular channels were seen. Occasional intracytoplasmic erythrocytes were also seen.

On immunohistochemistry, the tumor cells stained positive for CD31, CD34 and Fli-1 [Figures 4-6]. Histological

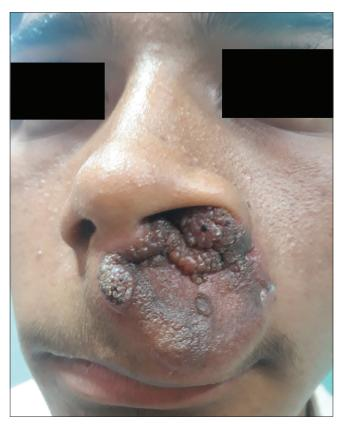

Figure 1: Partly verrucous, partly indurated mass on the margin of the left external nares

and immunohistochemical findings led to the diagnosis of epithelioid hemangioendothelioma. The patient was referred to surgery department for further follow-up and treatment.

Epithelioid hemangioendothelioma is a rare vascular tumor of full malignant potential¹ that was first described by Dail and Liebow in 1975 as an aggressive bronchoalveolar cell carcinoma.² In 1982, Weiss and Enzinger described 41 cases in a series published in 1982.³ The prevalence of epithelioid hemangioendothelioma has been estimated to be less than 1 case per million.⁴ Epithelioid hemangioendothelioma most frequently presents in the liver, lungs and bones, while skin-limited epithelioid hemangioendothelioma is an exceedingly rare occurrence.

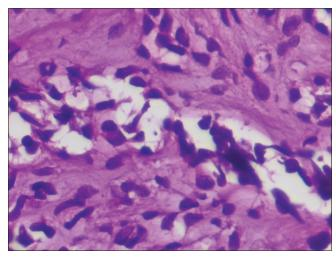

Figure 2: Expanded sinusoids lined by large epithelioid tumor cells (hematoxylin and eosin, ×400)

Table 1: Histopathological differentials and their differentiating features				
Differential diagnosis	Age distribution	Clinical features	Differentiating histopathological features	Immunohistochemical features
ЕНЕ	20-60 years	May present as dermal nodules, nonhealing ulcers, wart-like lesions, erythematous plaques and multiple small, red papules	Ovoid and spindle-shaped tumor cells arranged in short fascicles or nests, in a hyalinized or mucoid stroma Distinct vascular channels are usually absent Nuclear pleomorphism and mitotic figures are less	Positive-CD31, CD34, Fli-1, Factor VIII Negative-EMA CK may or may not be positive
CEAN	15-80 years	Usually single, small (<1.5 cm) erythematous to bluish papule or nodule	Significant overlap with EHE Well-formed vascular channels are a consistent feature	Positive-CD31, CD34, D2-40, alpha SMA Negative-CK
Epithelioid angiosarcoma	Older patients, seventh decade of life	Usually solitary nodule <10 cm in size, may be ulcerated	High mitotic count, high degree of cytologic atypia, infiltrative growth pattern (archives of pathology)	Positive-CD31, CD34, Fli-1, vimentin, factor VIII, EMA, CK Negative-S100
Pseudomyogenic hemangioendothelioma	Young adults	Multifocal lesions with erythematous nodules	Epithelioid cells with rhabdoid appearance Stroma contains distinct, large blood vessels with extensive branching	Strongly positive for CK Positive-CD31 Negative-CD34
Epithelioid sarcoma	Adolescents and young adults, peak occurrence in third decade of life		Similar to epithelioid angiosarcoma, with focal necrosis, high degree of cytological atypia, more mitotic figures compared to EHE	Positive-EMA, CK, vimentin Negative-Fli-1 CD31, CD34 may or may not be positive

CEAN: Cutaneous epithelioid angiomatous nodule, EHE: Epithelioid hemangioendothelioma, CK: Cytokeratin , EMA: Epithelial membrane antigen

Dissemination can be hematogenous or via lymphatics, and the most frequent sites of metastases include the liver and bones.⁴

Both sexes are affected equally. Cytogenetic studies have shown the role of a reciprocal translocation t(1;3)(p36.3;q25) resulting in a fusion gene *WWTR1-CAMTA1*.⁴ A recent hypothesis has suggested the role of chronic bartonella infection in the pathogenesis of epithelioid hemangioendothelioma. Cutaneous epithelioid hemangioendothelioma may present as a solitary erythematous mass, multiple dome-shaped masses or dermal nodules over the extremities. It may also present as a nonhealing ulcer or a scar. 5-7

Histopathologically, it shows ovoid and spindle-shaped tumor cells with eosinophilic cytoplasm. The cells are arranged in short fascicles or nests, in a hyalinized or mucoid stroma. Distinct vascular channels are usually absent, but intracytoplasmic vacuoles with occasional erythrocytes are considered as a characteristic feature. Nuclear pleomorphism and mitotic figures are less or absent.¹ Histopathological differentials and their differentiating features have been tabulated in Table 1.8-10

Epithelioid hemangioendothelioma is notorious for high rates of infiltrative growth, and the prognosis is uncertain.⁵ The recurrence rate of epithelioid hemangioendothelioma has been reported to range from 10 to 15%, and the rate of lymphatic and systemic metastasis has been reported to be between 20 and 30%.⁵

Imaging studies are a must to rule out tumor extension to underlying bone or soft tissue as the prognosis of skin-limited epithelioid hemangioendothelioma seems better than systemic epithelioid hemangioendothelioma, or cutaneous epithelioid hemangioendothelioma with underlying soft tissue/bone involvement.

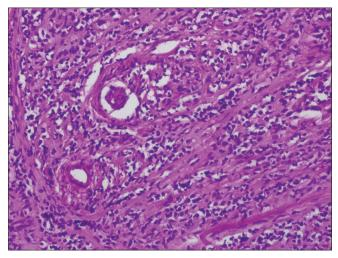

Figure 3: Tumor cells within the sinusoids as well as single and small group of cells embedded within the stroma (hematoxylin and eosin, $\times 100$)

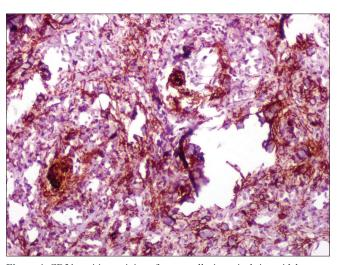

Figure 4: CD31 positive staining of tumor cells, in typical sinusoidal pattern

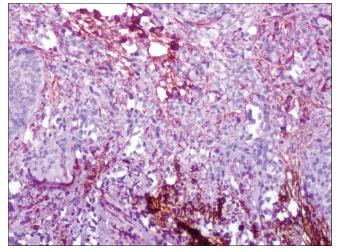

Figure 5: Tumor cells staining positive for CD34

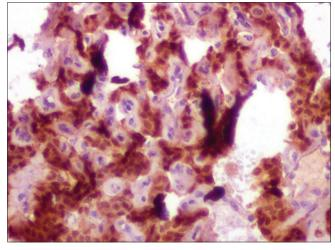

Figure 6: Tumor cells are nuclear positive for Fli-1 with immunohistochemical staining

Simple surgical excision is the mainstay of treatment. Mohs micrographic surgery has been used in a single case with good cosmetic outcome.⁵

Carboplatin plus etoposide, interferon 2, azathioprine, mesna, doxorubicin, ifosfamide, dacarbazine regimen, bevacizumab and nanoparticle albumin-bound paclitaxel (nab-paclitaxel) have shown variable benefit in systemic epithelioid hemangioendothelioma, but their role in skin-limited epithelioid hemangioendothelioma is debatable, where complete surgical excision is feasible. Radiotherapy has shown to be of limited use, due to the slow growth rate of the tumor.⁴

We report this case due to its extreme rarity and unusual site of presentation.

Declaration of patient consent

The authors certify that they have obtained all appropriate patient consent forms. In the form, the patient has given his consent for his images and other clinical information to be reported in the journal. The patient understands that name and initials will not be published and due efforts will be made to conceal identity, but anonymity cannot be guaranteed.

Financial support and sponsorship Nil.

Conflicts of interest

There are no conflicts of interest.

Vineet Kumar, Dilip Kachhawa, S. Rekha, Vinod Jain

Department of Dermatology, Venereology and Leprosy, Dr. S N Medical College, Jodhpur, Rajasthan, India

Correspondence: Dr. S. Rekha,
Department of Dermatology, Venereology and Leprosy, Dr. S N Medical
College, Jodhpur, Rajasthan, India.
E-mail: srinrek18@gmail.com

References

 Elder DE, Elenitsas R, Johnson BL, Murphy GF, editors. Vascular tumors: Tumors and tumor-like conditions of blood vessels and

- lymphatics. In: Lever's Histopathology of the Skin. 10th ed. Philadelphia: Wolters Kluwer; 2009. p. 1039-42.
- Dail DH, Liebow AA. Intravascular bronchioloalveolar tumor. Am J Pathol 1975;78:6a-7a.
- Weiss SW, Enzinger FM. Epithelioid hemangioendothelioma: A vascular tumor often mistaken for a carcinoma. Cancer 1982;50:970-81.
- Sardaro A, Bardoscia L, Petruzzelli MF, Portaluri M. Epithelioid hemangioendothelioma: An overview and update on a rare vascular tumor. Oncol Rev 2014;8:259.
- Park SM, Kim HS, Ko HC, Kim BS, Kim MB, Mun JH. Cutaneous epithelioid hemangioendothelioma treated with Mohs micrographic surgery. Int J Dermatol 2017;56:97-9.
- Kikuchi K, Watanabe M, Terui T, Ohtani N, Ohtani H, Tagami H. Naildestroying epithelioid haemangioendothelioma showing an erythematous scar-like appearance on the finger. Br J Dermatol 2003;148:834-6.
- Forschner A, Harms D, Metzler G, Sönnichsen K, Ulmer A, Rassner G, et al. Ulcerated epithelioid hemangioendothelioma of the foot in childhood. J Am Acad Dermatol 2003;49:113-6.
- Mobini N. Cutaneous epithelioid angiosarcoma: A neoplasm with potential pitfalls in diagnosis. J Cutan Pathol 2009;36:362-9.
- Requena L, Kutzner H. Hemangioendothelioma. Semin Diagn Pathol 2013;30:29-44.
- Hart J, Mandavilli S. Epithelioid angiosarcoma: Abrief diagnostic review and differential diagnosis. Arch Pathol Lab Med 2011;135:268-72.

This is an open access journal, and articles are distributed under the terms of the Creative Commons Attribution-NonCommercial-ShareAlike 4.0 License, which allows others to remix, tweak, and build upon the work non-commercially, as long as appropriate credit is given and the new creations are licensed under the identical terms.

Access this article online		
Quick Response Code:	Website:	
	www.ijdvl.com	
	DOI: 10.4103/ijdvl.IJDVL_565_17	

How to cite this article: Kumar V, Kachhawa D, Rekha S, Jain V. Cutaneous epithelioid hemangioendothelioma: A rare presentation. Indian J Dermatol Venereol Leprol 0;0:0.

Received: May, 2018. Accepted: August, 2018.

© 2018 Indian Journal of Dermatology, Venereology and Leprology | Published by Wolters Kluwer - Medknow