

Supplementary File 1:



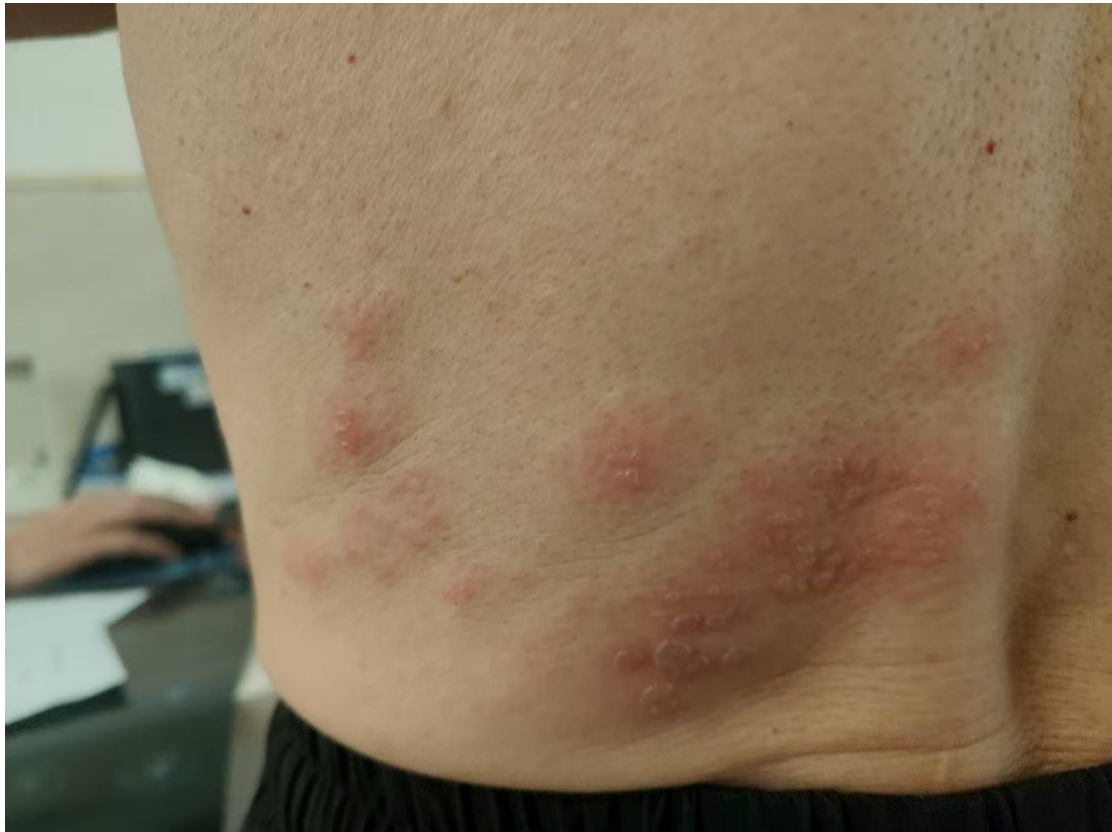

All medical history was obtained from the patient. And the patient provided us a smartphone-captured photograph of skin lesions from his prior herpes zoster. The lesions were observed to be distributed in the same site as the secondary psoriasis.